## EMBRYOLOGY PRACTICAL LECTURE - 12 -DEVELOPMENT OF THE EYES AND EARS

EDITED BY



C ALL COPYRIGHT ARE RESERVED FOR SATURN MEDIC AND ARECH

WWW.SATURNMEDIC.COM

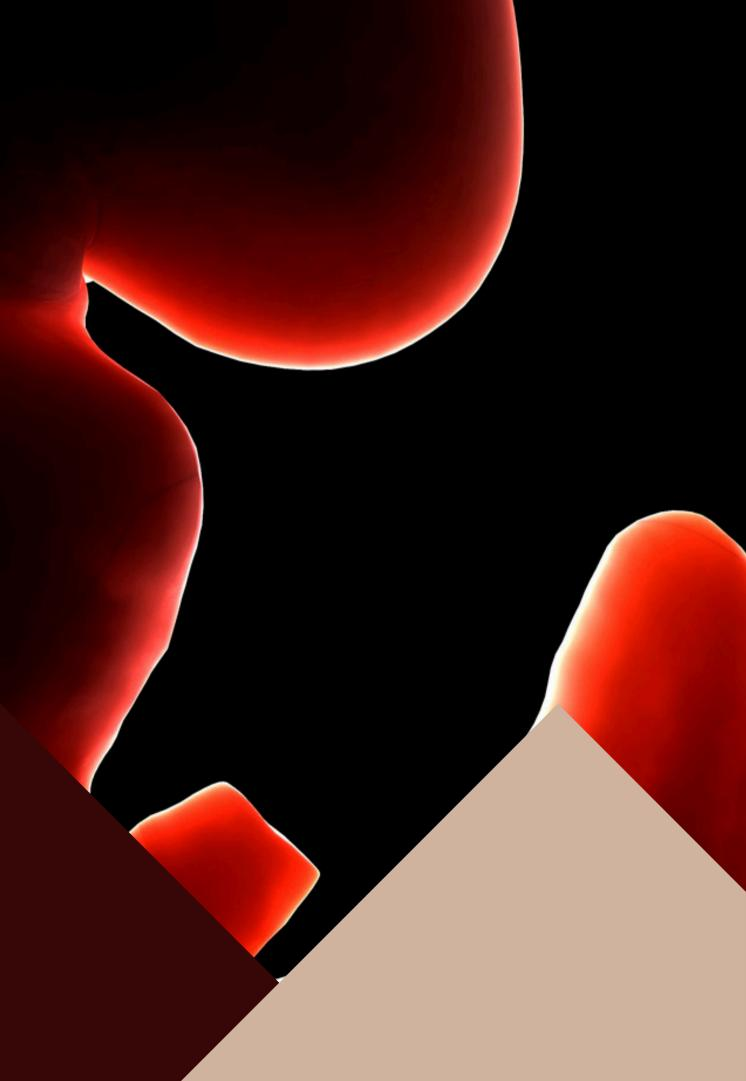





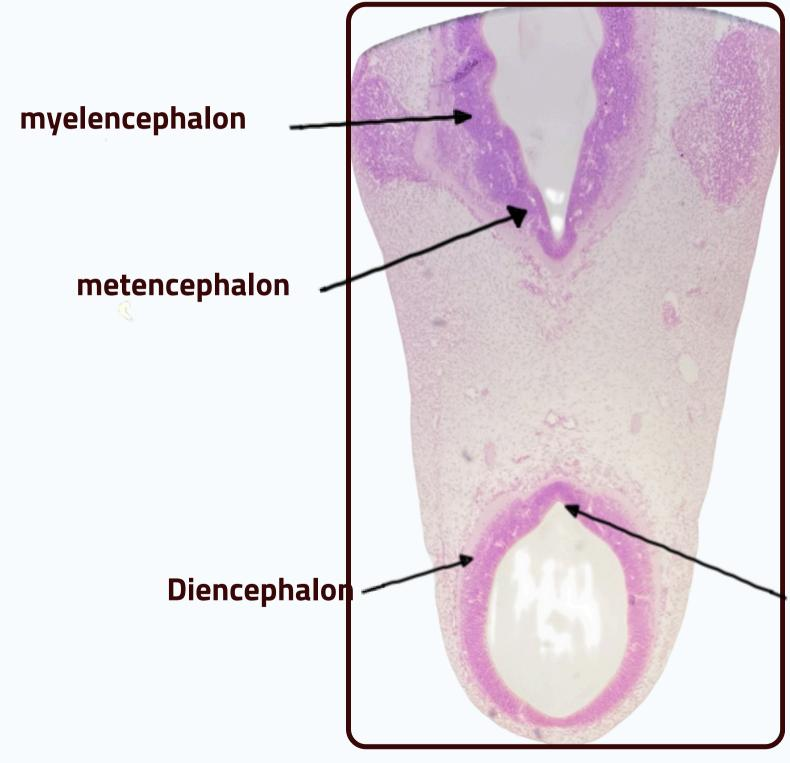

www.saturnmedic.com

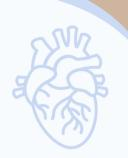

#### Infundibulum

Elongated Projection from dienecephalon

2



#### Ear (auditory) vesicles (otocysts)

thickening derivative from rhombencephalon

#### Dark Neuroepithelial of myelencephalon (Neuromere)

Forming the neuroblast

Mantle layer

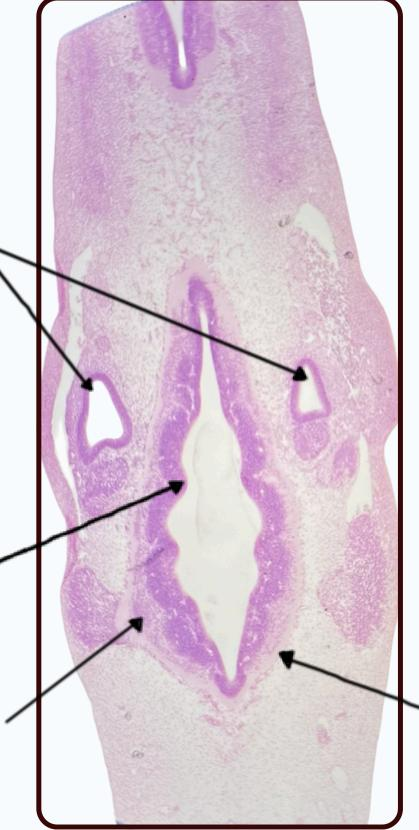

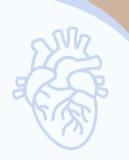

#### Marginal layer Orgin: Nerve fiber of nerv

**Orgin:** Nerve fiber of neruoblast (Light pink)



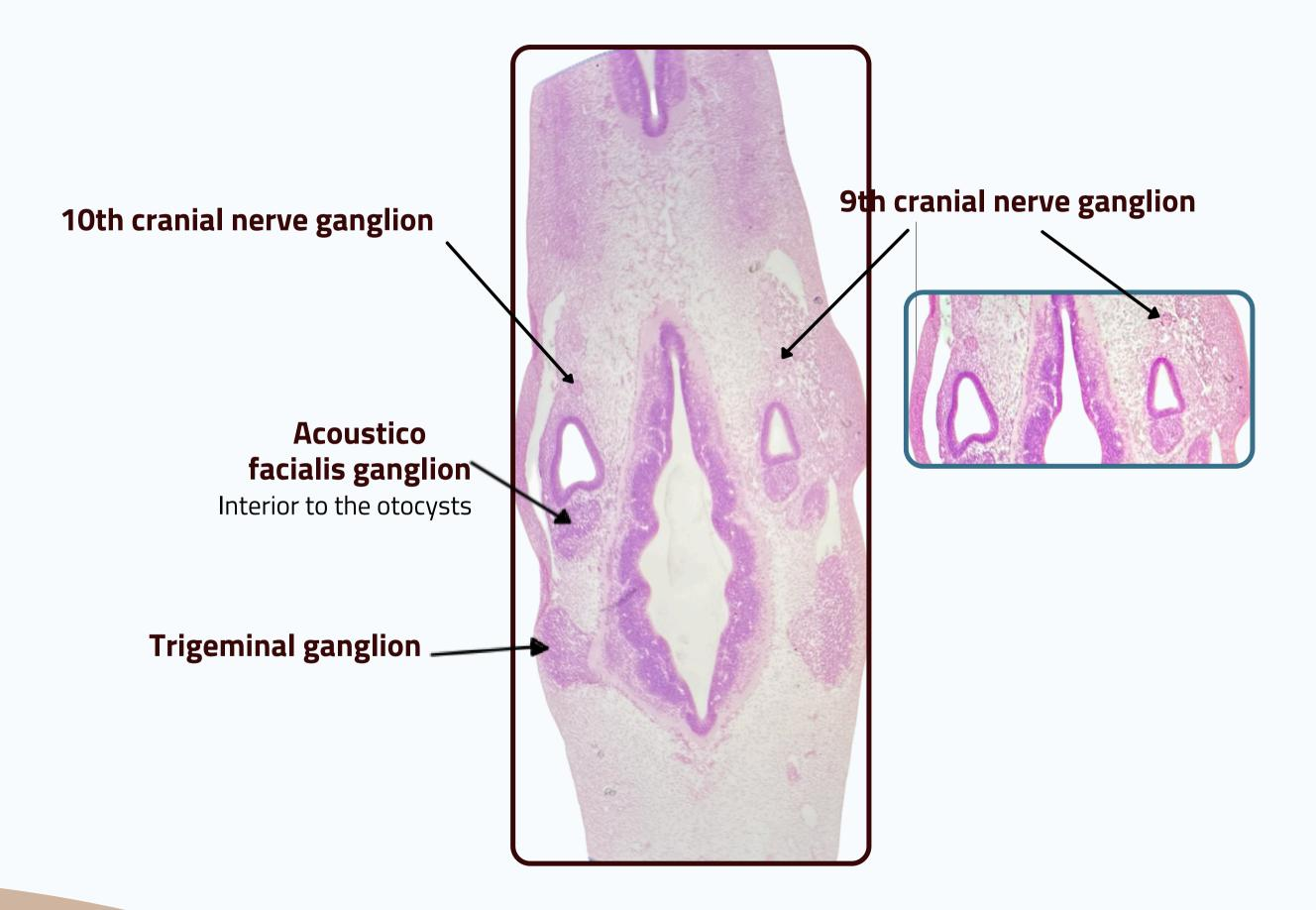



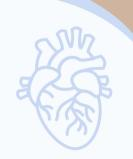



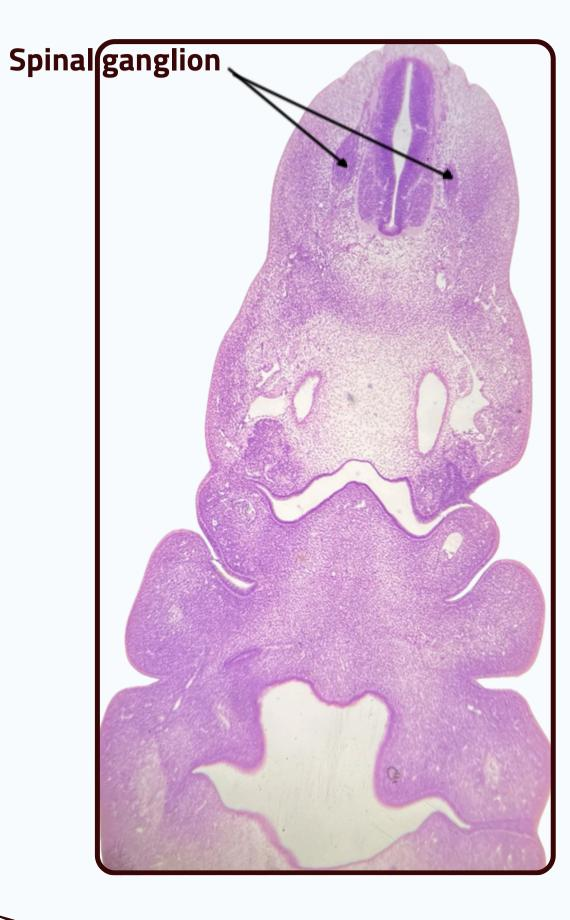

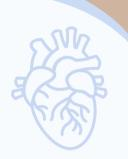



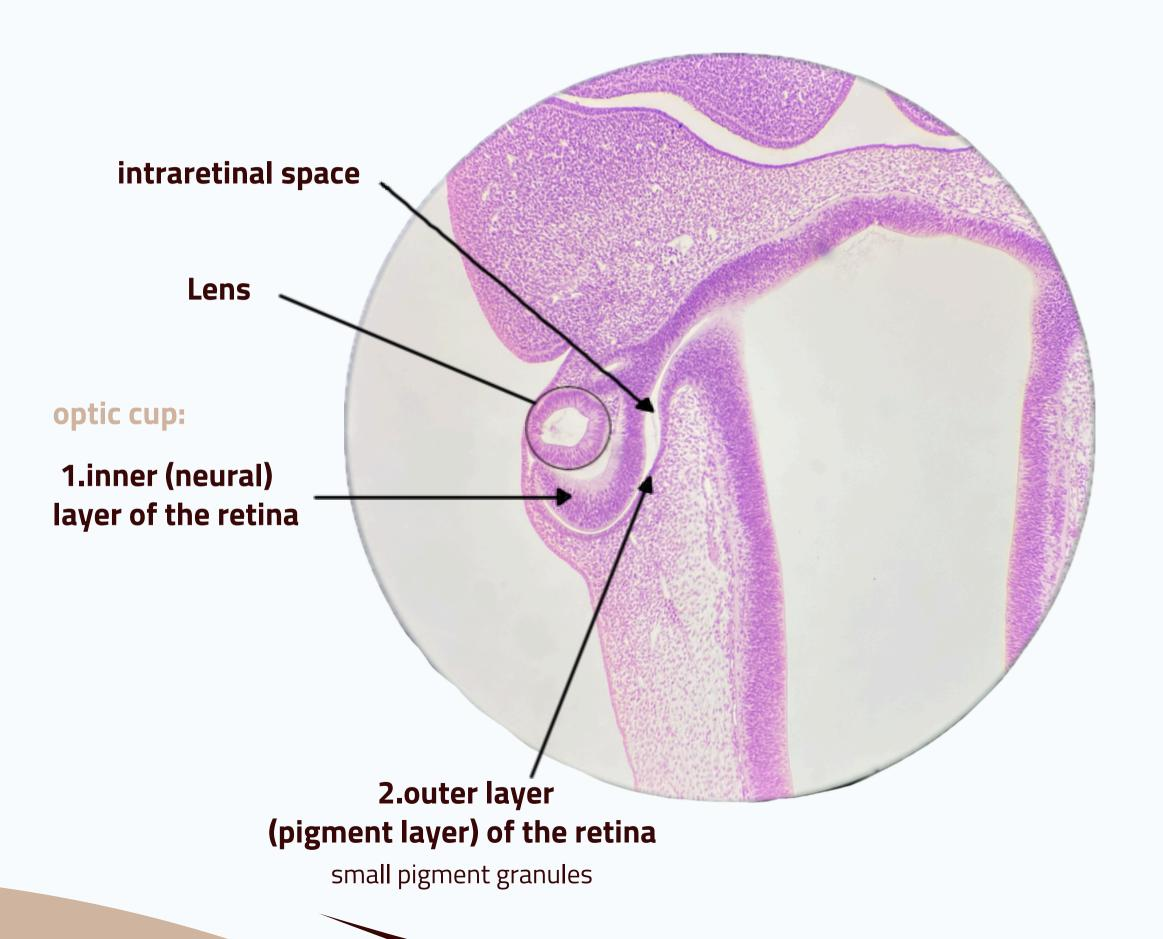







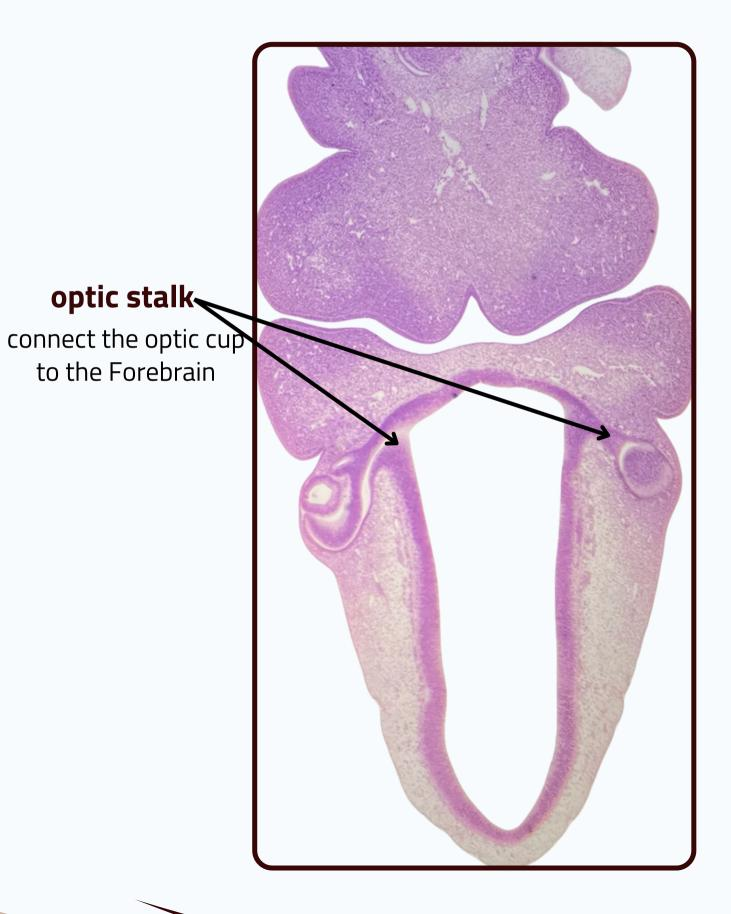

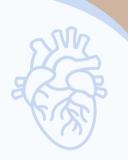

# THANK YOU

#### EDITED BY



C ALL COPYRIGHT ARE RESERVED FOR SATURN MEDIC AND ARECH

WWW.SATURNMEDIC.COM

