

ANATOMY OF LOWER LIMB

PRACTICAL LECTURE - 2 - OSTEOLOGY / PART 2 FEMUR AND PATELLA

EDITED BY



SATURN
MEDIC



ARECH



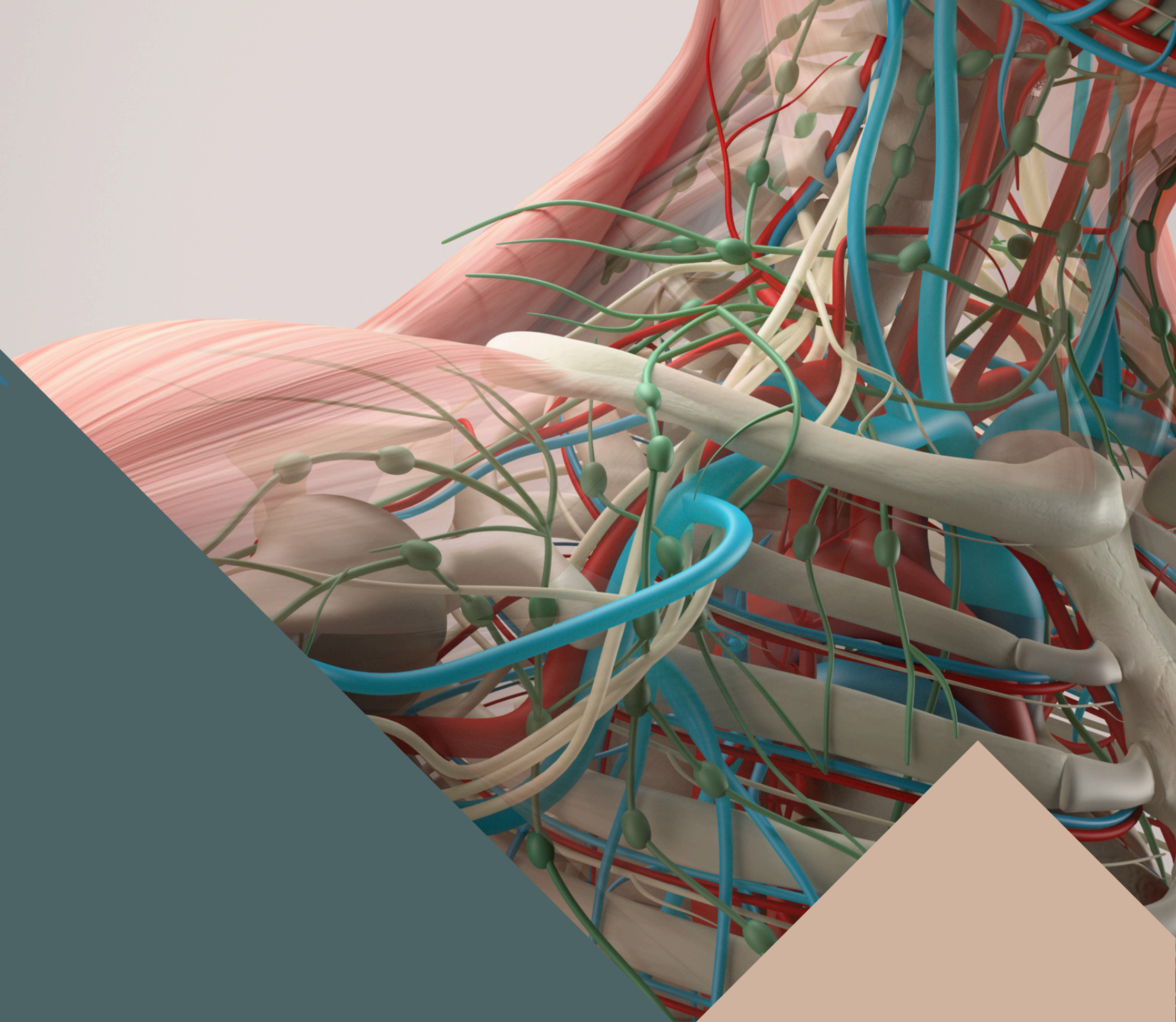

© ALL COPYRIGHT ARE RESERVED FOR
SATURN MEDIC AND ARECH

WWW.SATURNMEDIC.COM

OSTEOLOGY

FEMUR



Anterior

Posterior



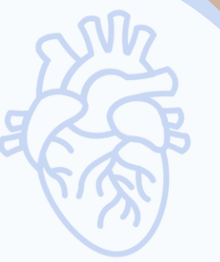

OSTEOLOGY

FEMUR



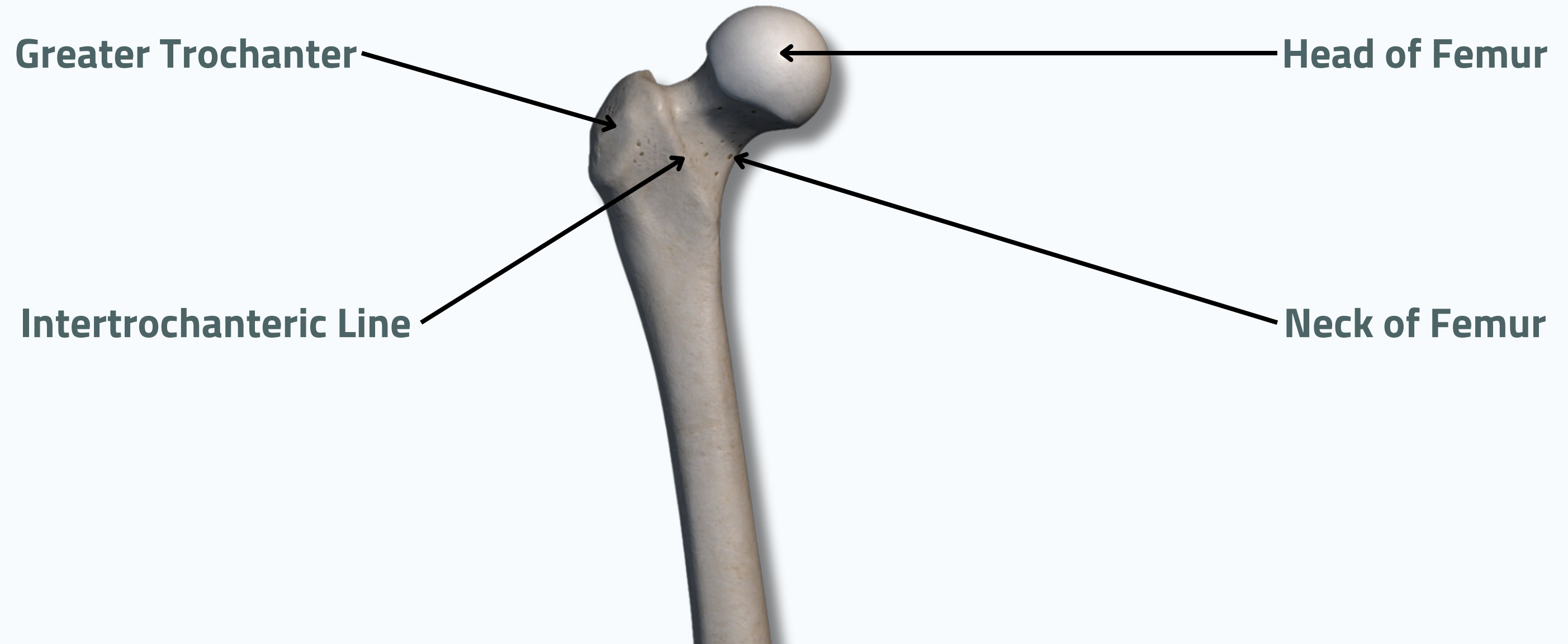

Anterior

OSTEOLOGY

FEMUR



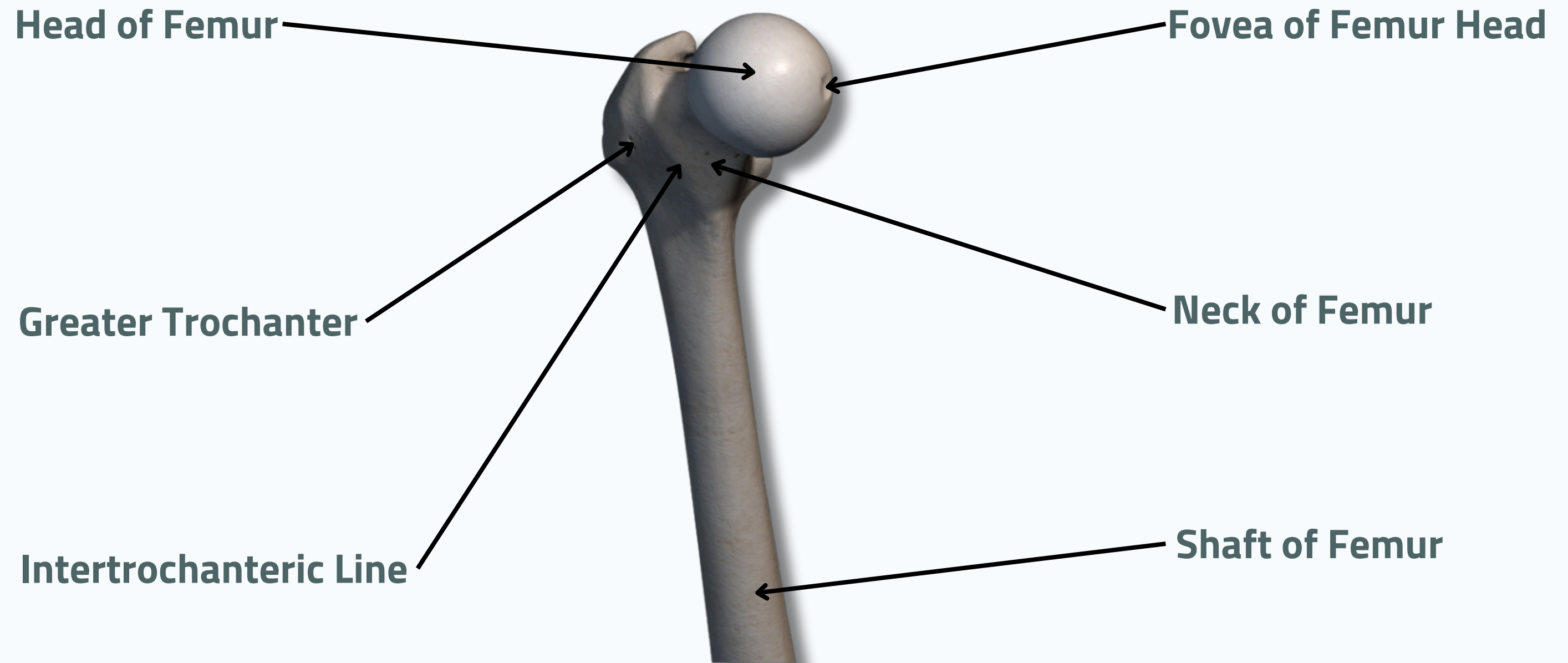

Anteromedial

OSTEOLOGY

FEMUR



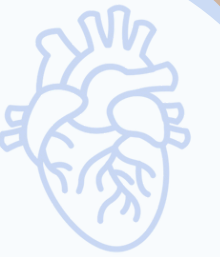

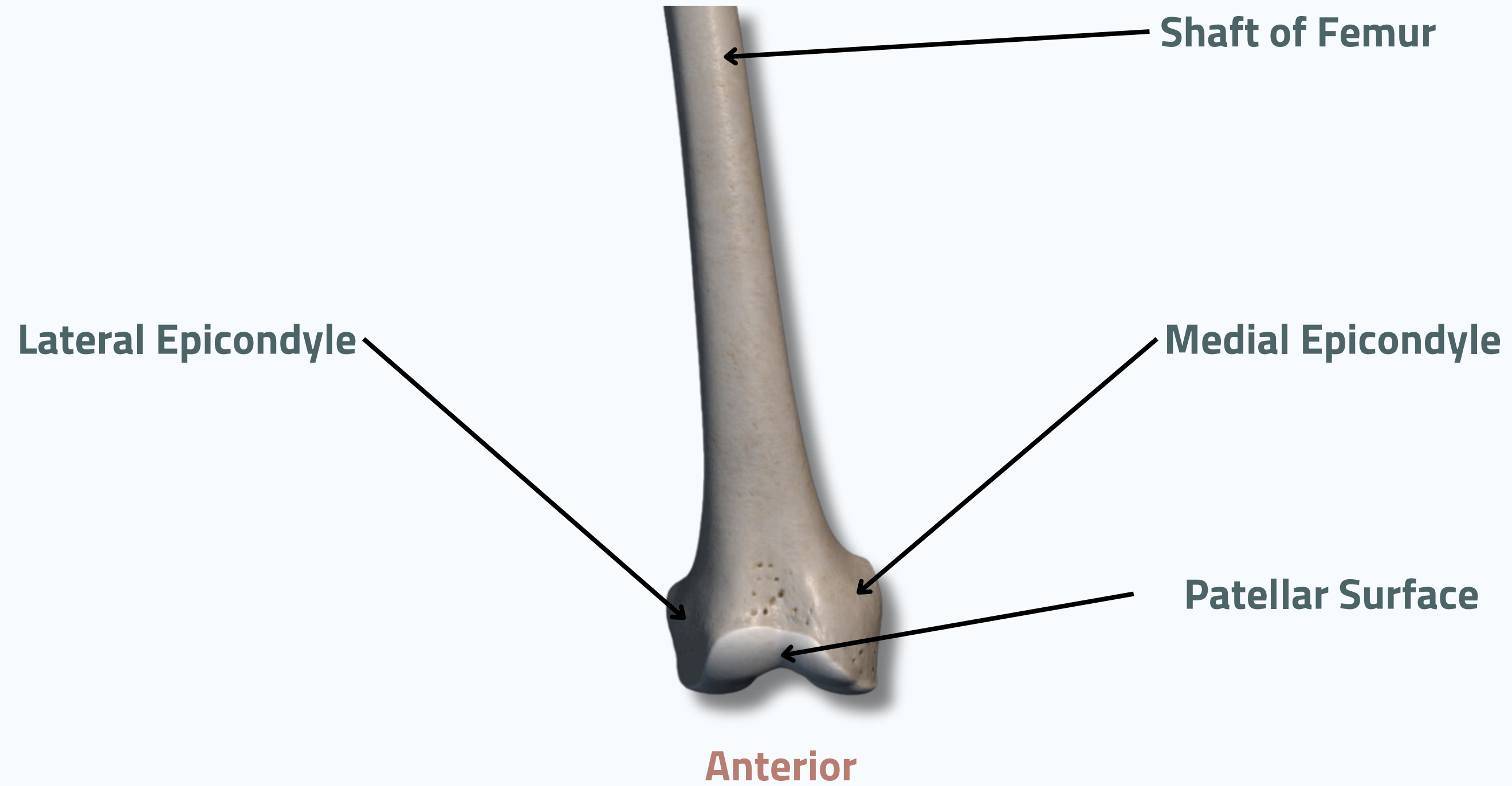

OSTEOLOGY

FEMUR



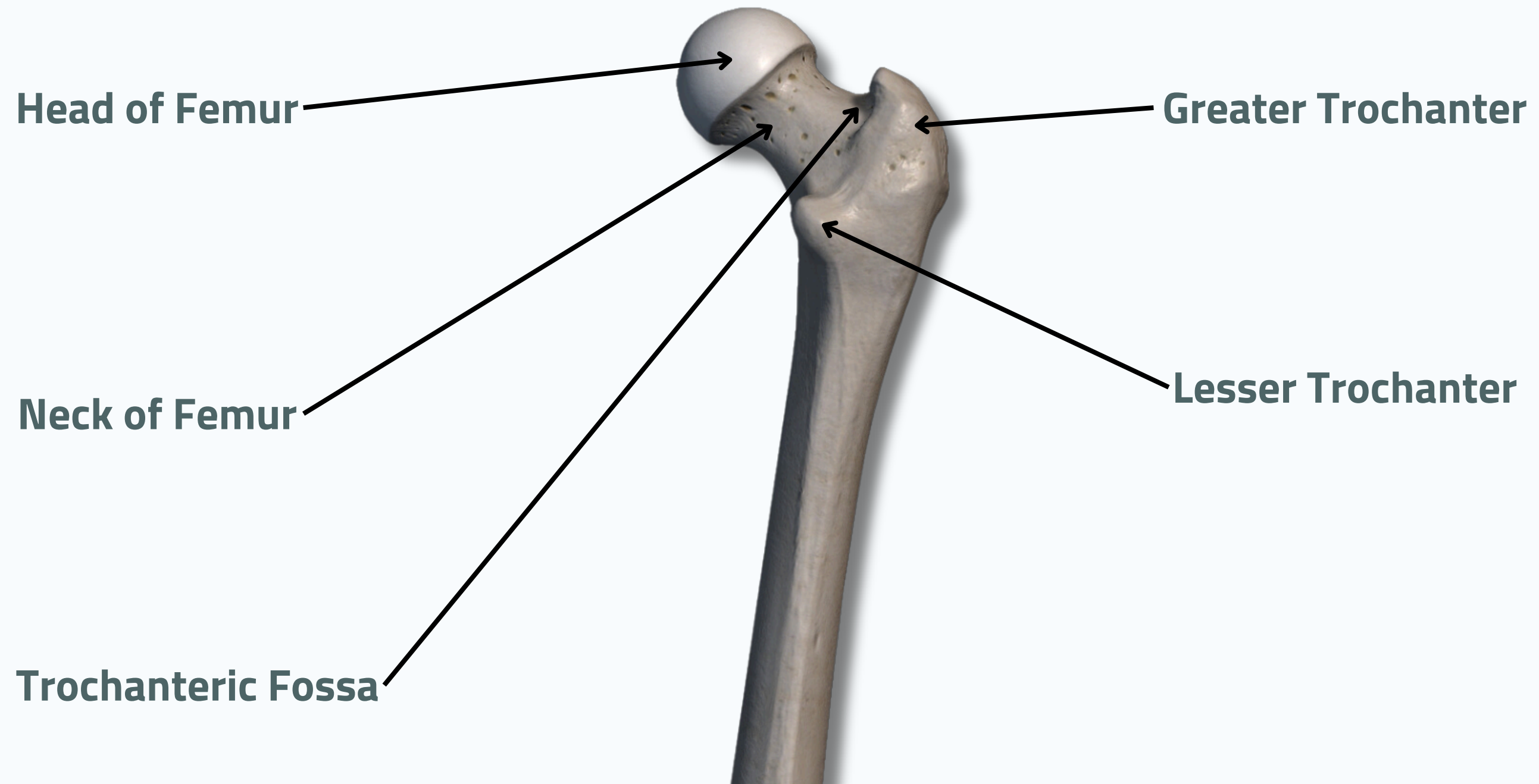

Posterior

OSTEOLOGY

FEMUR

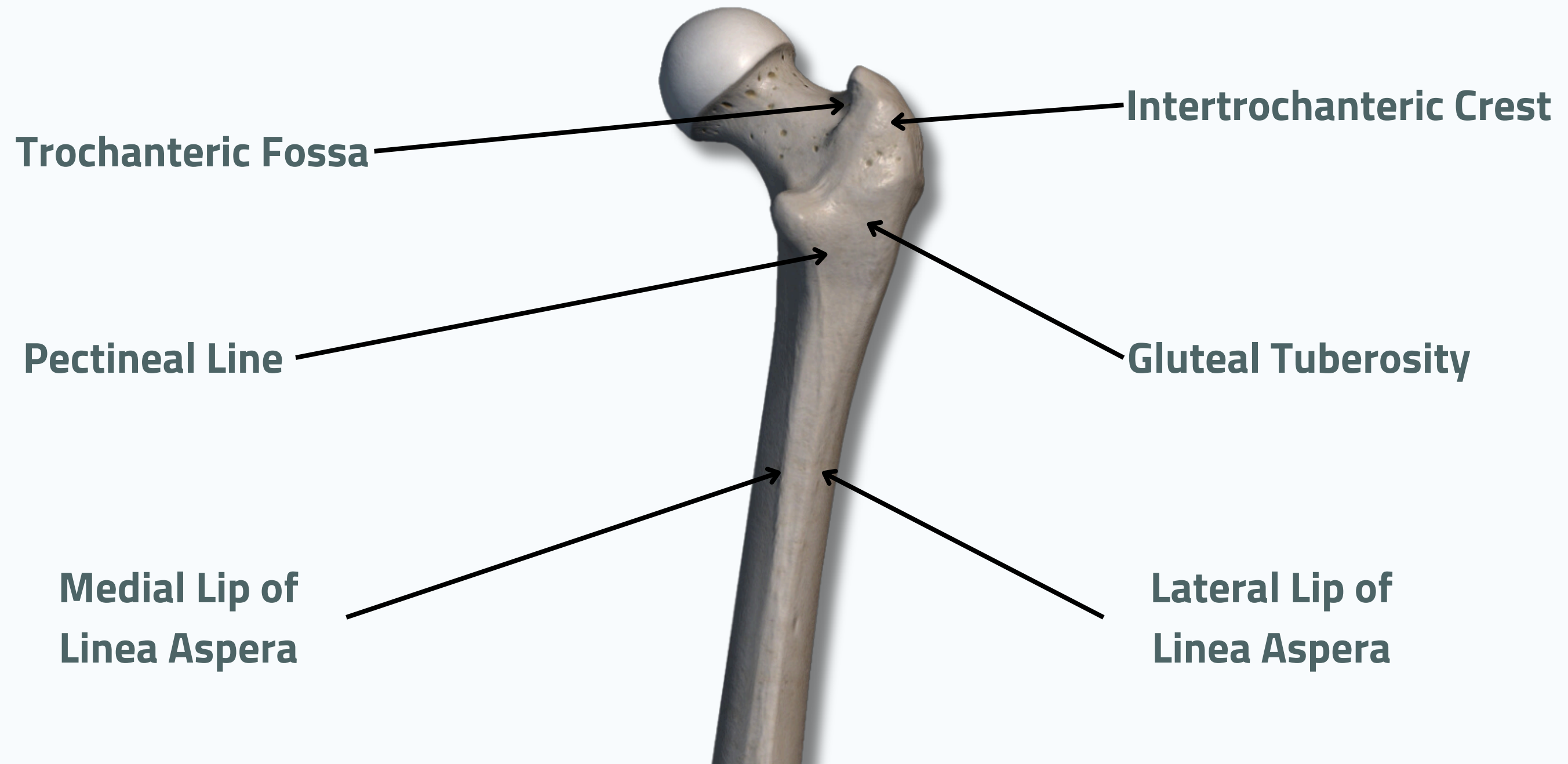

Posterior



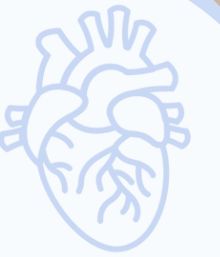

OSTEOLOGY

FEMUR



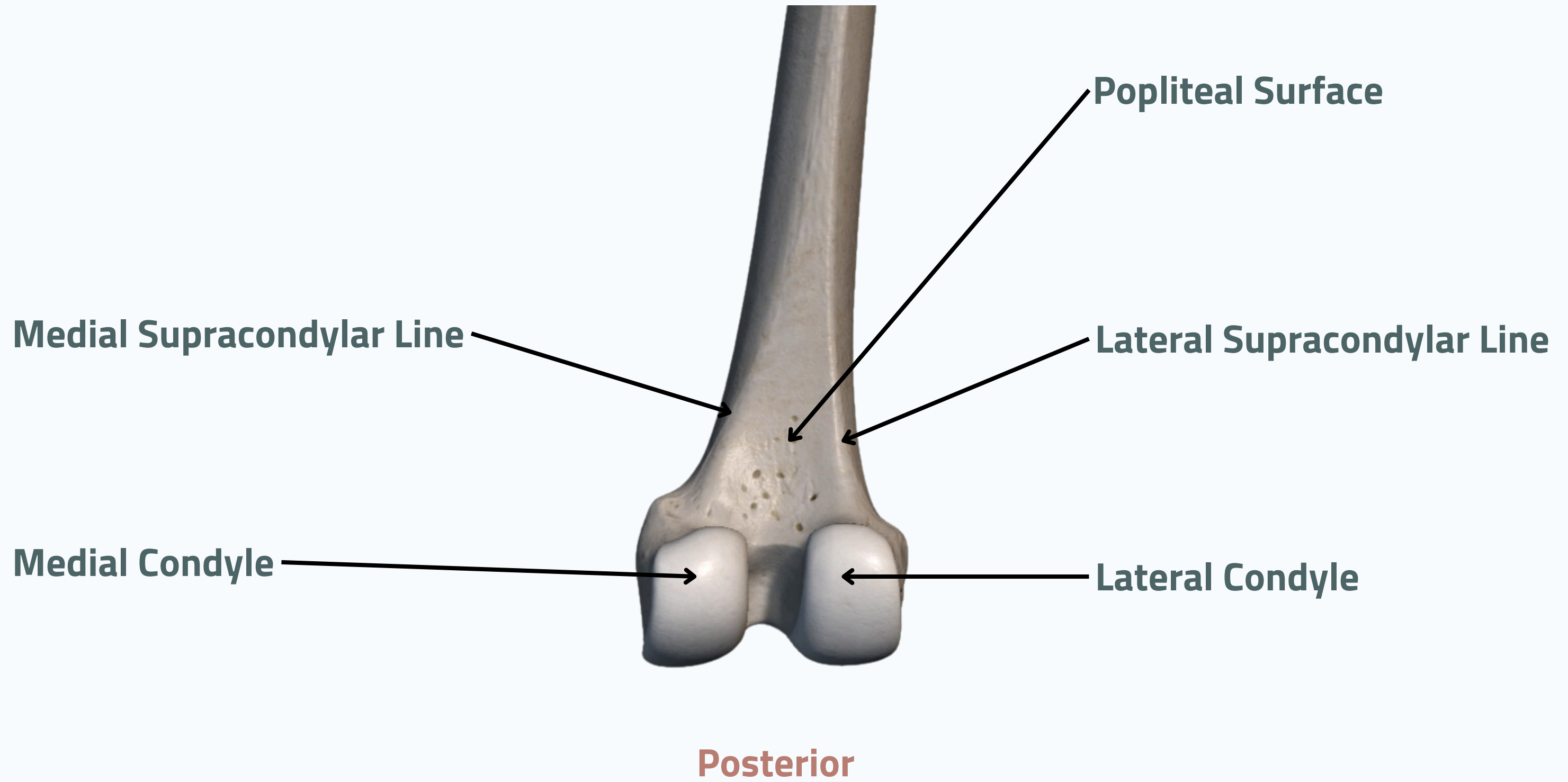

OSTEOLOGY



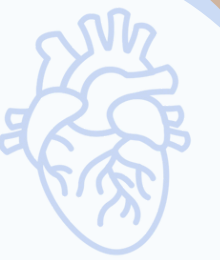

FEMUR

Adductor Tubercle
For Insertion of Adductor
Magnus Muscle

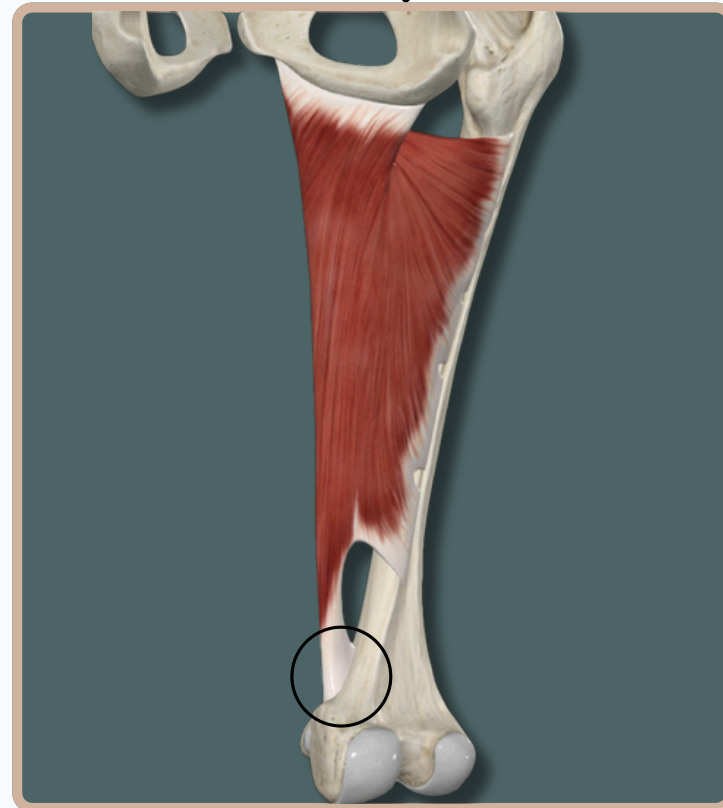

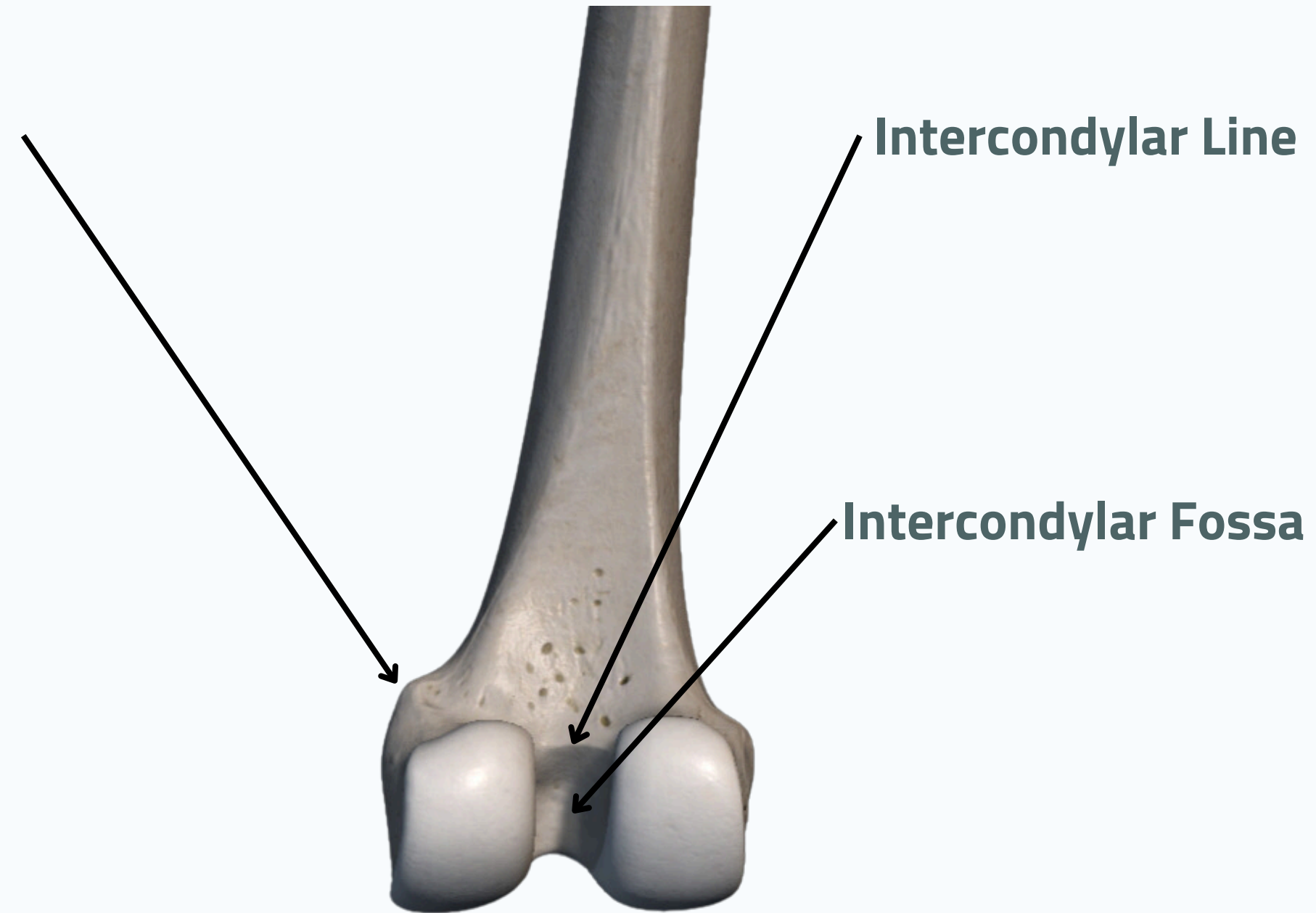

Posterior

OSTEOLOGY



PATELLA



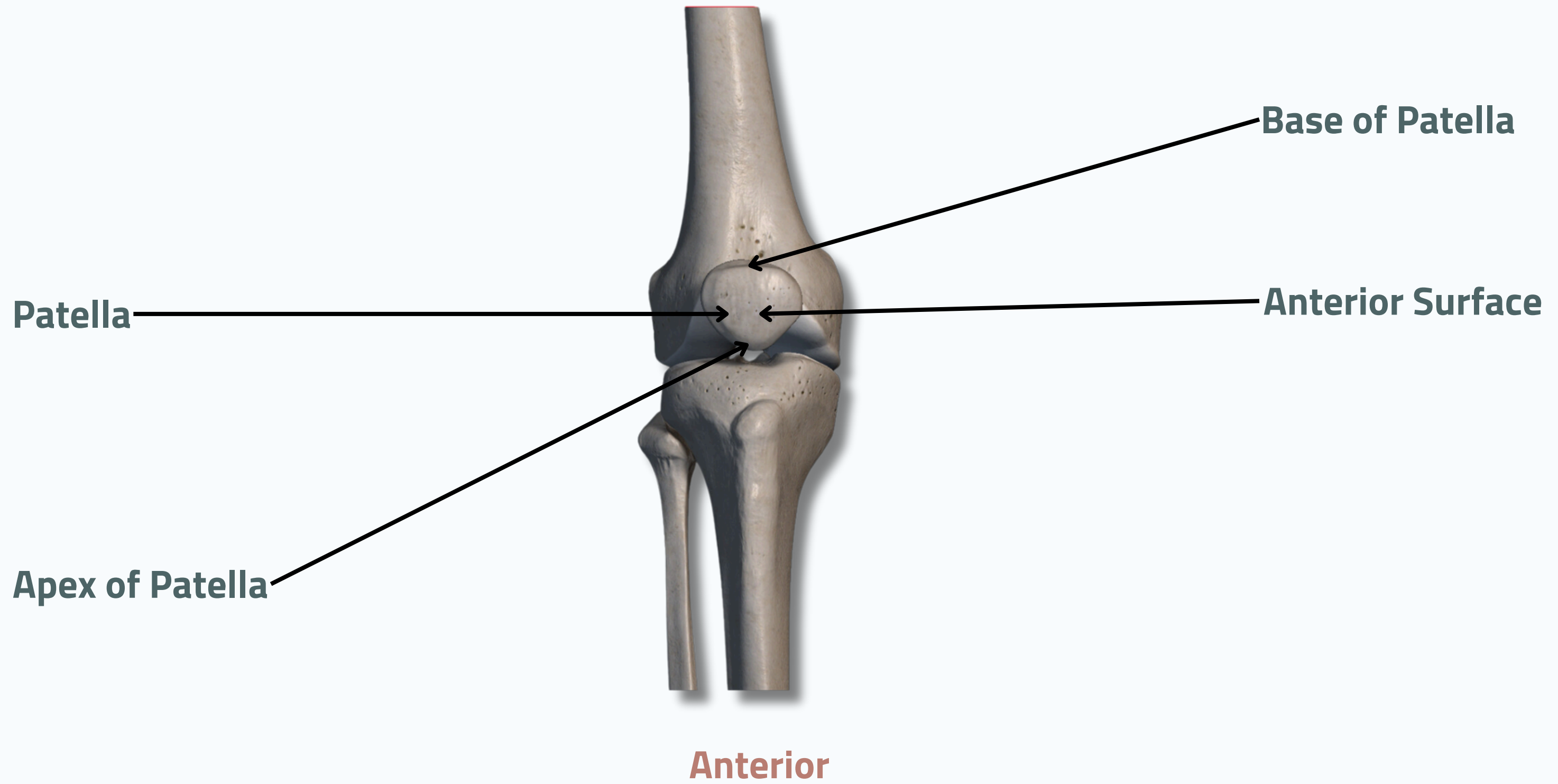

OSTEOLOGY

PATELLA

Base of Patella

Anterior Surface

Apex of Patella

Anterior

Lateral Articular Surface



Medial Articular Surface

Posterior

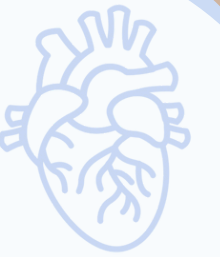

FEMUR

Knee Joint

Formed By :

- **Femur**
- **Tibia**
- **Patella**



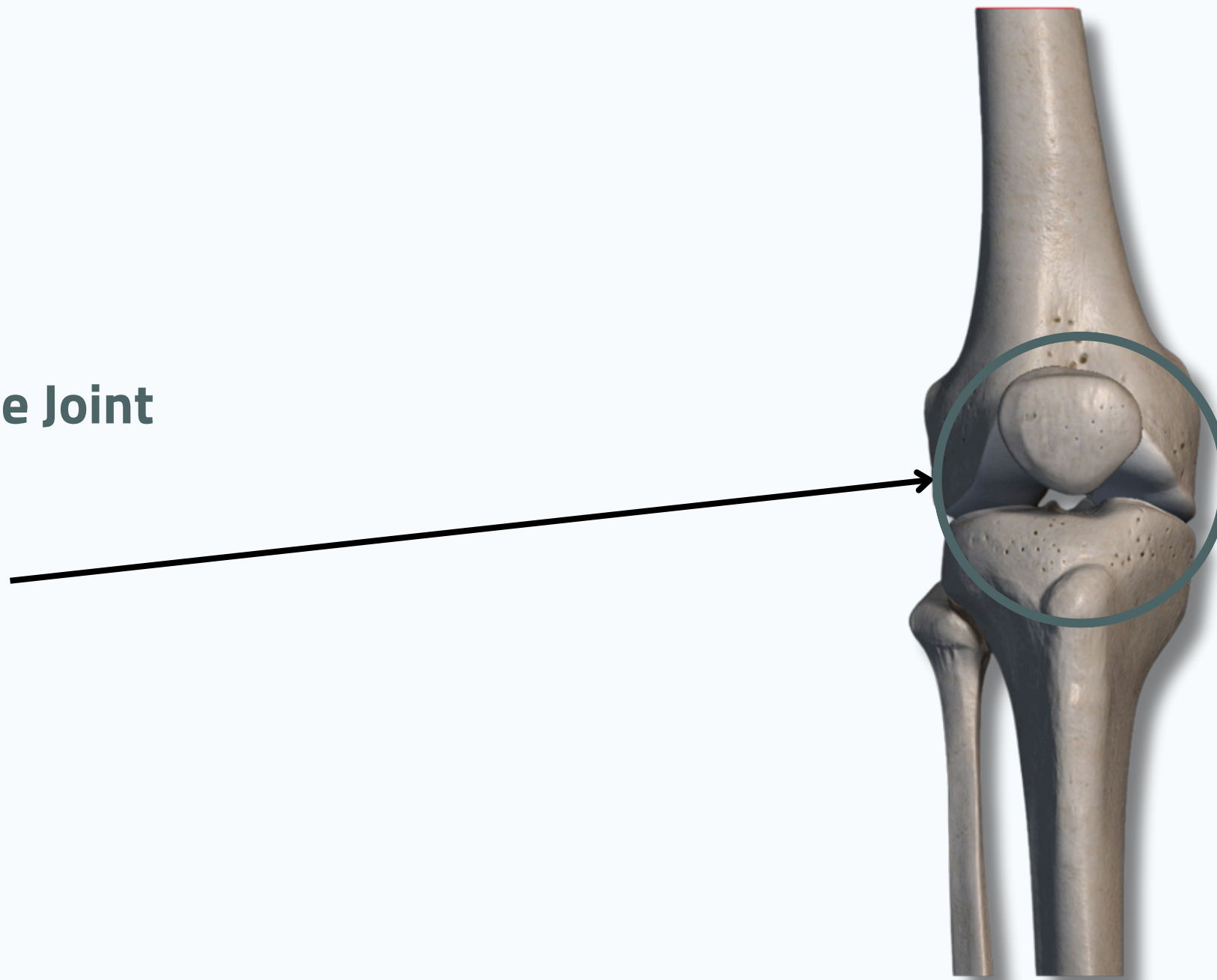

Anterior

THANK YOU

EDITED BY



SATURN
MEDIC



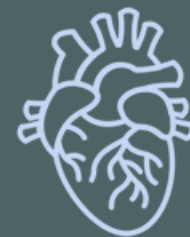

ARECH

© ALL COPYRIGHT ARE RESERVED FOR
SATURN MEDIC AND ARECH

WWW.SATURNMEDIC.COM