

ANATOMY OF LOWER LIMB

PRACTICAL LECTURE - 3 - OSTEOLOGY / PART 3 TIBIA+FIBULA

EDITED BY



SATURN
MEDIC



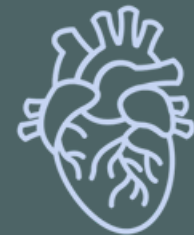

ARECH



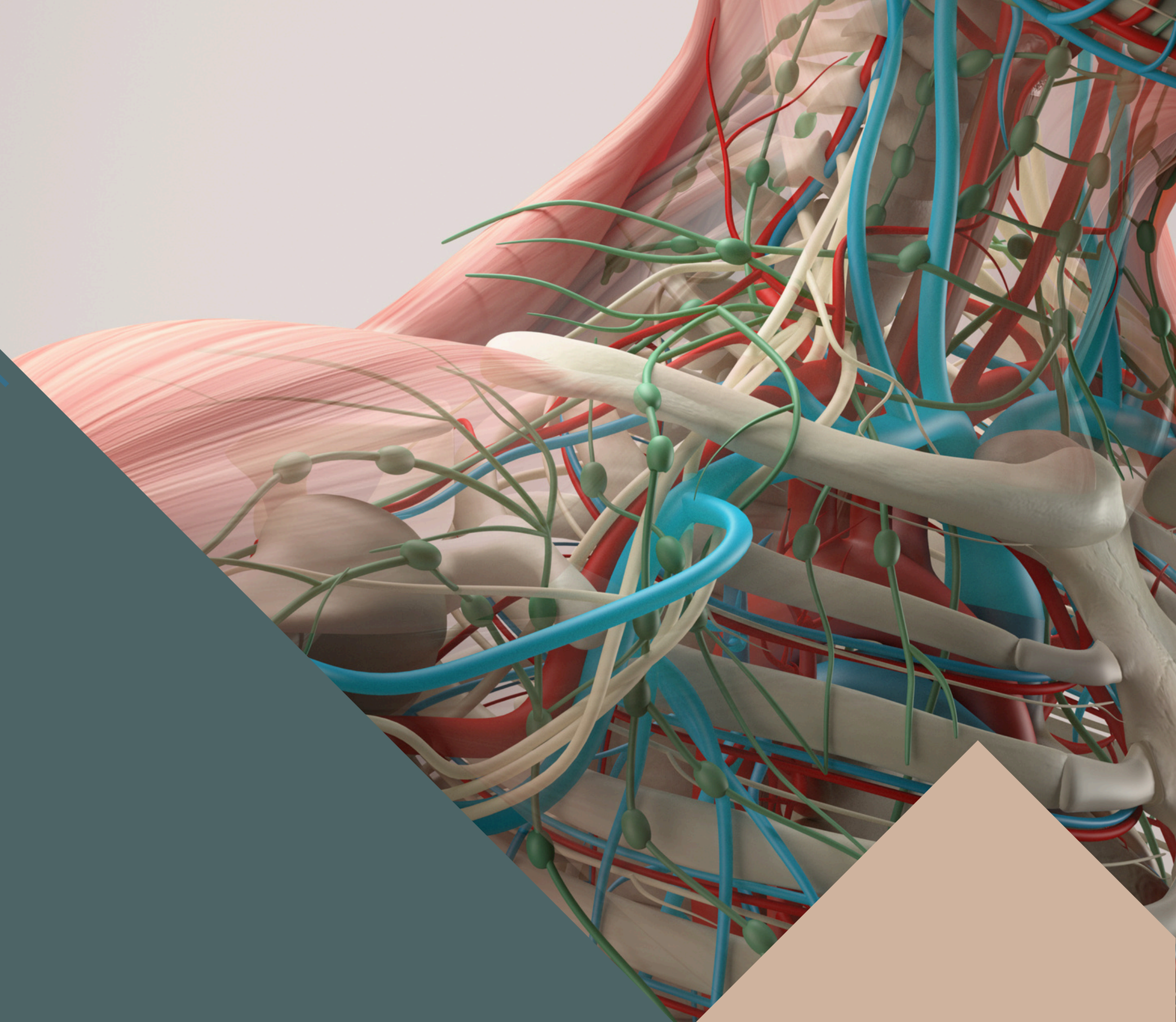

© ALL COPYRIGHT ARE RESERVED FOR
SATURN MEDIC AND ARECH

WWW.SATURNMEDIC.COM



OSTEOLOGY

INTRODUCTION



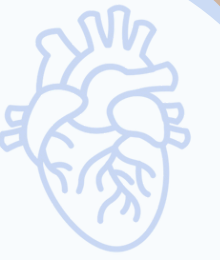

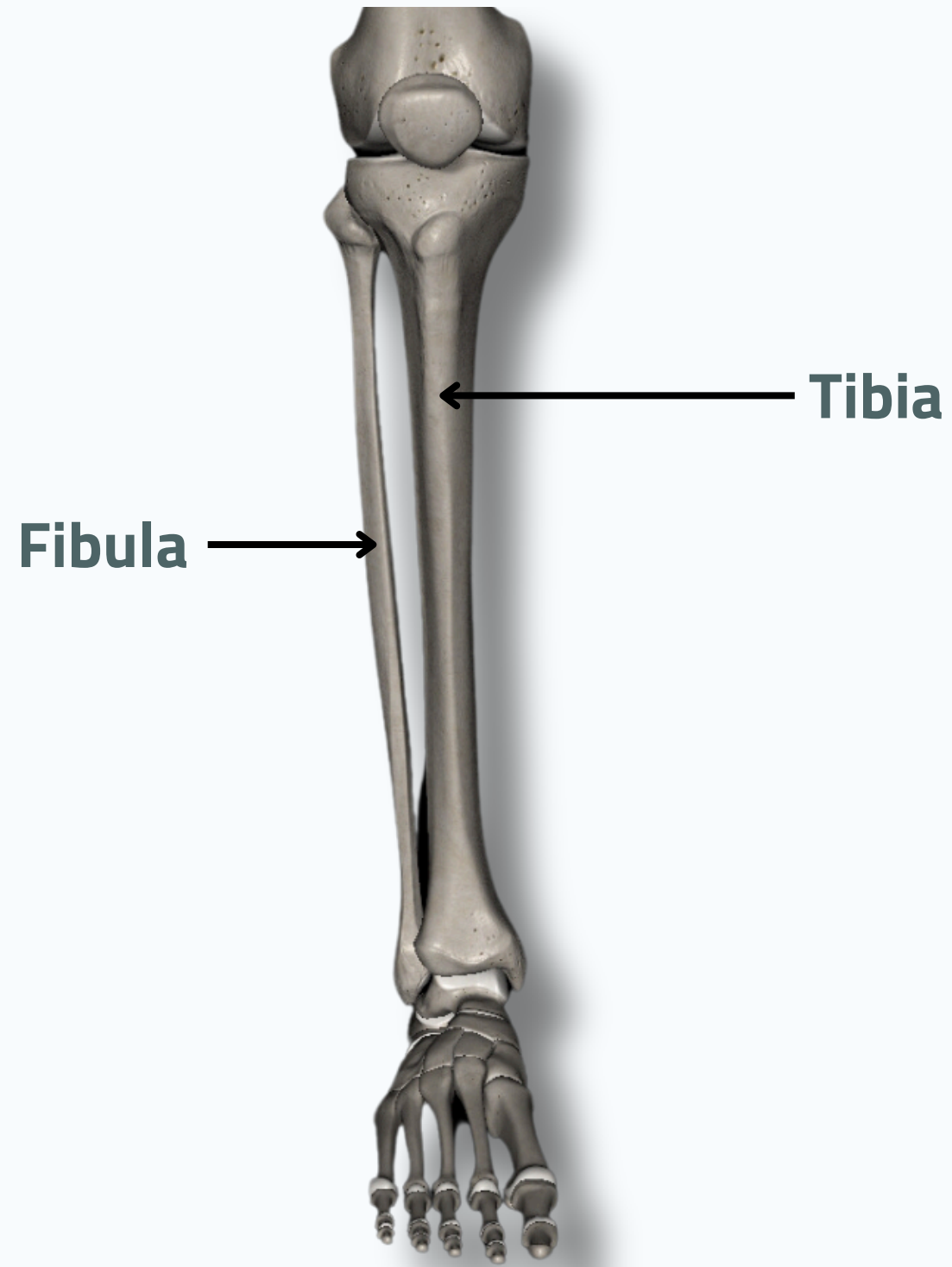

Tibia

Fibula

Anterior



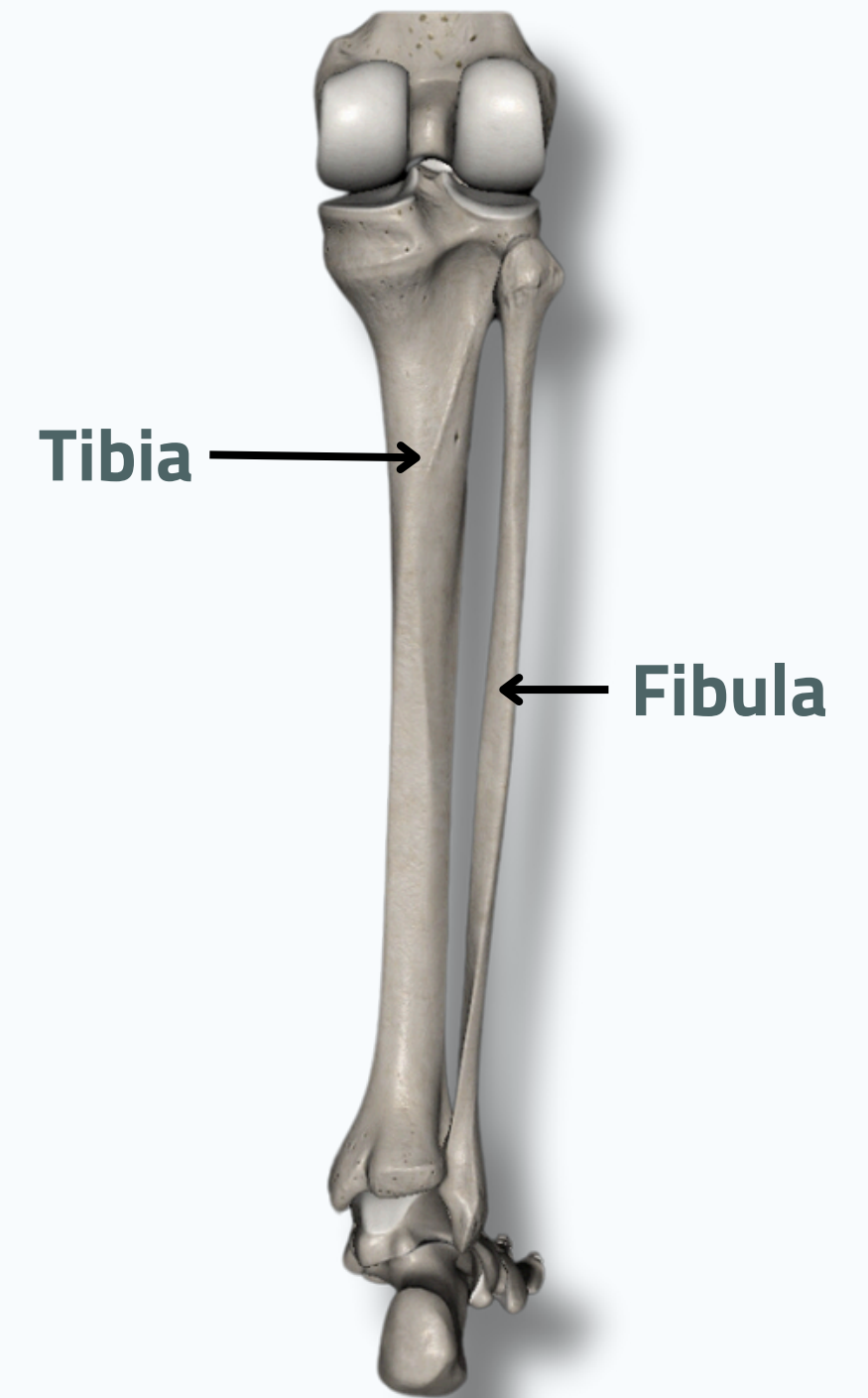

Tibia

Fibula

Posterior

OSTEOLOGY

TIBIA



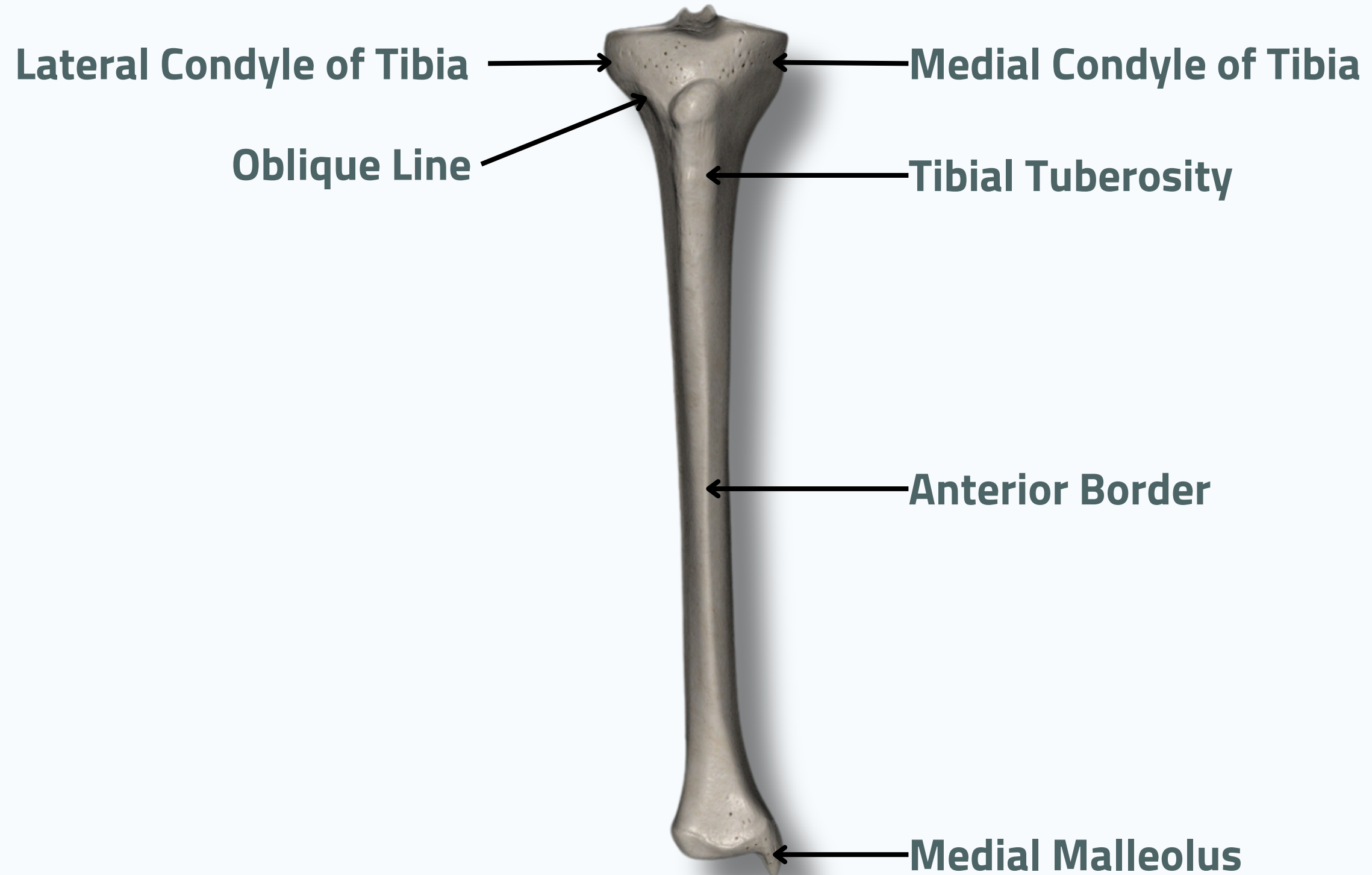

Anterior

OSTEOLOGY

TIBIA



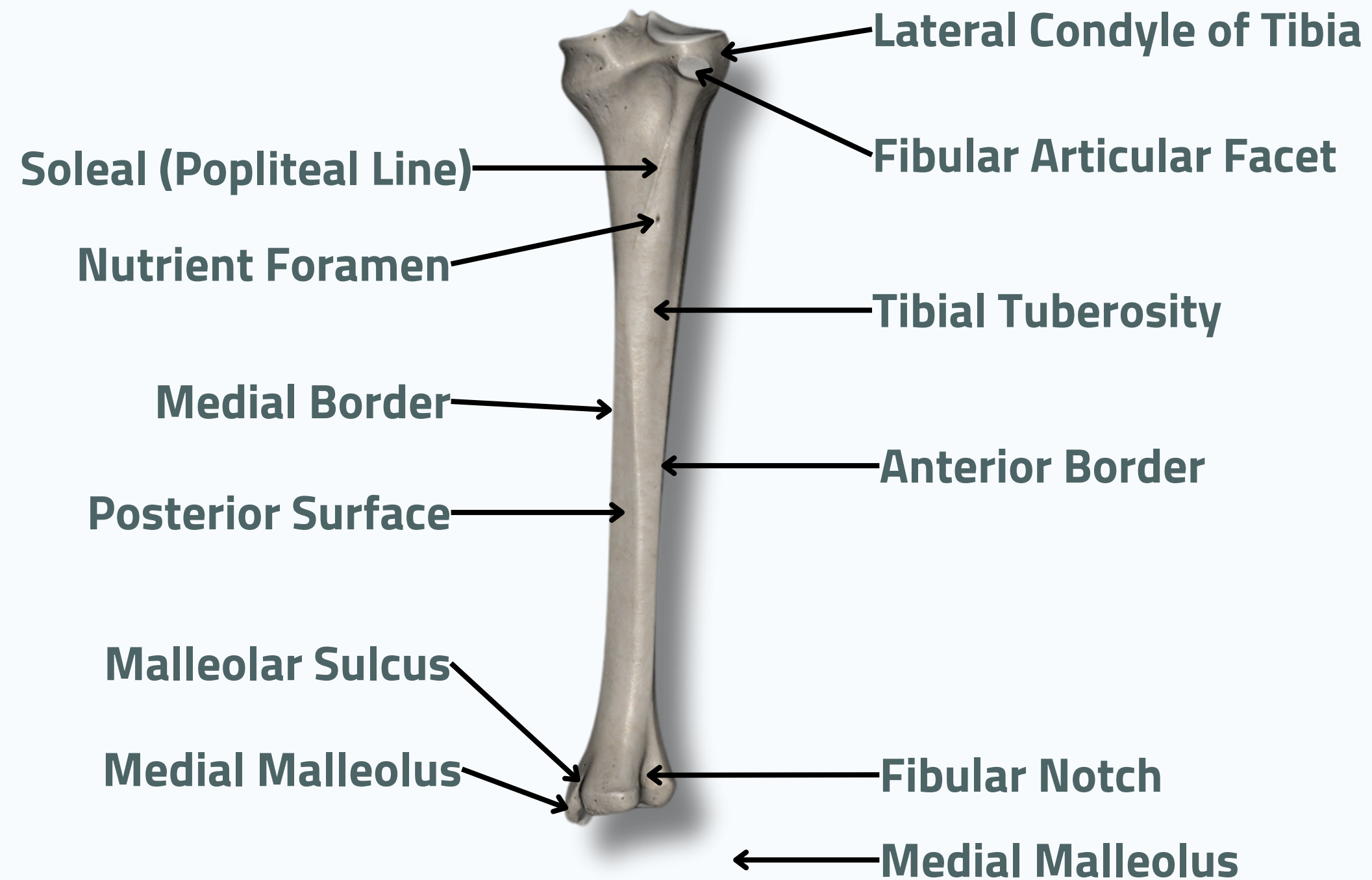

Posterior



OSTEOLOGY



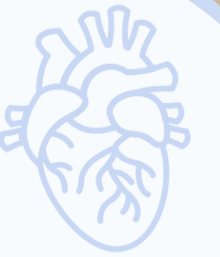

TIBIA



Anterior Border

Medial Surface



Medial Border

Anteromedial



Interosseous Border



Lateral Surface



Anterior Border

Anterolateral



OSTEOLOGY

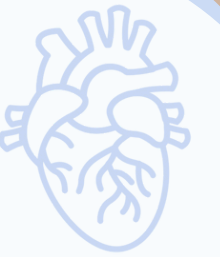

TIBIA



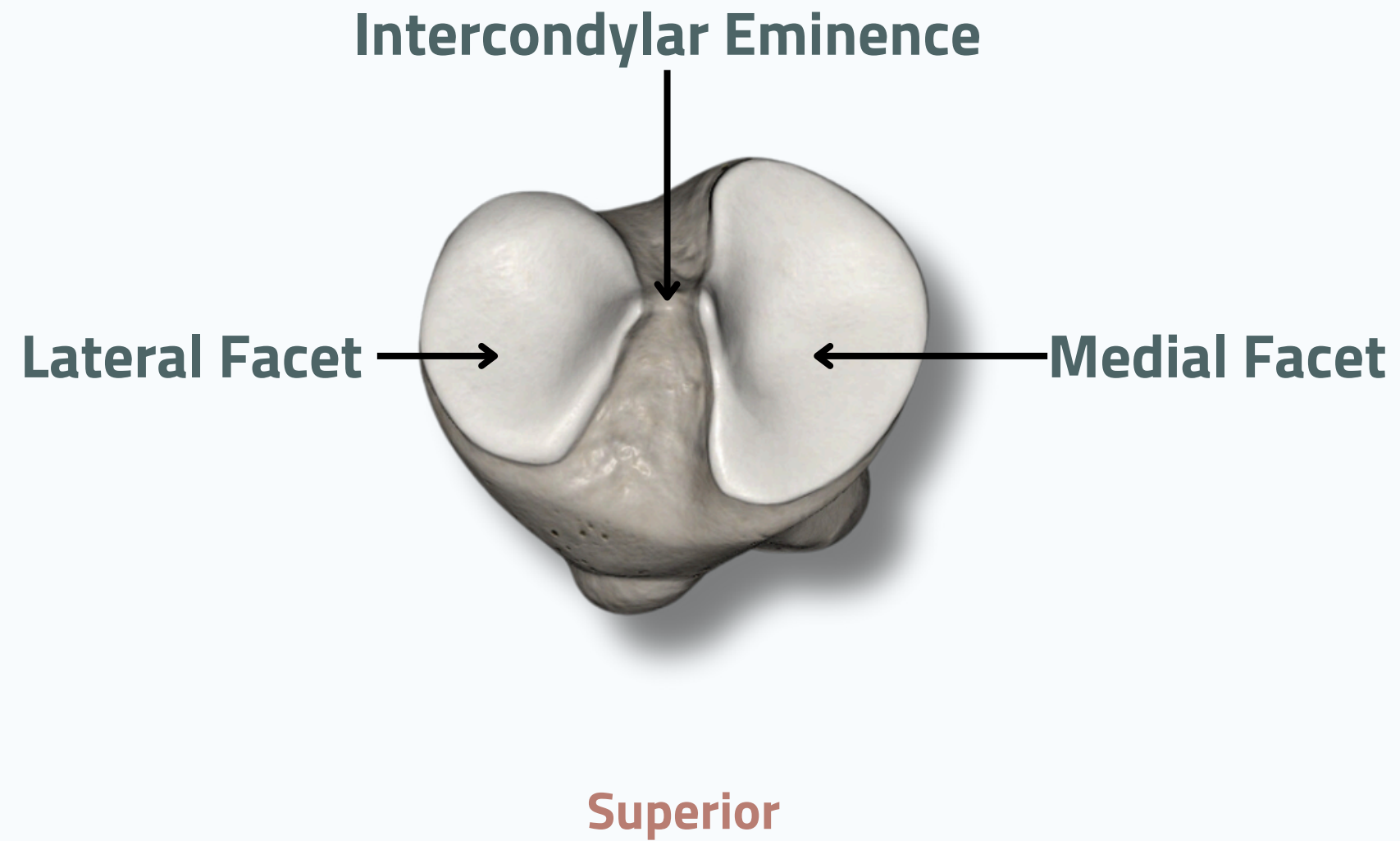

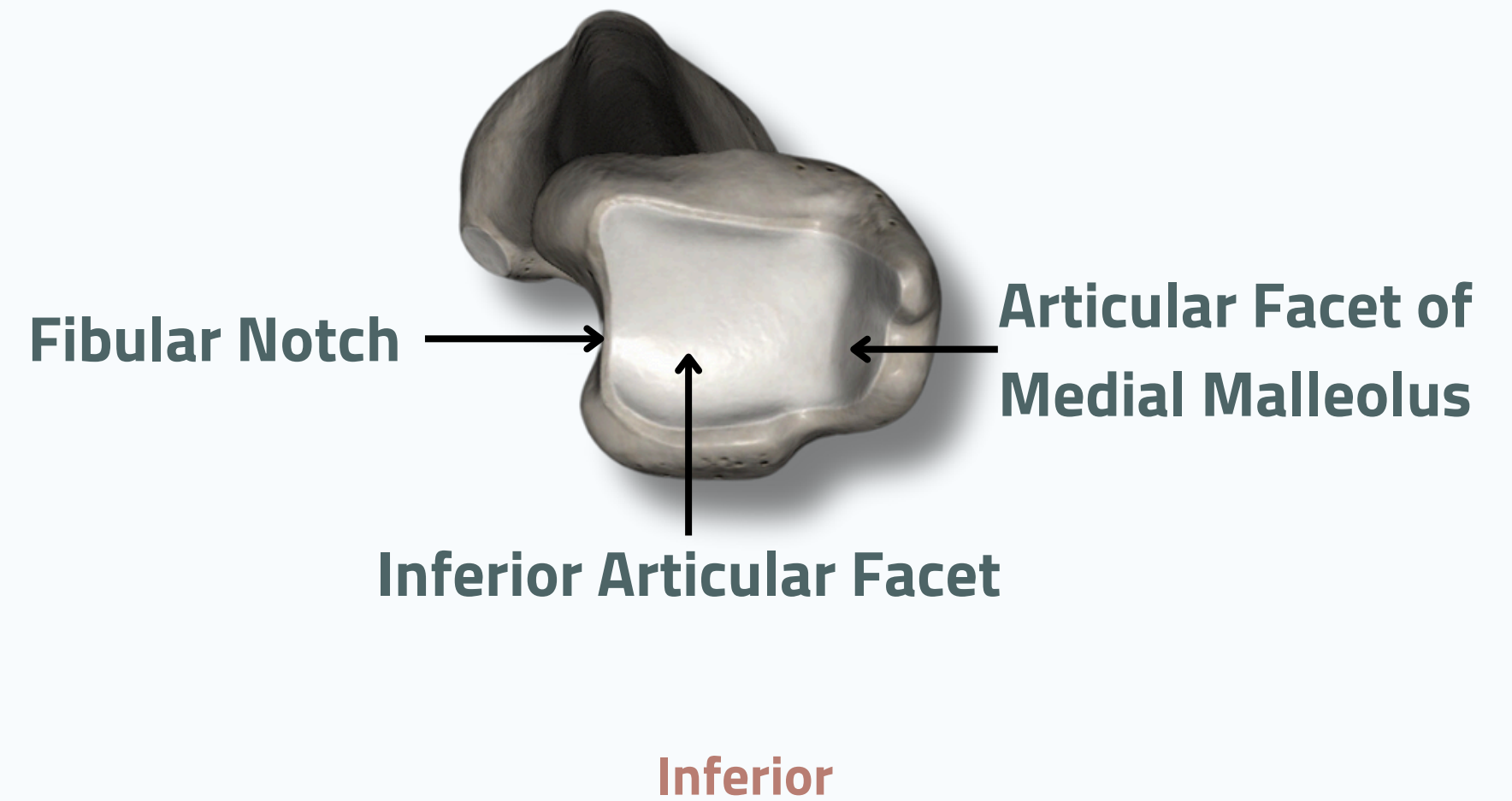

OSTEOLOGY

FIBULA



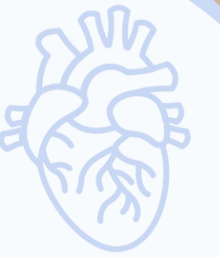

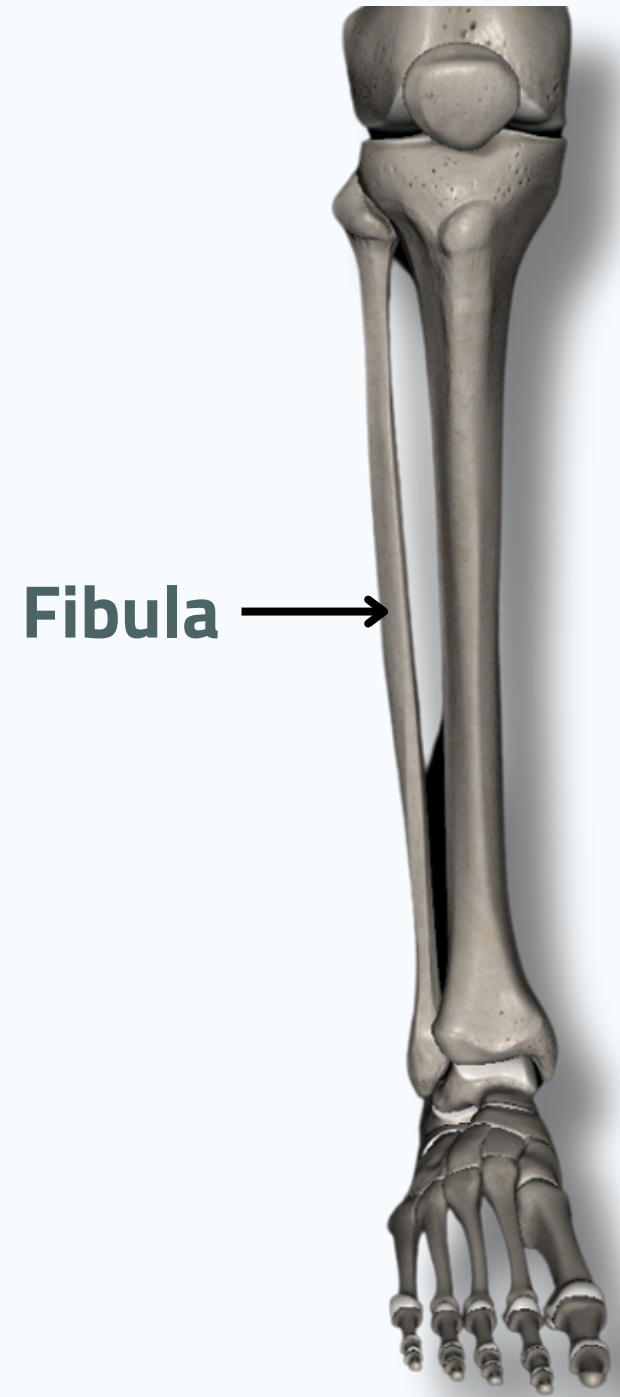

Fibula →

Anterior



← Fibula

Posterior



OSTEOLOGY



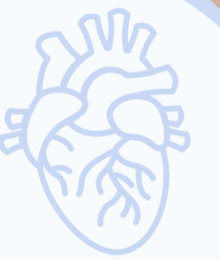

FIBULA



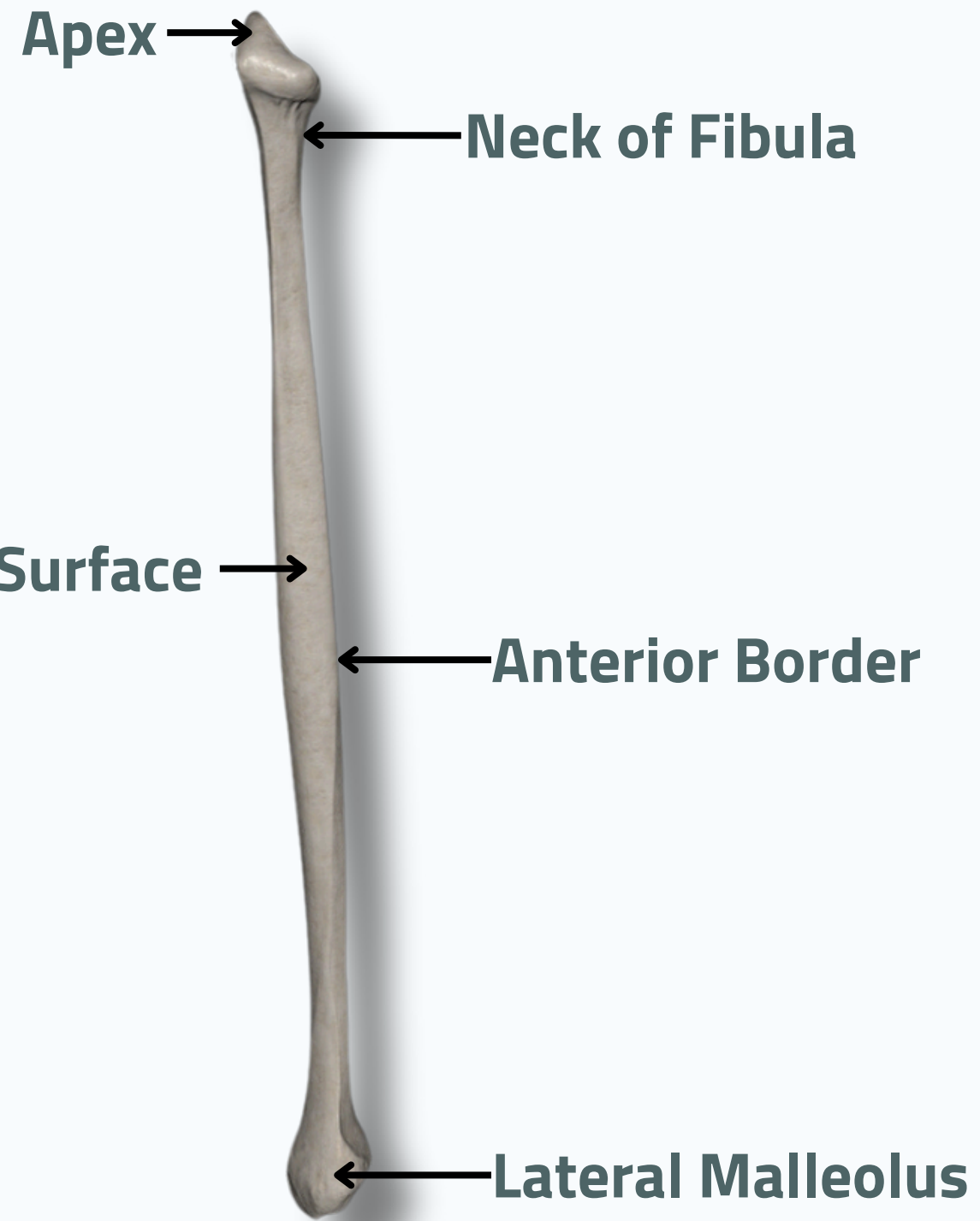

Anterior



Posterior

OSTEOLOGY

FIBULA



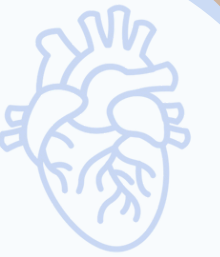

← **Lateral Surface**

Lateral

Articular Facet for Tibia →

← **Neck of Fibula**

Interosseous Border →

← **Medial Surface**

← **Medial Crest**

Articular Surface of Lateral Malleolus →

← **Molleolar Fossa**

Medial

FIBULA



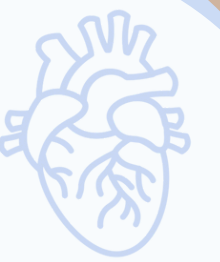

Inferior



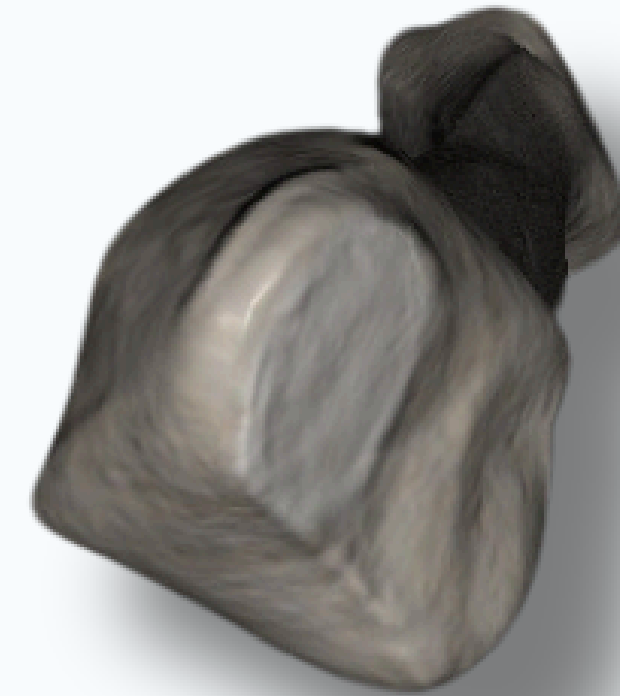

Superior

THANK YOU

EDITED BY



SATURN
MEDIC



ARECH

© ALL COPYRIGHT ARE RESERVED FOR
SATURN MEDIC AND ARECH

WWW.SATURNMEDIC.COM