

ANATOMY OF LOWER LIMB

PRACTICAL LECTURE - 15 - BLOOD VESSELS

EDITED BY



SATURN
MEDIC



ARECH

© ALL COPYRIGHT ARE RESERVED FOR
SATURN MEDIC AND ARECH

WWW.SATURNMEDIC.COM





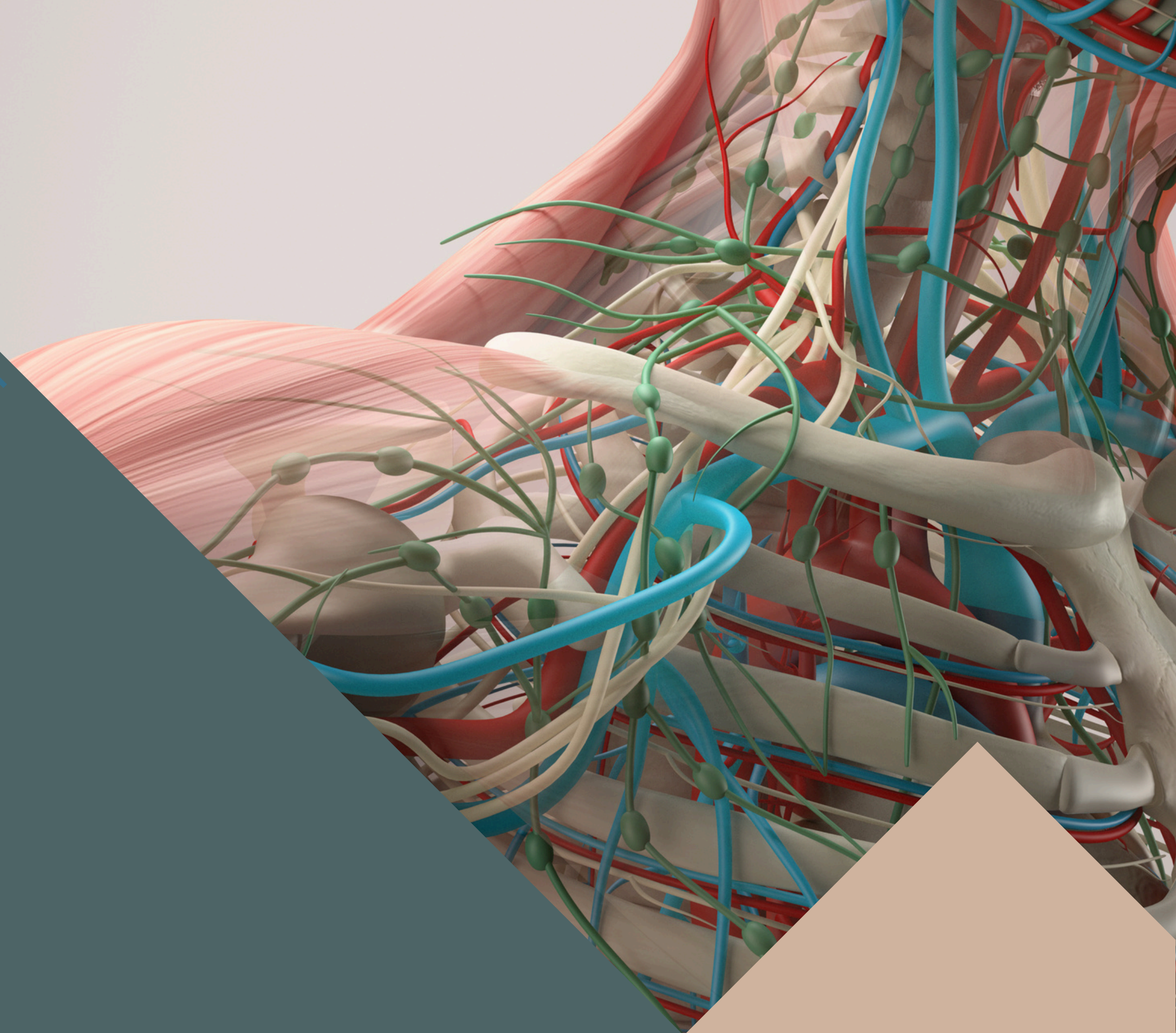

BLOOD VESSELS



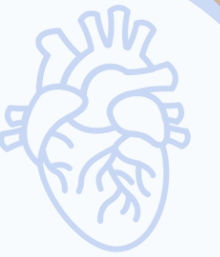

VENOUS SYSTEM

Great Saphenous Vein

Femoral Vein



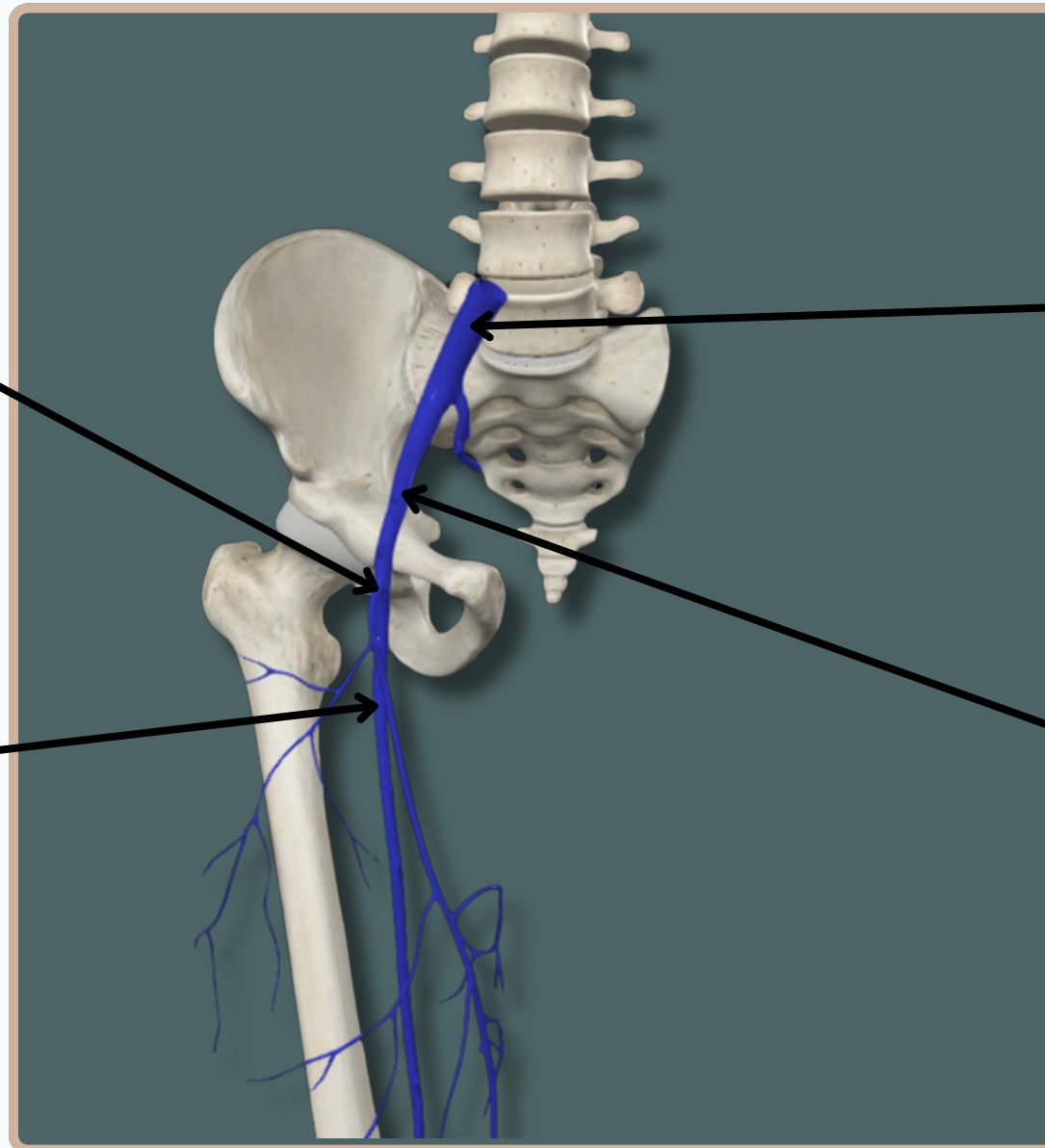

Common Iliac Vein

Right and Left Common Iliac Veins
Continues as Inferior Vena Cava At
The Level of **L5**

External Iliac Vein

Anterior View

BLOOD VESSELS



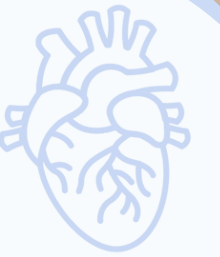

VENOUS SYSTEM

Great Saphenous Vein
Passes Through The Great
Saphenous Opening



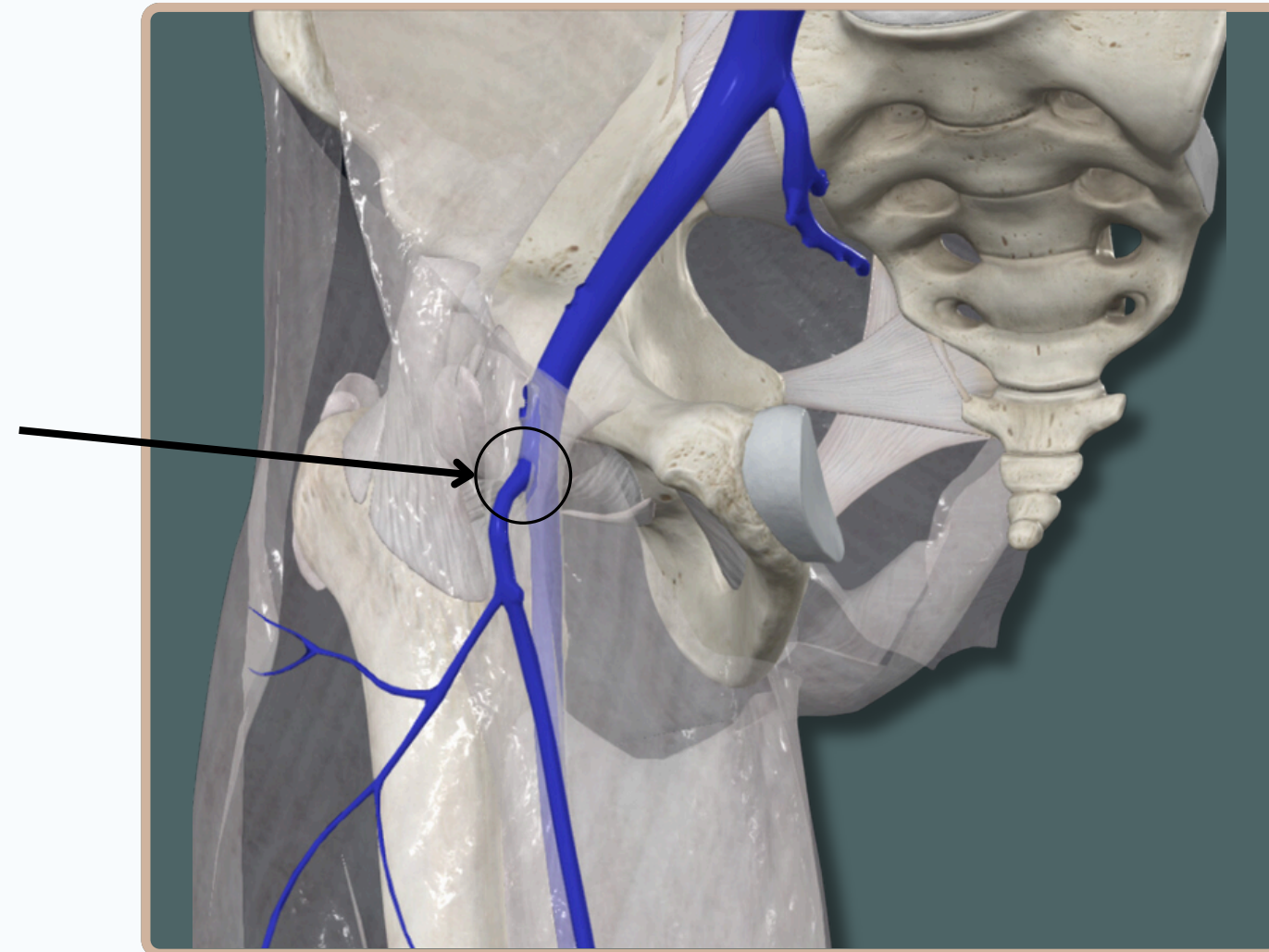

Anterior View

BLOOD VESSELS

VENOUS SYSTEM



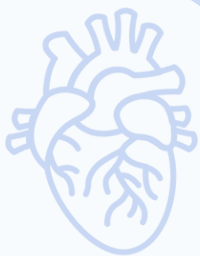

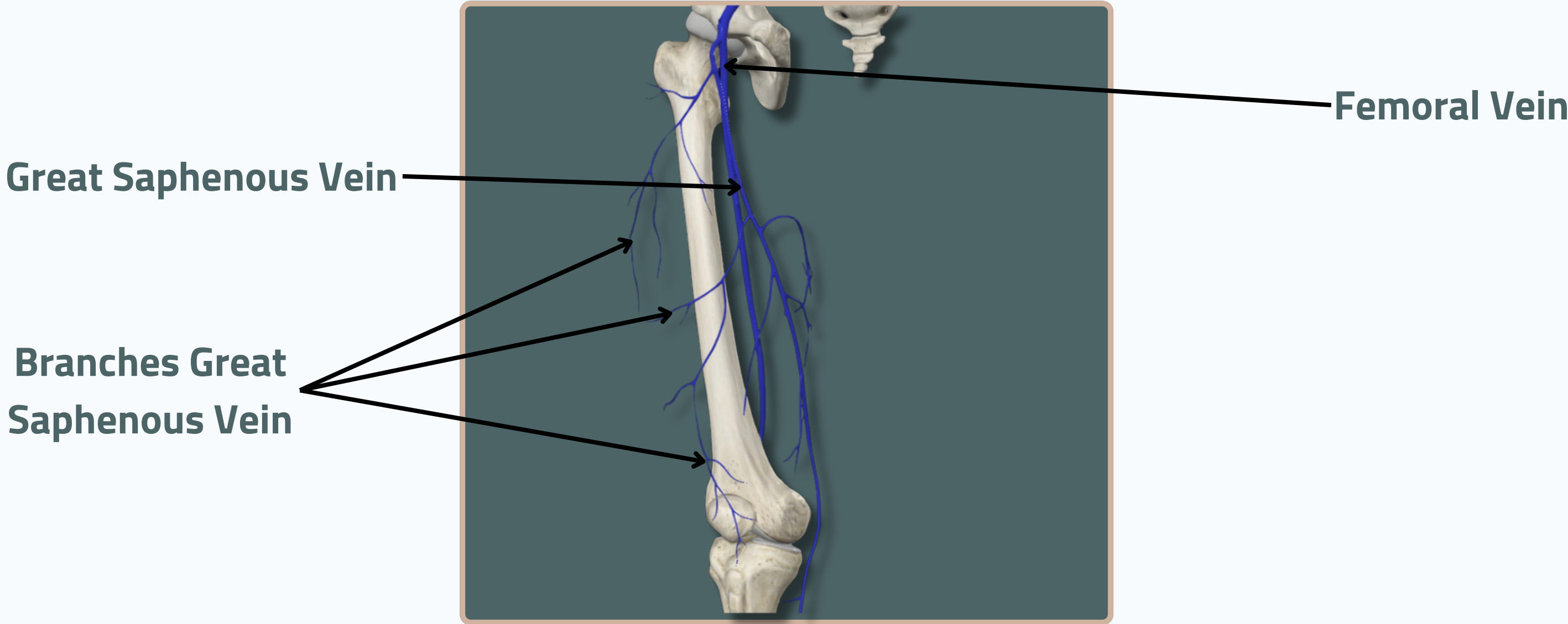

Anterior View

BLOOD VESSELS

VENOUS SYSTEM



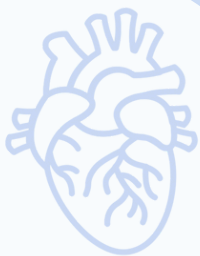

Great Saphenous Vein



Femoral Vein



Popliteal Vein



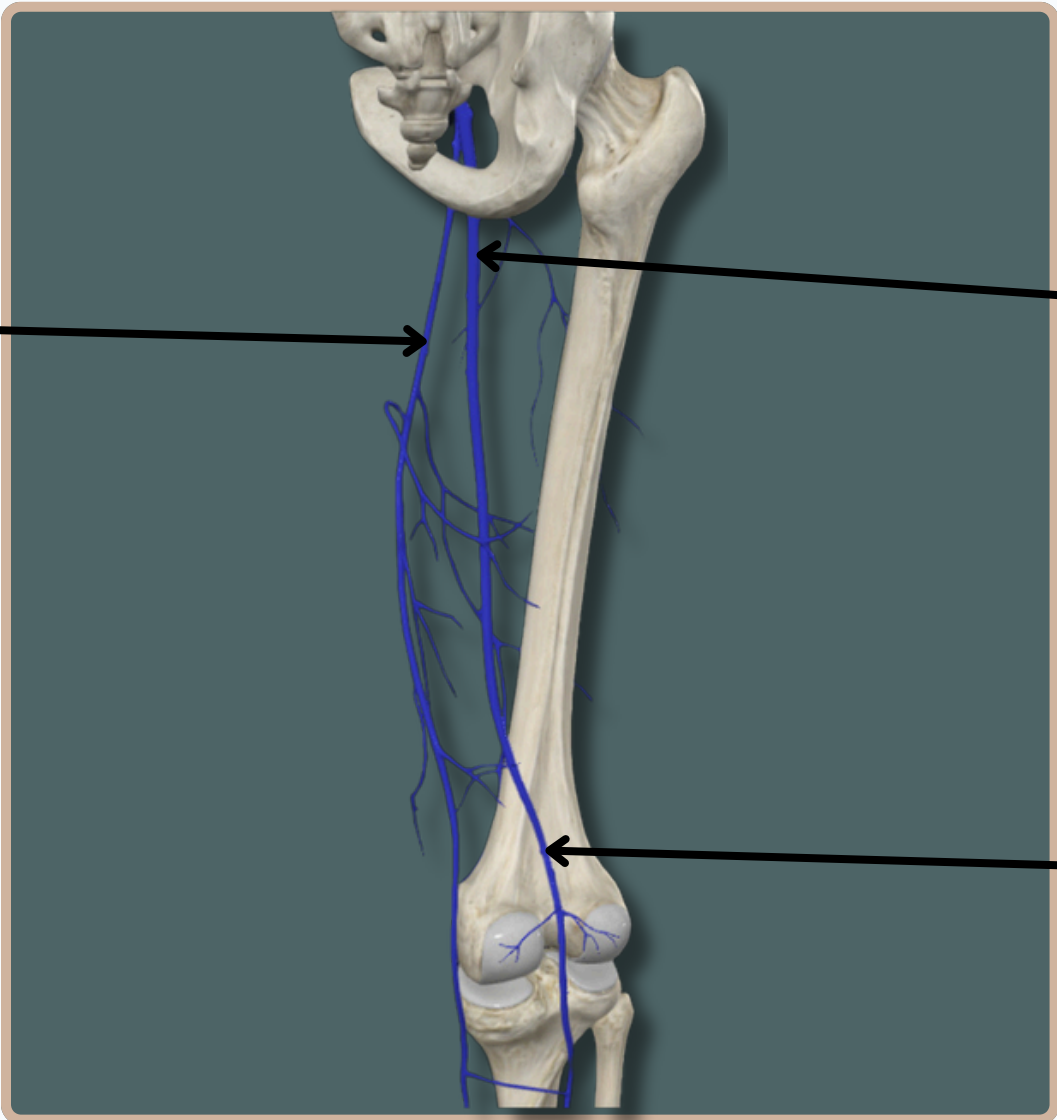

Posterior View

BLOOD VESSELS

VENOUS SYSTEM



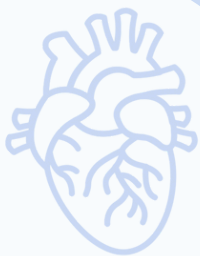

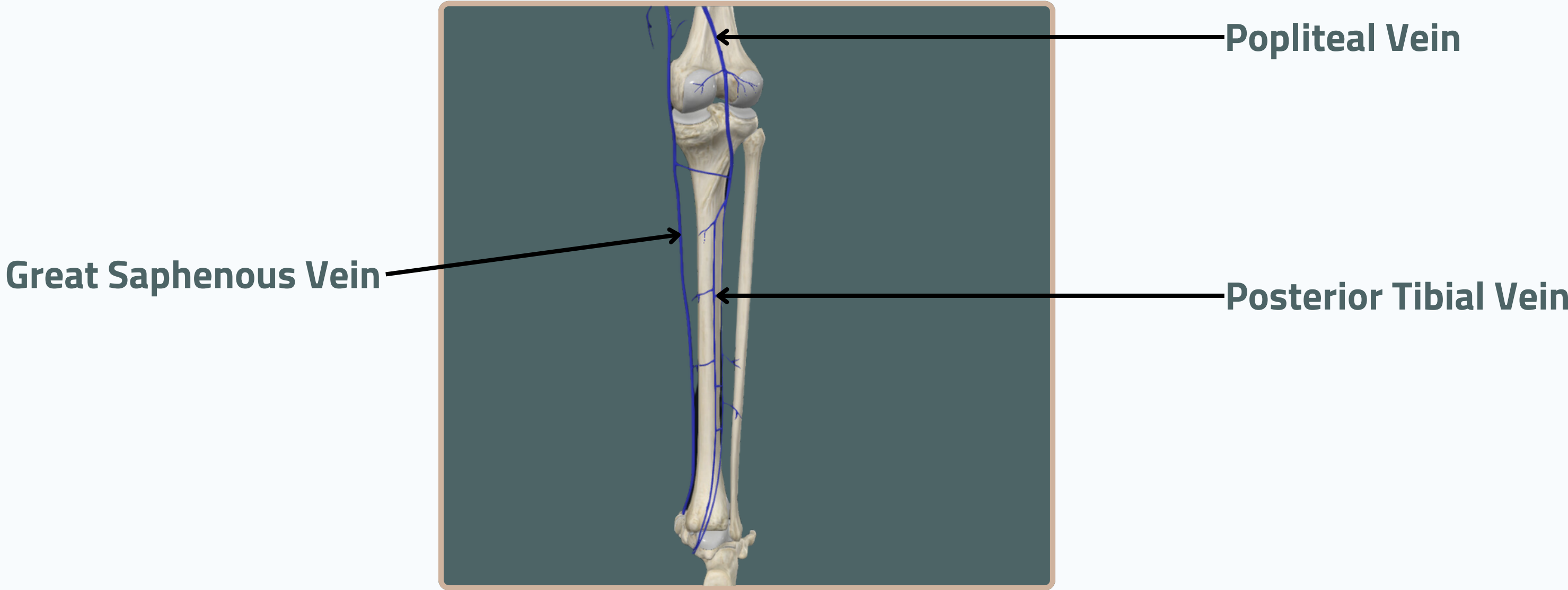

Posterior View

BLOOD VESSELS

VENOUS SYSTEM



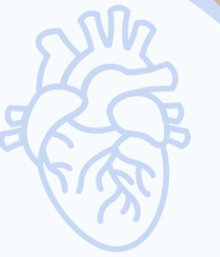

Anterior Tibial Vein



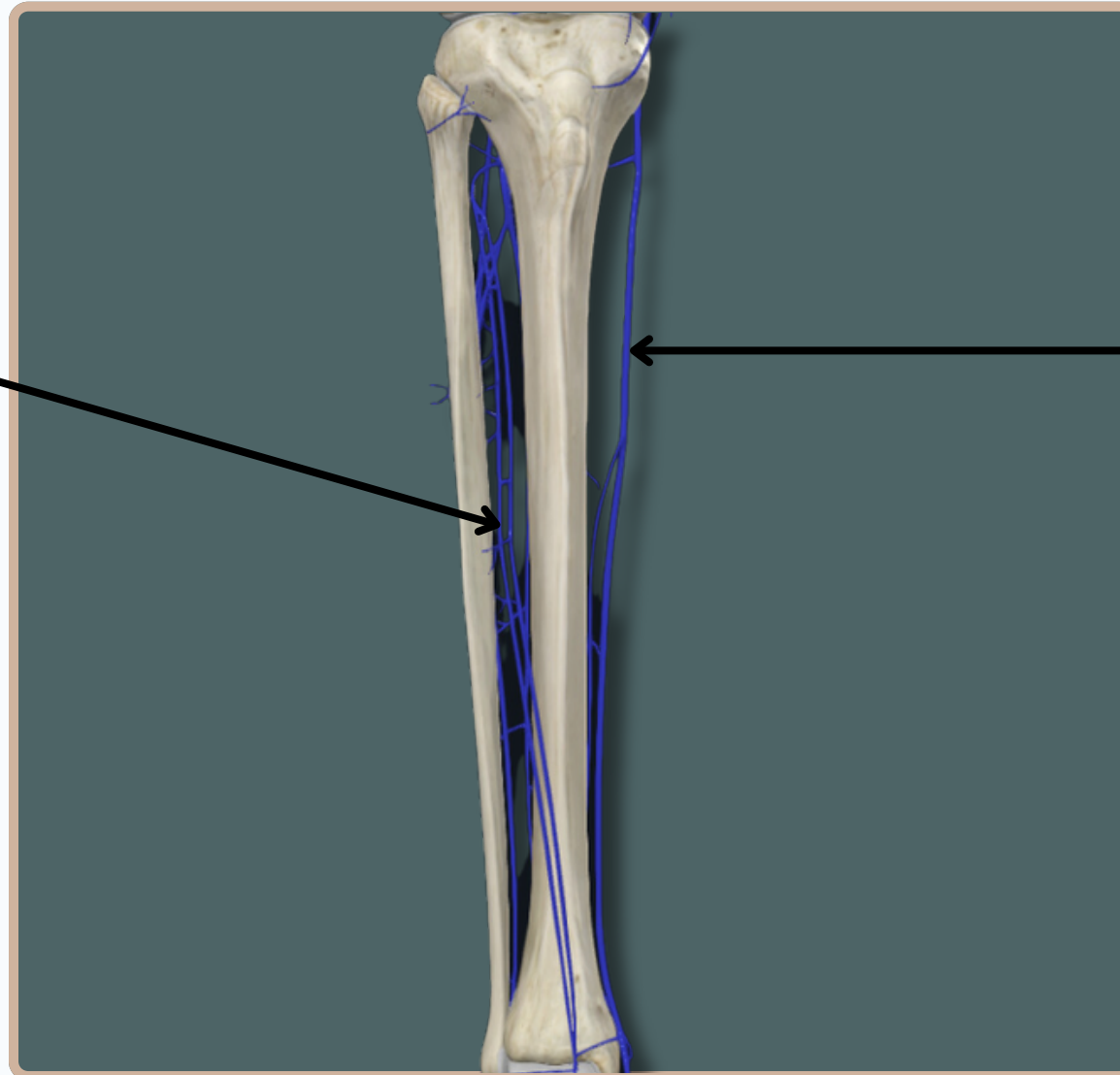

Great Saphenous Vein

Anterior View





BLOOD VESSELS



VENOUS SYSTEM

Lateral Marginal Vein of Foot

Medial Marginal Vein of Foot

Dorsal Venous Arch of Foot



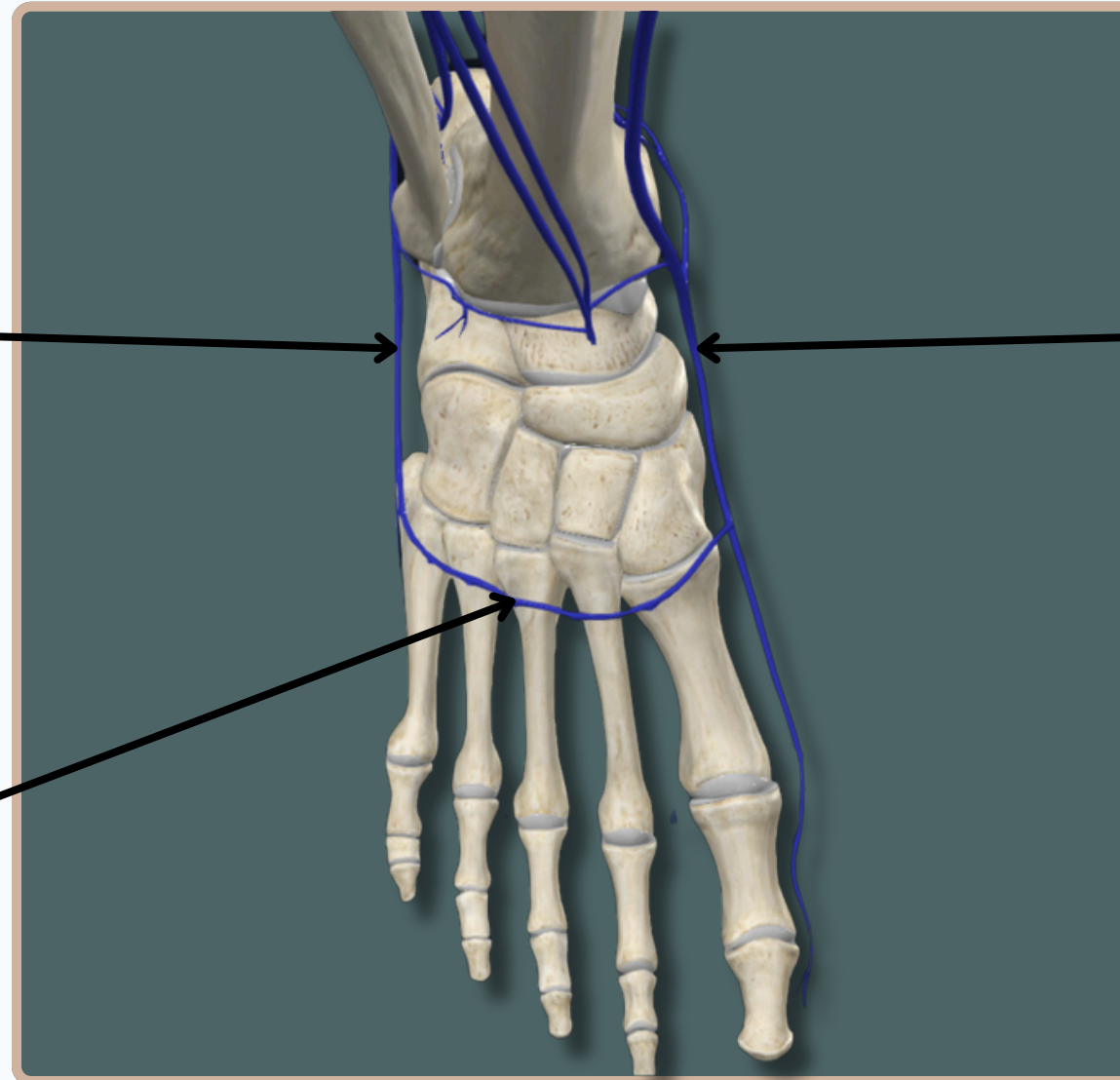

Superior View

BLOOD VESSELS

VENOUS SYSTEM





Lateral Plantar Vein

Medial Plantar Vein

Plantar Venous Arch



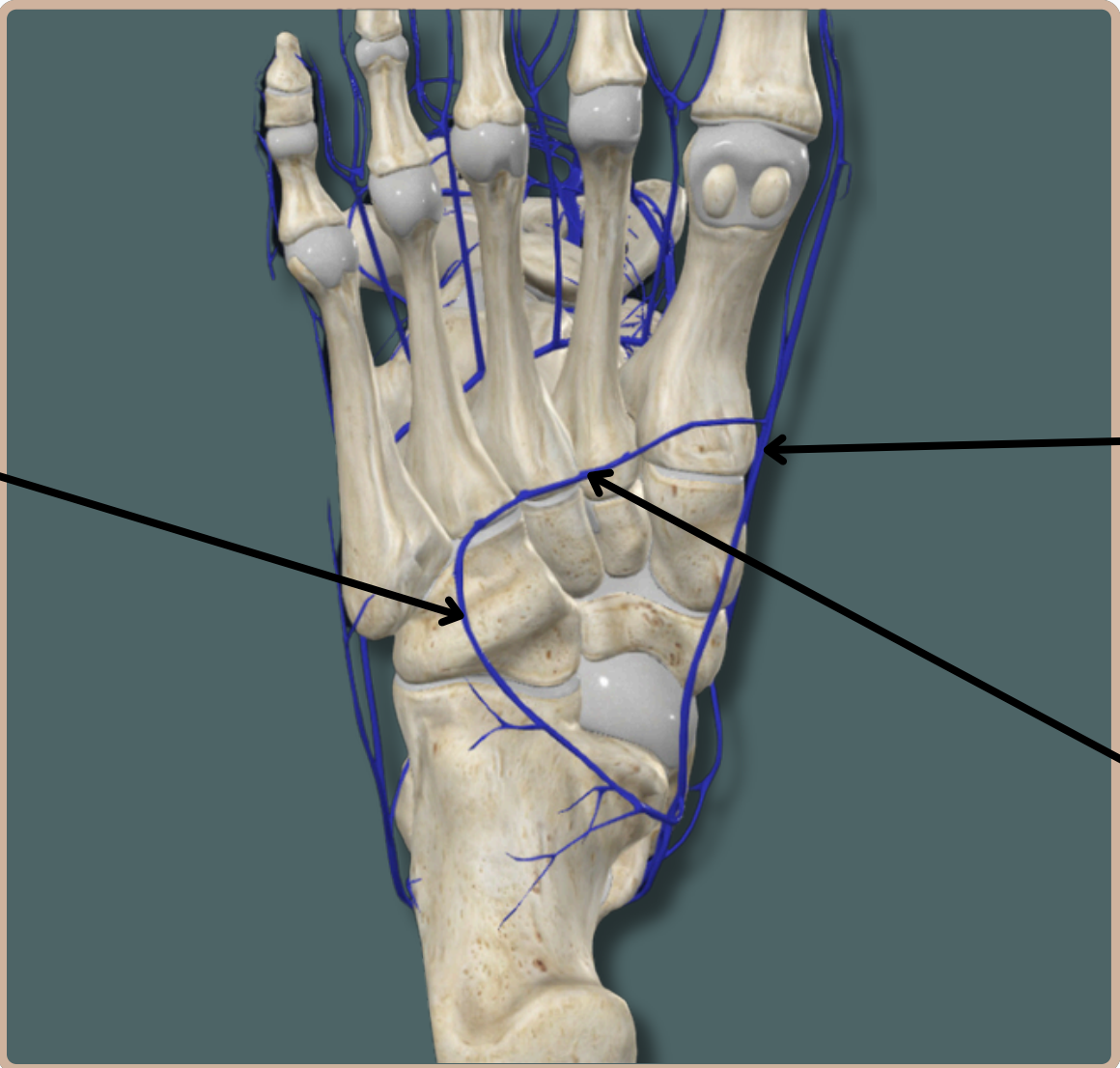

Inferior View



BLOOD VESSELS





ARTERIAL SYSTEM

Femoral Artery

Deep Femoral Artery



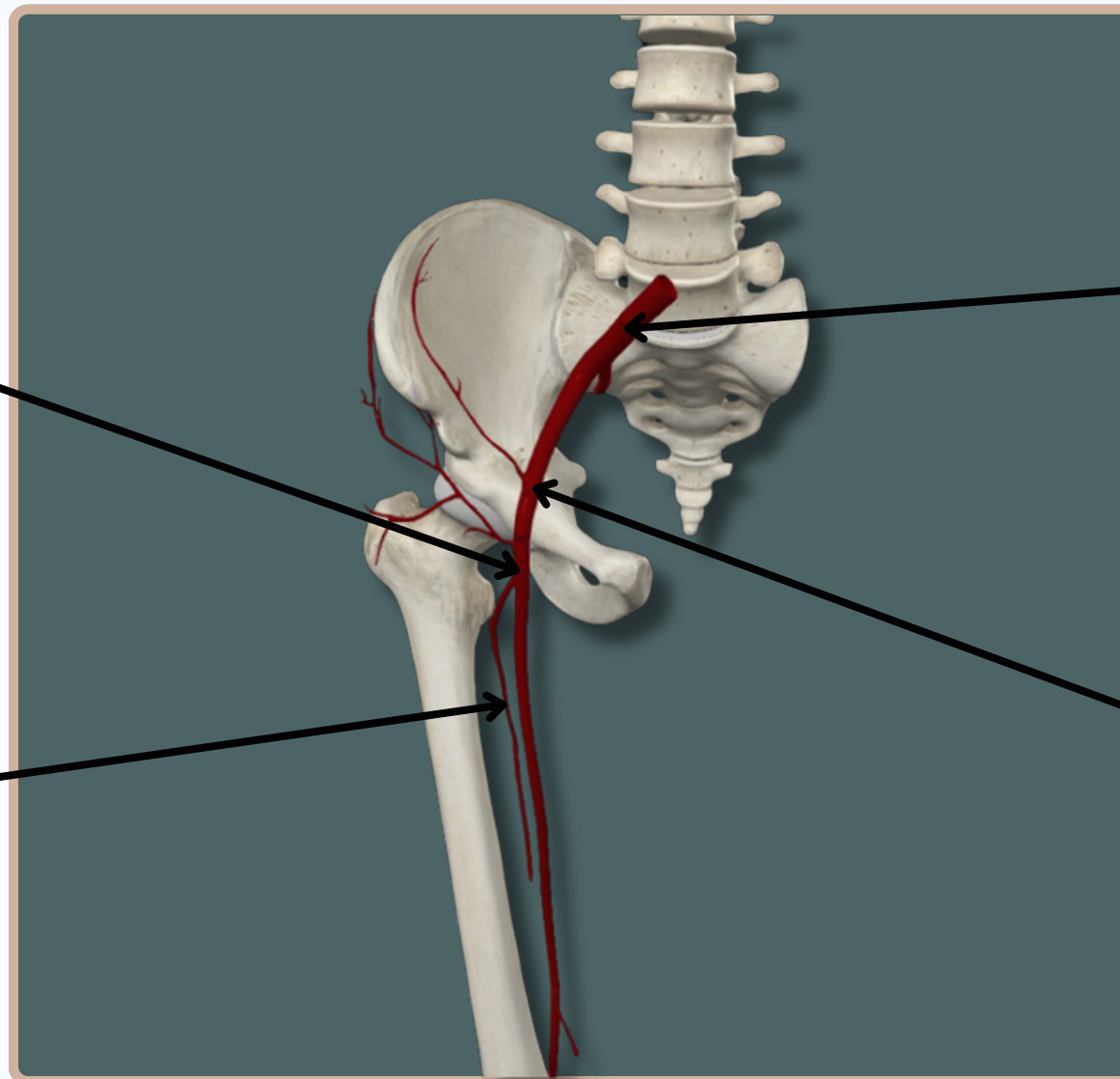

Common Iliac Artery

The Abdominal Aorta Terminates by Bifurcating Into The Left And Right Common Iliac Arteries **L4**

External Iliac Artery

Anterior View

BLOOD VESSELS

ARTERIAL SYSTEM



Lateral Circumflex Femoral Artery

Medial Circumflex Femoral Artery

Femoral Artery

Perforating Femoral Arteries



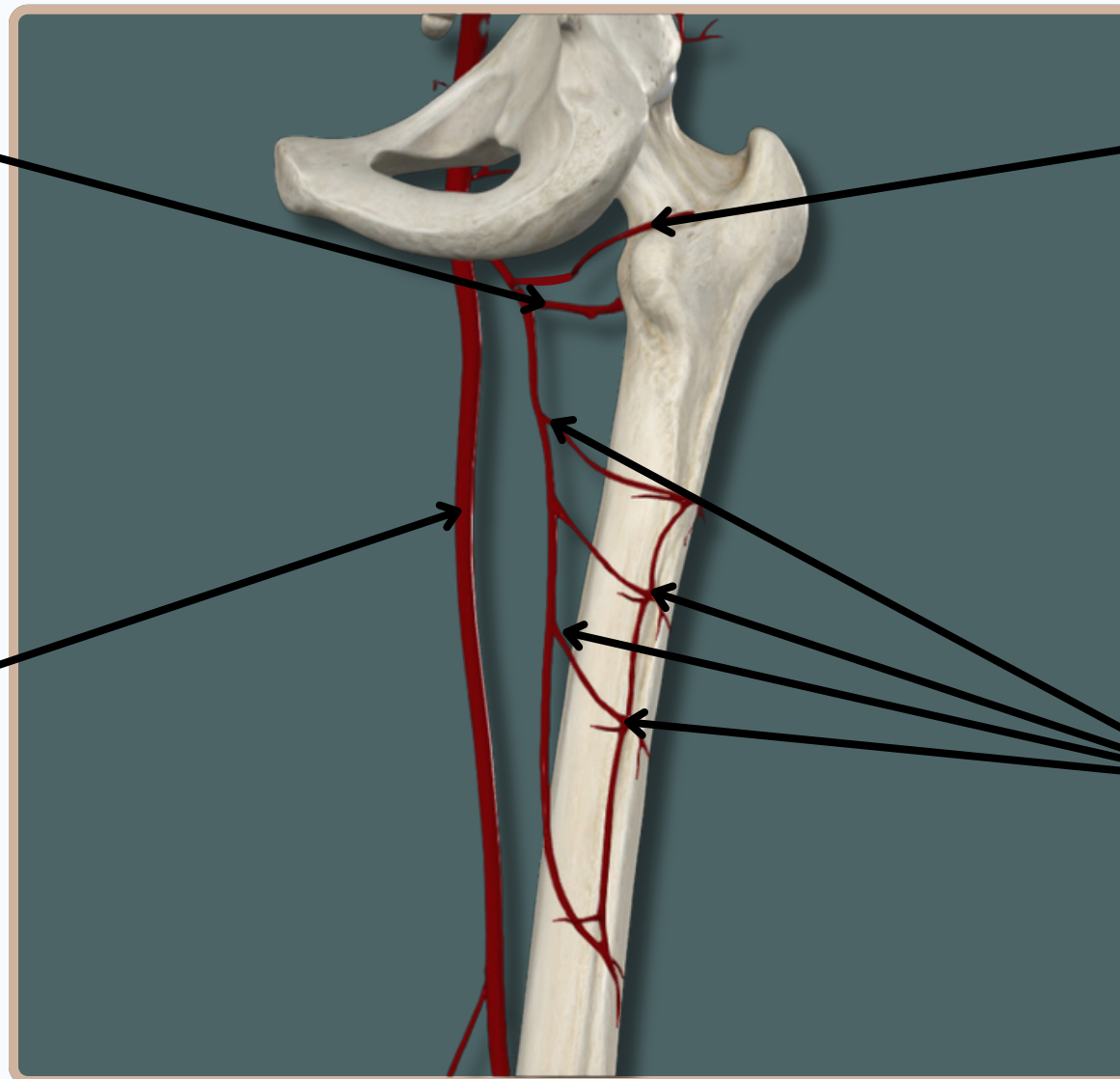

Posterior View

BLOOD VESSELS

ARTERIAL SYSTEM



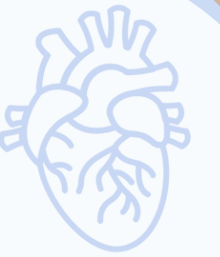

Femoral Artery



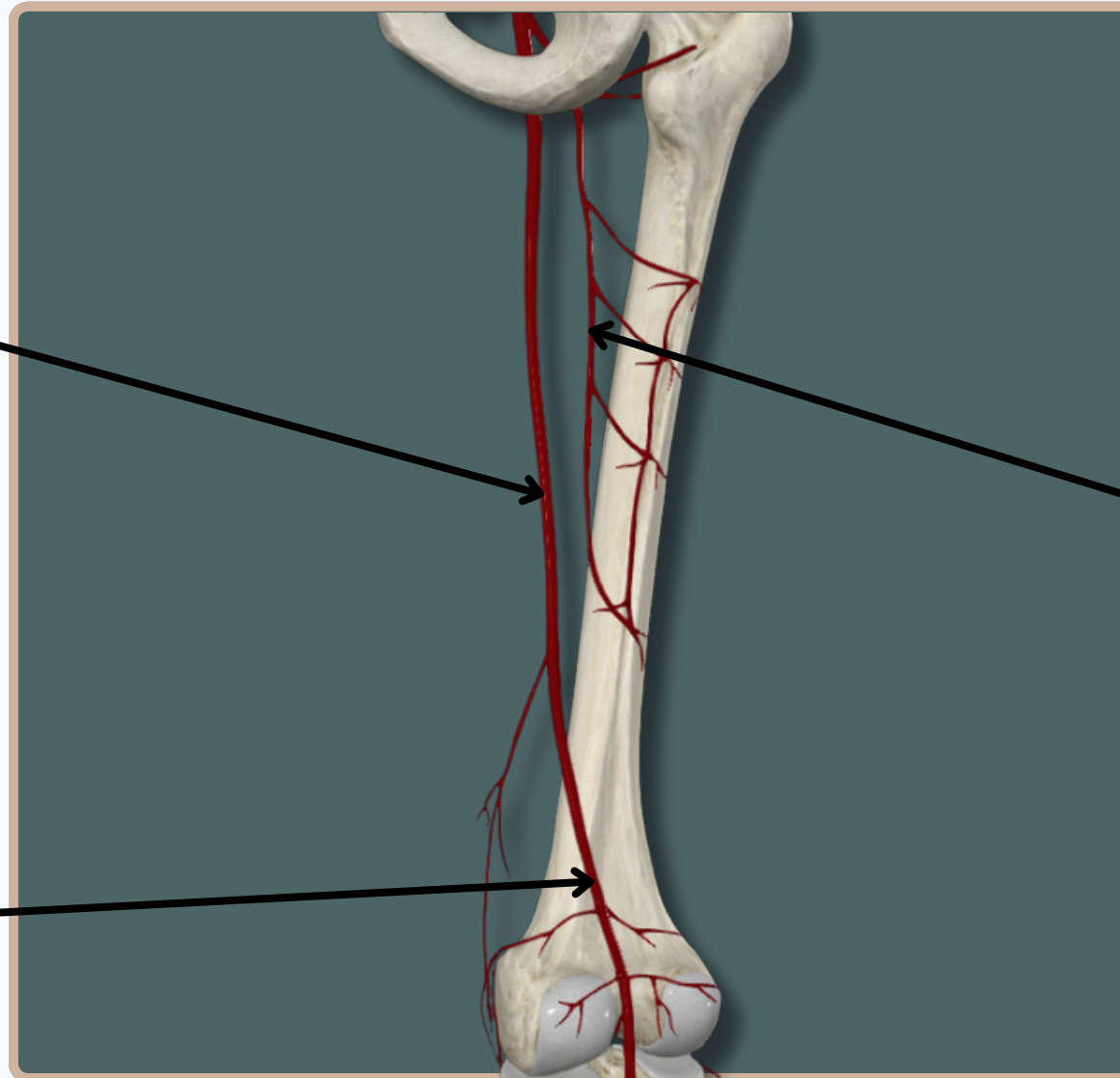

Perforating Femoral Arteries

Popliteal Artery

continuation of the femoral artery
opening in the distal portion of the
adductor magnus muscle

Posterior View





BLOOD VESSELS

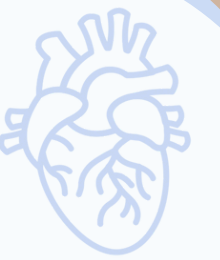

ARTERIAL SYSTEM

Adductor Magnus

Popliteal Artery

continuation of the femoral artery
opening in the distal portion of the
adductor magnus muscle



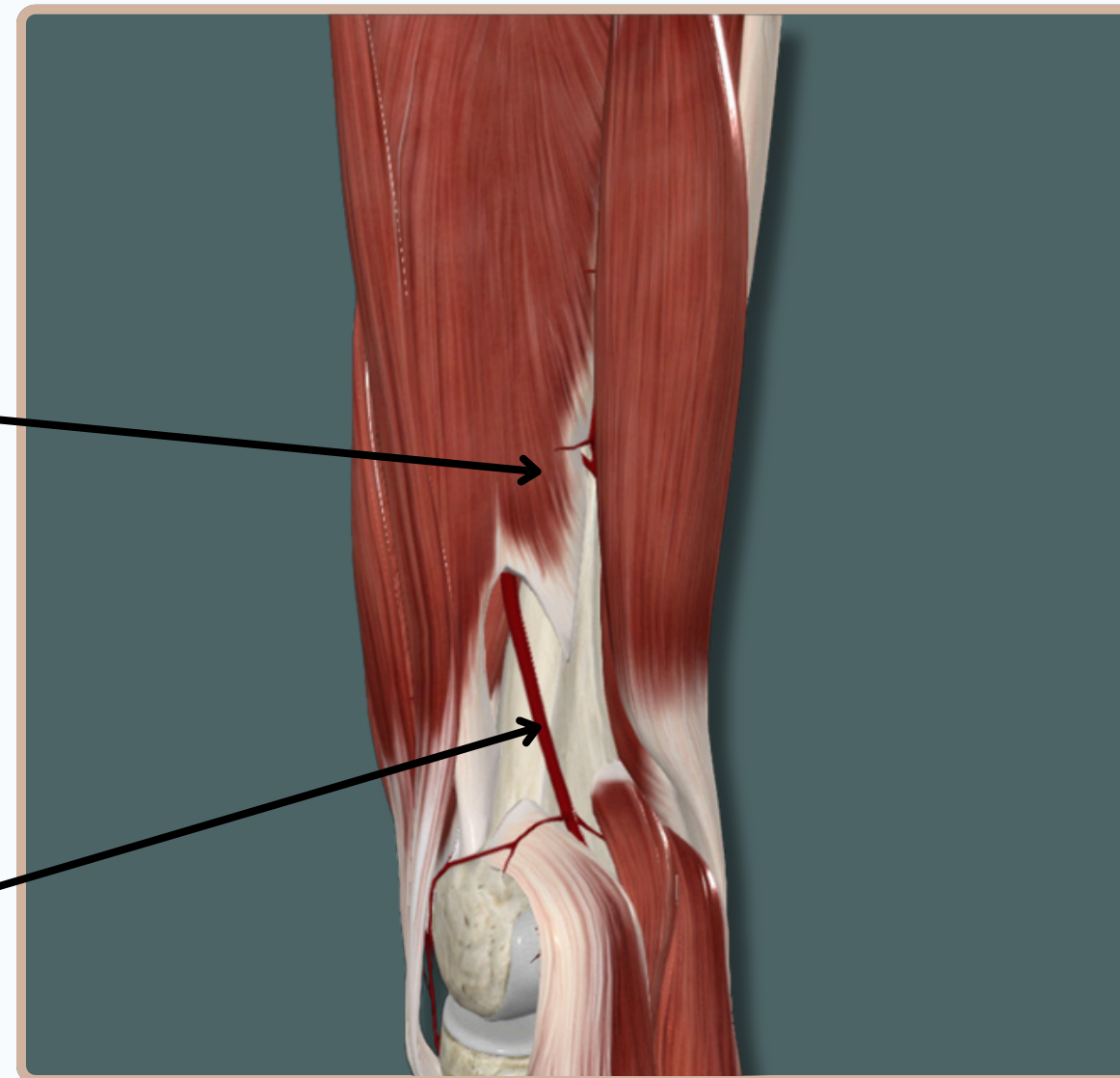

Posterior View



BLOOD VESSELS



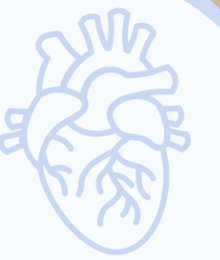

ARTERIAL SYSTEM

Popliteal Artery
ends at the lower border of the
Popliteus muscle



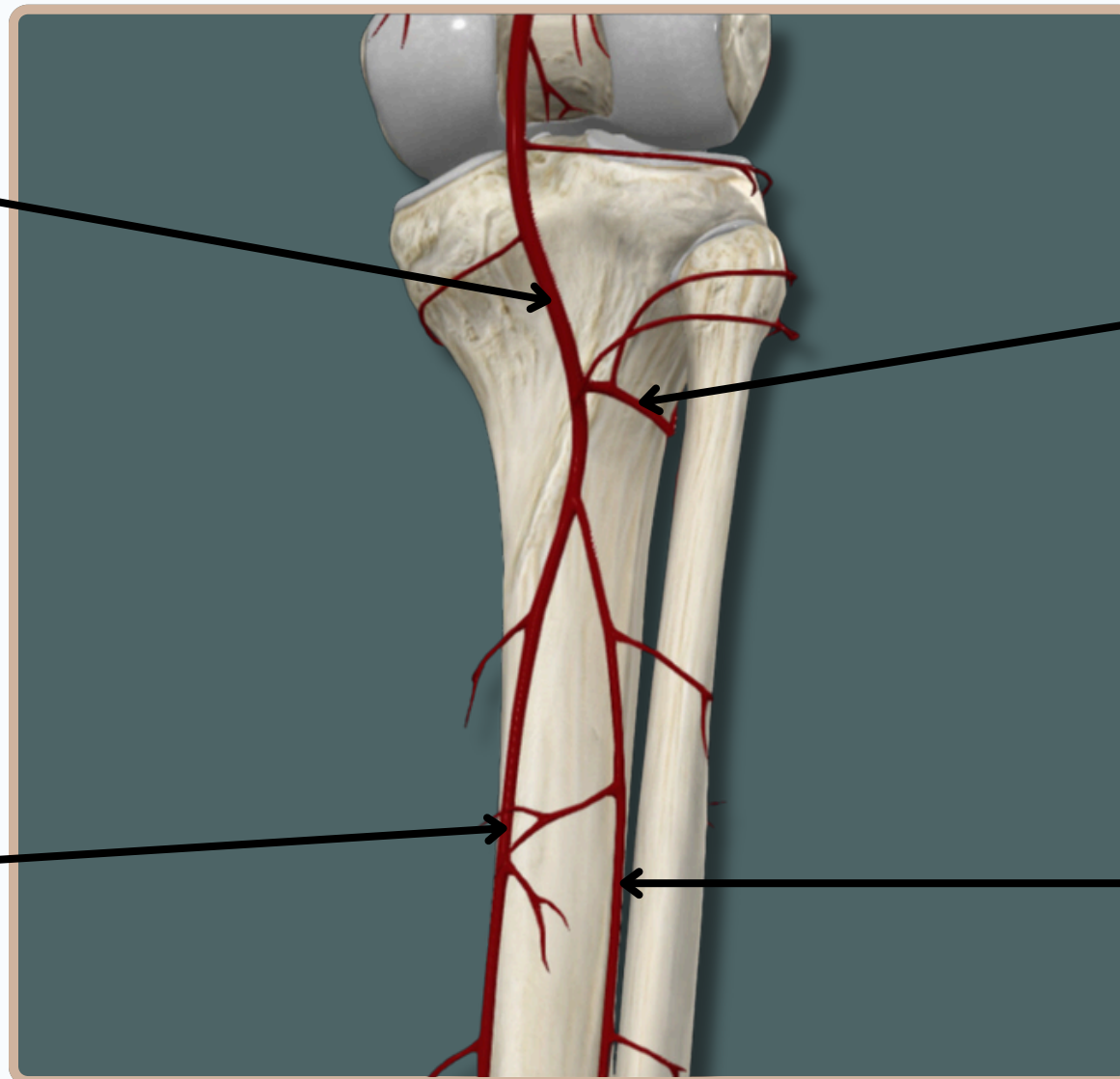

Anterior Tibial Artery

Posterior Tibial Artery

Fibular Artery

Posterior View



BLOOD VESSELS



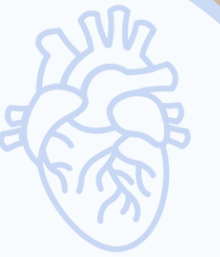

ARTERIAL SYSTEM



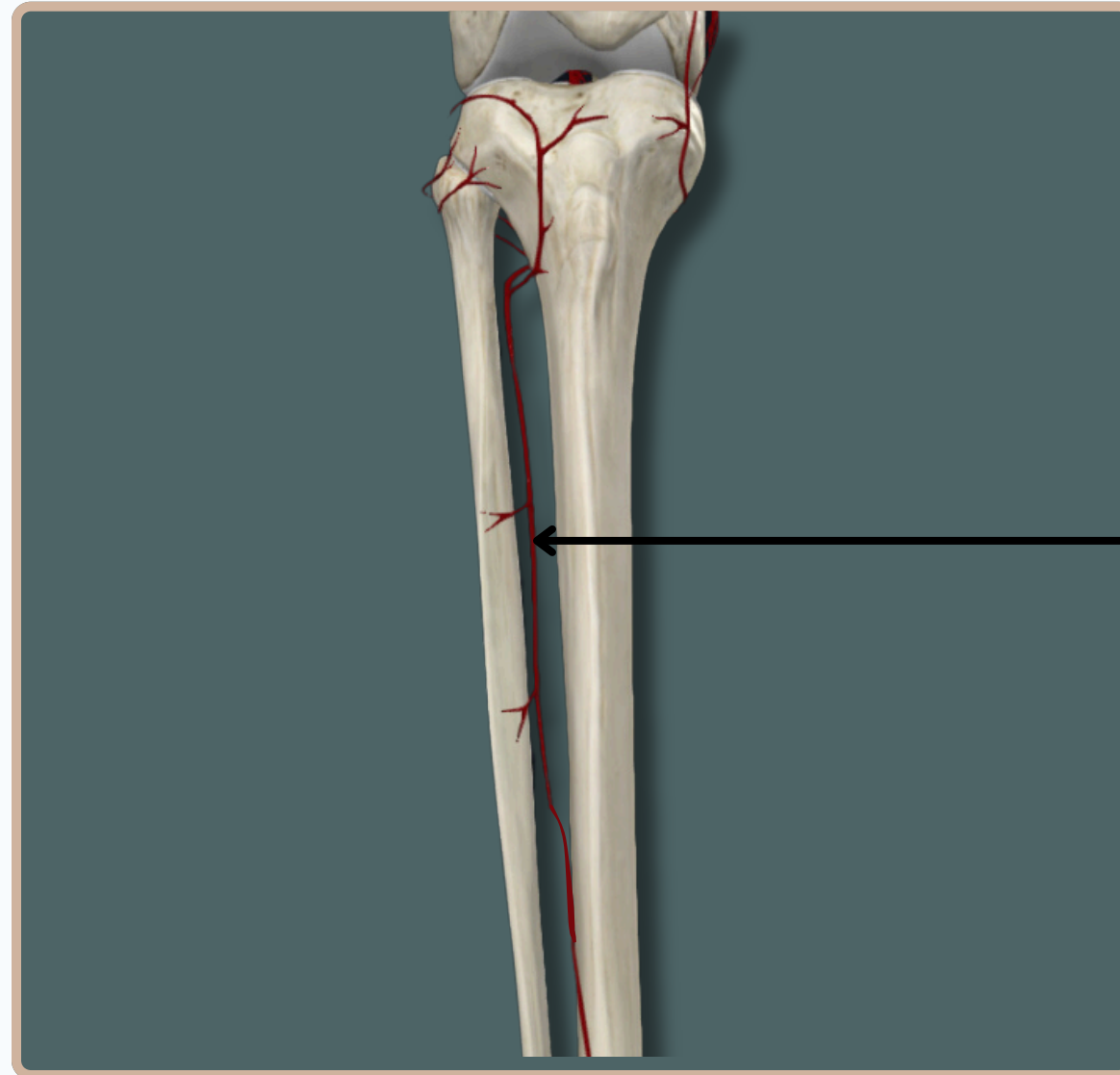

Anterior Tibial Artery

Anterior View





BLOOD VESSELS



ARTERIAL SYSTEM

Posterior Tibial Artery

Fibular Artery

Medial Plantar Artery



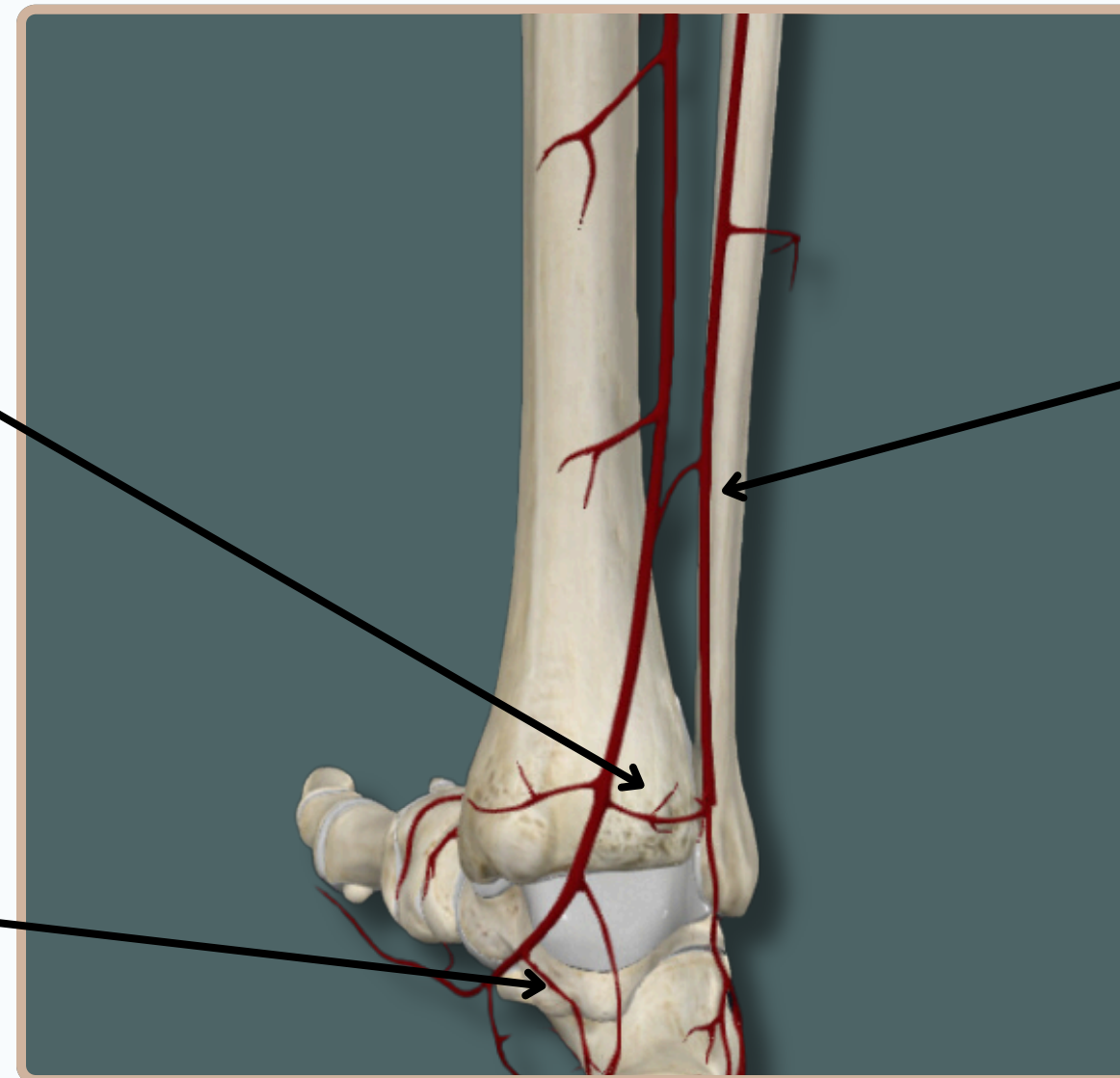

Posterior View





BLOOD VESSELS





ARTERIAL SYSTEM



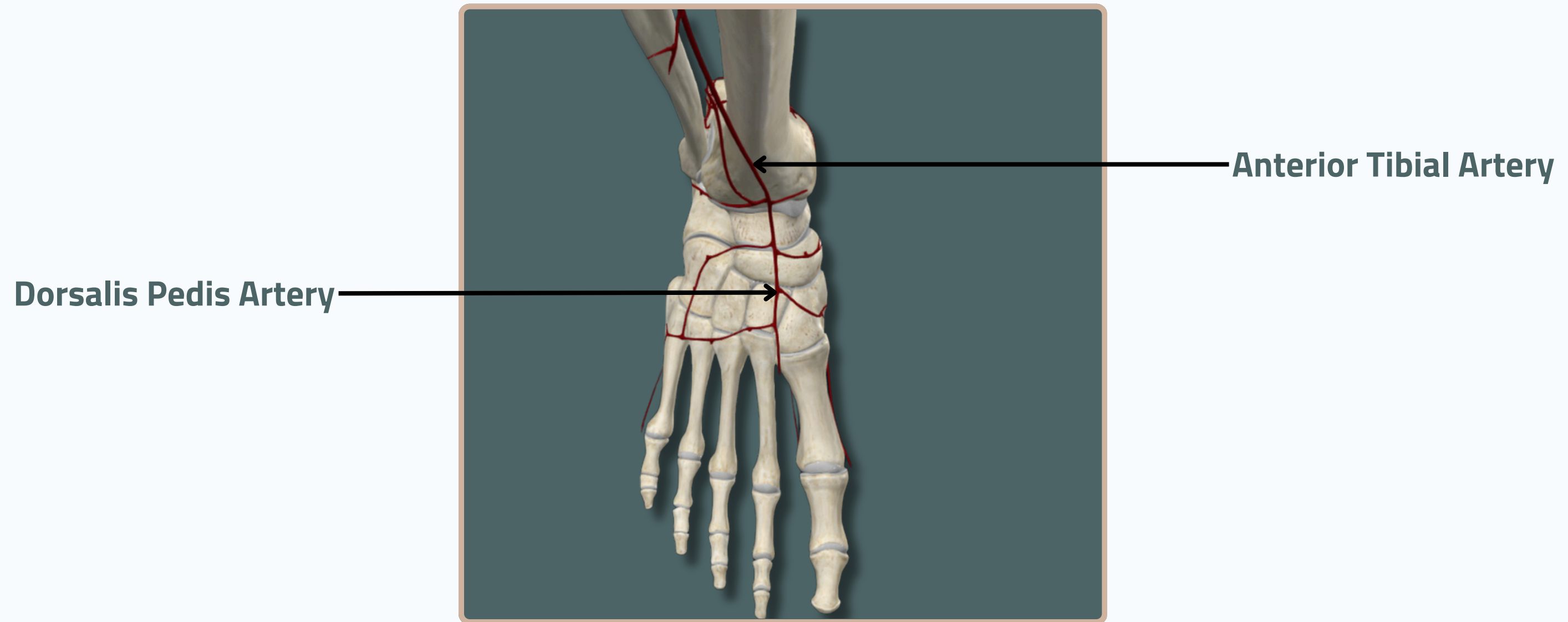

Superior View

BLOOD VESSELS

ARTERIAL SYSTEM





Lateral Plantar Artery

Medial Plantar Artery

Plantar Arch



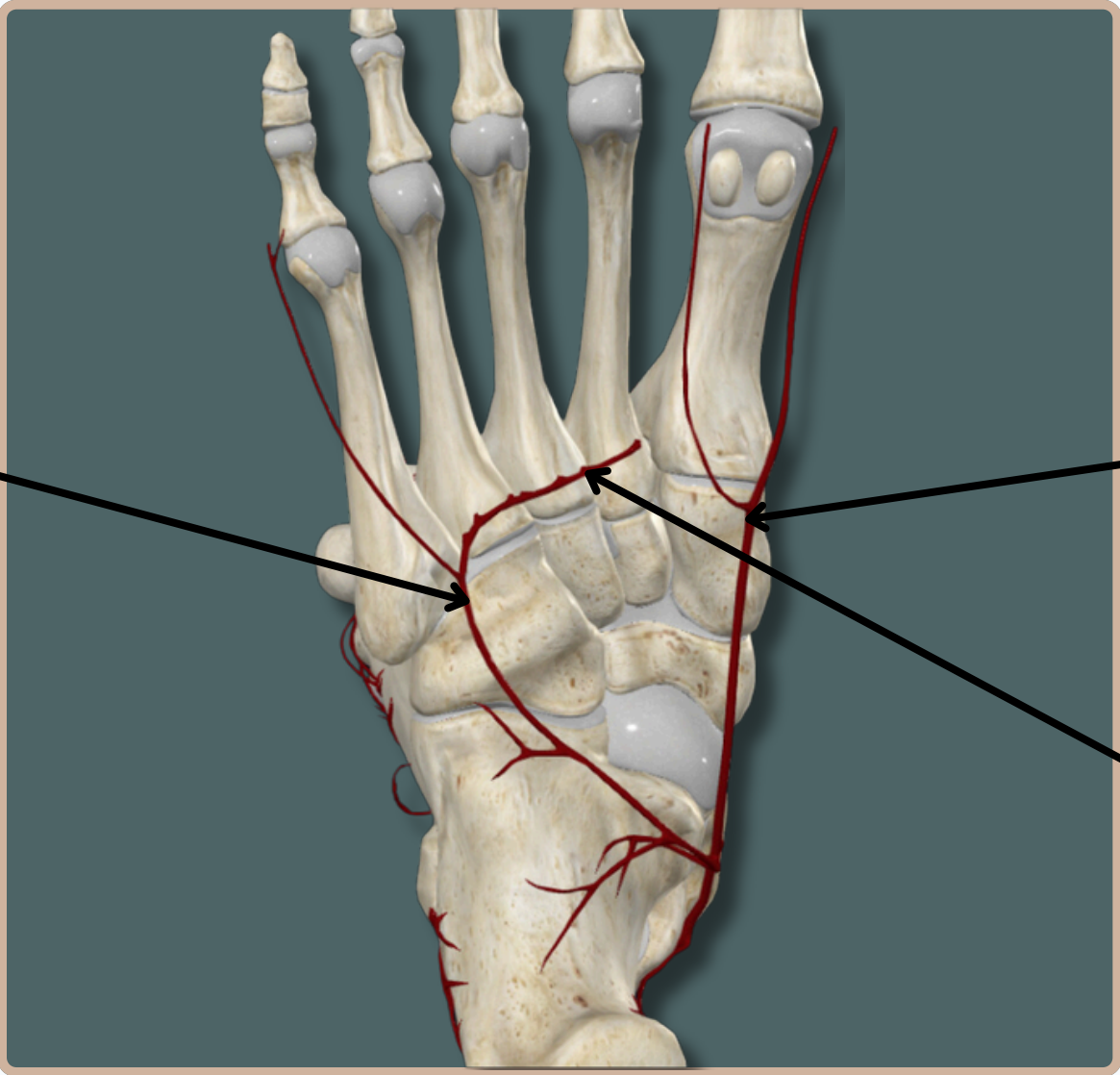

Inferior View

THANK YOU

EDITED BY



SATURN
MEDIC



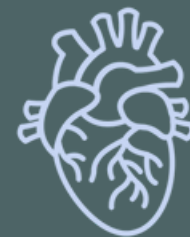

ARECH

© ALL COPYRIGHT ARE RESERVED FOR
SATURN MEDIC AND ARECH

WWW.SATURNMEDIC.COM