

# ANATOMY OF LOWER LIMB

## PRACTICAL LECTURE - 14 -

### NERVE SUPPLY

#### LUMBAR AND LUMBOSACRAL PLEXUS

EDITED BY



SATURN  
MEDIC



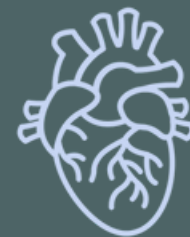

ARECH

© ALL COPYRIGHT ARE RESERVED FOR  
SATURN MEDIC AND ARECH

[WWW.SATURNMEDIC.COM](http://WWW.SATURNMEDIC.COM)





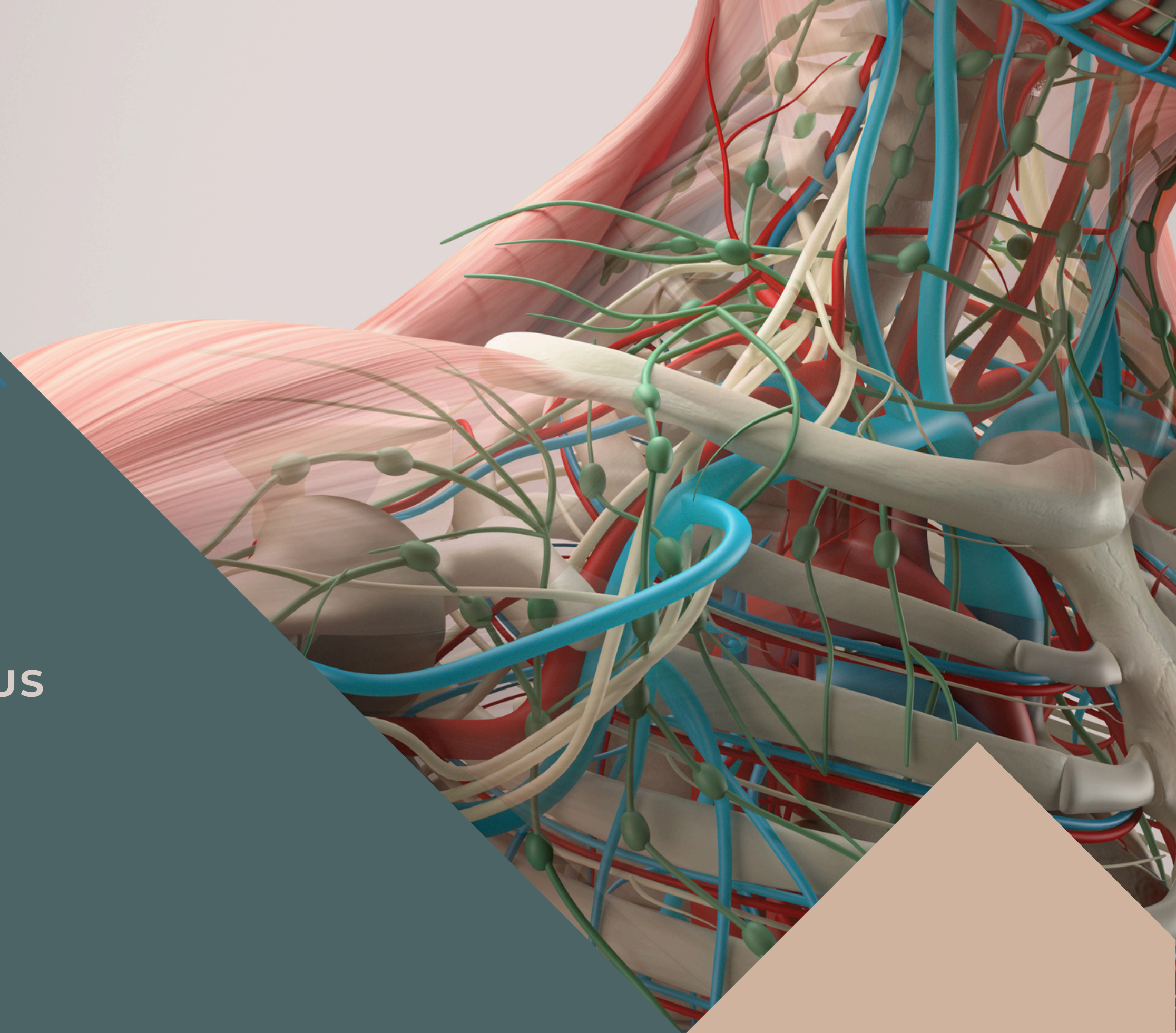

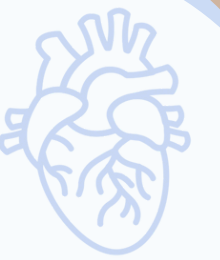

# LUMBAR PLEXUS



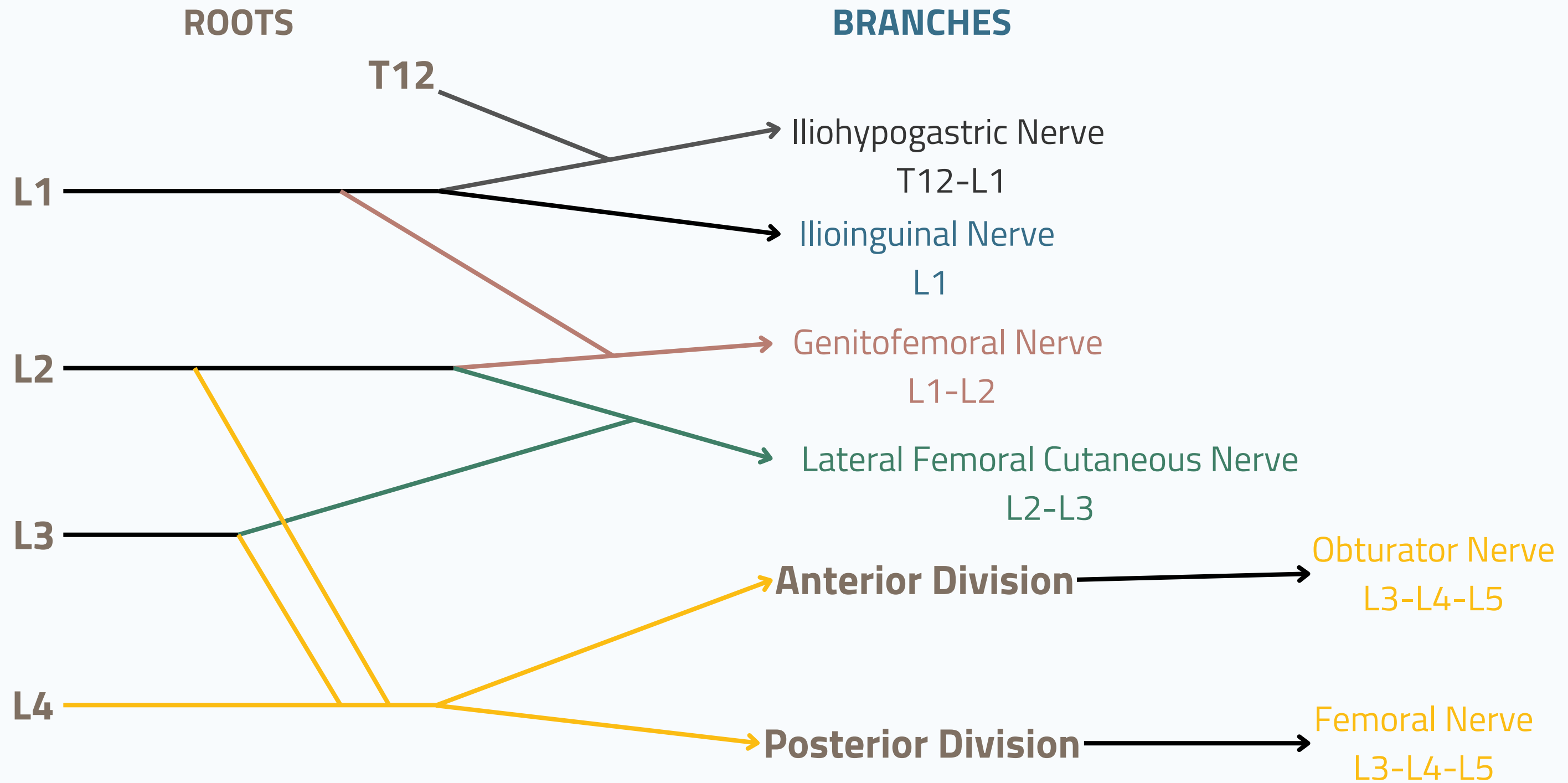

Posterior View



# LUMBAR PLEXUS



**First Lumbar Vertebra**



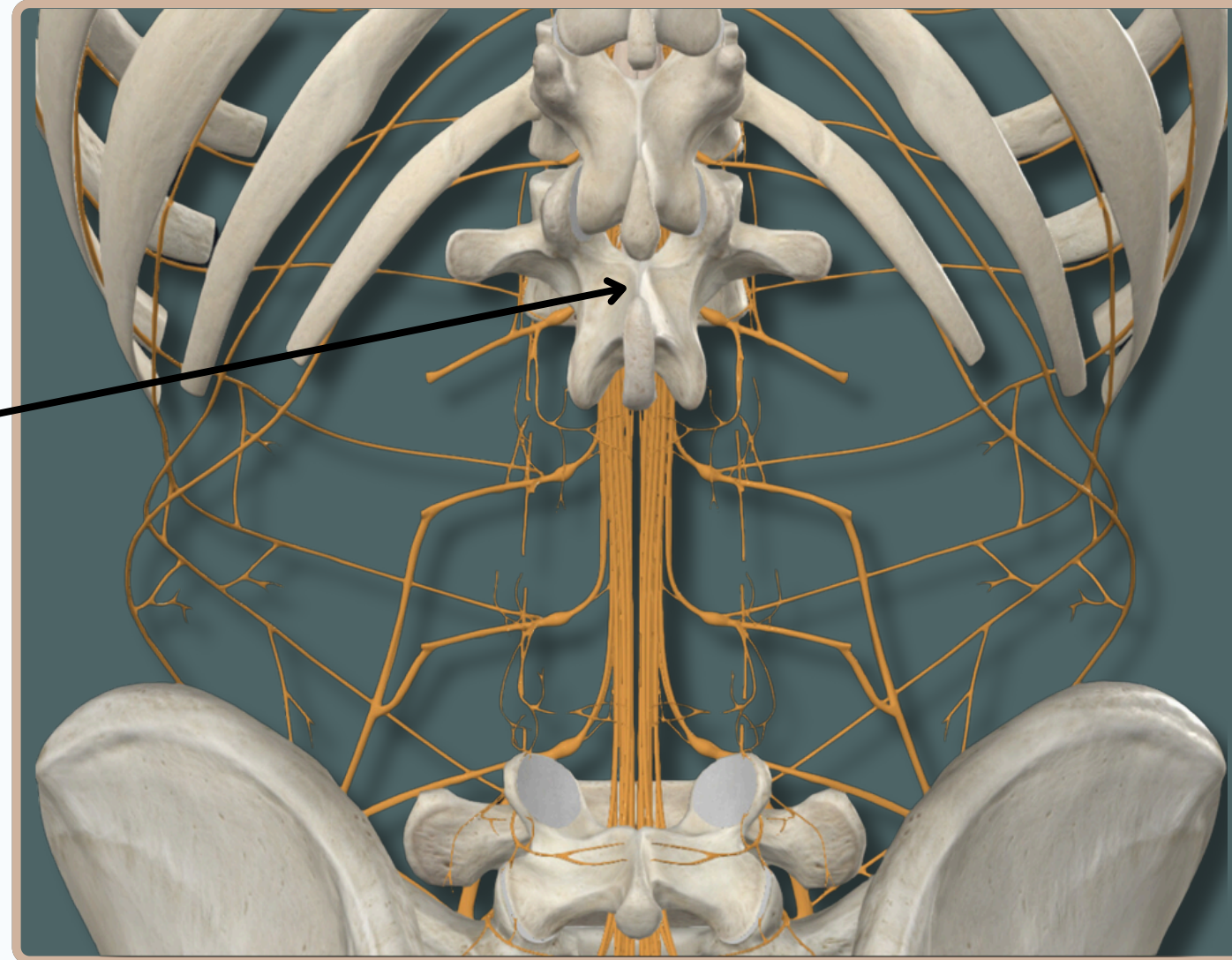

**Posterior View**

# LUMBAR PLEXUS

**Anterior Ramus of  
Third Lumbar Nerve**

**Anterior Ramus of  
First Lumbar Nerve**

**Anterior Ramus of  
Fourth Lumbar Nerve**

**Anterior Ramus of  
Second Lumbar Nerve**



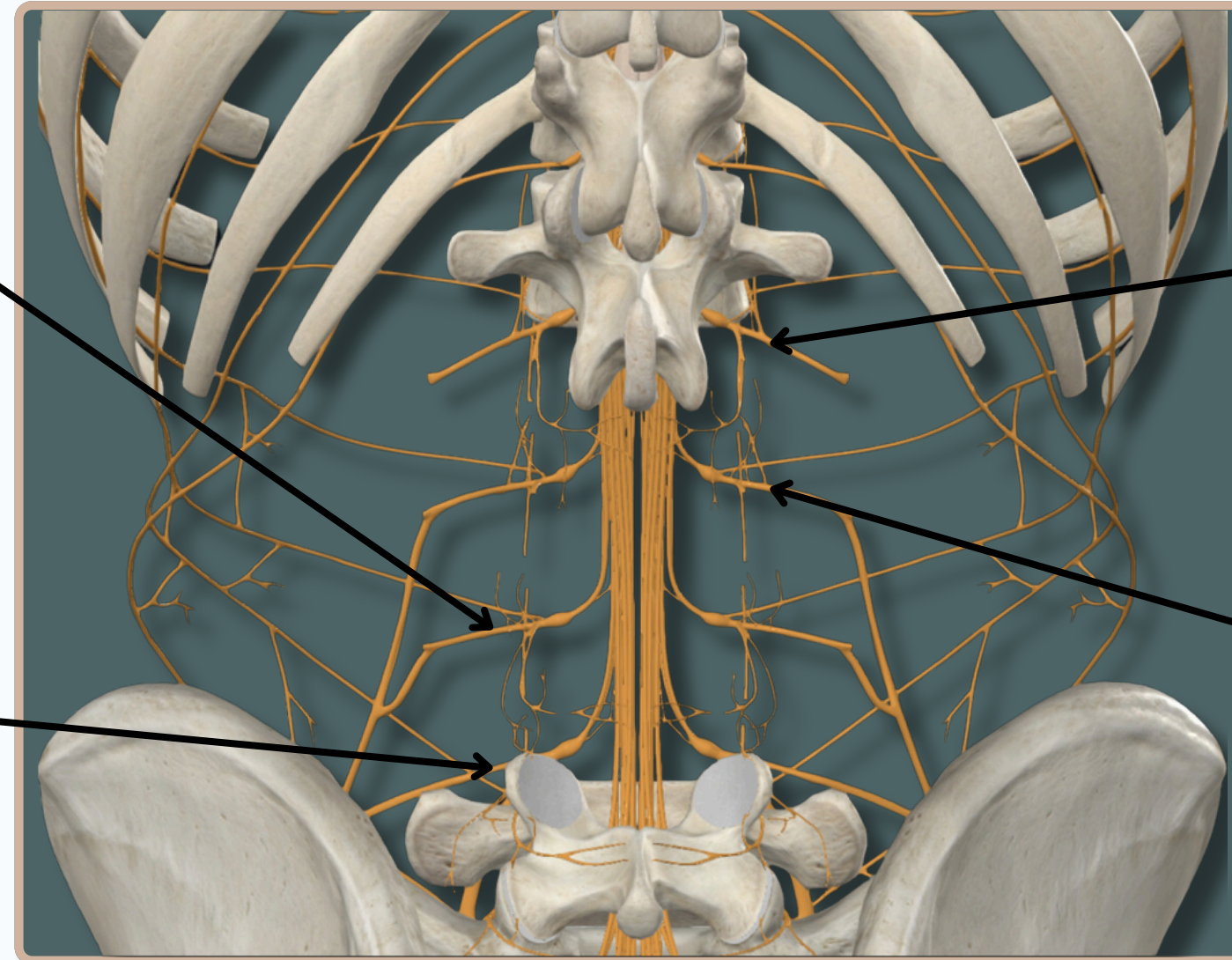

**Posterior View**

# LUMBAR PLEXUS





**First Lumbar Vertebra**

**Anterior Ramus of  
First Lumbar Nerve**



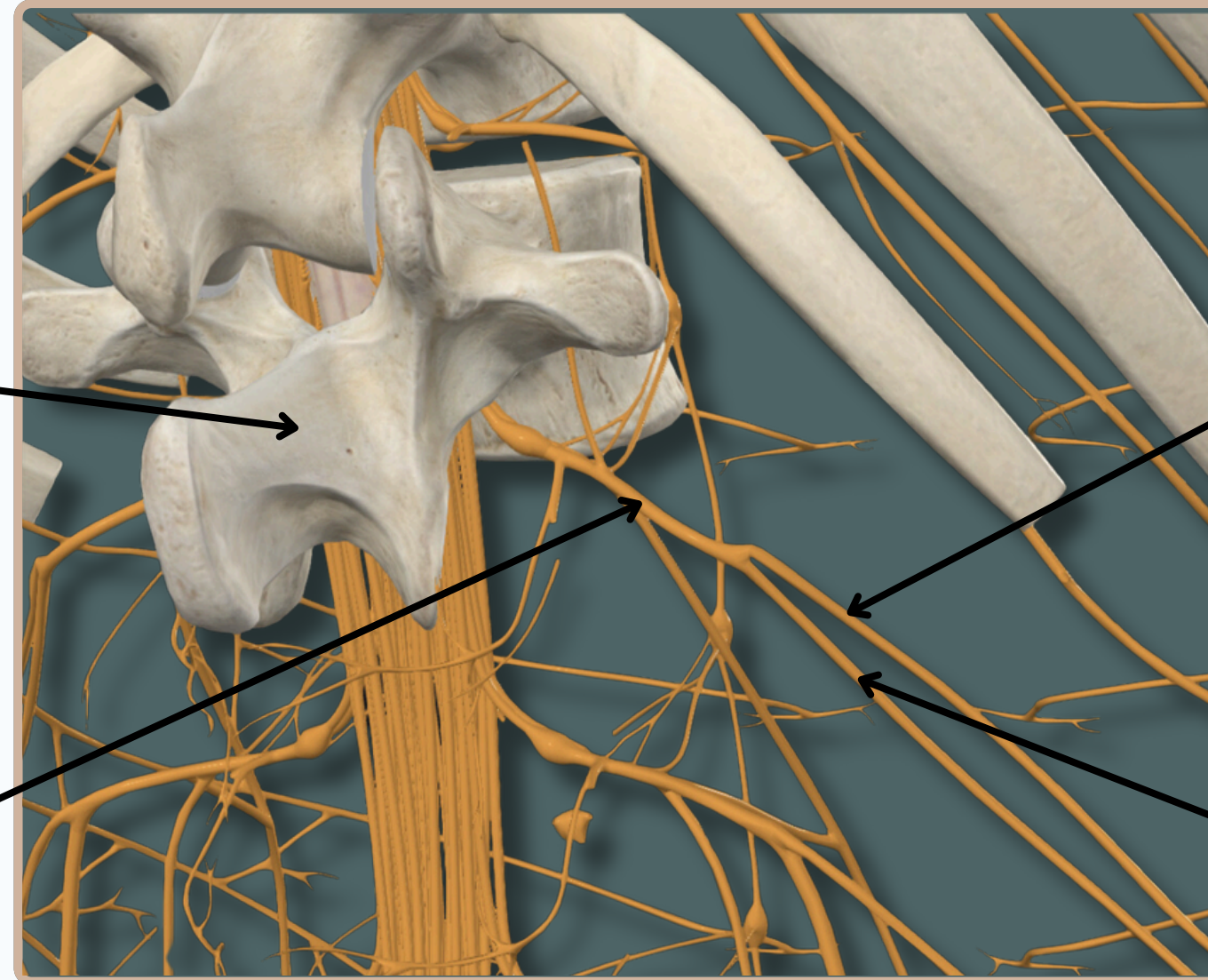

**Iliohypogastric Nerve  
T12-L1**

**Ilioinguinal Nerve  
L1**

**Posterior View**

# LUMBAR PLEXUS





**Genitofemoral Nerve  
L1-L2**

**Lateral Femoral  
Cutaneous Nerve  
L2-L3**

**Anterior Ramus of  
Second Lumbar Nerve**

**Femoral Nerve  
L2-L4**



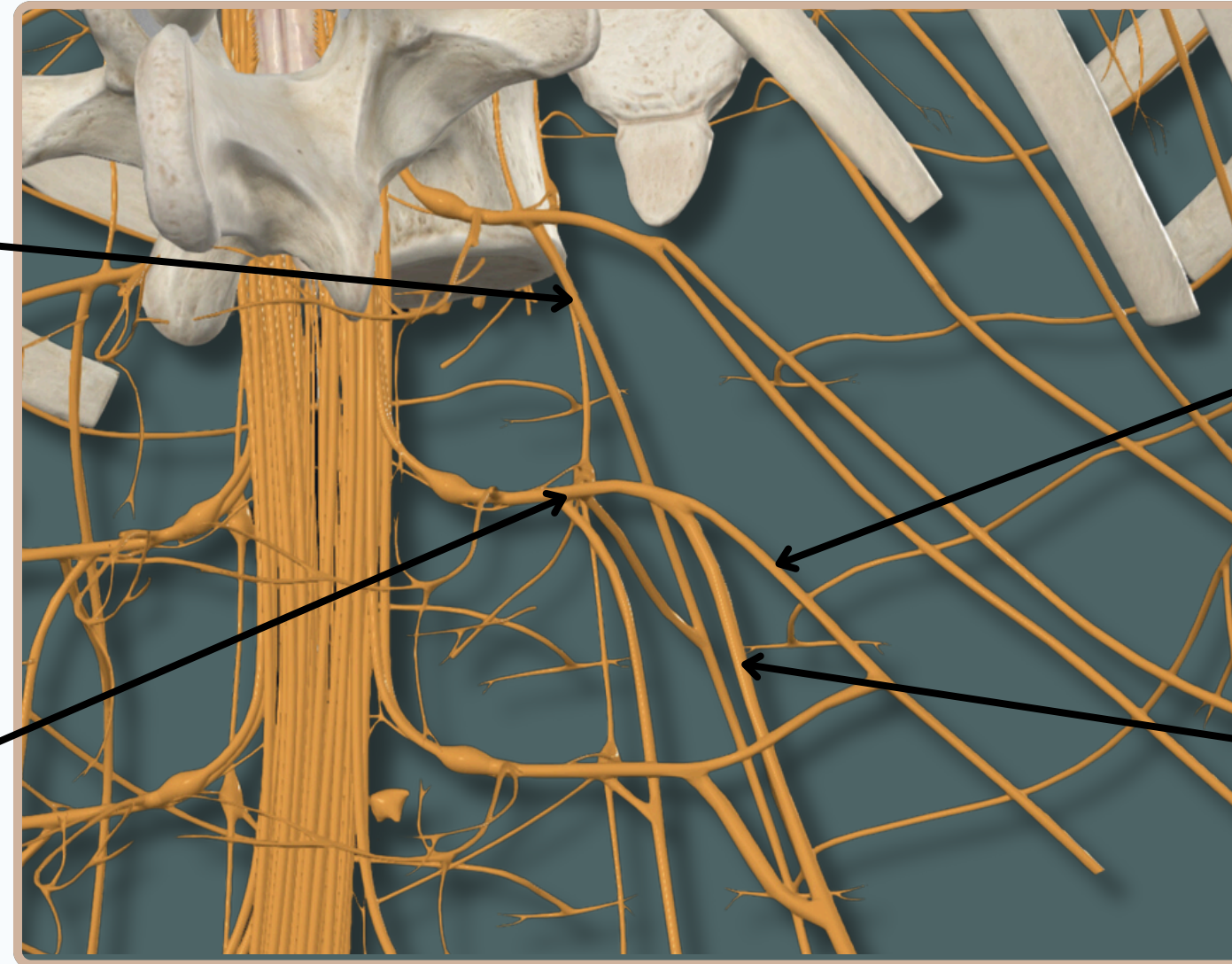

**Posterior View**



# LUMBAR PLEXUS







**Anterior Ramus of  
Third Lumbar Nerve**

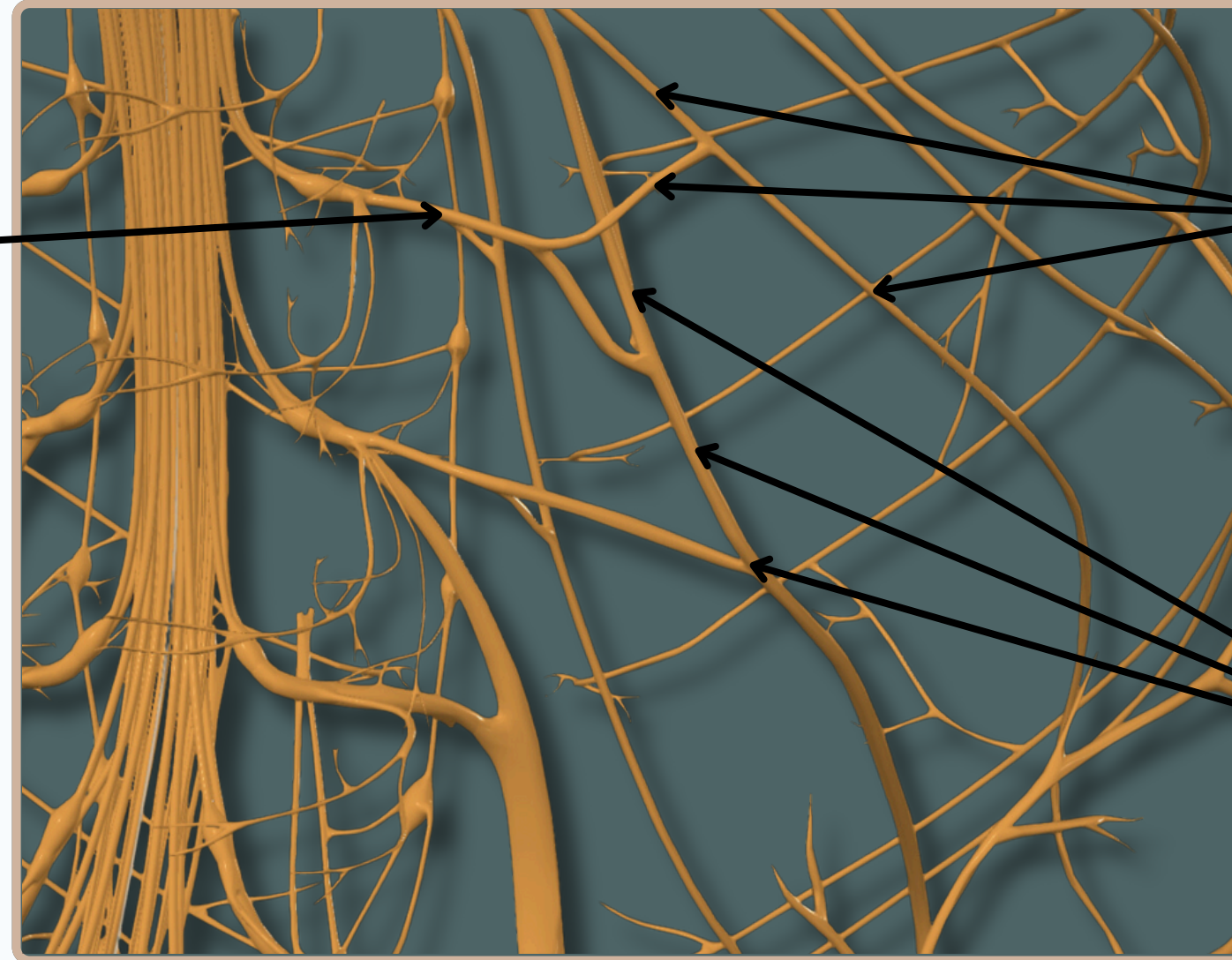

**Lateral Femoral  
Cutaneous Nerve  
L2-L3**

**Femoral Nerve  
L2-L4**

**Posterior View**

# LUMBAR PLEXUS



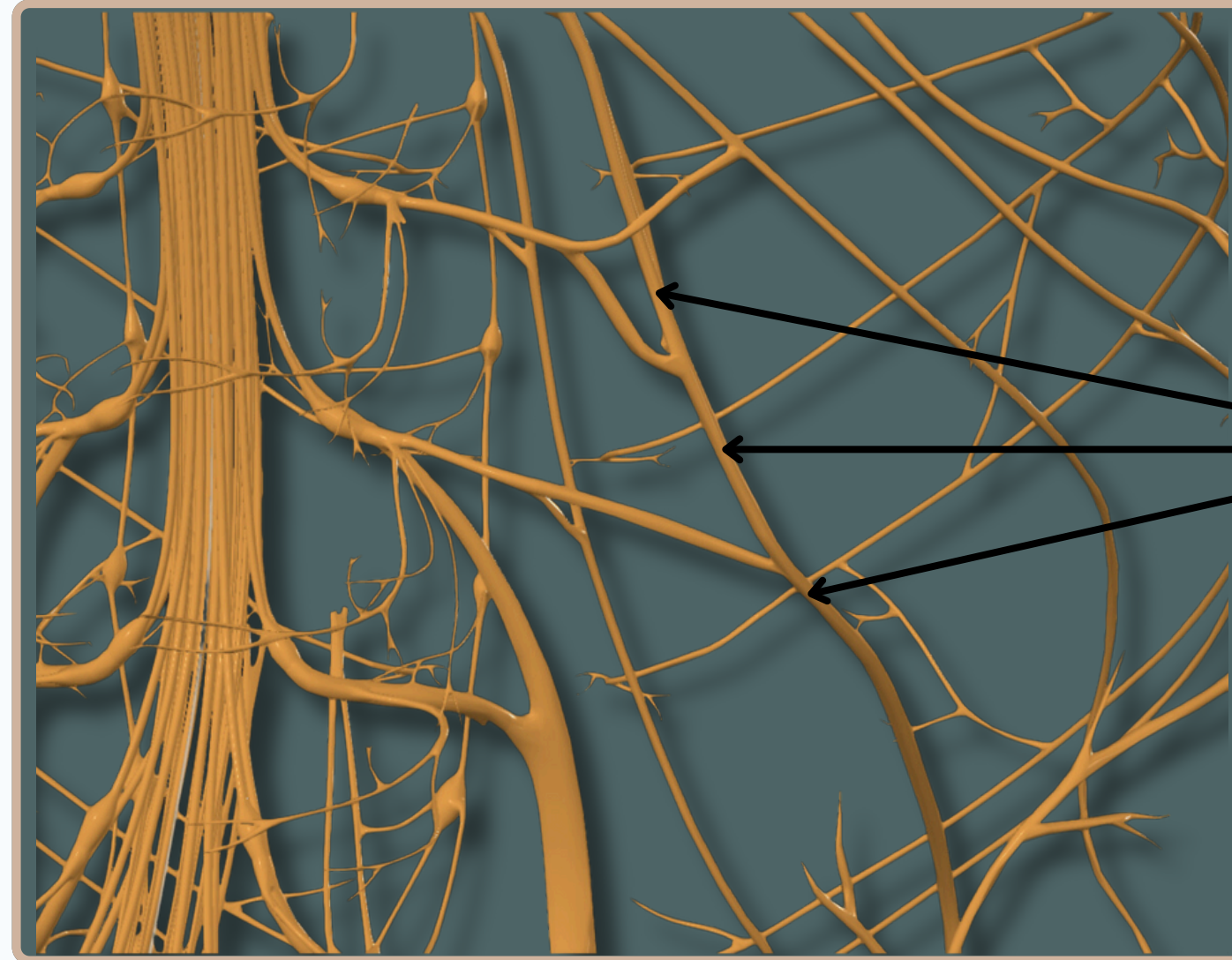

**Femoral Nerve  
L2-L4**

**Posterior View**



# LUMBAR PLEXUS





**Anterior Ramus of  
Forth Lumbar Nerve**

**Obturator Nerve  
L2-L4**

**Posterior View**

# LUMBOSACRAL PLEXUS







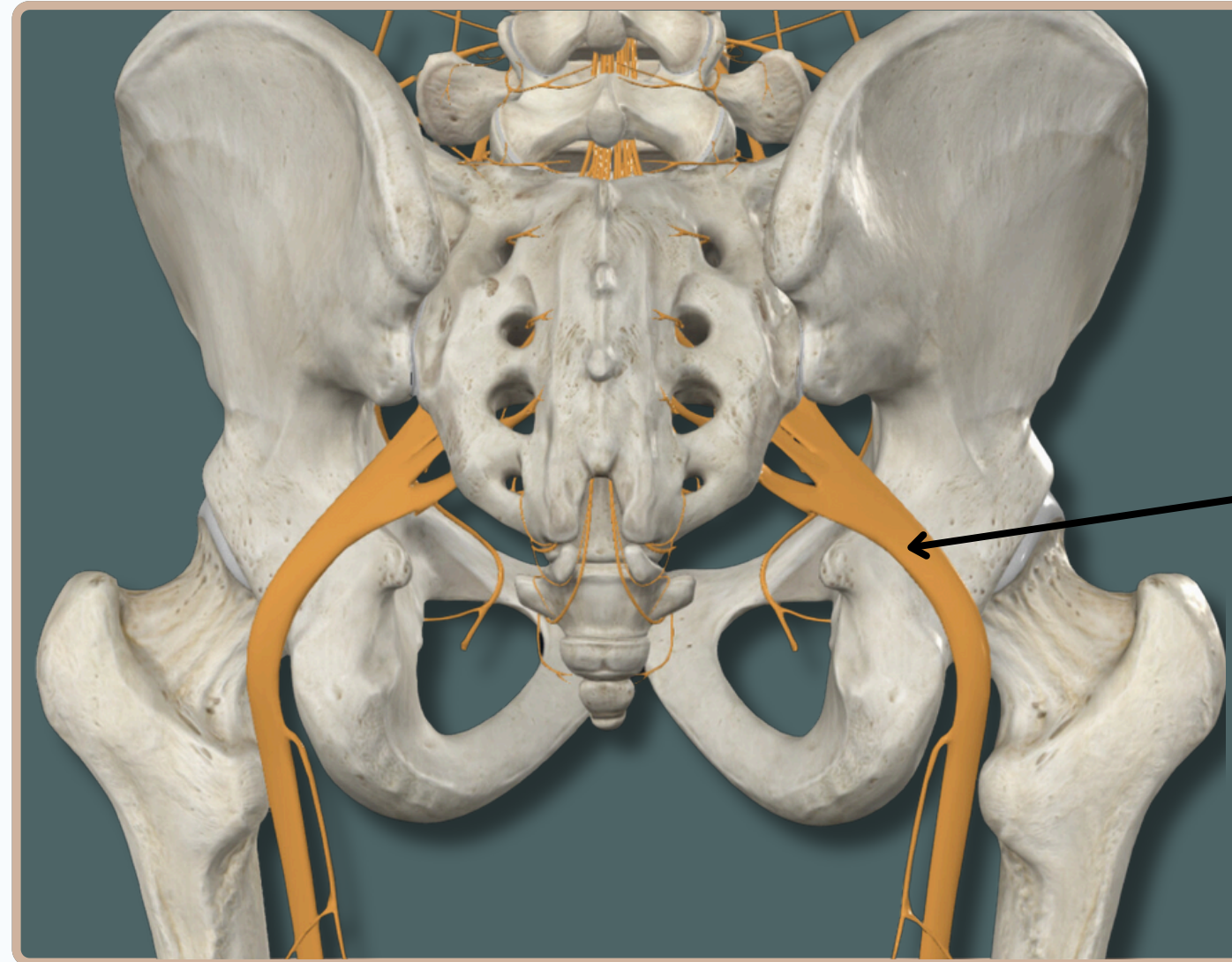

**Sciatic Nerve**  
**L4-S3**

**Posterior View**



# LUMBOSACRAL PLEXUS







**Fifth Lumbar Nerve**

**Fifth Lumbar Nerve**

**Anterior Ramus of  
Second Sacral Nerve**

**Lumbosacral Trunk**

**Anterior Ramus of  
Third Sacral Nerve**

**Anterior Ramus of  
First Sacral Nerve**



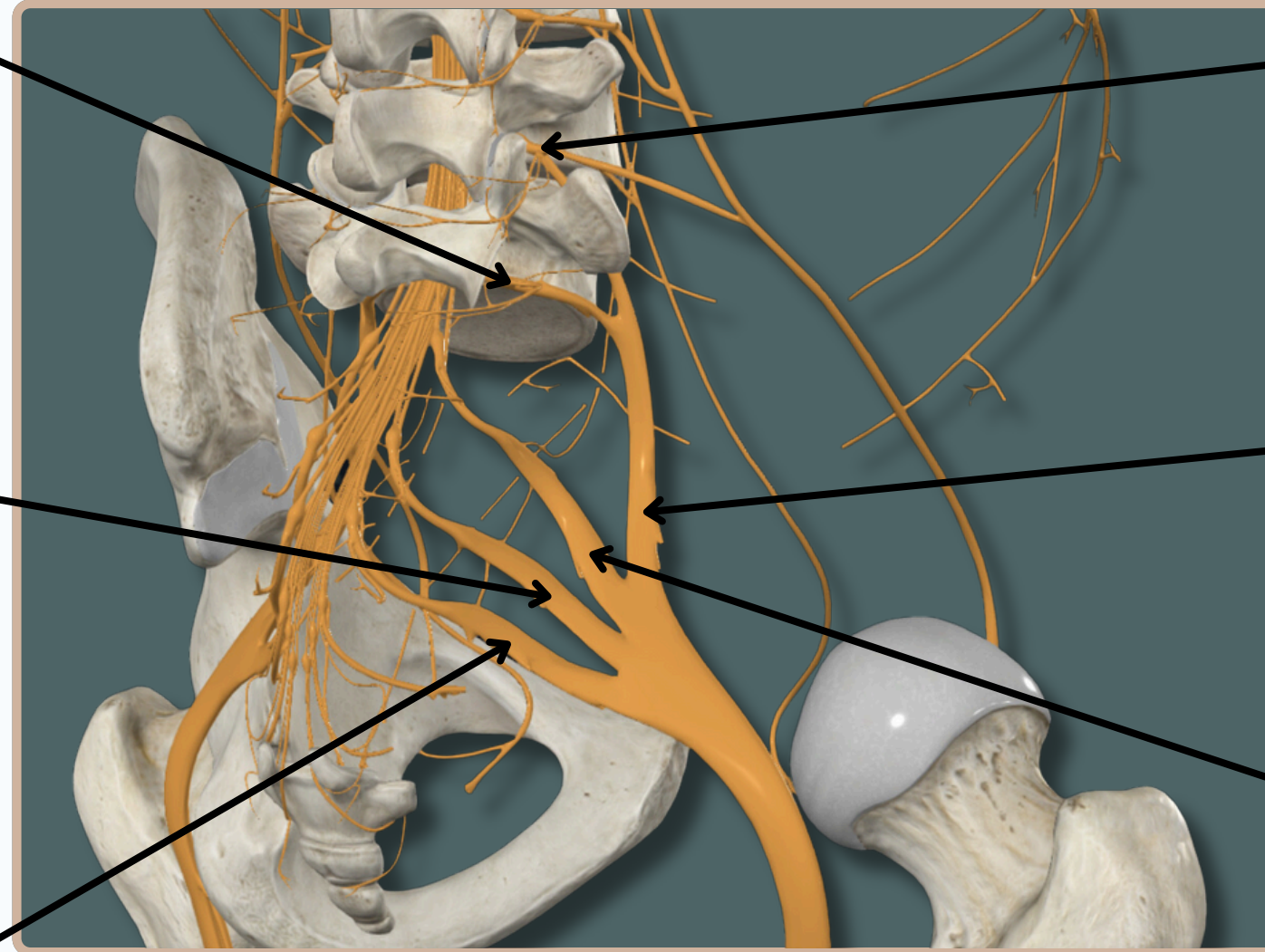

**Posterior View**



# THANK YOU

EDITED BY



SATURN  
MEDIC



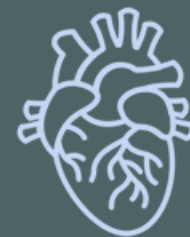

ARECH

© ALL COPYRIGHT ARE RESERVED FOR  
SATURN MEDIC AND ARECH

[WWW.SATURNMEDIC.COM](http://WWW.SATURNMEDIC.COM)