

ANATOMY OF LOWER LIMB

PRACTICAL LECTURE - 4 - OSTEOLOGY / PART 4 FOOT

EDITED BY



SATURN
MEDIC



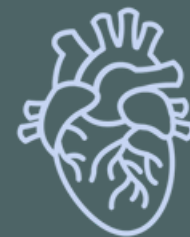

ARECH

© ALL COPYRIGHT ARE RESERVED FOR
SATURN MEDIC AND ARECH

WWW.SATURNMEDIC.COM



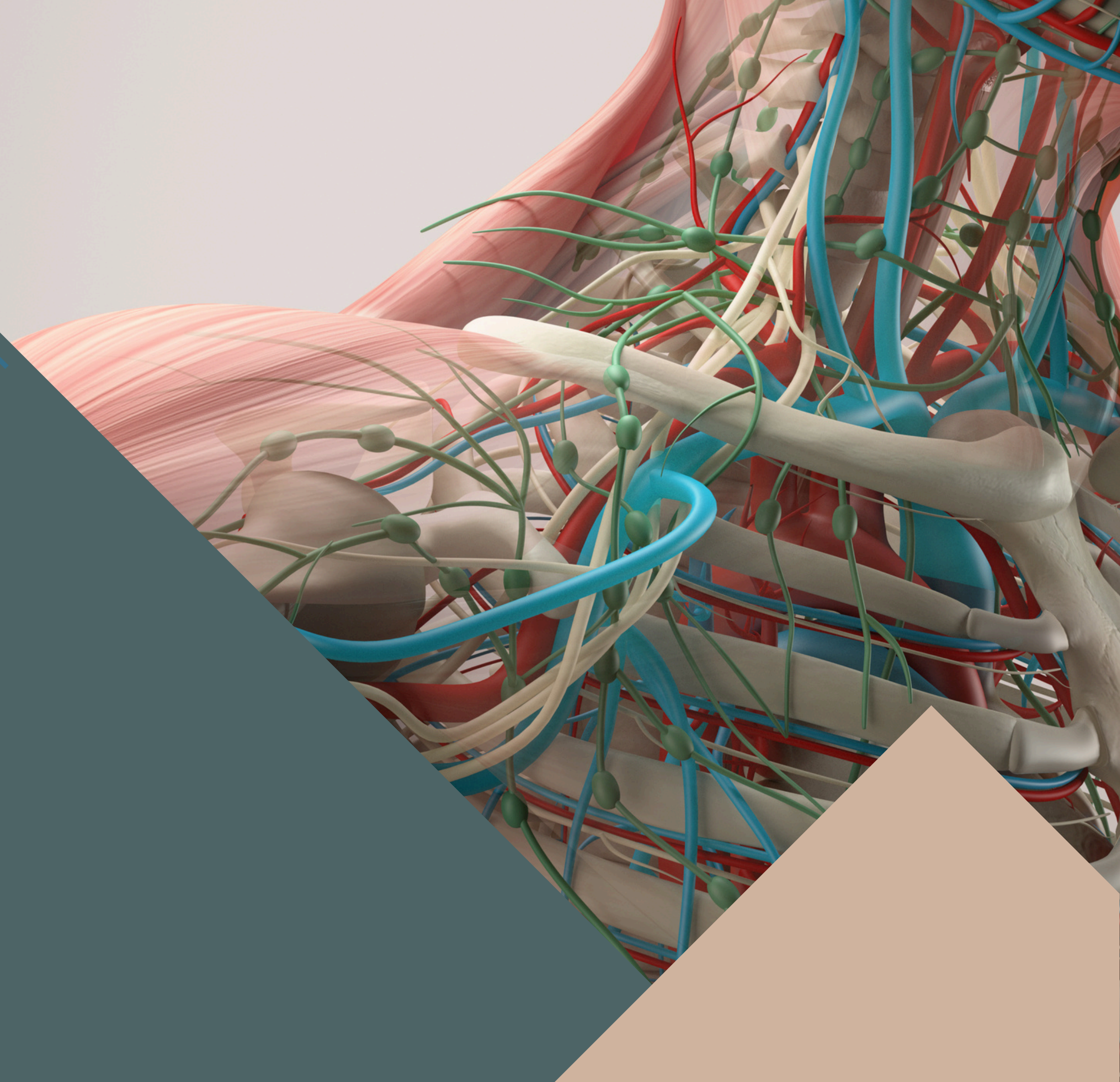

OSTEOLOGY

FOOT



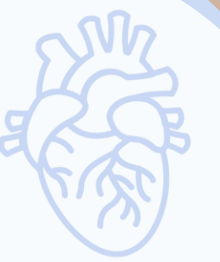

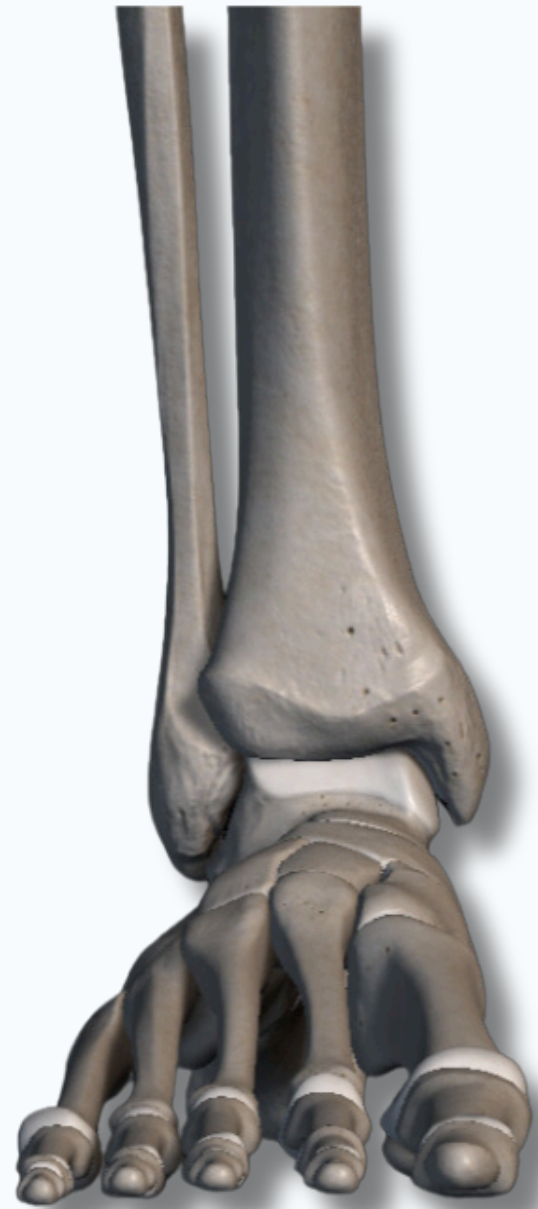

Anterior



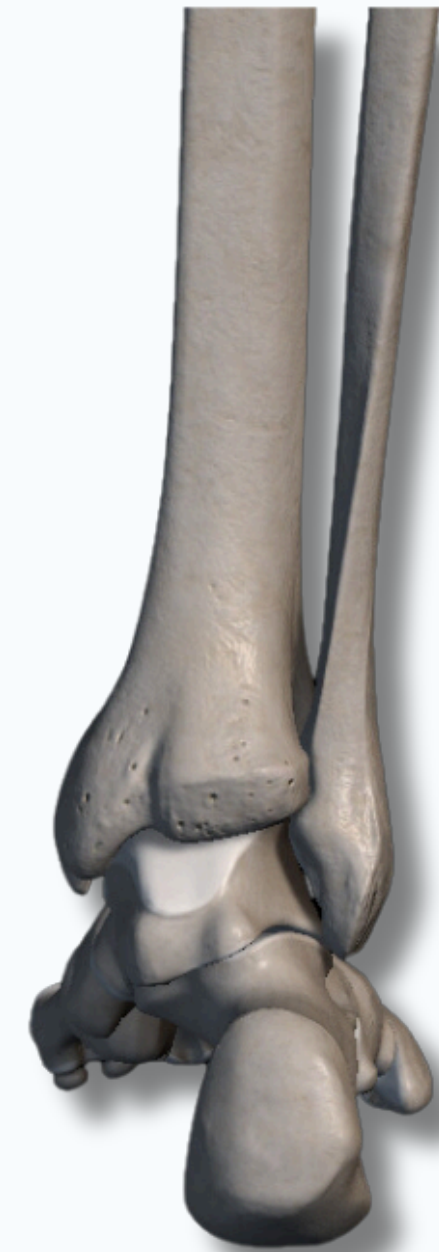

Posterior

OSTEOLOGY

FOOT



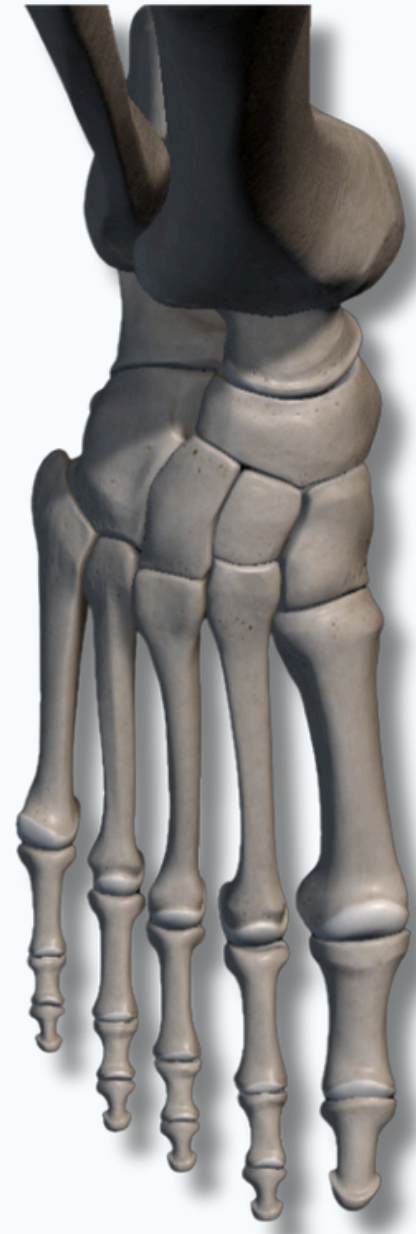

Superior

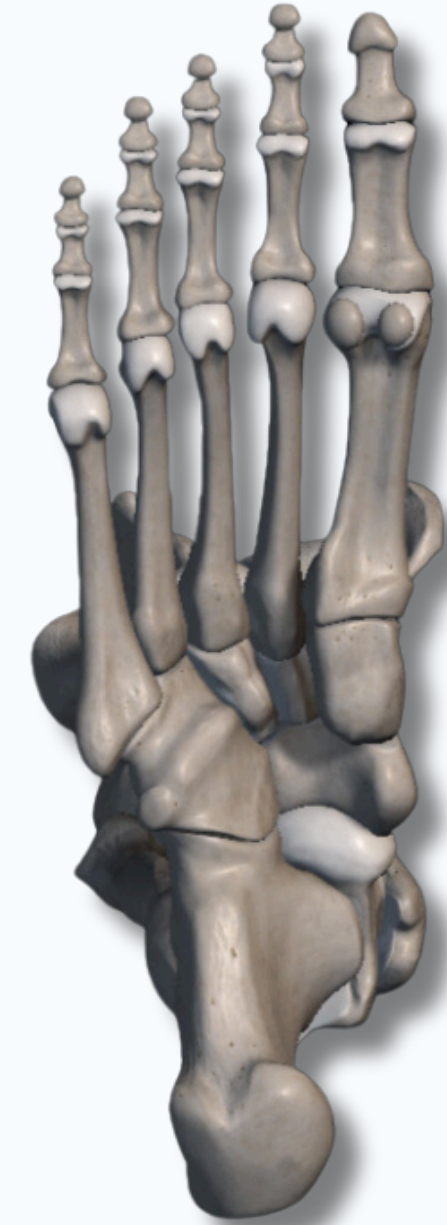

Inferior



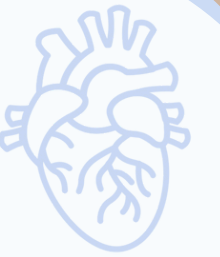

OSTEOLOGY

FOOT



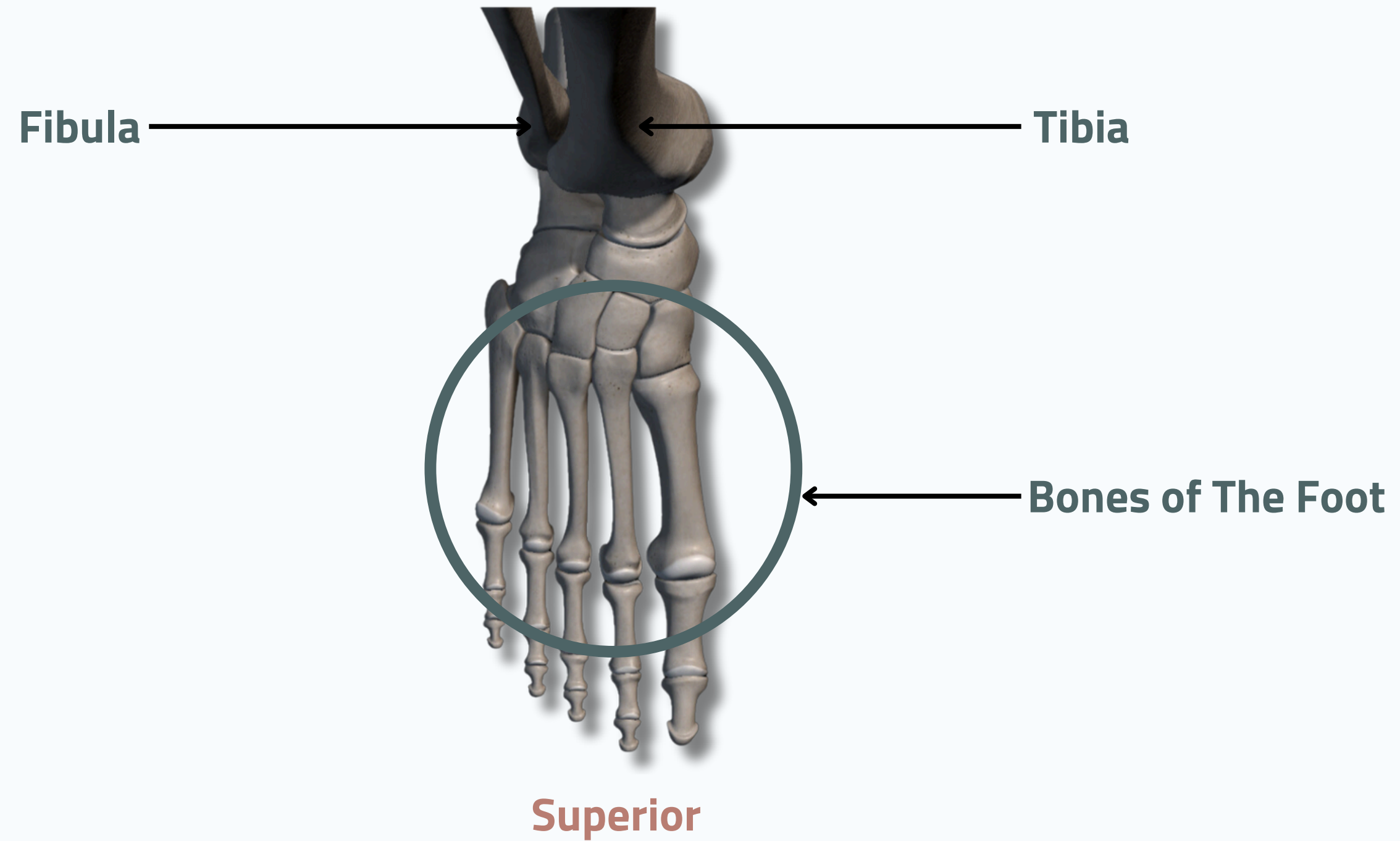

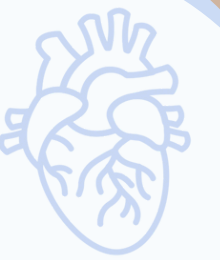

OSTEOLOGY

FOOT





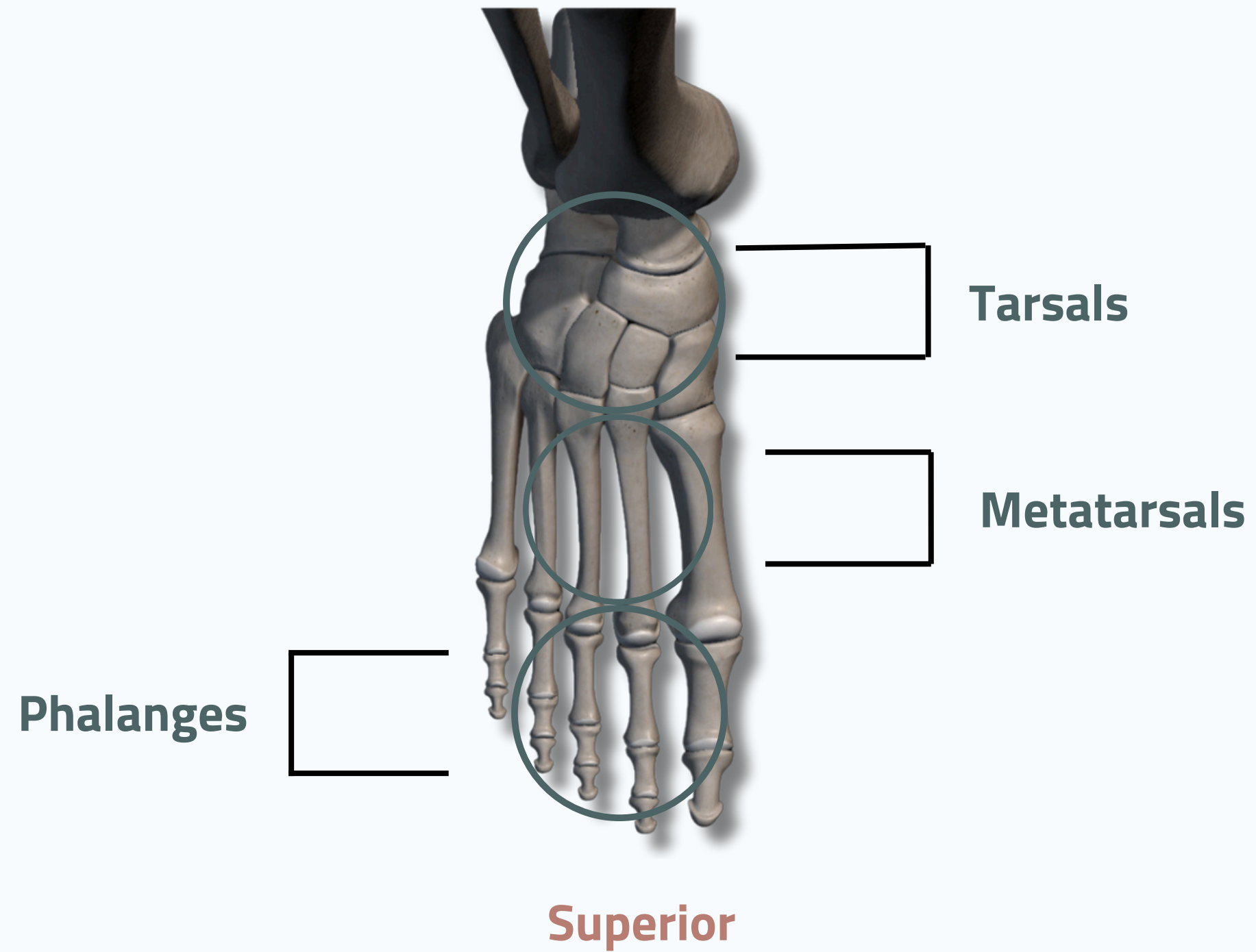

OSTEOLOGY

FOOT



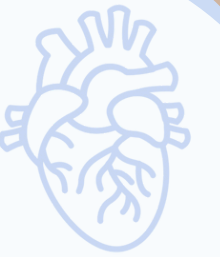

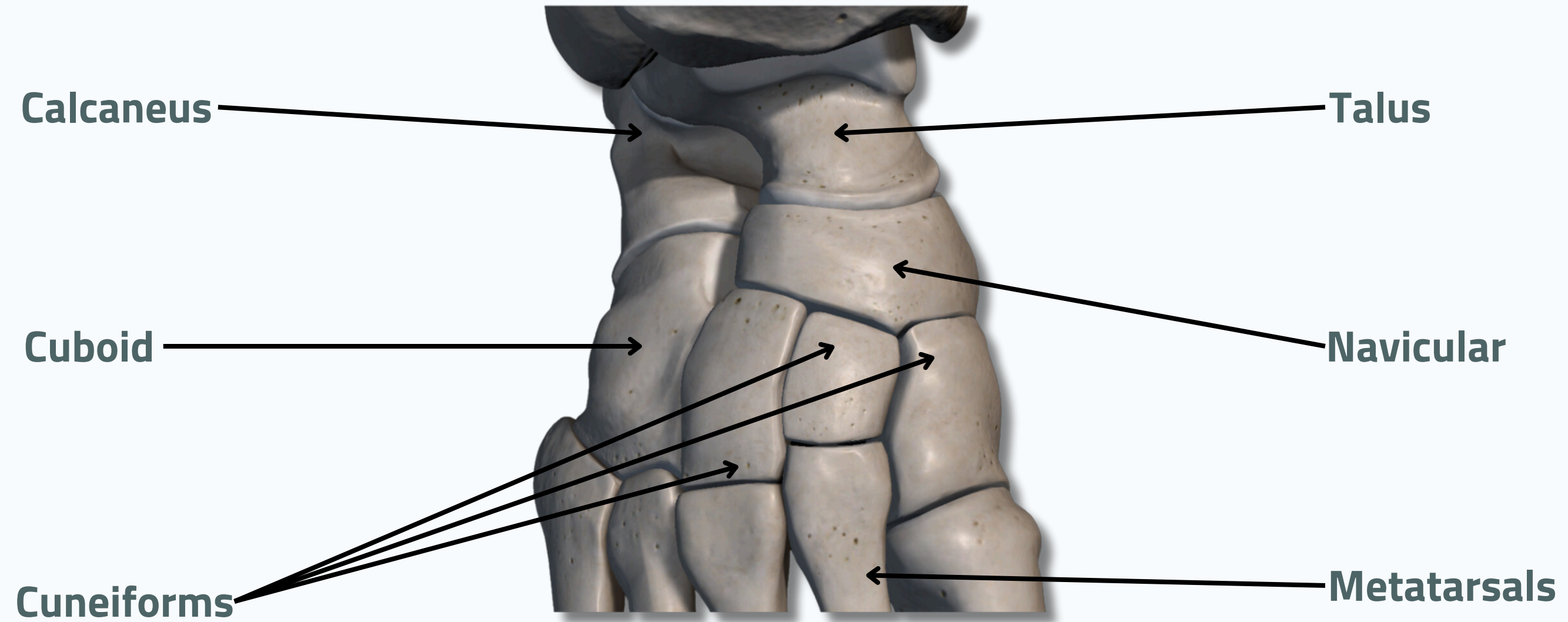

Superior

OSTEOLOGY

FOOT

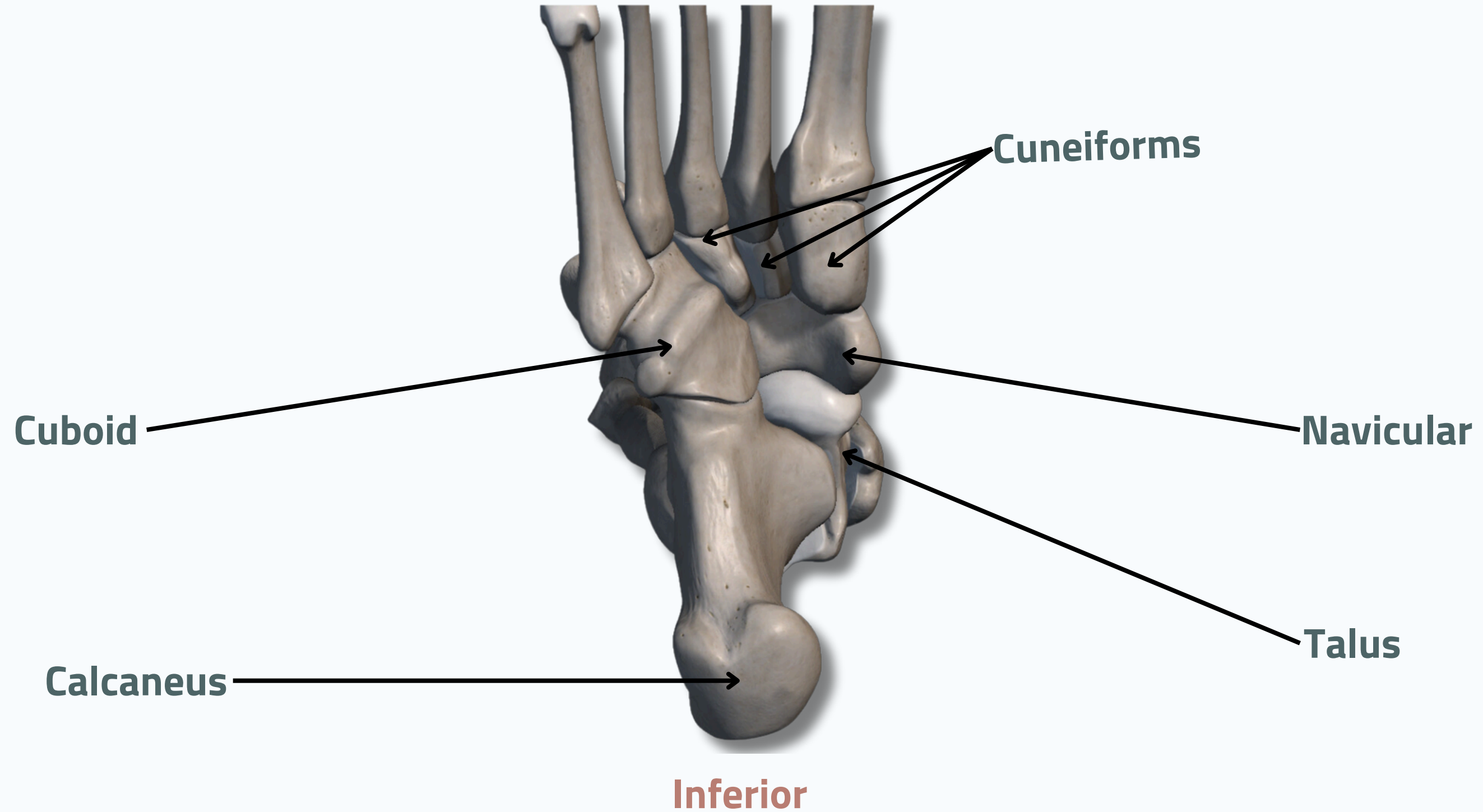

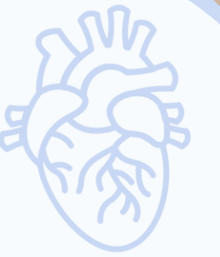

OSTEOLOGY



FOOT



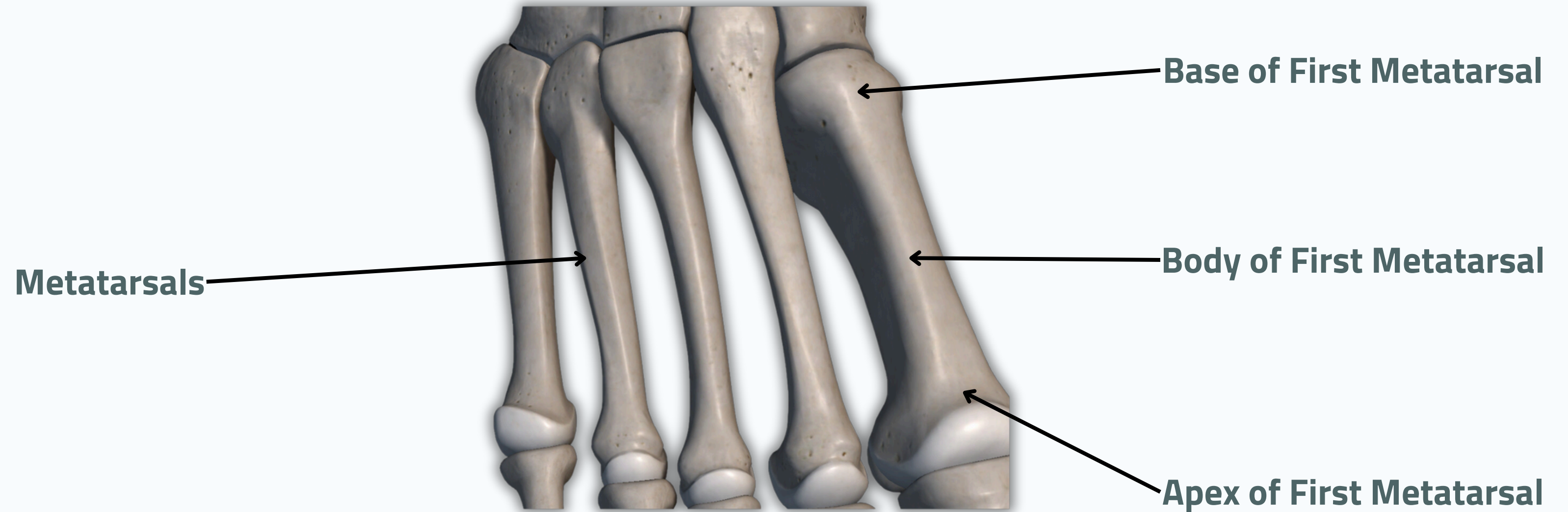

Superior



OSTEOLOGY



FOOT



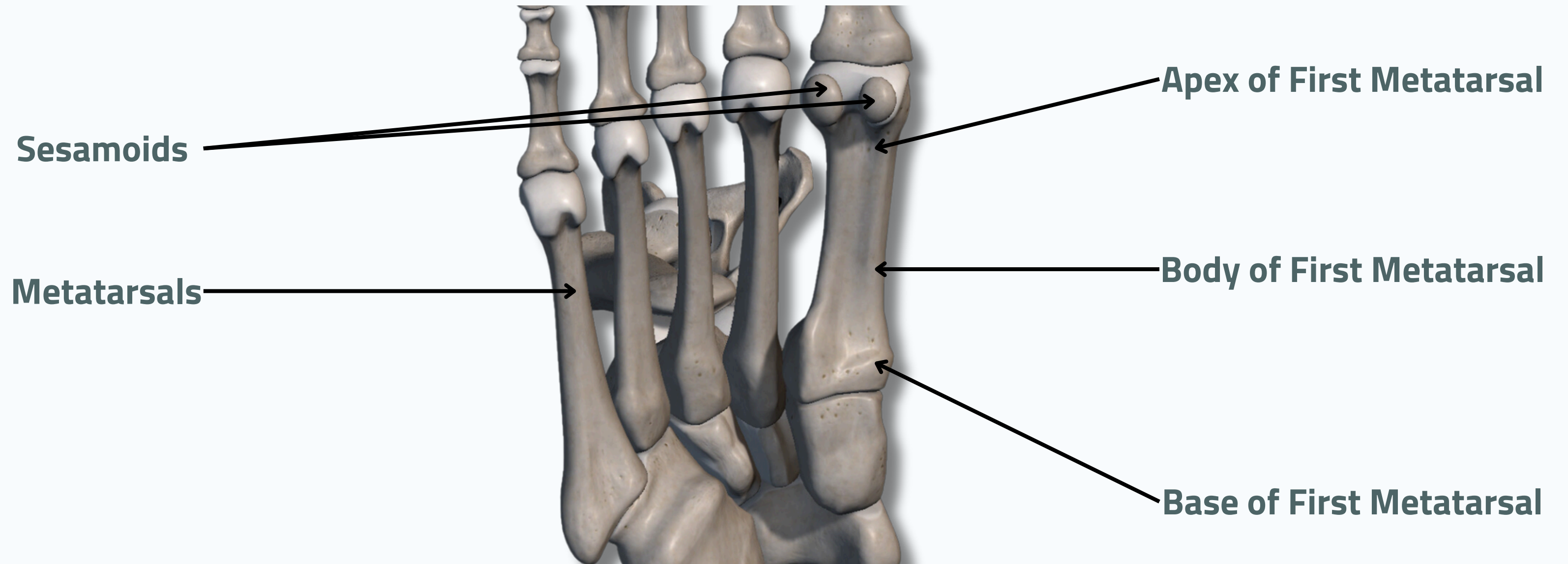

Inferior



OSTEOLOGY

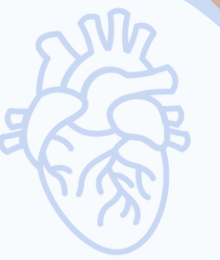

FOOT



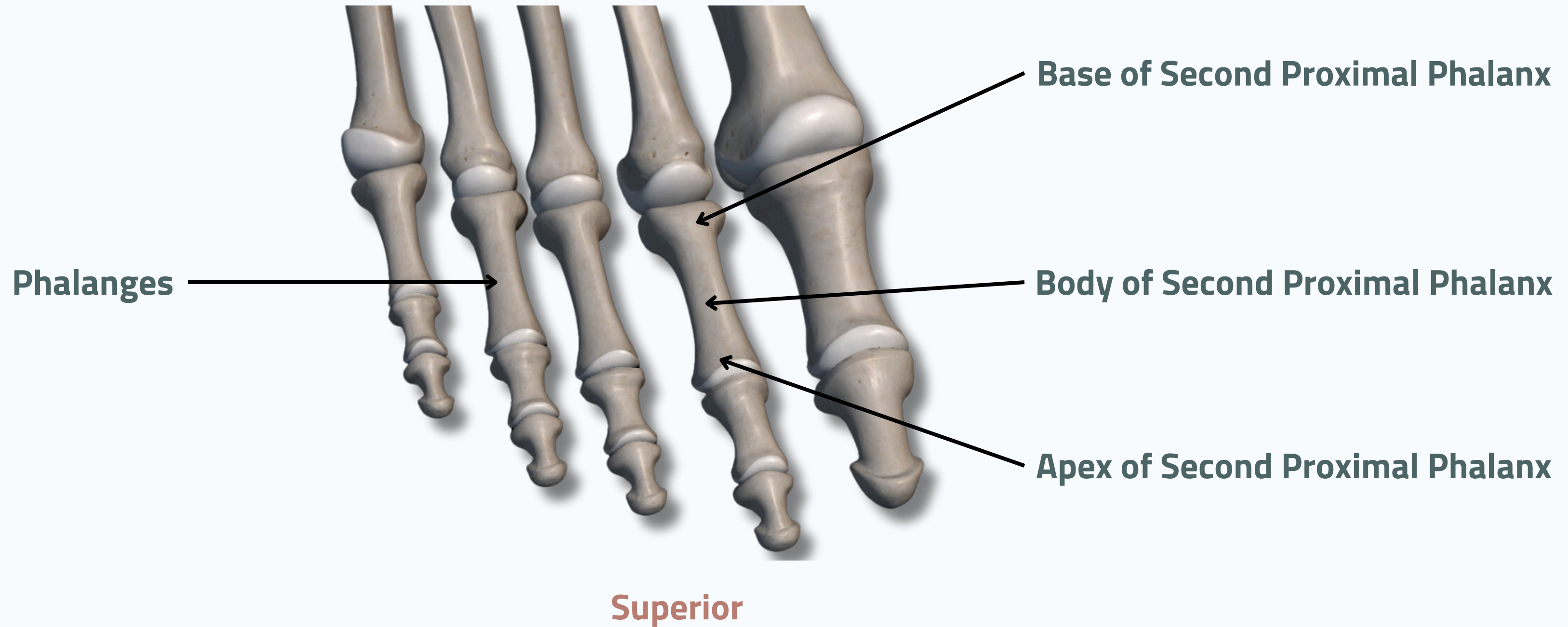

OSTEOLOGY

FOOT



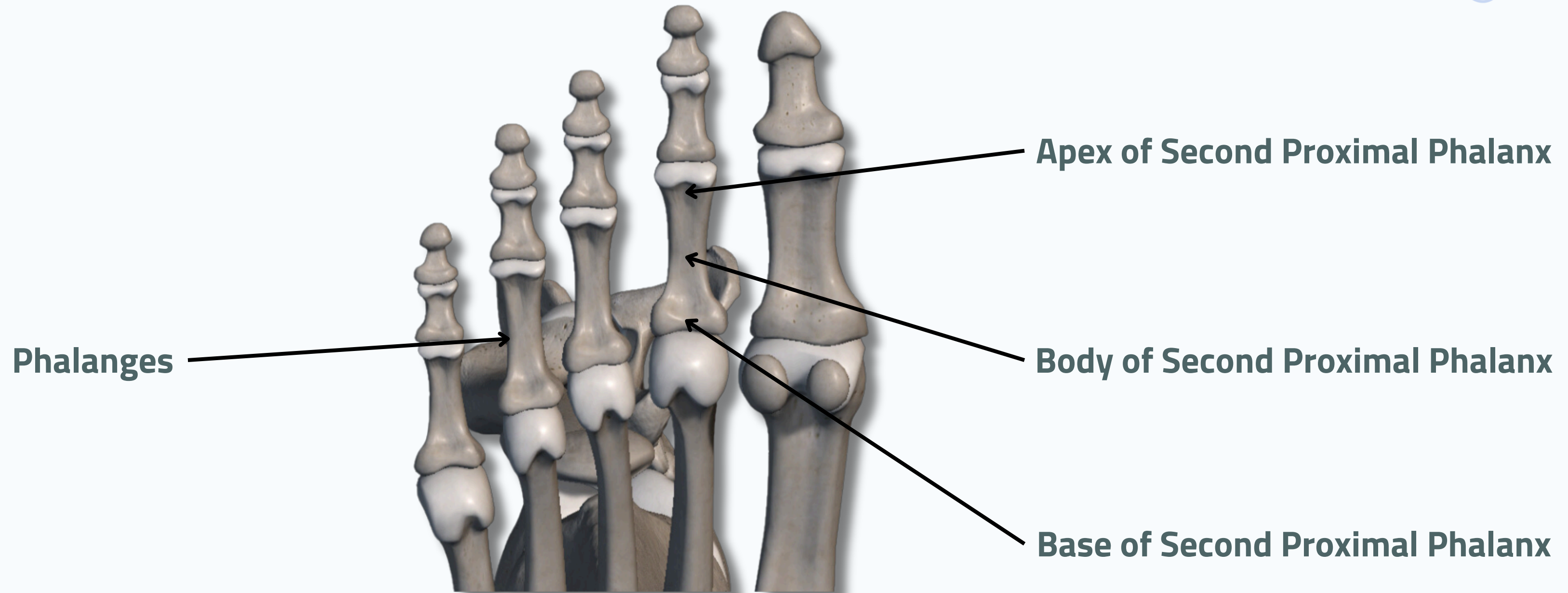

Inferior





Ankle Joint

Formed By :

- **Tibia**
- **Fibula**
- **Talus**



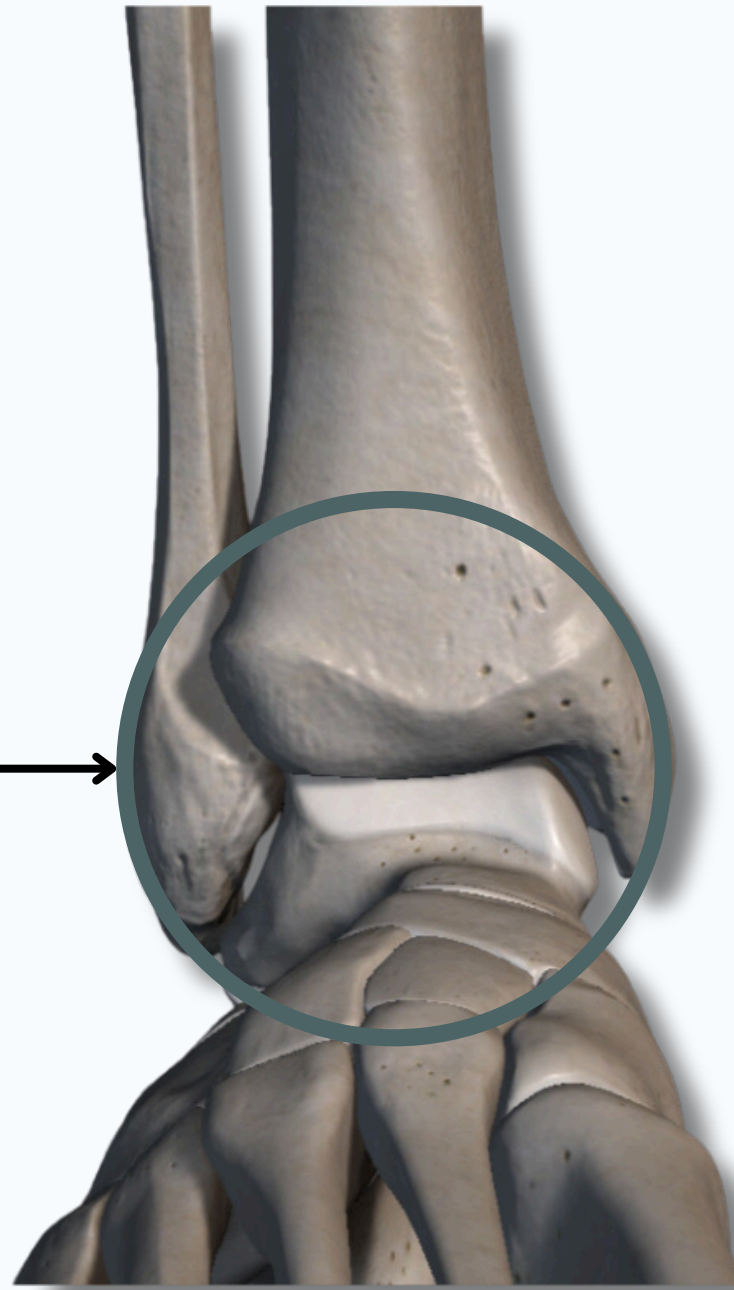

THANK YOU

EDITED BY



SATURN
MEDIC



ARECH

© ALL COPYRIGHT ARE RESERVED FOR
SATURN MEDIC AND ARECH

WWW.SATURNMEDIC.COM