ANATOMY OF THORAX REGION

PRACTICAL LECTURE - 2 -MUSCLES OF THORACIC REGION

EDITED BY



C ALL COPYRIGHT ARE RESERVED FOR SATURN MEDIC AND ARECH

WWW.SATURNMEDIC.COM

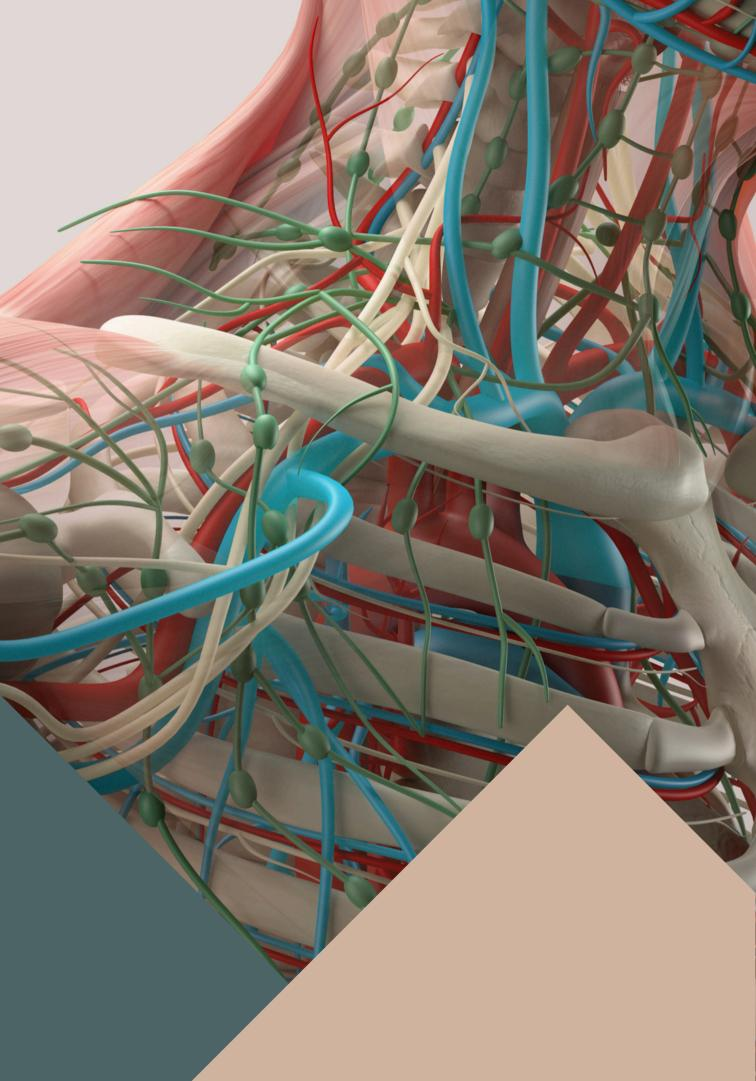



RNAL INTERCOSTAL MUSCLE

Origin : Inferior borders of first to eleventh **ribs**

External Intercostal Muscle-

Insertion : Superior borders of **ribs** immediately below origin site continue as Anterior Intercostal Membrane~

Action :

-Elevate ribs at their costovertebral joints -provide structural **support** to intercostal spaces

Anterior

www.saturnmedic.com





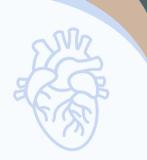

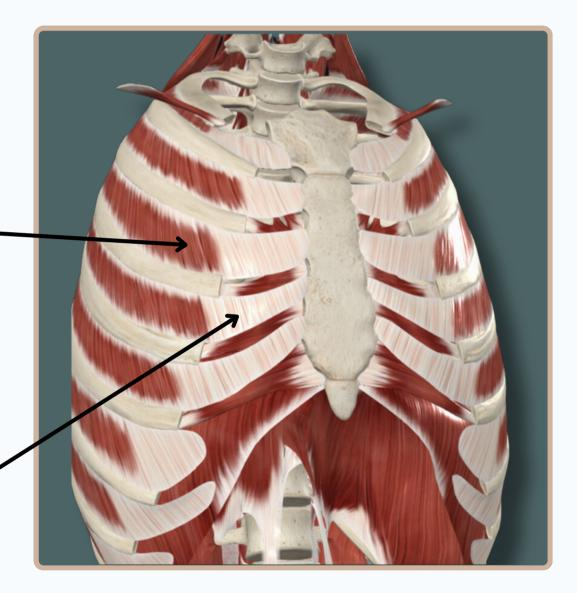



NAL INTERCOSTAL MUSCLE

Origin : Inferior borders of first to eleventh ribs and their adjacent costal cartilages.

Internal Intercostal Muscle-

Insertion : Superior borders of ribs and costal cartilages immediately below origin sites continue as Posterior Intercostal Membrane

Action :

-Depress ribs at their costovertebral joints provide structural **support** to intercostal spaces

Posterolateral

www.saturnmedic.com



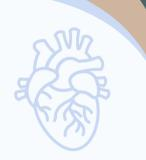

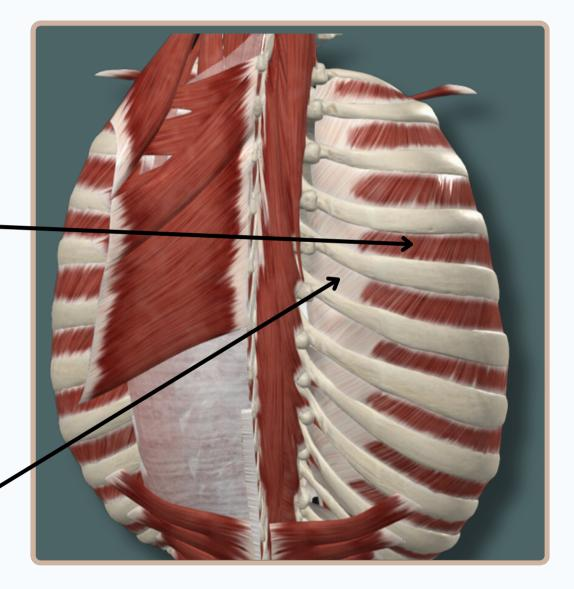



INNERMOST INTERCOSTAL MUSCLES

Origin : Inferior borders and internal surfaces of first to eleventh **ribs**

Innermost Intercostal Muscles

Insertion : Superior borders and internal surfaces of **ribs** immediately below origin sites

Action : -Elevate ribs at their costovertebral joints

Lateral

www.saturnmedic.com



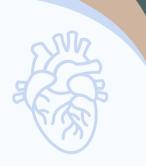

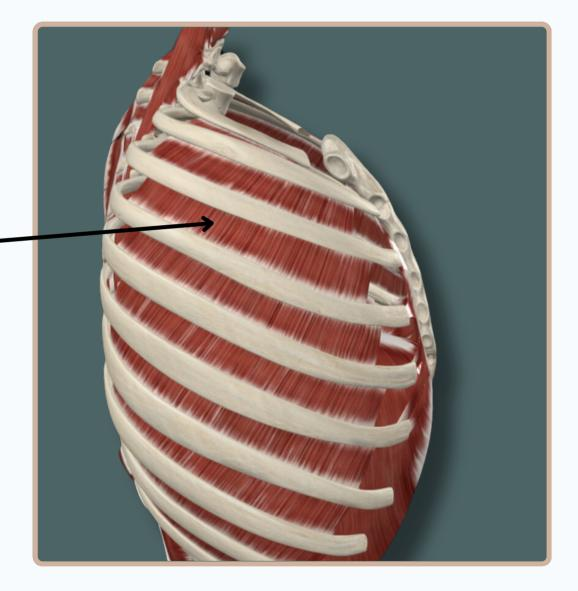

Nerve Supply : Intercostal Nerves (anterior

rami of thoracic nerves)



HOW TO DIFFERENTIATE BETWEEN INTERCOSTAL MUSCLES

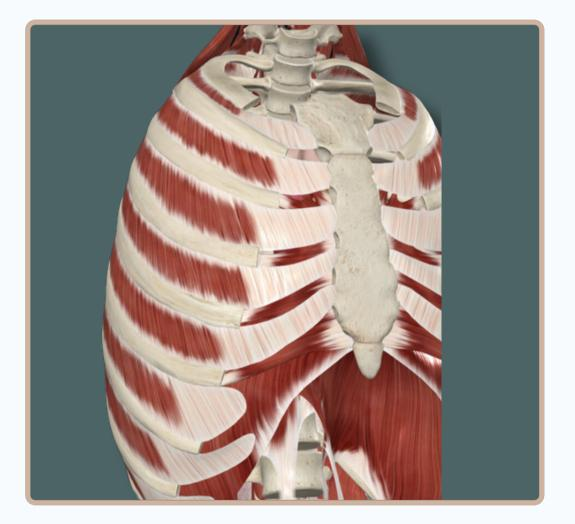

External Intercostal Muscle Muscles Fibers Directed Downward and Anteromedially

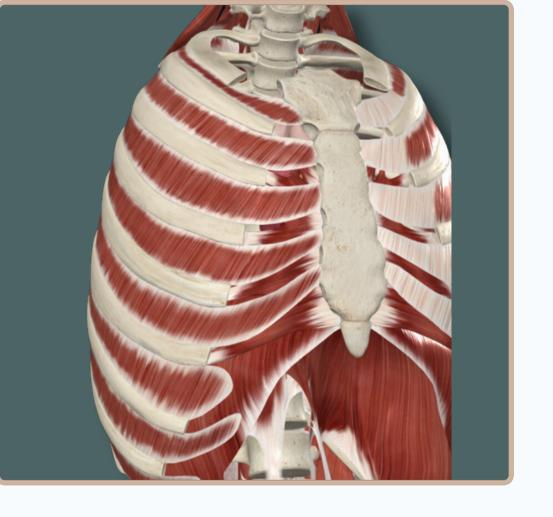

Internal Intercostal Muscle Muscles Fibers Directed Downward Backward and Laterally

ilon

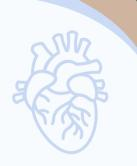

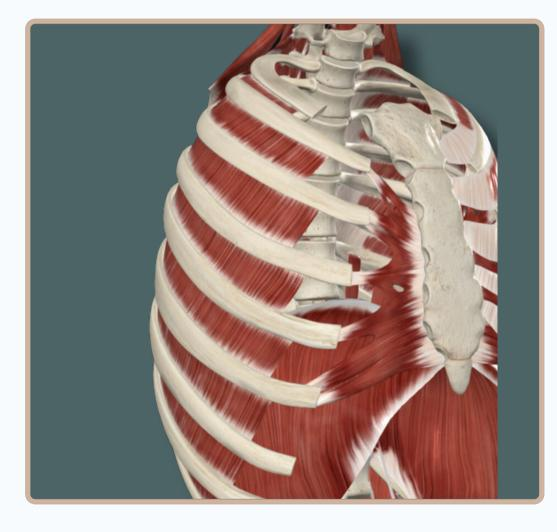

Innermost Intercostal Muscle Muscles Fibers Directed Downward Backward and Laterally



TRANSVERSUS THORACIS MUSCLE

Origin : Posterolateral aspects of body and xiphoid process of **sternum**

> Transversus Thoracis Muscle

Insertion : Internal surfaces of second to sixth costal **cartilages** and costal ends of adjacent **ribs**

Action : -Depresses ribs and their costal cartilages

Anterior

www.saturnmedic.com



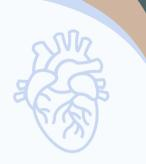

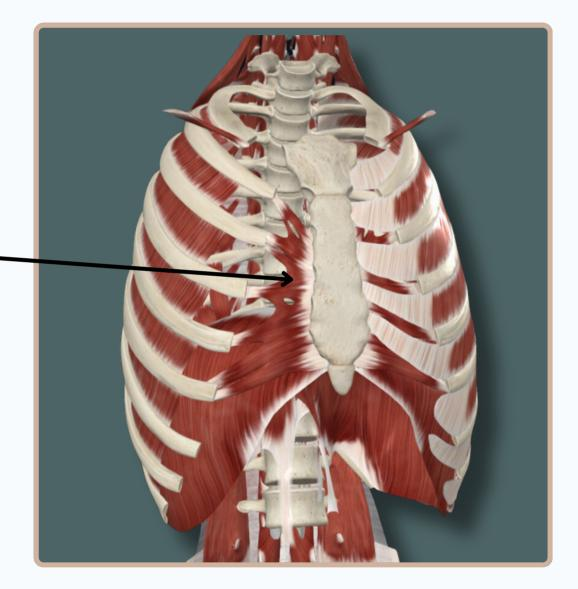



SUBCOSTAL MUSCLES

Origin : Internal surfaces of seventh to tenth **ribs**

Subcostal Muscles

Insertion : Internal surfaces of ninth to twelfth **ribs**

Action : -Depresses ribs and their costal cartilages

Anterior

www.saturnmedic.com

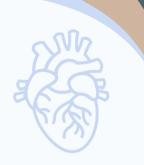

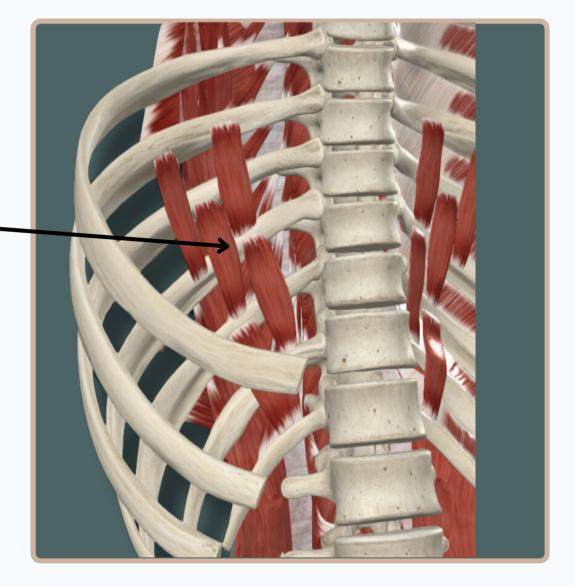



DIAPHRAGM

Origin : -Xiphoid process -internal surfaces of seventh to twelfth costal cartilages and adjacent **ribs** -medial and lateral **arcuate** ligaments L1-L3 vertebrae

Diaphragm

Insertion : Central tendon

Action : -Primary muscle of **inspiration**

Anterior

www.saturnmedic.com



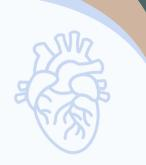

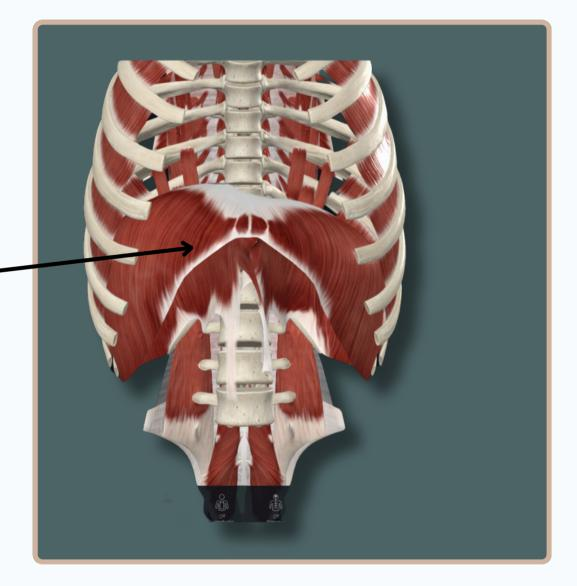

Nerve Supply : Phrenic Nerves (C3-C5)



DIAPHRAGM

Venacaval Hiatus It Transmits Inferior Vena Cava and Right **Phrenic** Nerve, Located at The Level of **T8**

Esophageal Hiatus It Transmits **Esophagus** With Right & Left Vagus Nerves, Located at The Level of **T10**



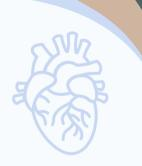

Aortic Hiatus It Transmits **Abdominal Aorta** Thoracic Duct and Azygos Vein Located at The Level of **T12**

THANK YOU

EDITED BY



C ALL COPYRIGHT ARE RESERVED FOR SATURN MEDIC AND ARECH

WWW.SATURNMEDIC.COM

