

# ANATOMY OF ABDOMEN

## PRACTICAL LECTURE - 5 - KIDNEY AND URETER

EDITED BY



SATURN  
MEDIC



ARECH

© ALL COPYRIGHT ARE RESERVED FOR  
SATURN MEDIC AND ARECH

[WWW.SATURNMEDIC.COM](http://WWW.SATURNMEDIC.COM)





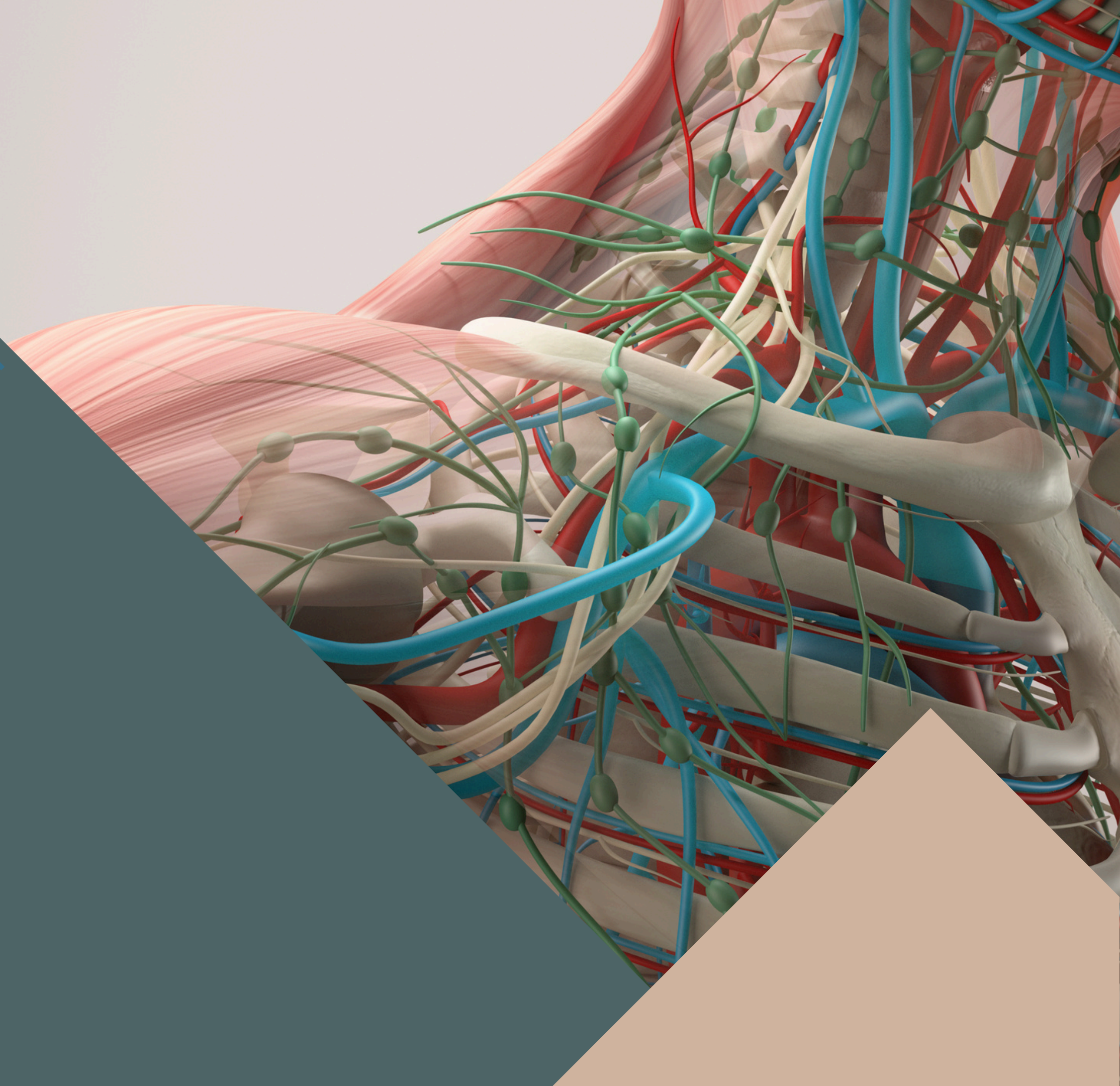

# ABDOMEN

## KIDNEY AND URETER

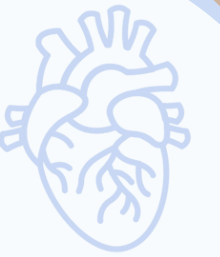

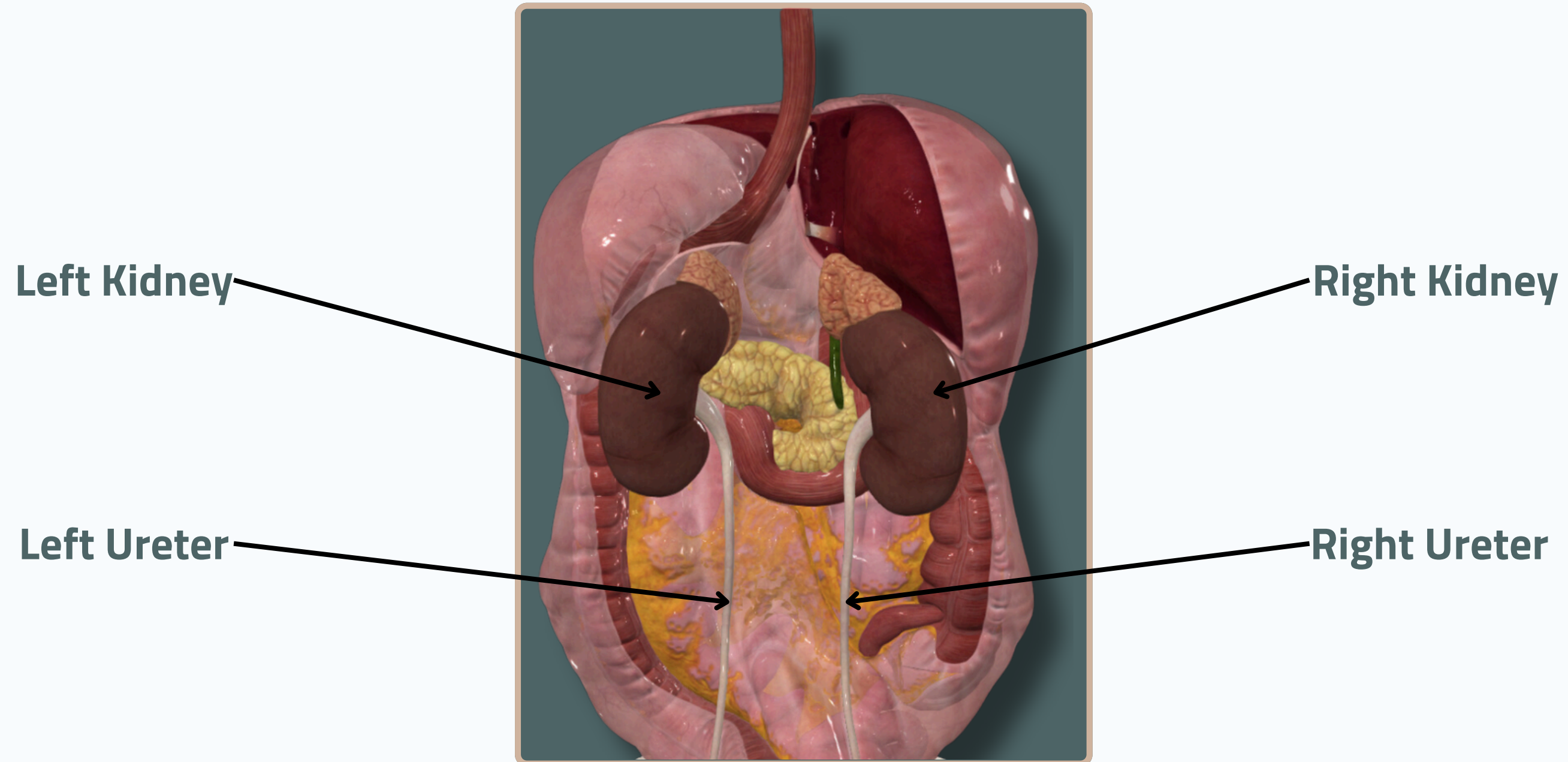

**Posterior View**



# ABDOMEN

## KIDNEY AND URETER



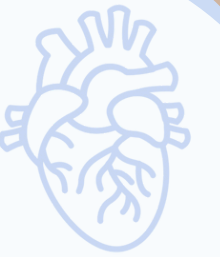

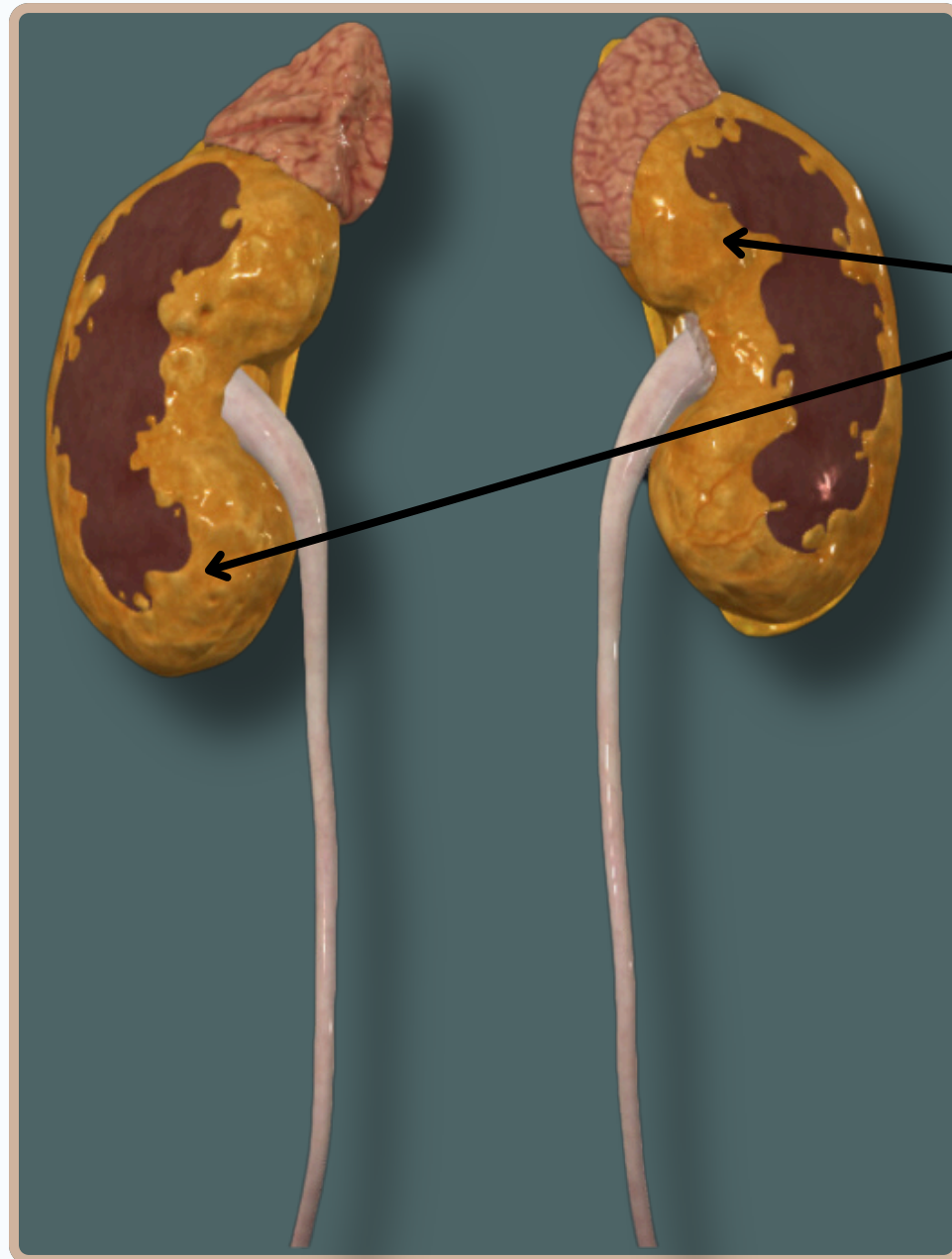

**Anterior View**

**Perirenal Fat Capsule**

**Pararenal Fat Body**



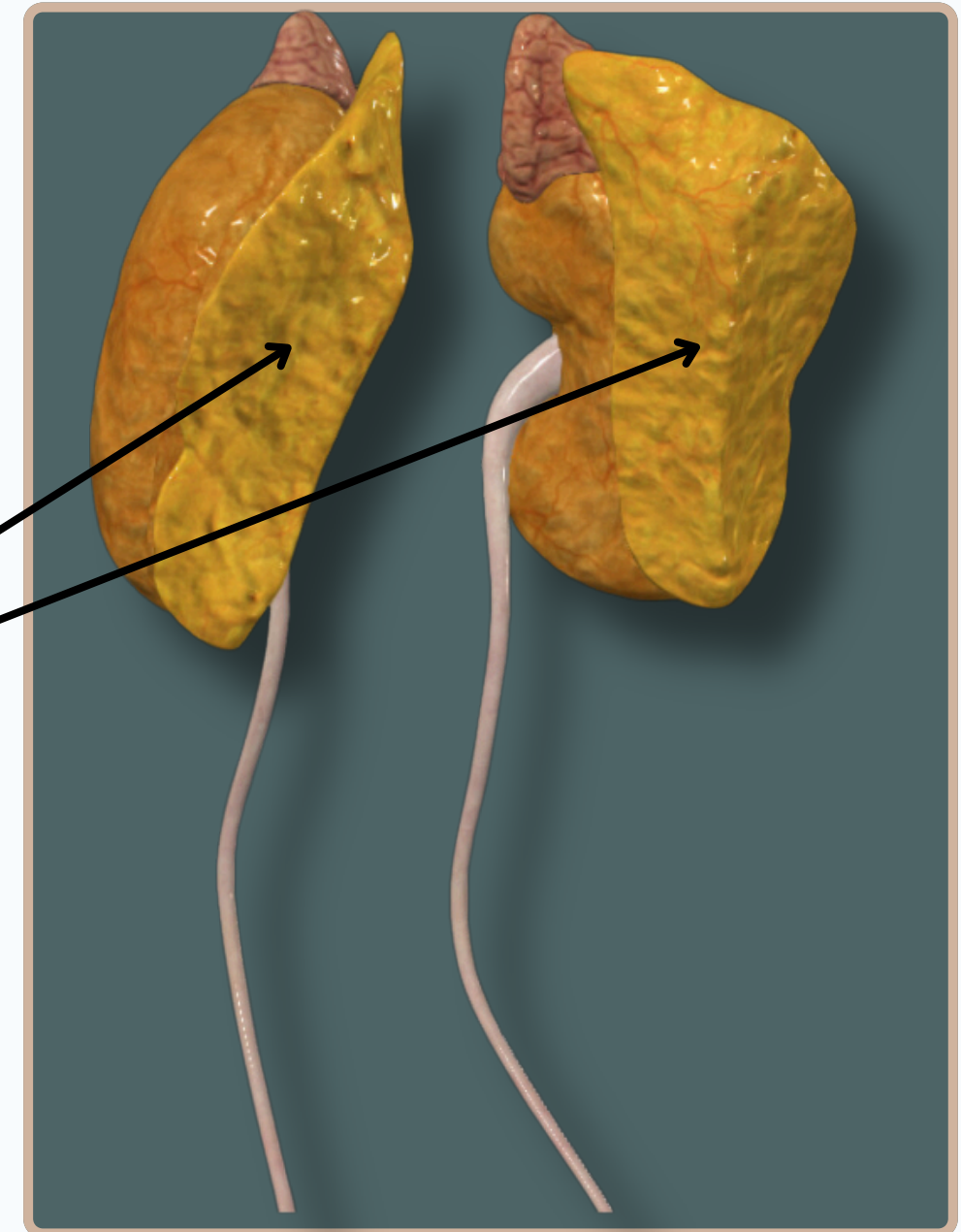

**Posterior View**

# ABDOMEN

## KIDNEY AND URETER



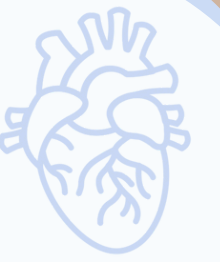

**Left Suprarenal Gland**  
**Crescent or Semilunar**  
(Half-Moon) Shaped

**Right Suprarenal Gland**  
**Triangular or Pyramid Shaped**

**Left Kidney**  
Left Kidney Is **Higher** Than  
Right Kidney Due To The **Liver**

**Right Kidney**



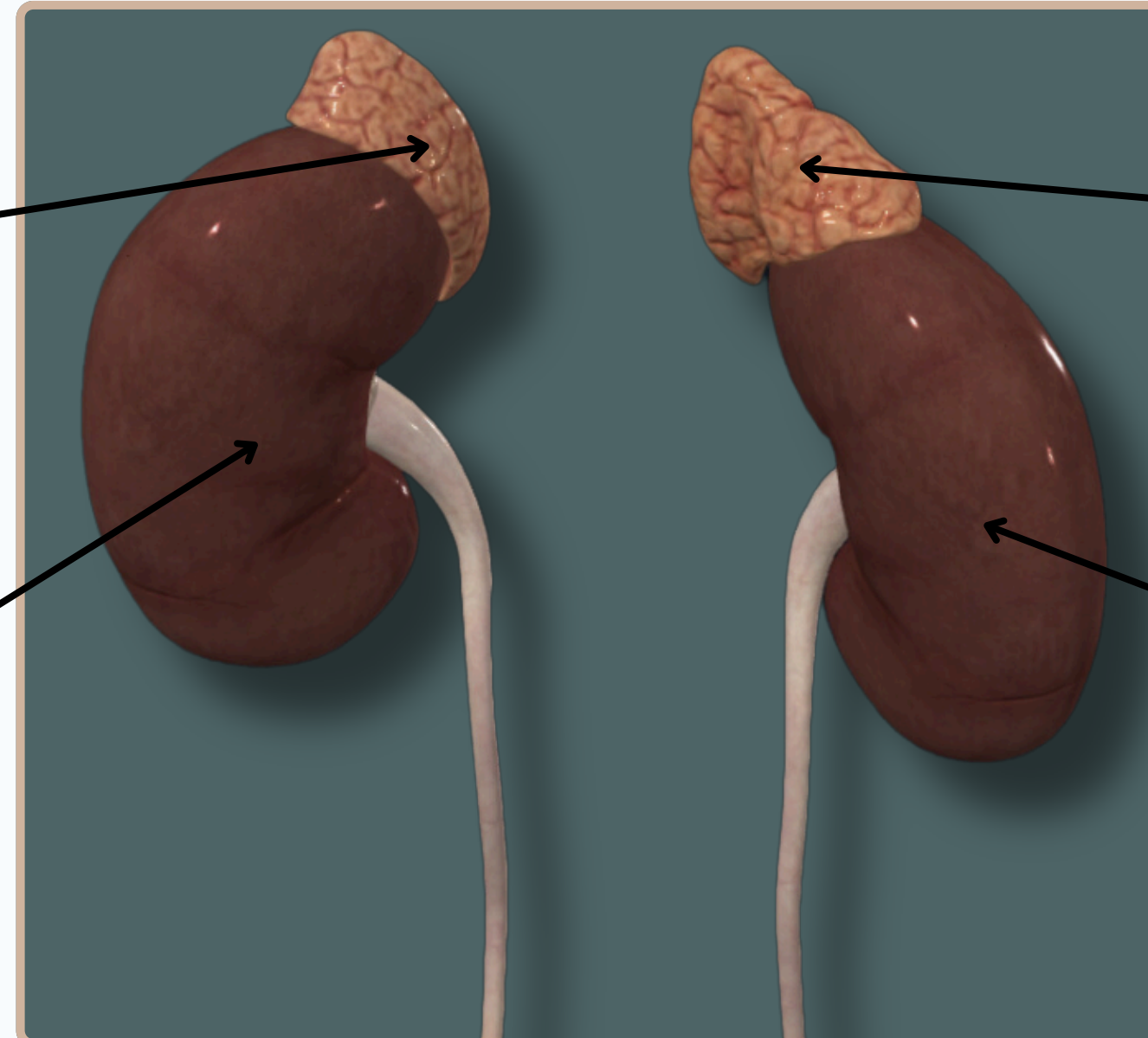

**Anterior View**

# ABDOMEN

## KIDNEY AND URETER

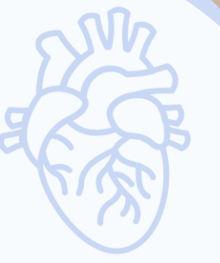

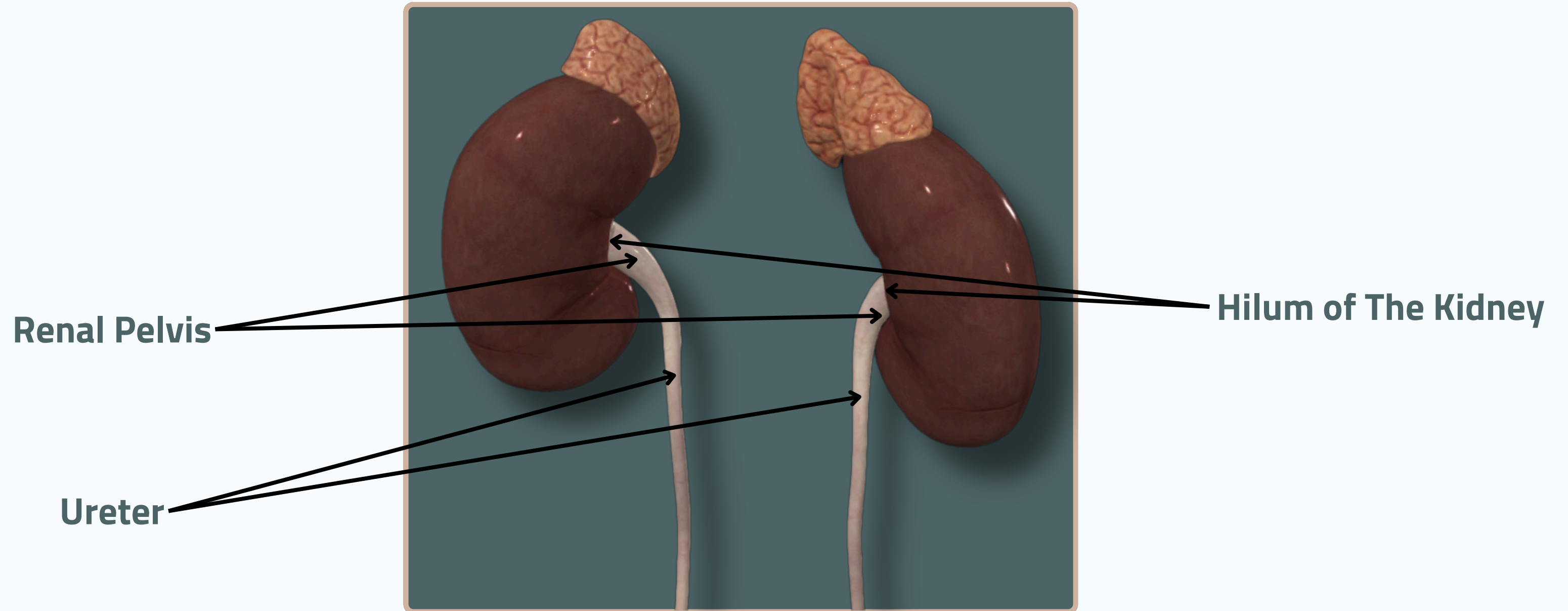

**Anterior View**



# ABDOMEN

## KIDNEY AND URETER



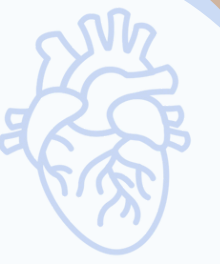

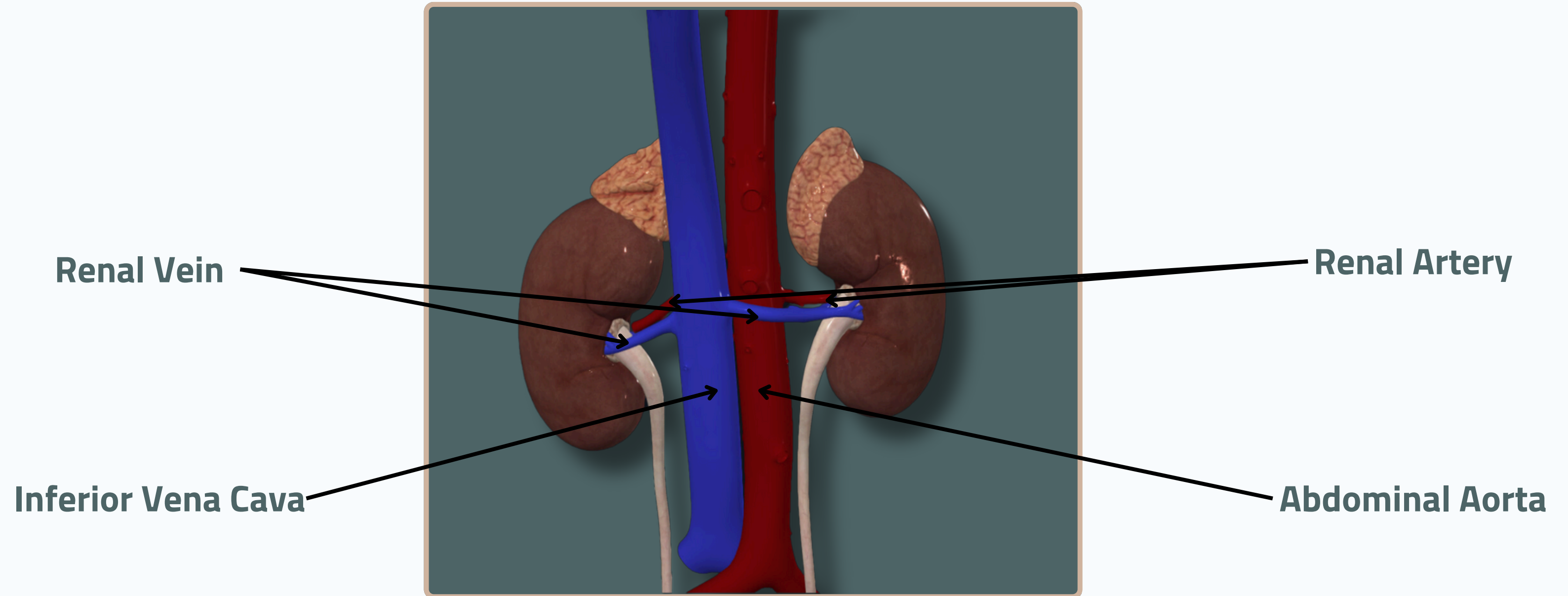

**Anterior View**



# THANK YOU

EDITED BY



SATURN  
MEDIC



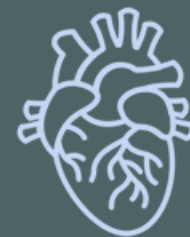

ARECH

© ALL COPYRIGHT ARE RESERVED FOR  
SATURN MEDIC AND ARECH

[WWW.SATURNMEDIC.COM](http://WWW.SATURNMEDIC.COM)