

# ANATOMY OF ABDOMEN

## PRACTICAL LECTURE - 3 - LIVER AND BILIARY TREE

EDITED BY



SATURN  
MEDIC



ARECH

© ALL COPYRIGHT ARE RESERVED FOR  
SATURN MEDIC AND ARECH

[WWW.SATURNMEDIC.COM](http://WWW.SATURNMEDIC.COM)



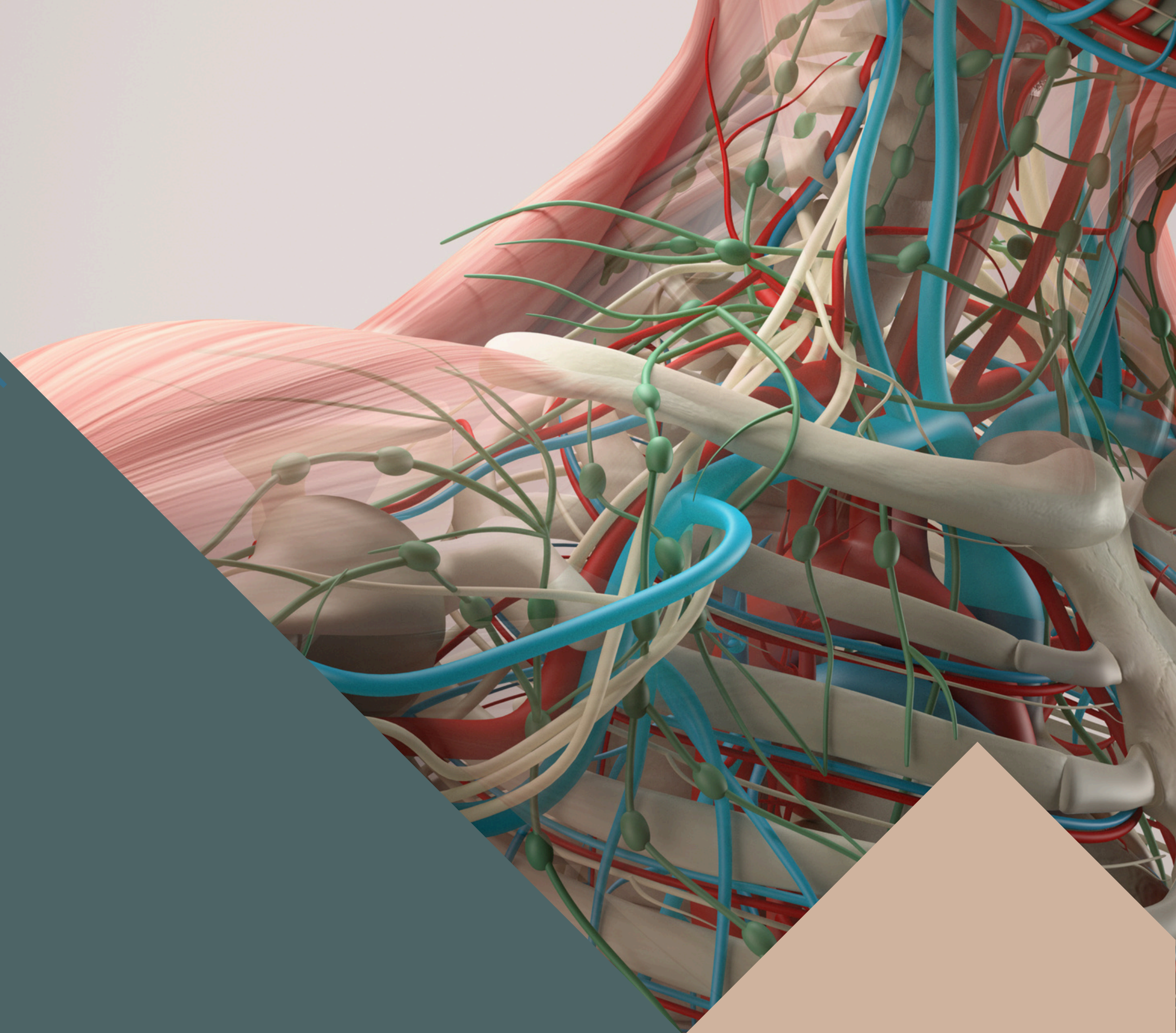

# ABDOMEN

## LIVER AND BILIARY TREE



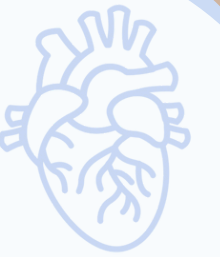

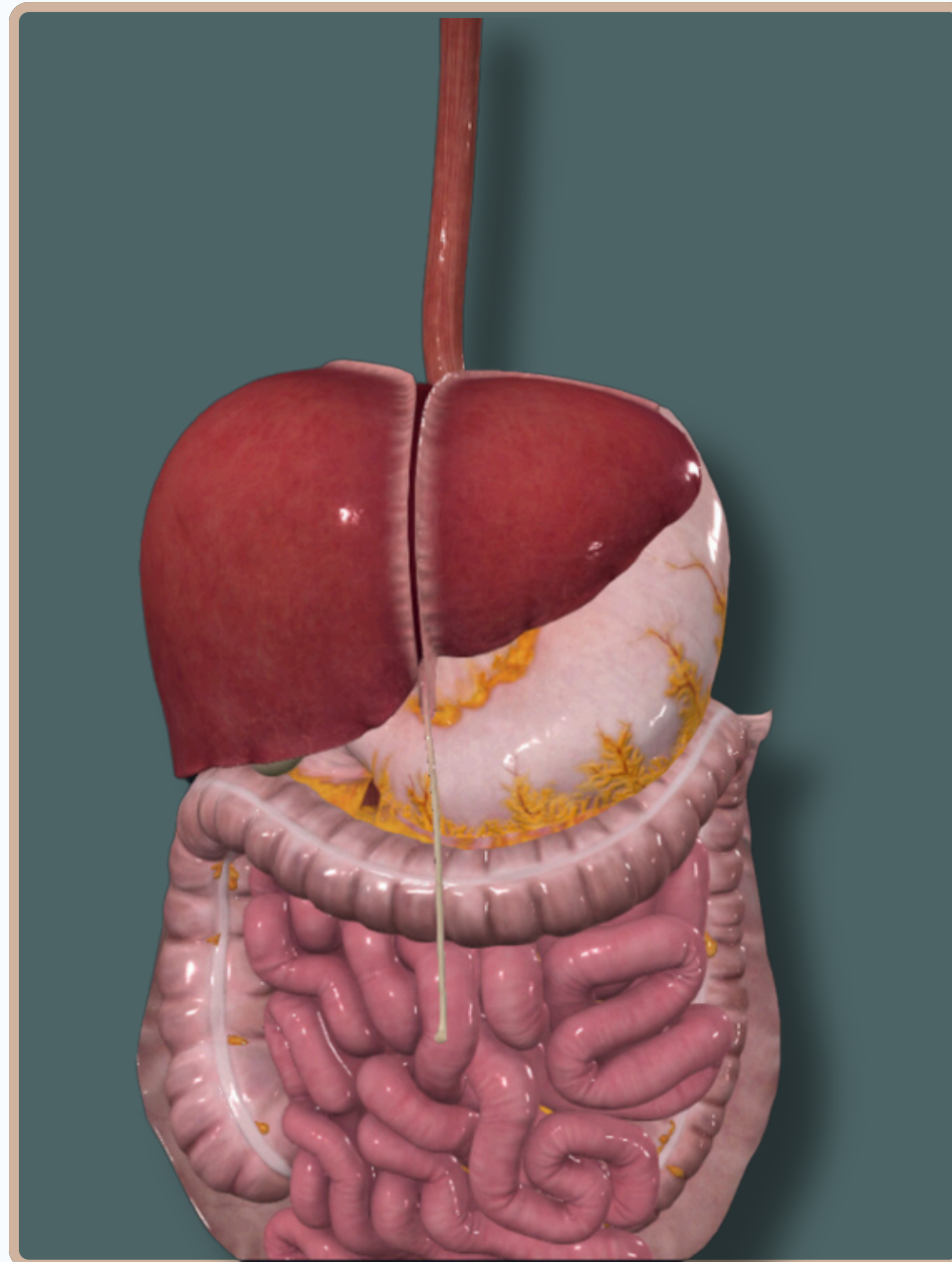

**Anterior View**



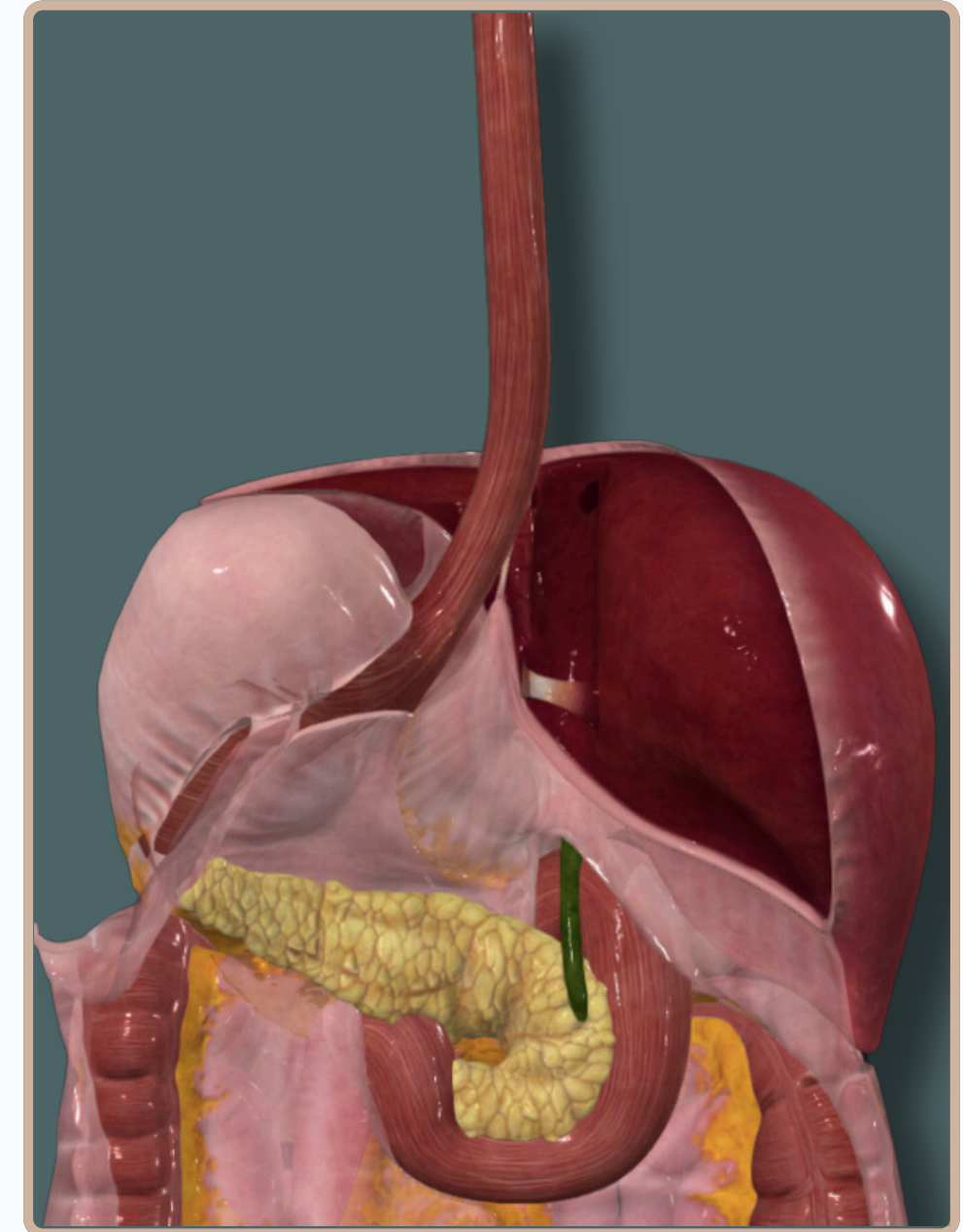

**Posterior View**

# ABDOMEN

## LIVER AND BILIARY TREE



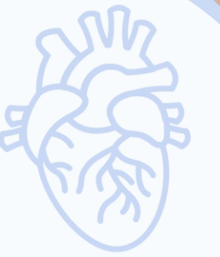

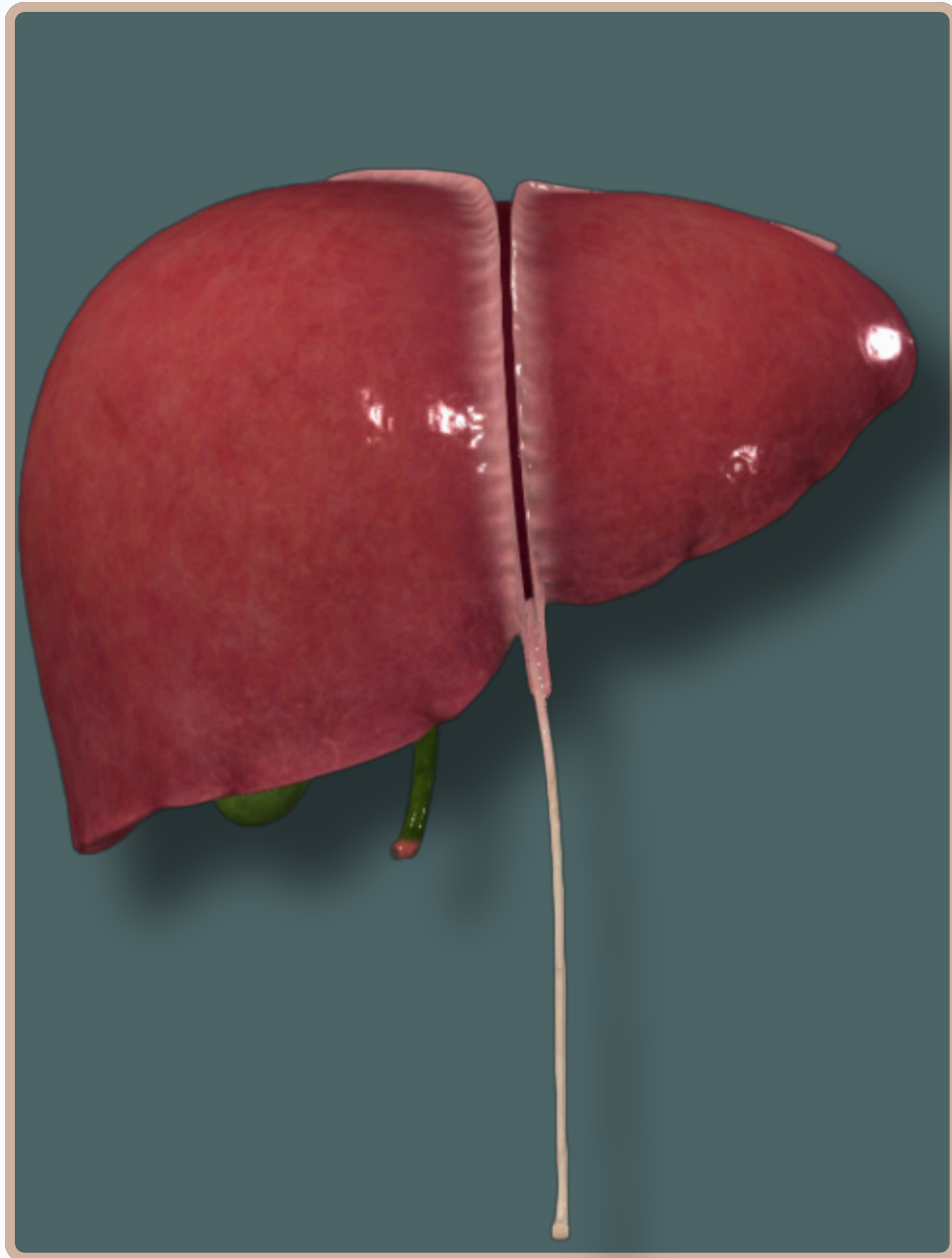

**Anterior View**



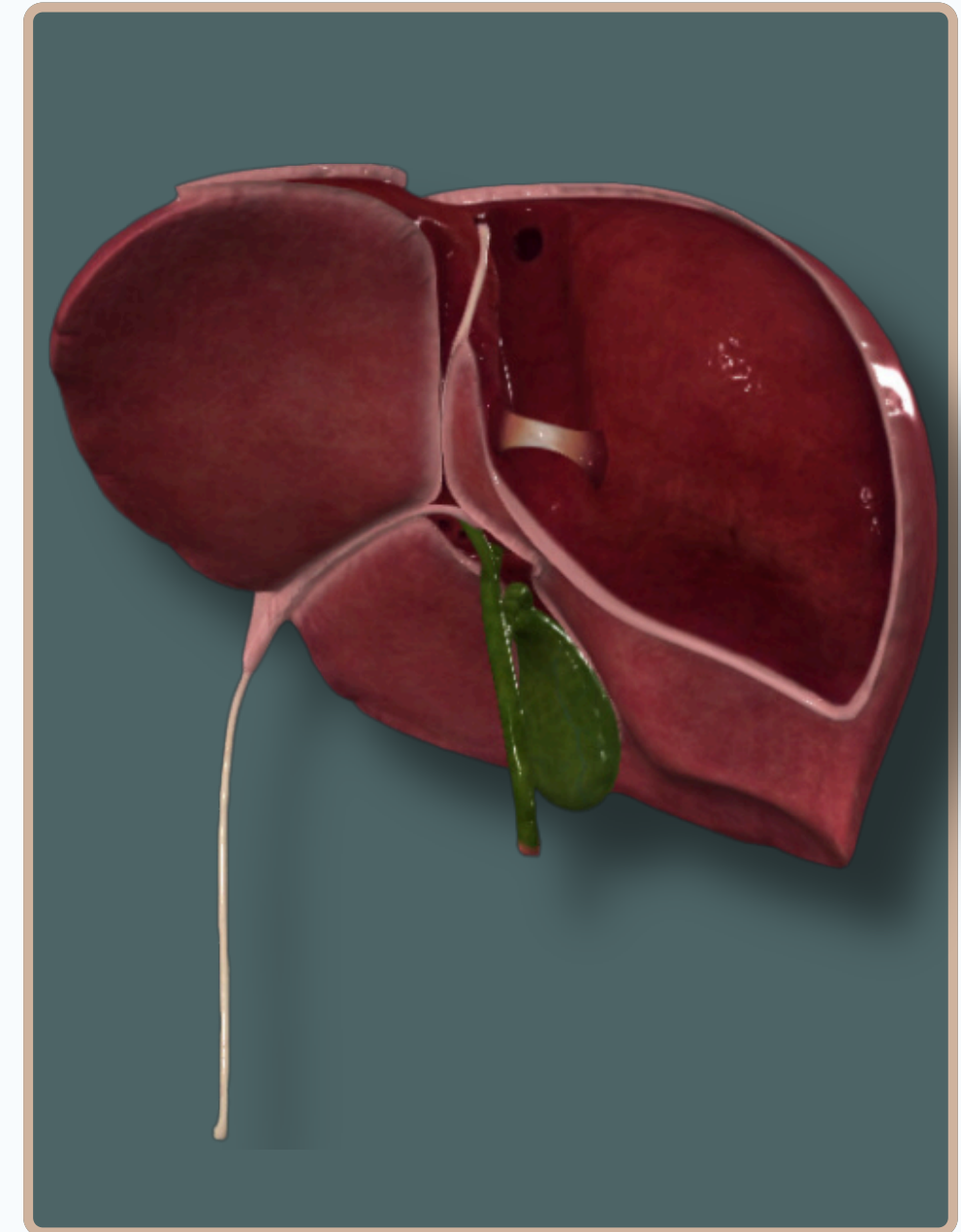

**Posterior View**

# ABDOMEN

## LIVER AND BILIARY TREE

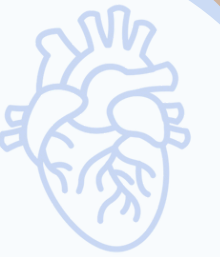

**Right Lobe of Liver**

**Left Lobe of Liver**

**Falciform Ligament**

**Round Ligament of Liver**



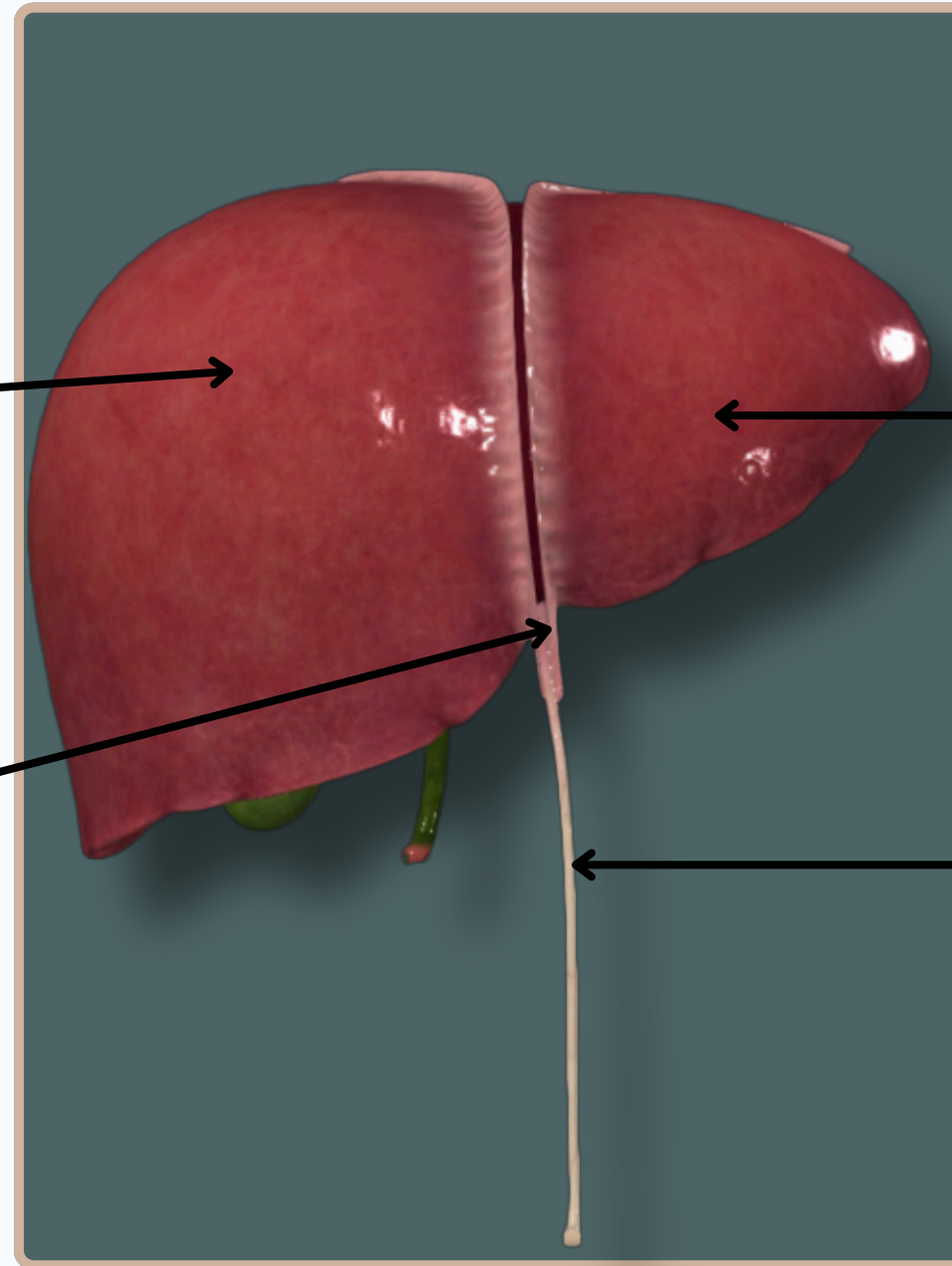

**Anterior View**



# ABDOMEN



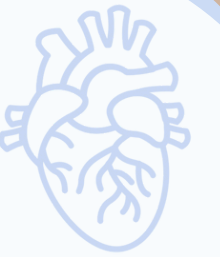

## LIVER AND BILIARY TREE



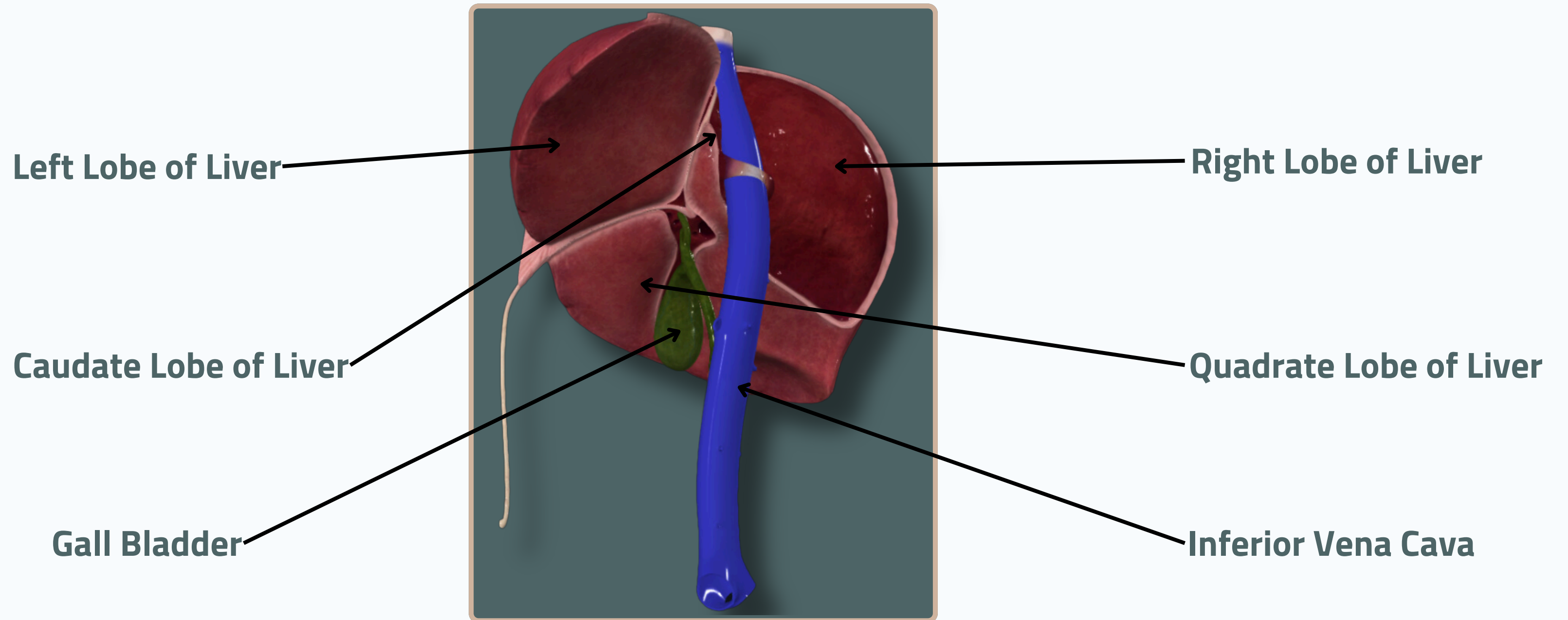

**Inferior View**

# ABDOMEN

## LIVER AND BILIARY TREE



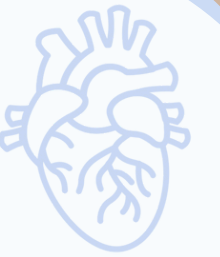

**Falciform Ligament**

**Ligamentum Venosum**

**Coronary Ligament**

**Hepatocaval Ligament**

**Triangular Ligament**



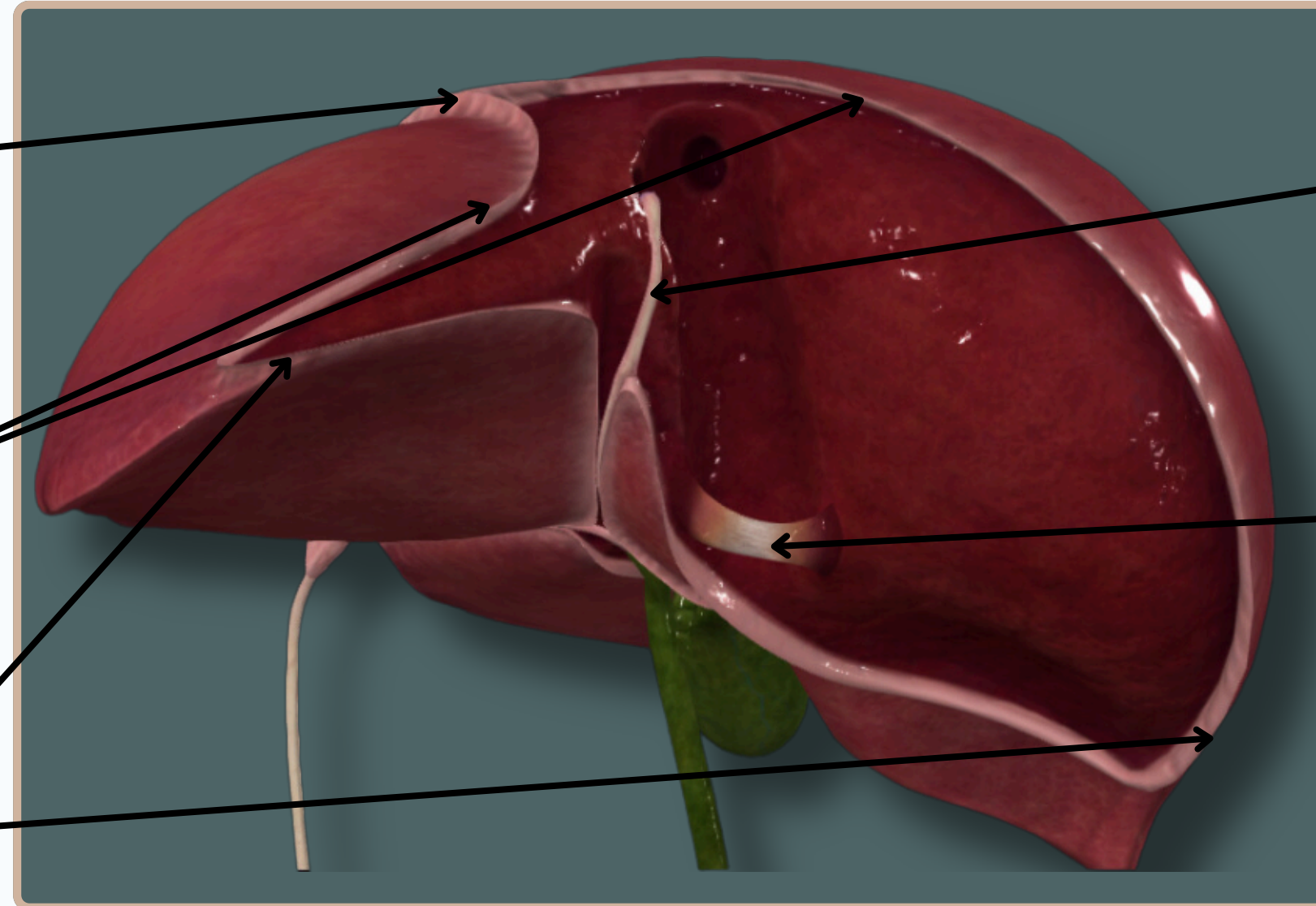

**Posterior View**

# ABDOMEN



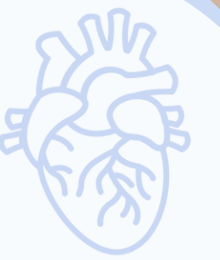

## LIVER AND BILIARY TREE

**Bare Area of Liver**  
Part Of The Liver That Is **Not**  
**Covered** By Peritoneum



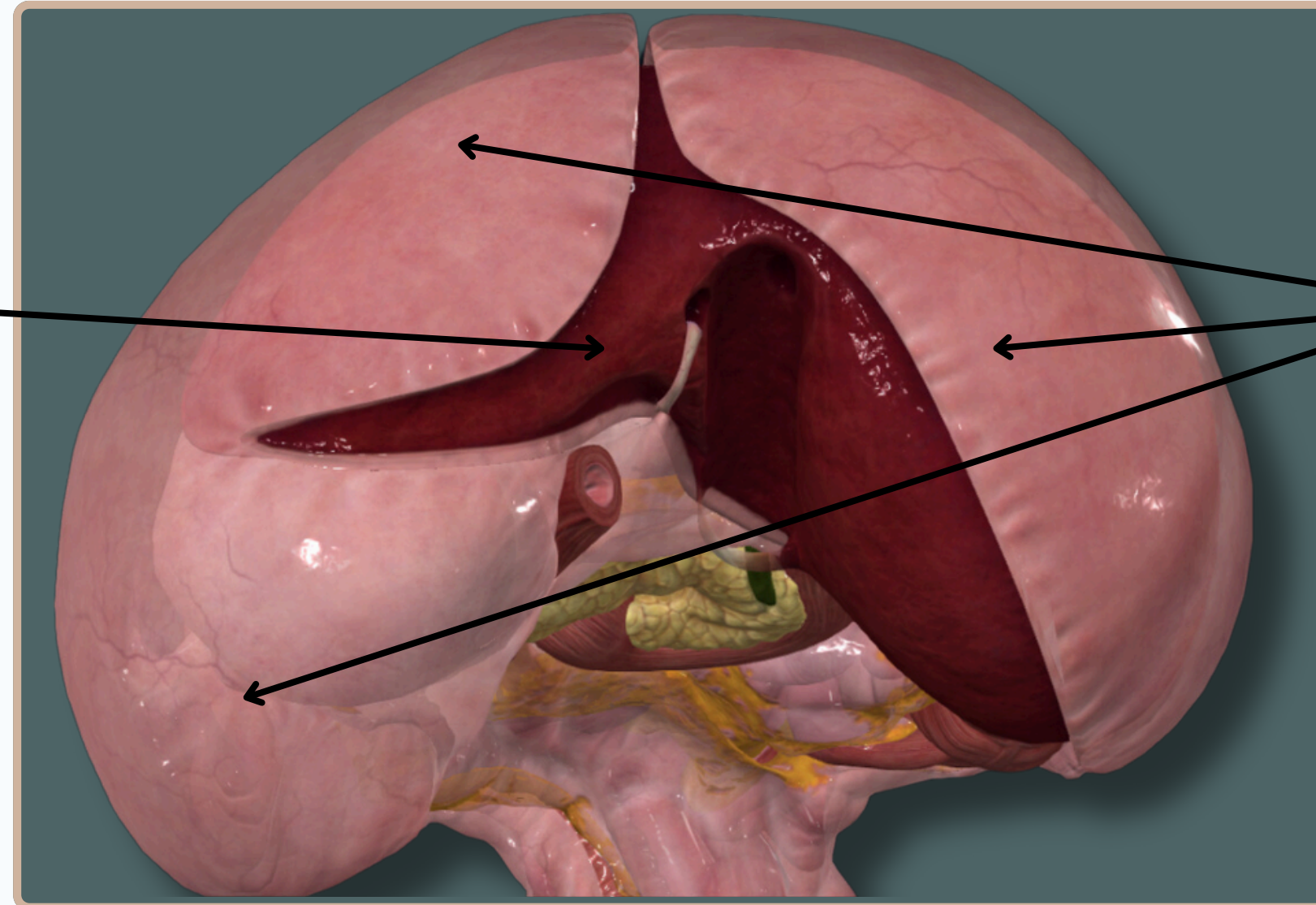

**Diaphragmatic Part**  
**of Peritoneum**

**Superior View**



# ABDOMEN



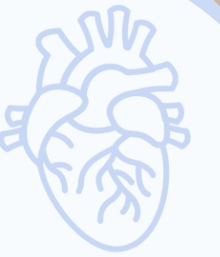

## LIVER AND BILIARY TREE

### Gall Bladder

The Gallbladder Is A Small, **Pear-Shaped** Organ Located **Beneath** The Liver. Its Main **Function** Is To **Store** And **Concentrate** Bile Produced By The Liver. When You **Eat**, The Gallbladder **Releases** **Bile** Into The Small Intestine To Help Digest **Fats**



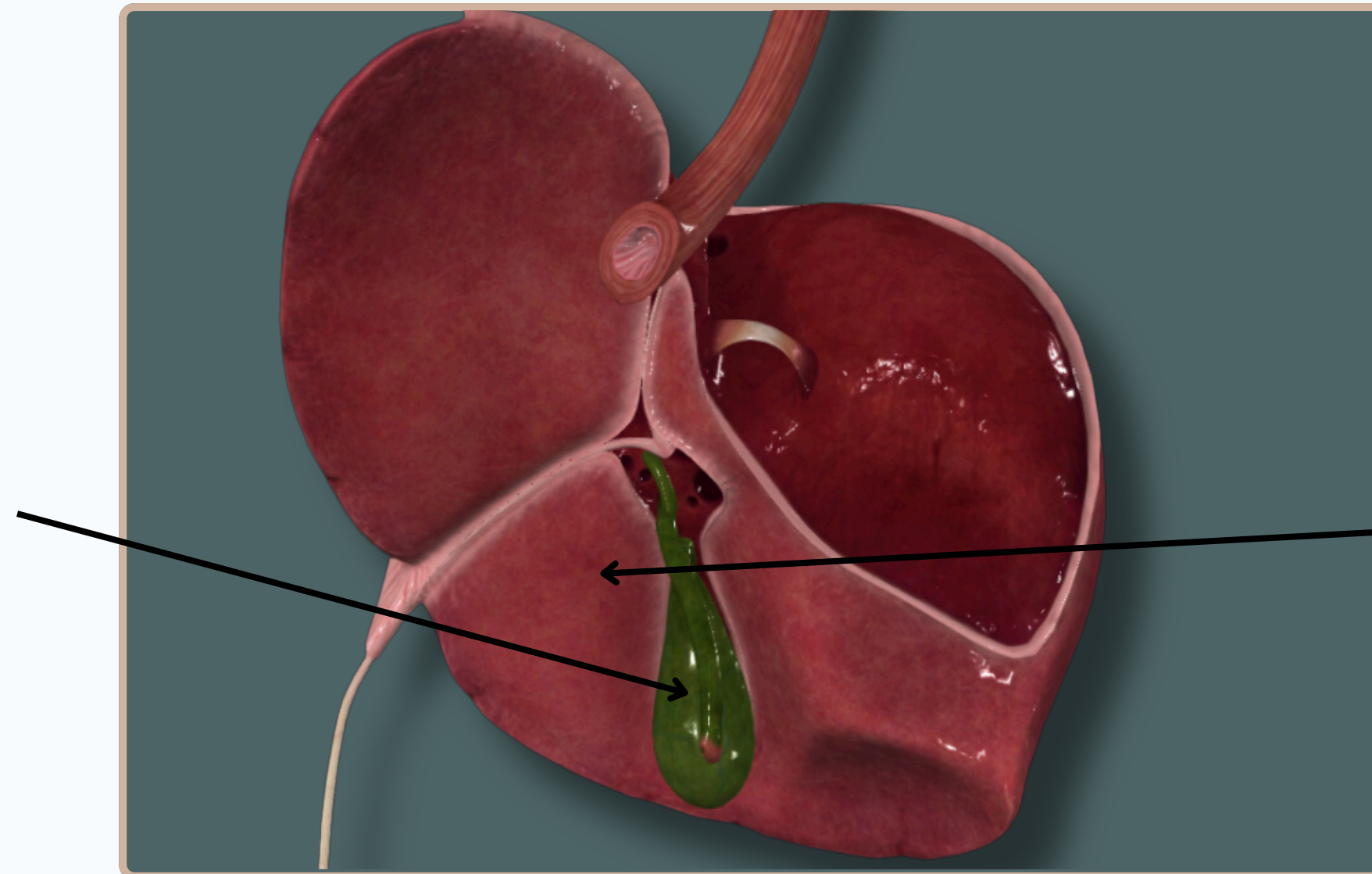

**Quadrate Lobe  
of Liver**

**Posterior View**

# ABDOMEN



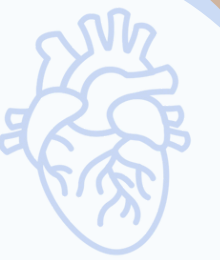

## LIVER AND BILIARY TREE



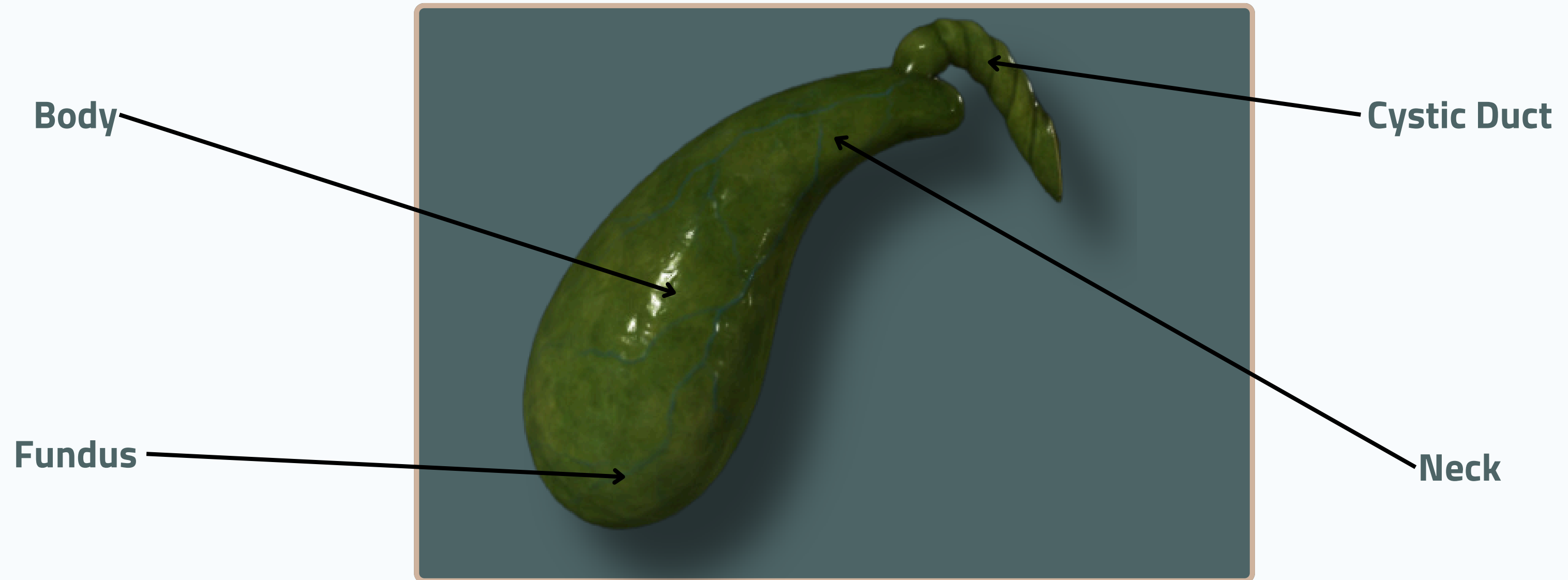

**Anterior View**



# ABDOMEN



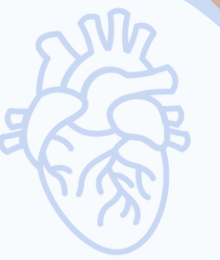

## LIVER AND BILIARY TREE

**Left Hepatic Duct**

**Branches of Hepatic Ducts**

**Common Hepatic Duct**

Right And Left **Hepatic Duct**  
Form Common Hepatic Duct

**Right Hepatic Duct**

**Common Bile Duct**

Common **Hepatic** Duct And **Cystic**  
Duct Form Common Bile Duct

**Cystic Duct**



**Posterior View**

# ABDOMEN

## LIVER AND BILIARY TREE





**Main Pancreatic Duct  
(Wirsung)**



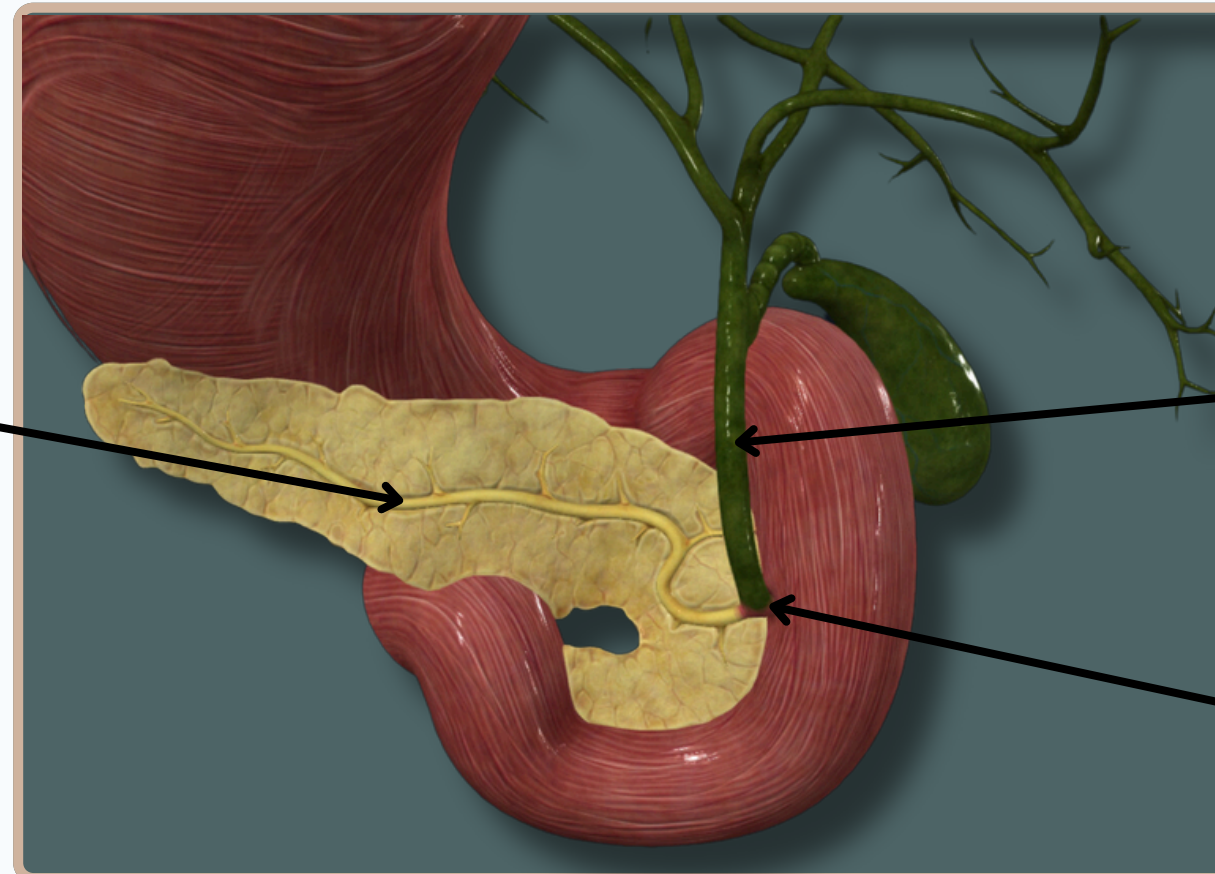

**Bile Duct**

**Hepatopancreatic Ampulla**

**Posterior View**

# THANK YOU

EDITED BY



SATURN  
MEDIC



ARECH

© ALL COPYRIGHT ARE RESERVED FOR  
SATURN MEDIC AND ARECH

[WWW.SATURNMEDIC.COM](http://WWW.SATURNMEDIC.COM)