

ANATOMY OF ABDOMEN

PRACTICAL LECTURE - 4 - SMALL AND LARGE INTESTINE

EDITED BY



SATURN
MEDIC



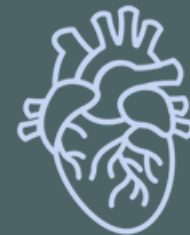

ARECH

© ALL COPYRIGHT ARE RESERVED FOR
SATURN MEDIC AND ARECH

WWW.SATURNMEDIC.COM



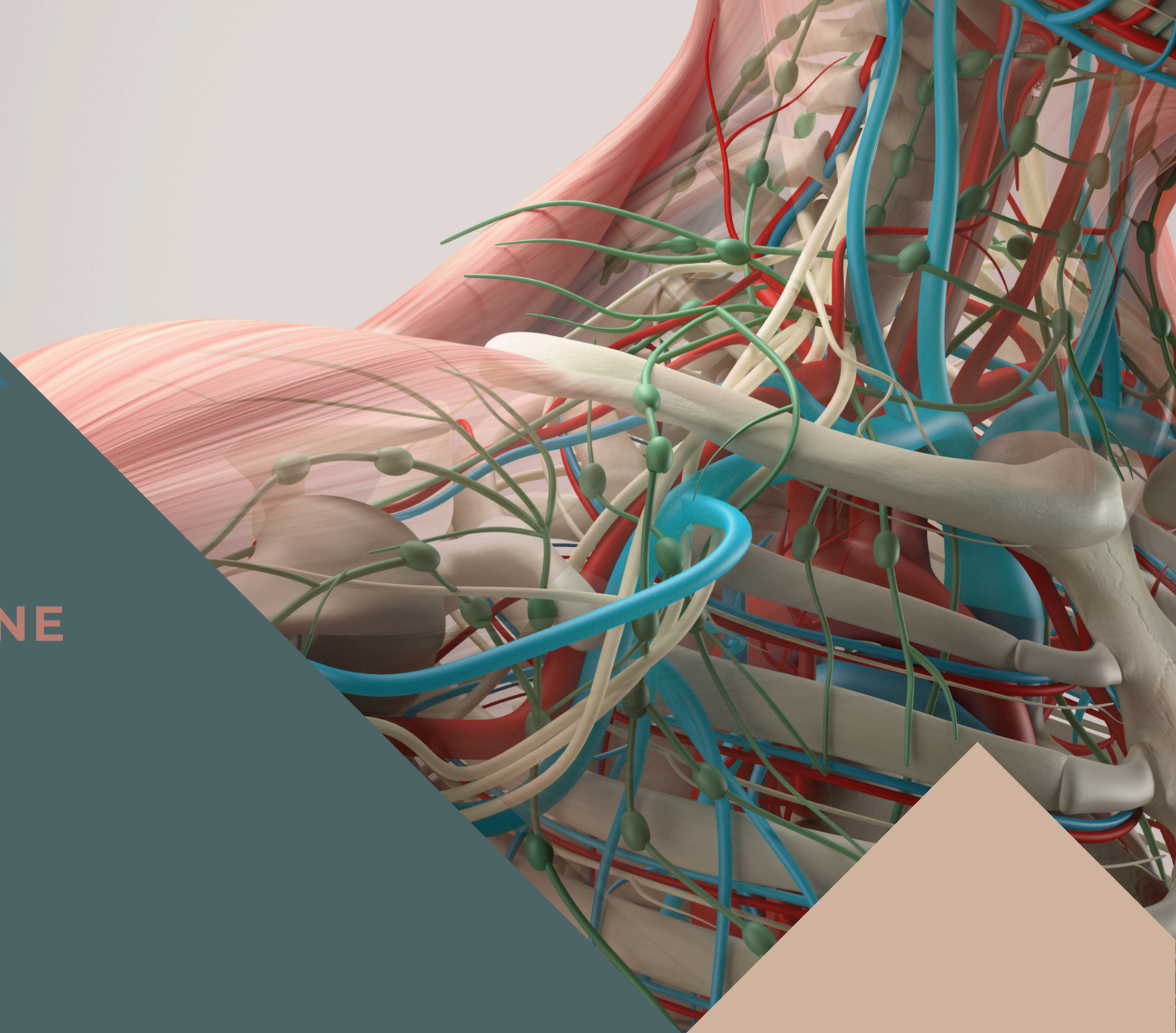

ABDOMEN

SMALL INTESTINE



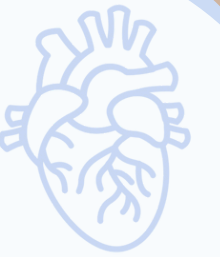

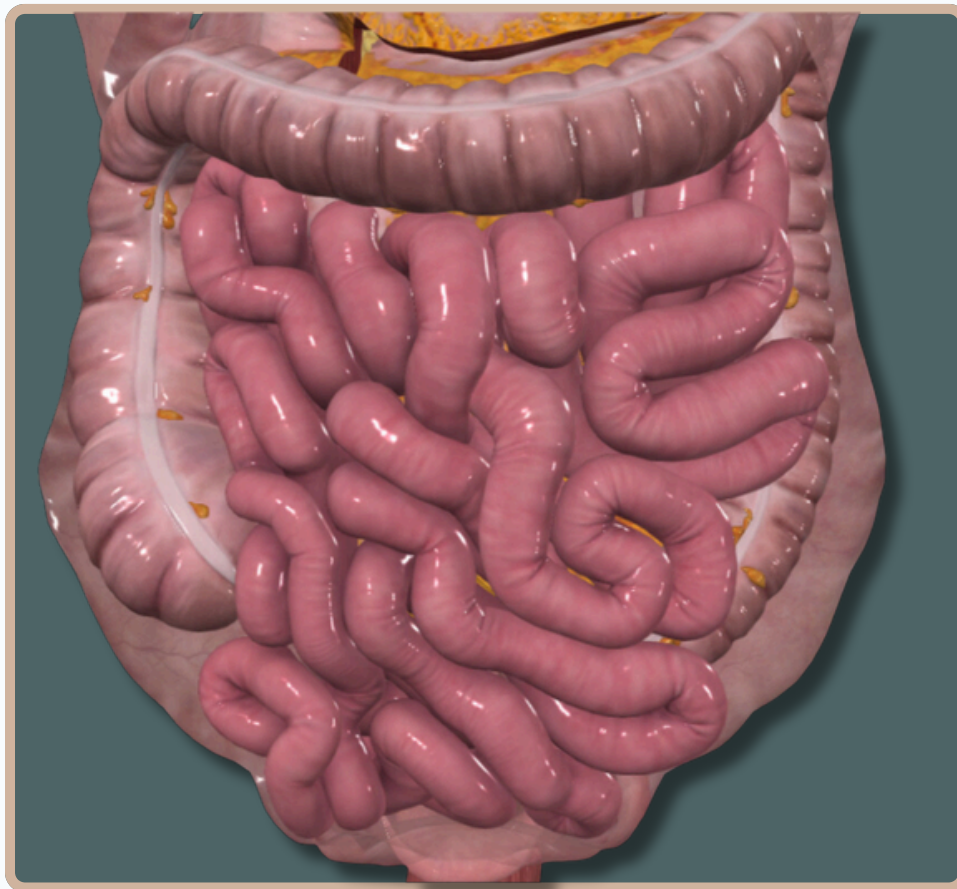

Anterior View

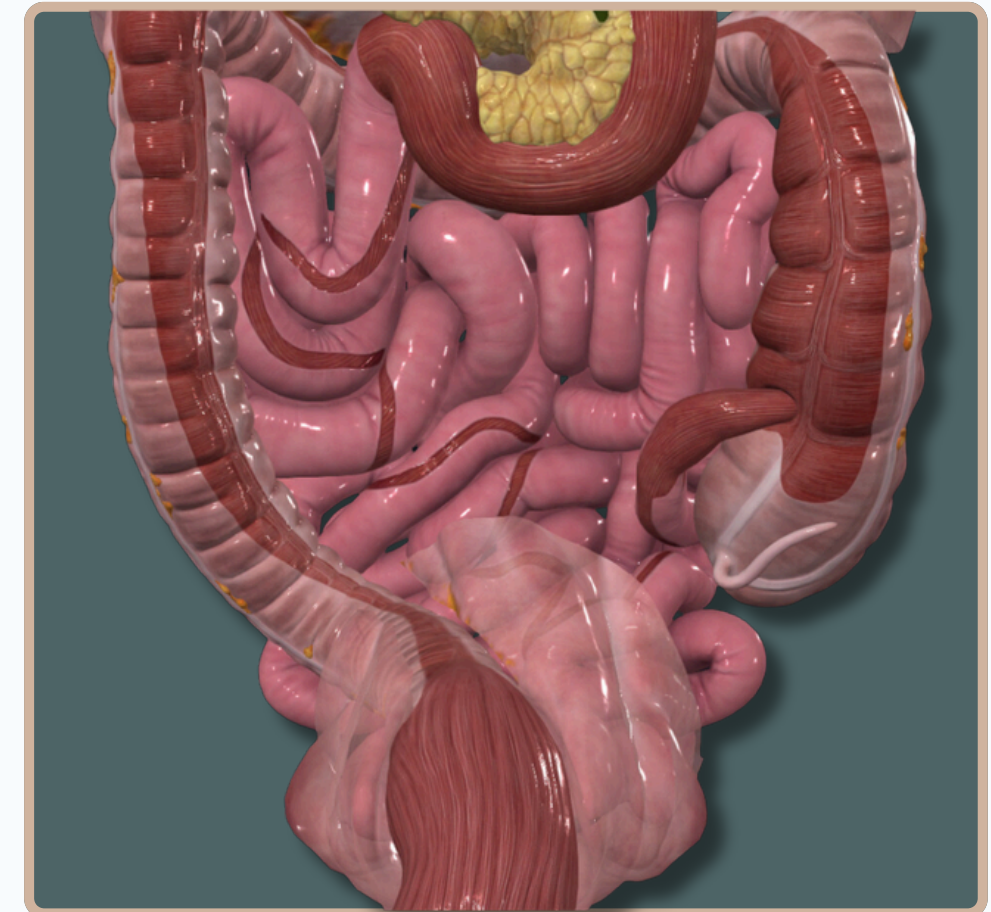

Posterior View



ABDOMEN

SMALL INTESTINE



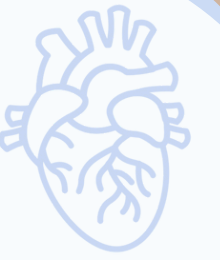

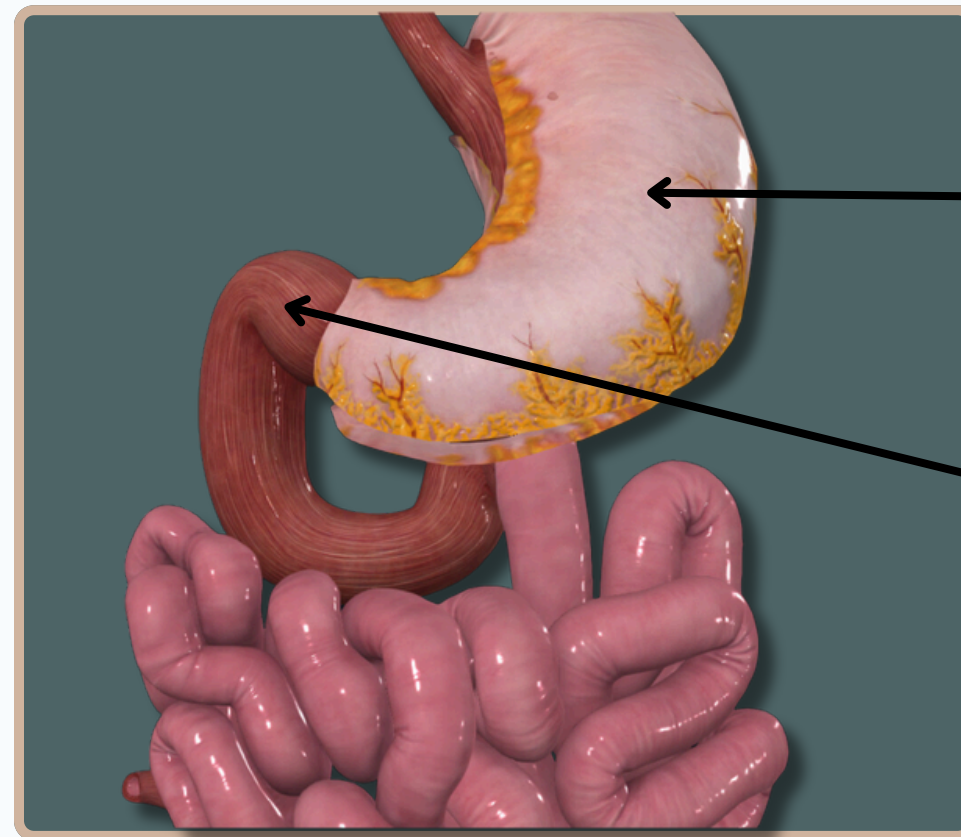

Anterior View

Stomach

Duodenum



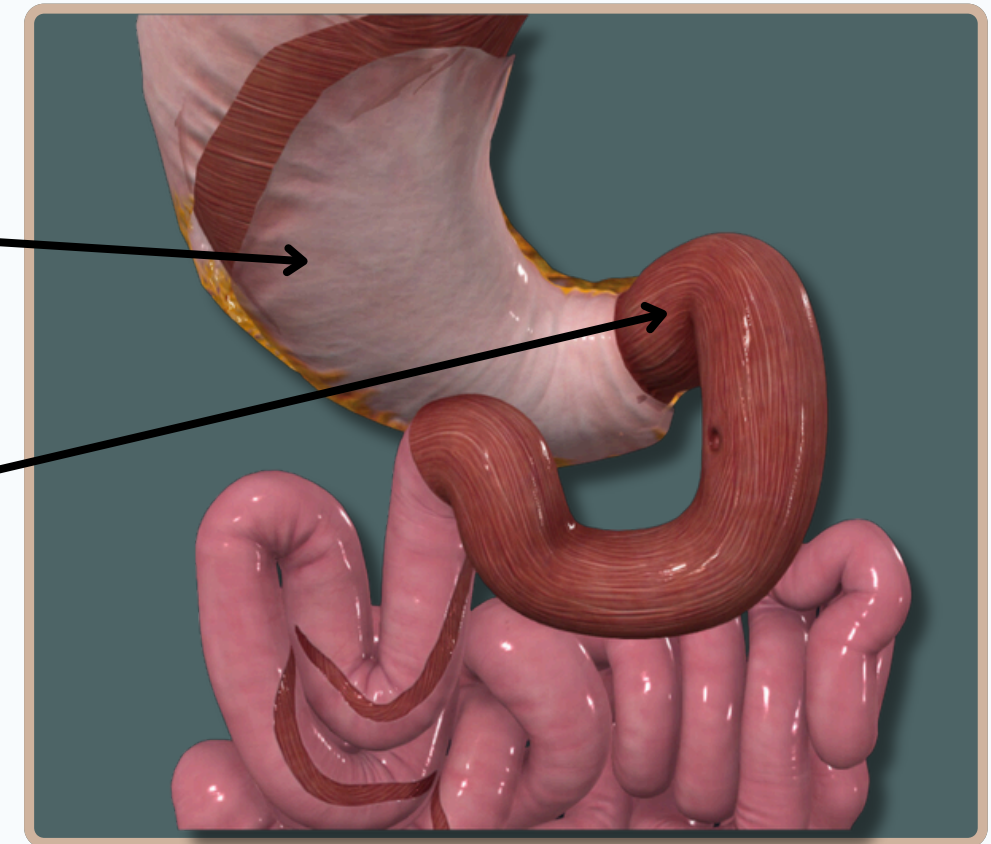

Posterior View



ABDOMEN



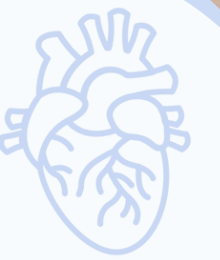

SMALL INTESTINE

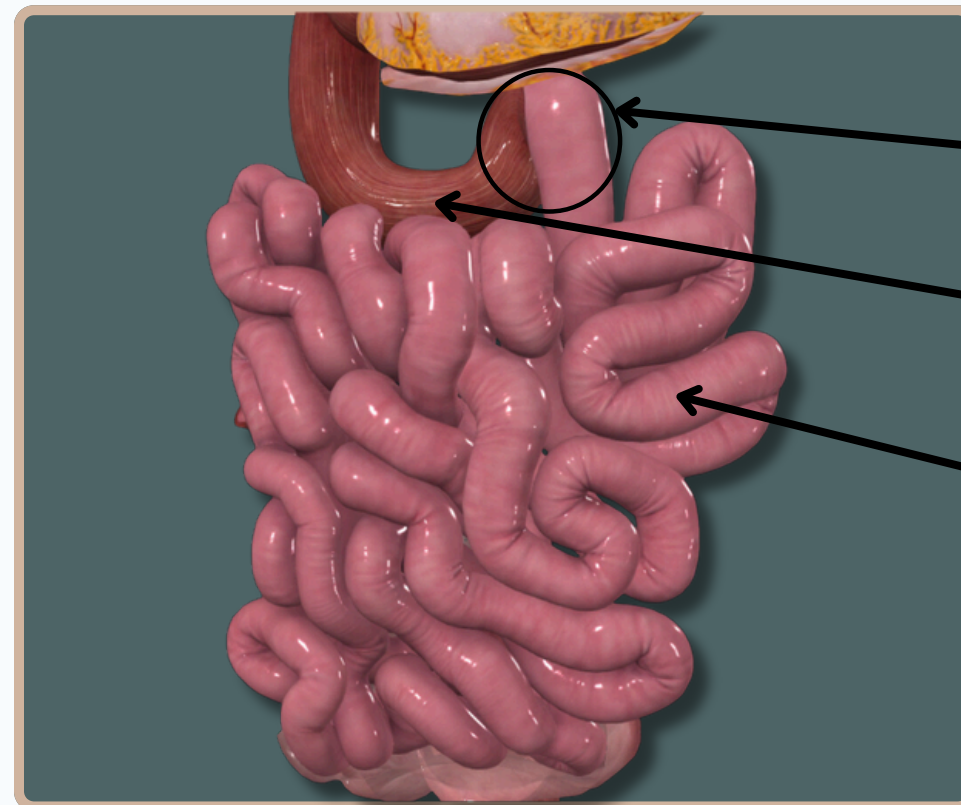

Anterior View

Duodenojejunal Junction

Duodenum

Jejunum



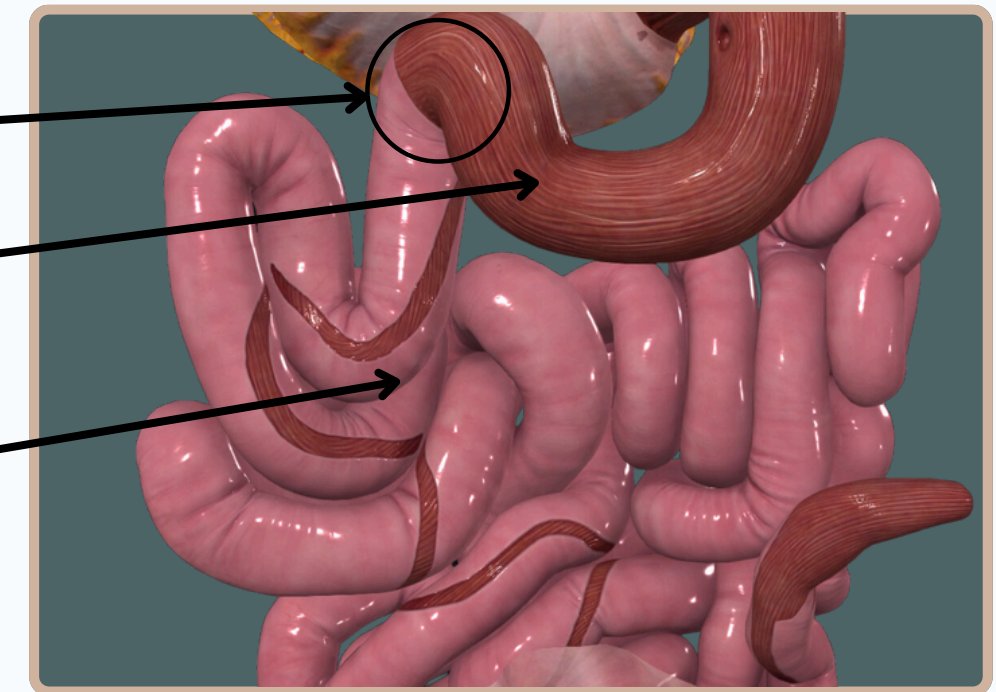

Posterior View



ABDOMEN



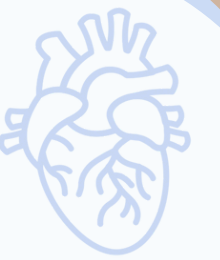

SMALL INTESTINE



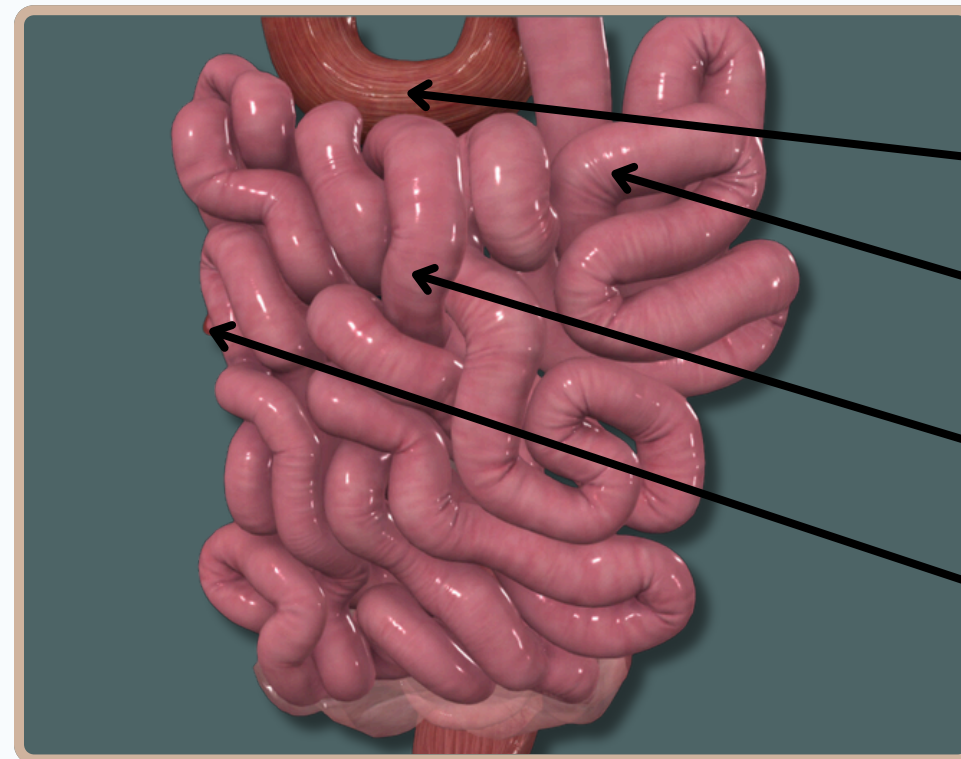

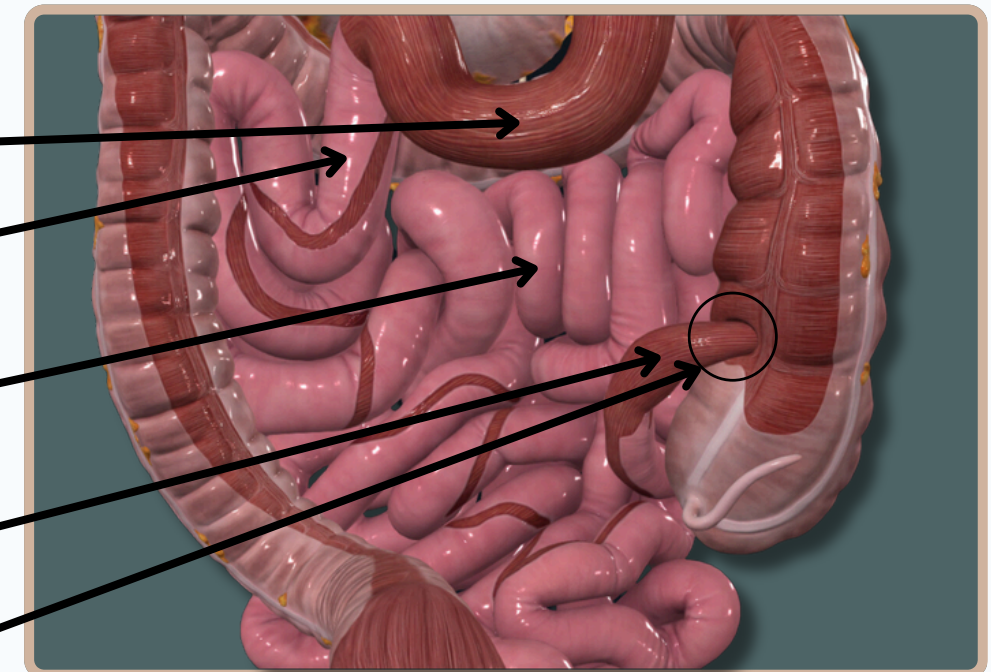

Duodenum

Jejunum

Ileum

Terminal Ileum

ileocecal junction

Anterior View

Posterior View



ABDOMEN

LARGE INTESTINE

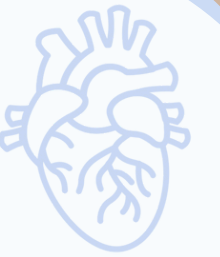

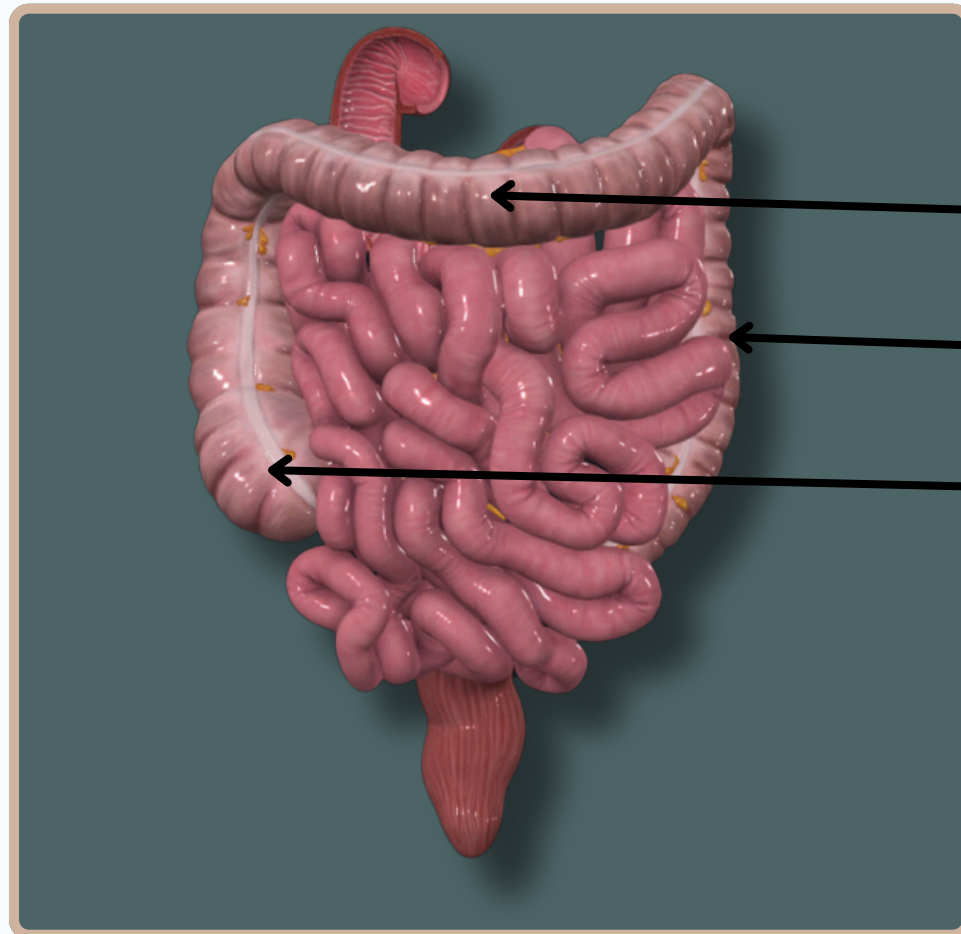

Anterior View

Transverse Colon

Descending Colon

Ascending Colon

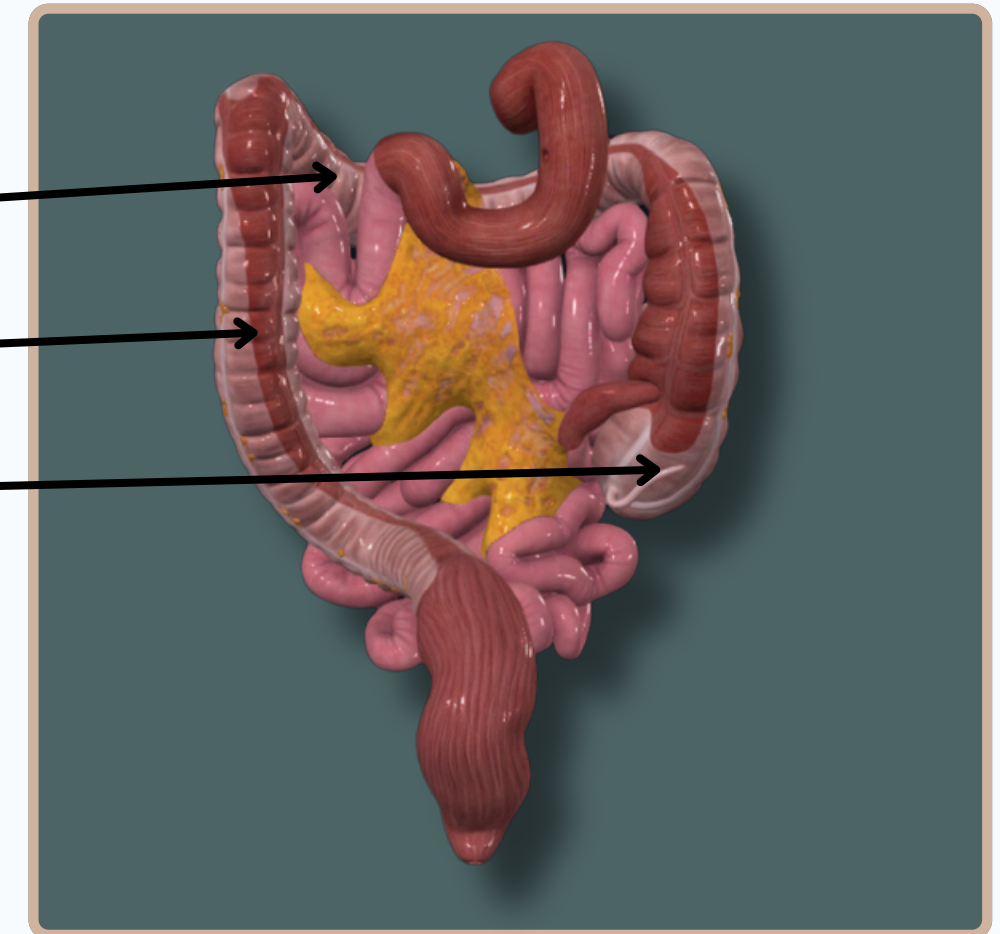

Posterior View



ABDOMEN

LARGE INTESTINE



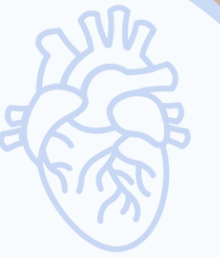

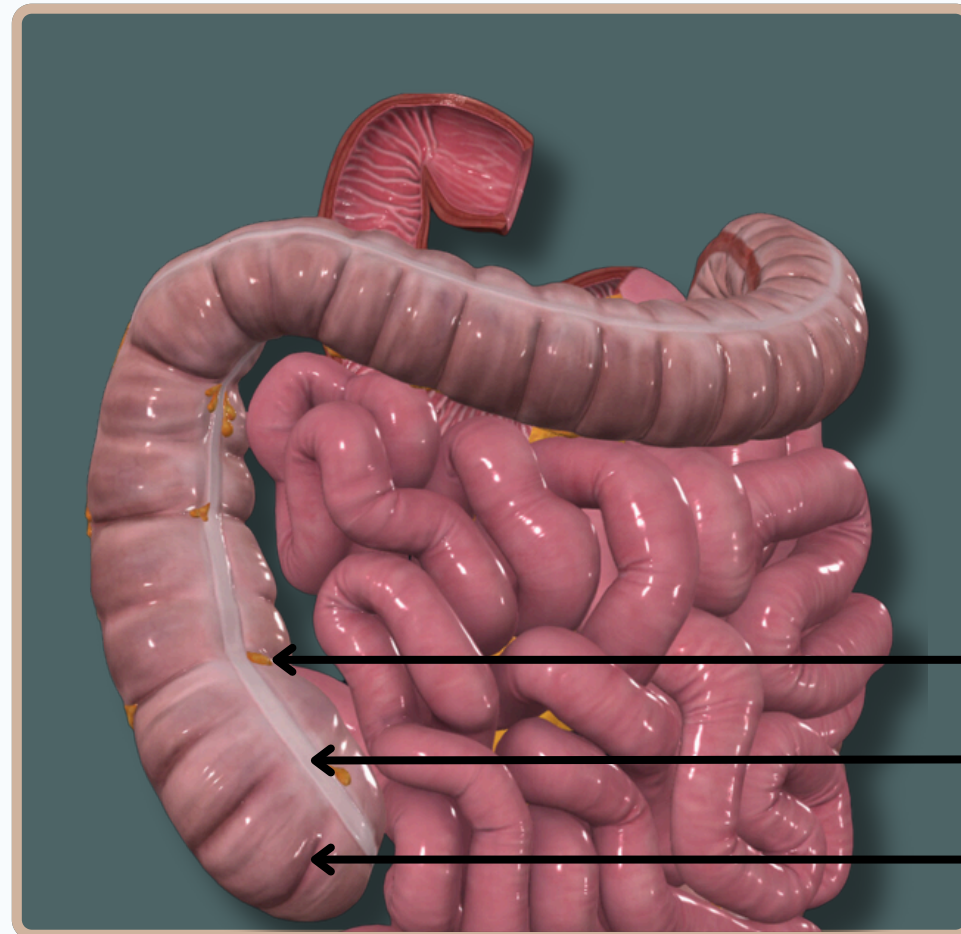

- Omental Appendices
- Tenia Coli
- Haustra

Anterior View



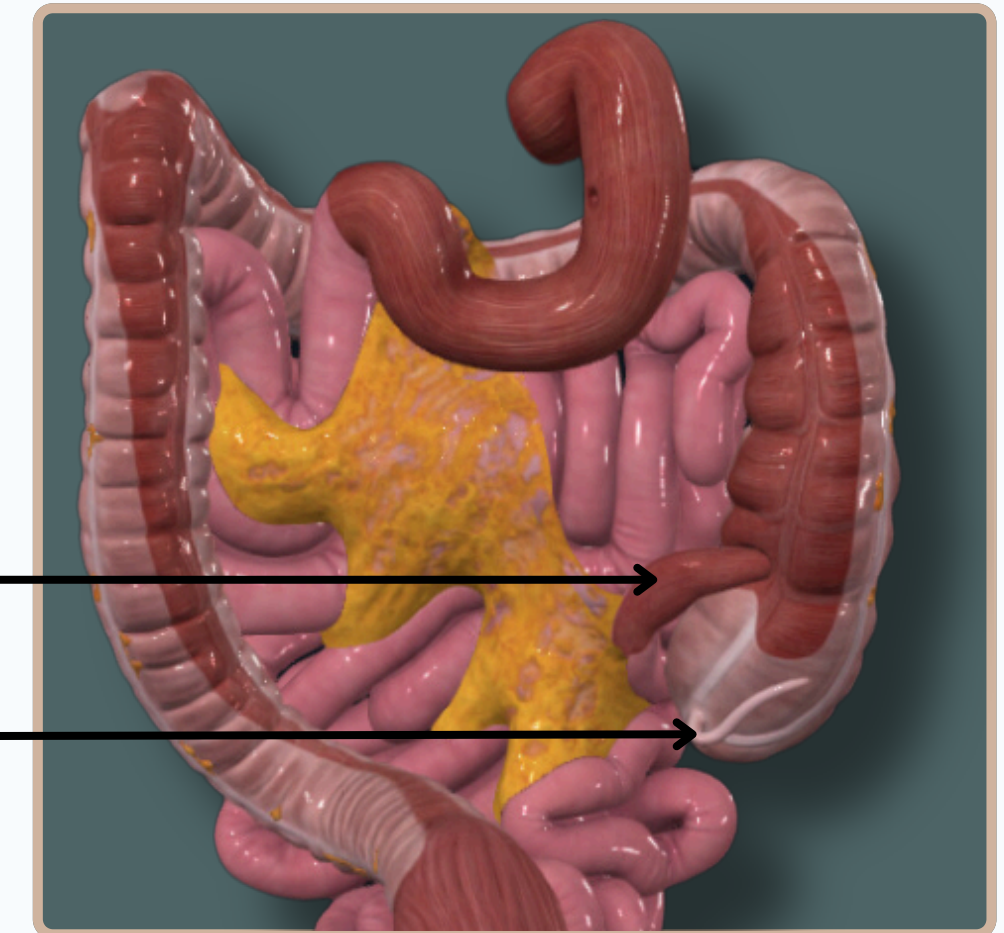

- Ileum
- Appendix

Posterior View



ABDOMEN



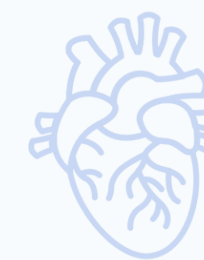

LARGE INTESTINE



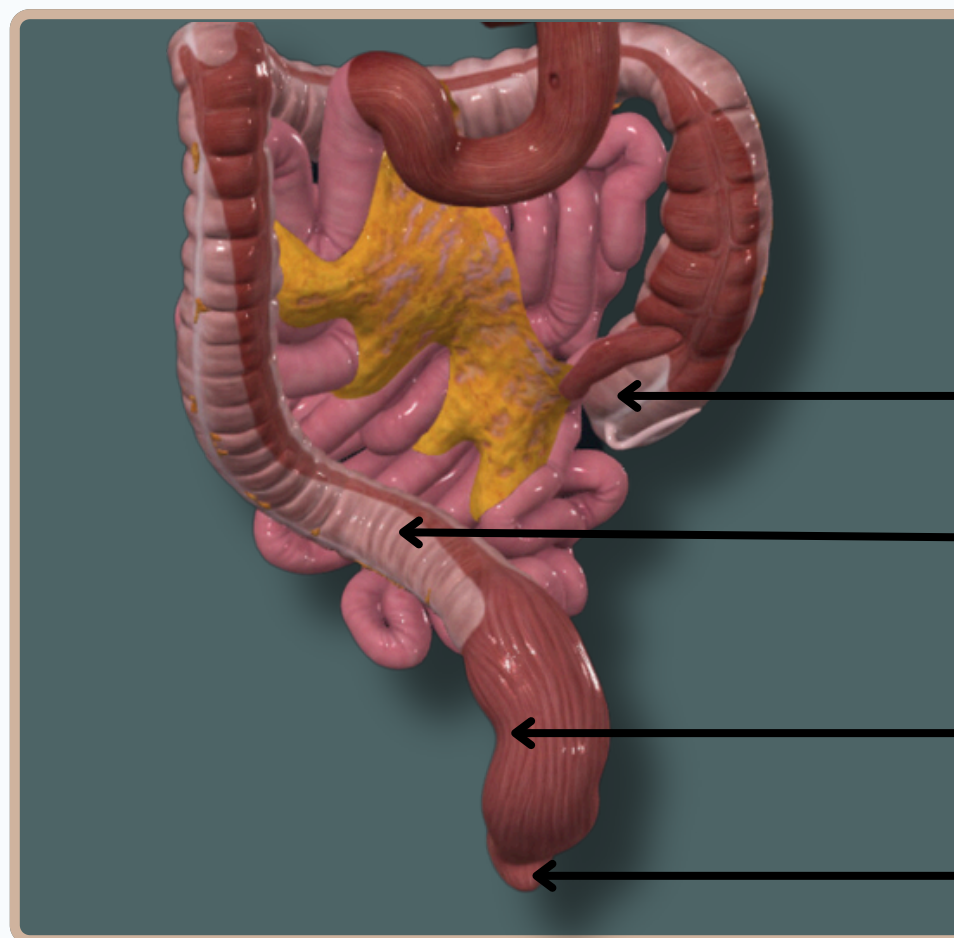

Cecum

Sigmoid Colon

Rectum

Anal Canal

Anterior View

THANK YOU

EDITED BY



SATURN
MEDIC



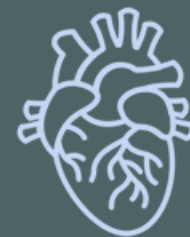

ARECH

© ALL COPYRIGHT ARE RESERVED FOR
SATURN MEDIC AND ARECH

WWW.SATURNMEDIC.COM