

ANATOMY OF THORAX REGION

PRACTICAL LECTURE - 3 - THE LUNGS

EDITED BY



SATURN
MEDIC



ARECH

© ALL COPYRIGHT ARE RESERVED FOR
SATURN MEDIC AND ARECH

WWW.SATURNMEDIC.COM



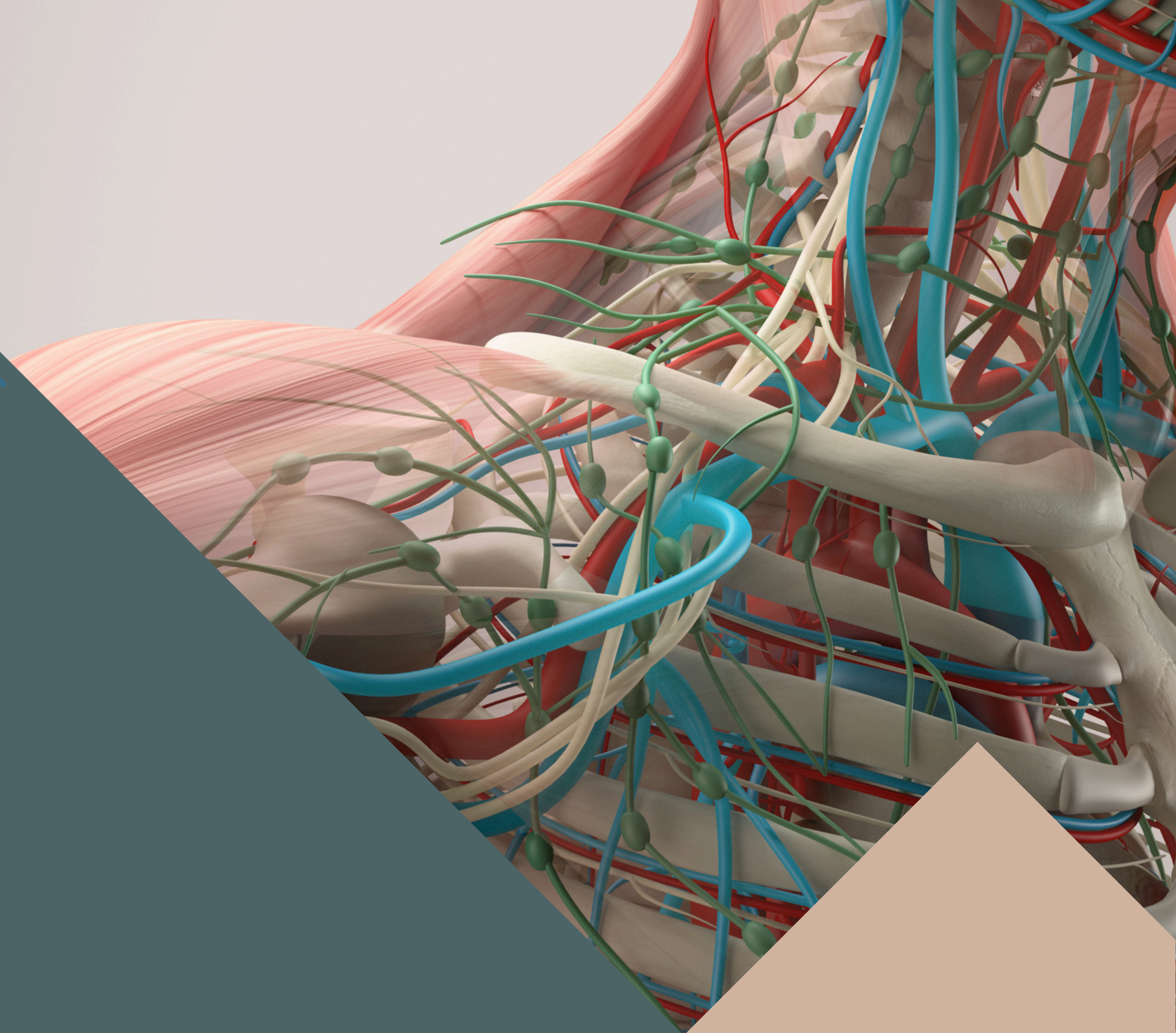

THE LUNG

INTRODUCTION



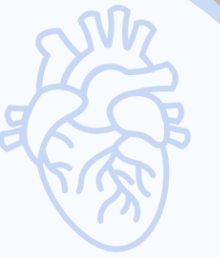

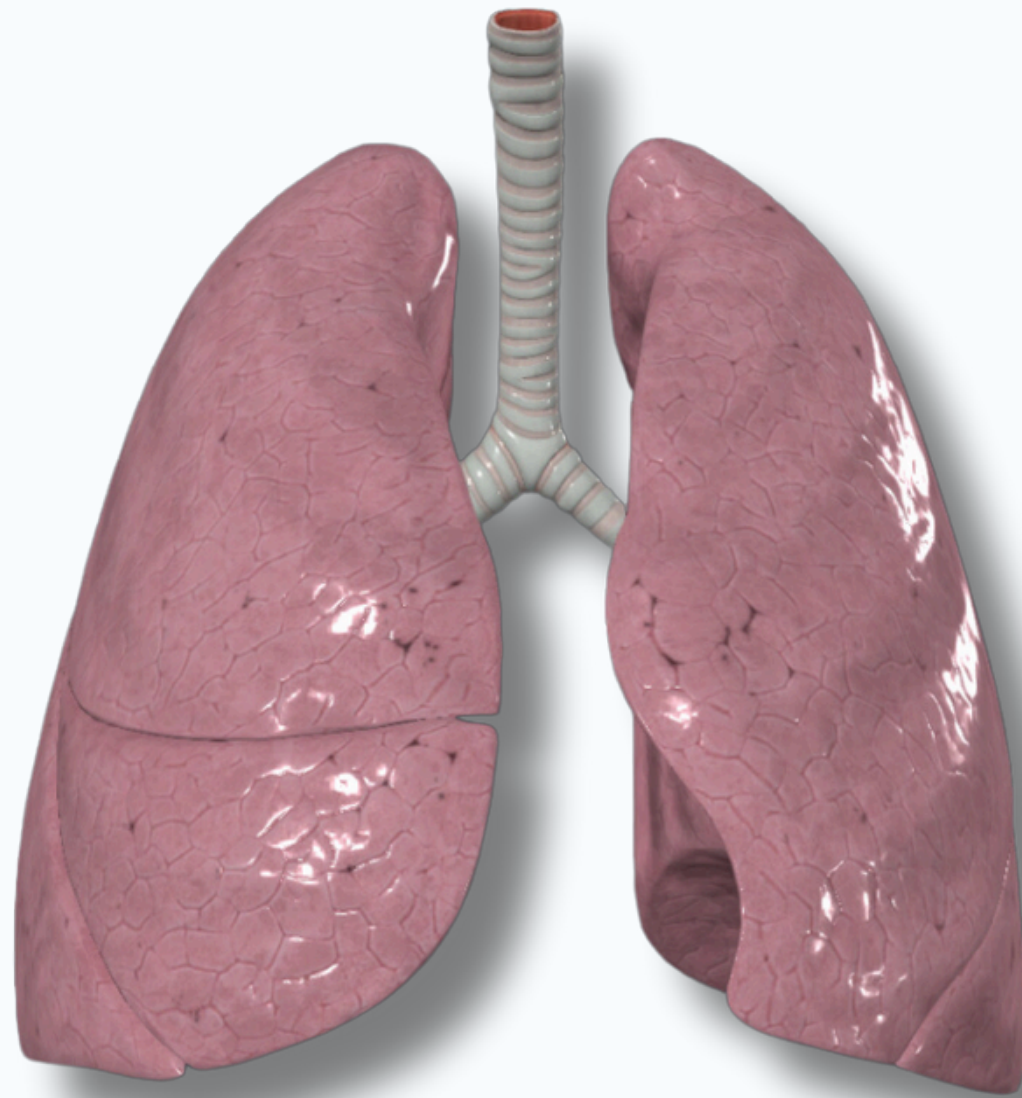

Anterior



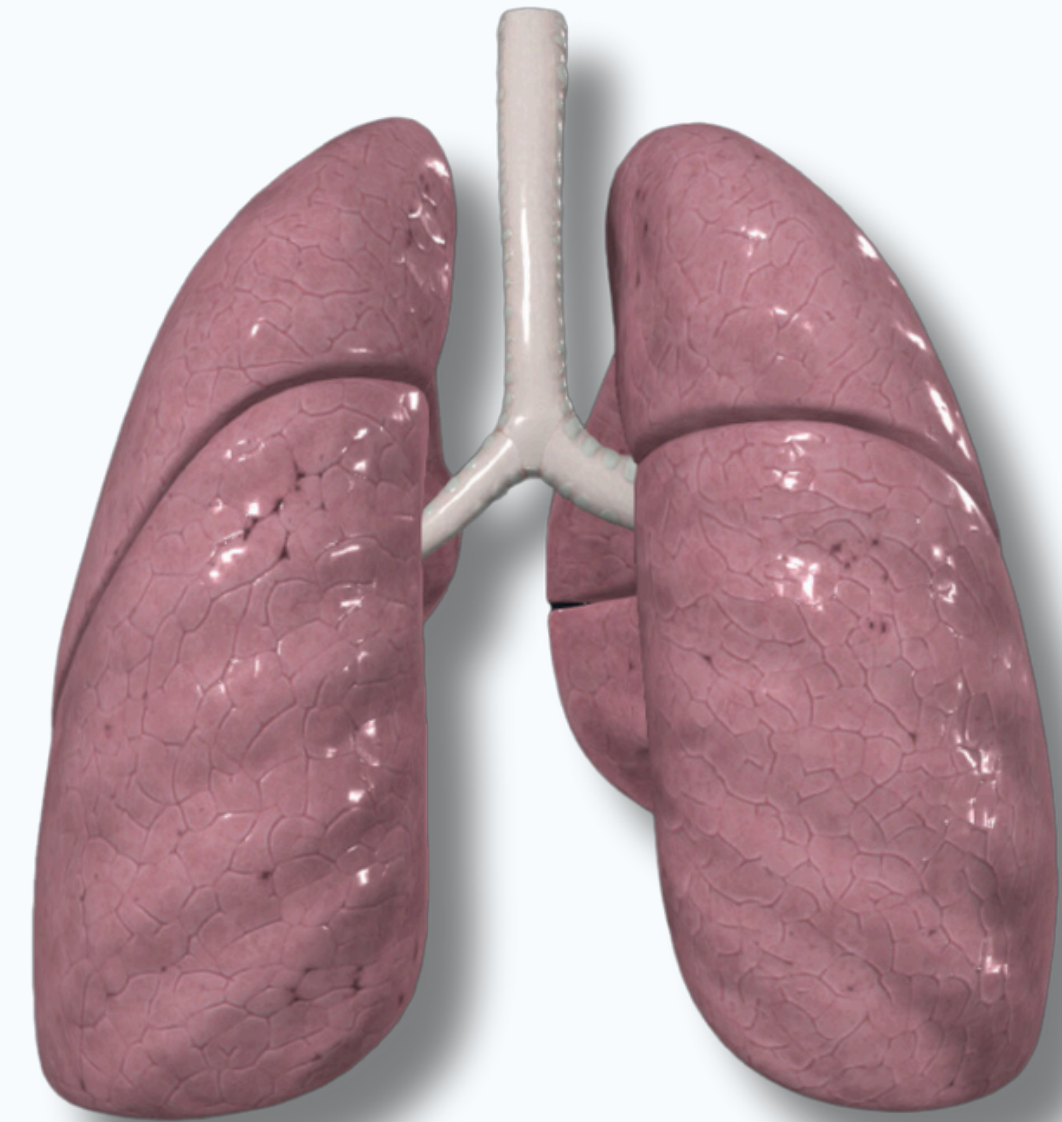

Posterior



THE LUNG



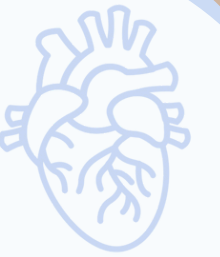

LUNGS WITH ITS PLEURA



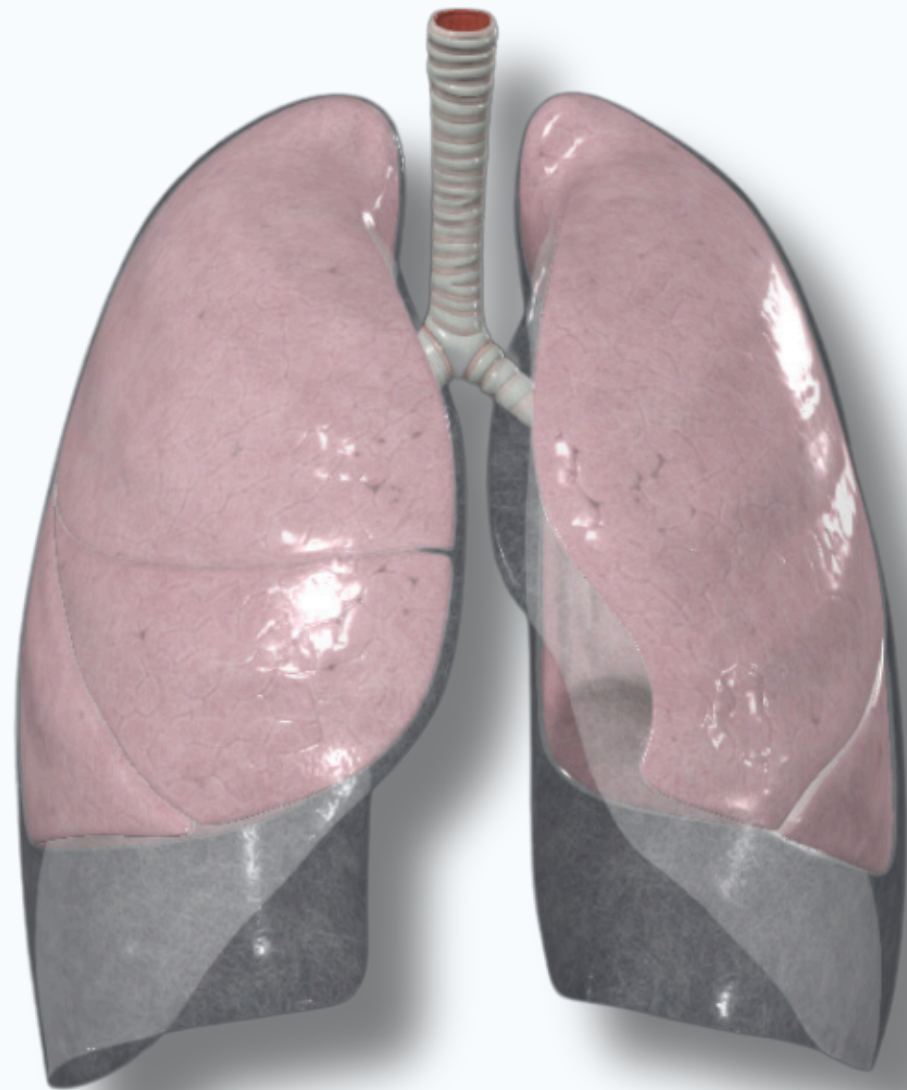

Anterior

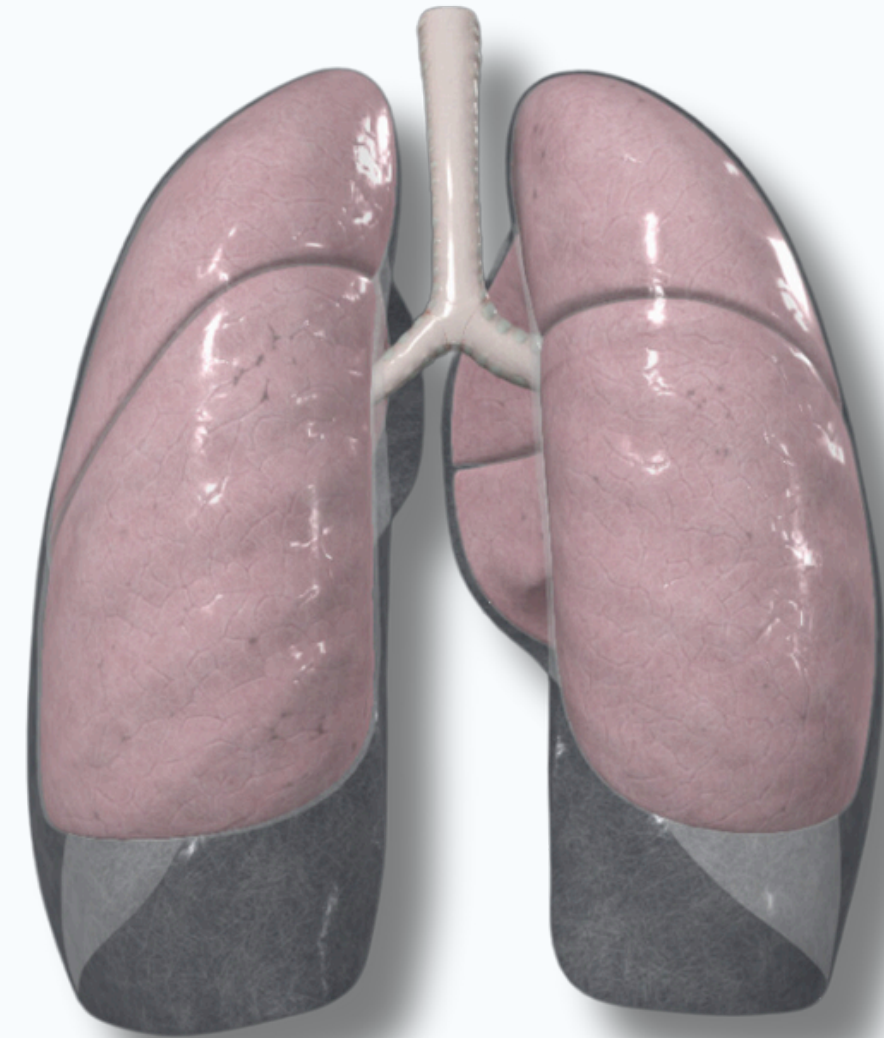

Posterior



THE LUNG

INTRODUCTION





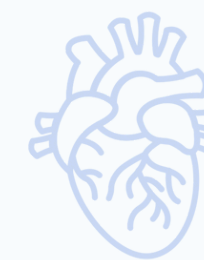

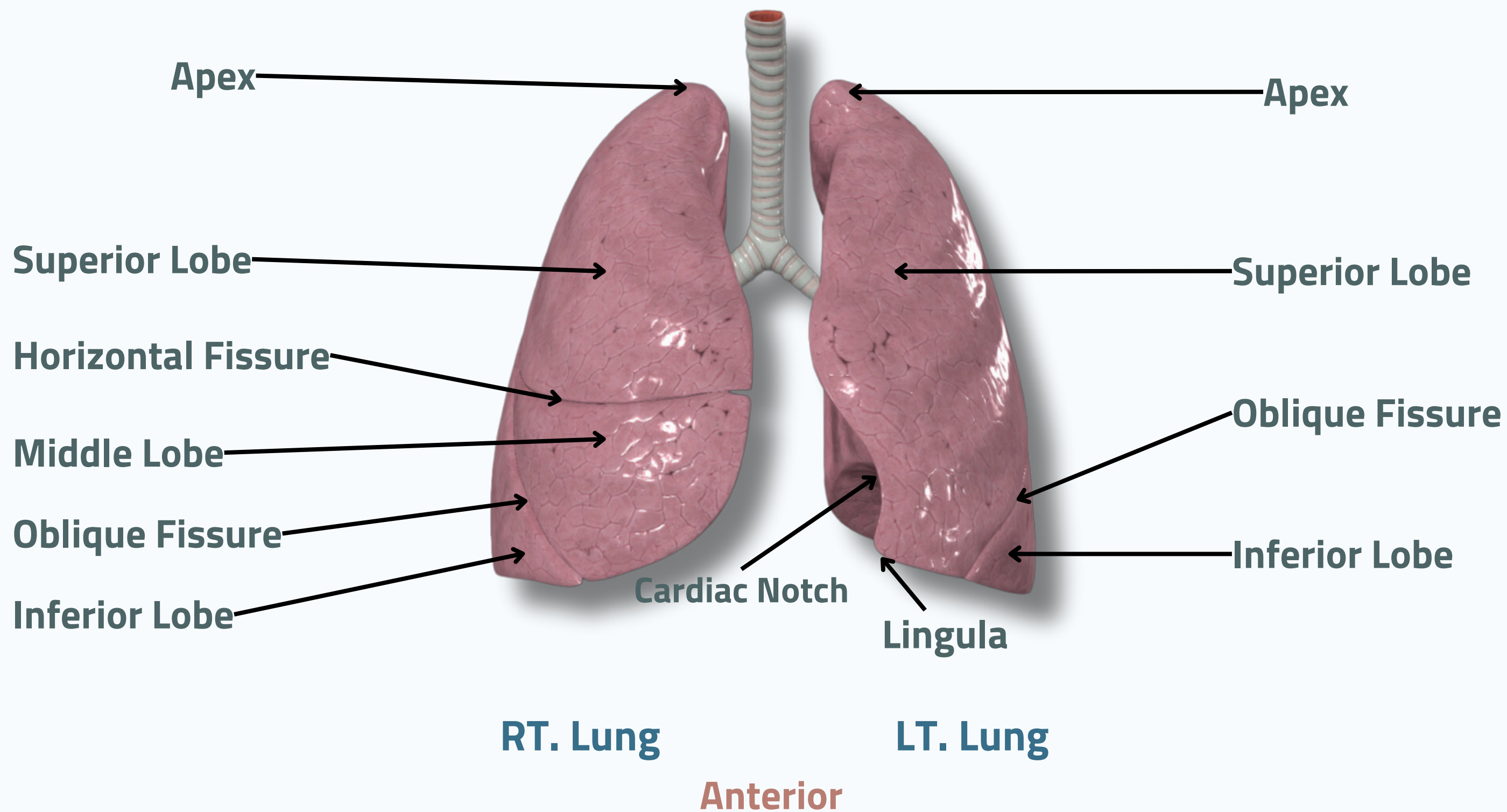

THE LUNG

INTRODUCTION





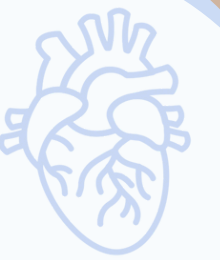

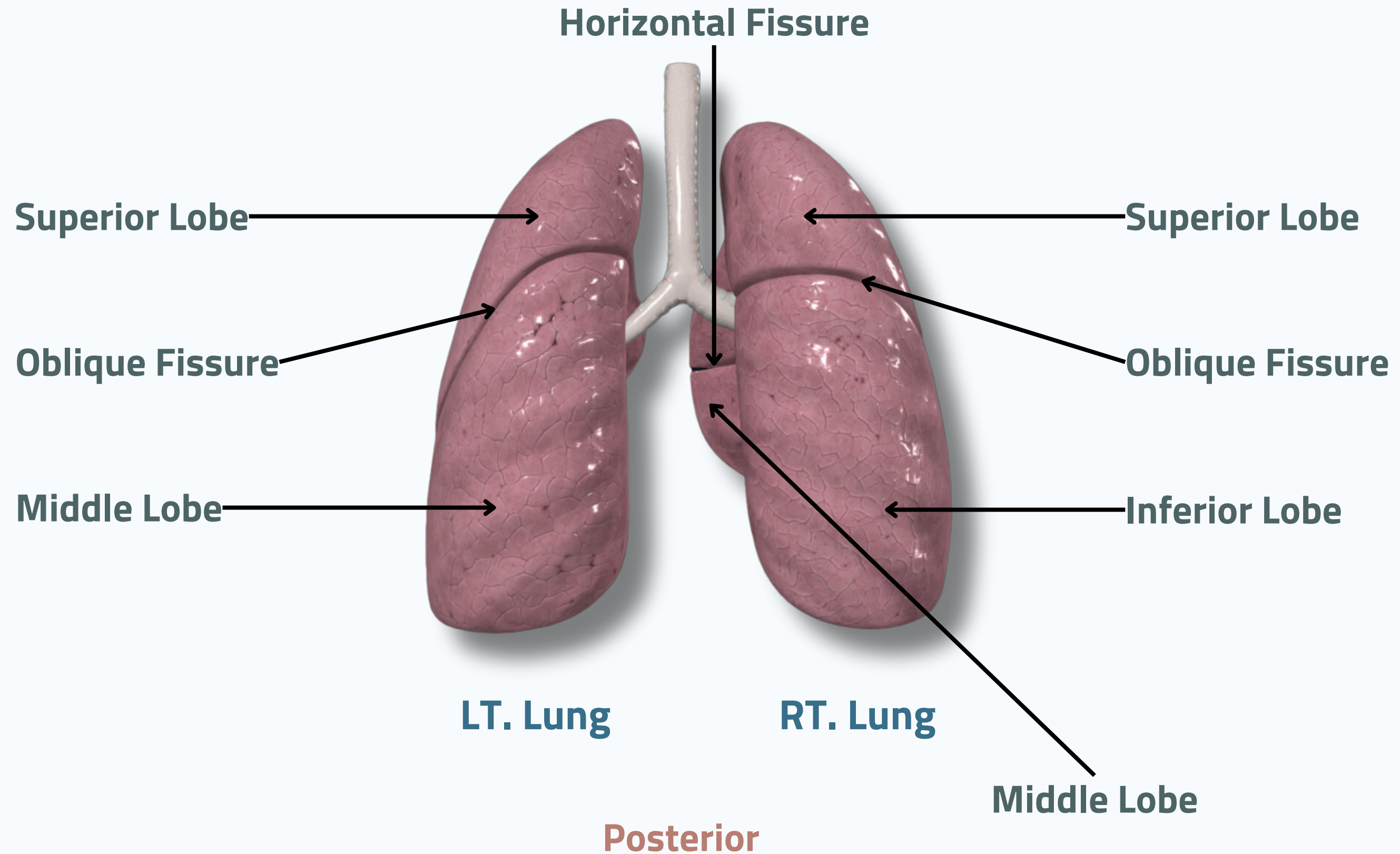

THE LUNG

INTRODUCTION

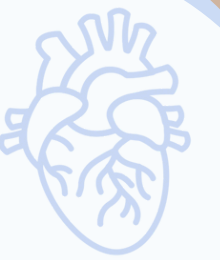

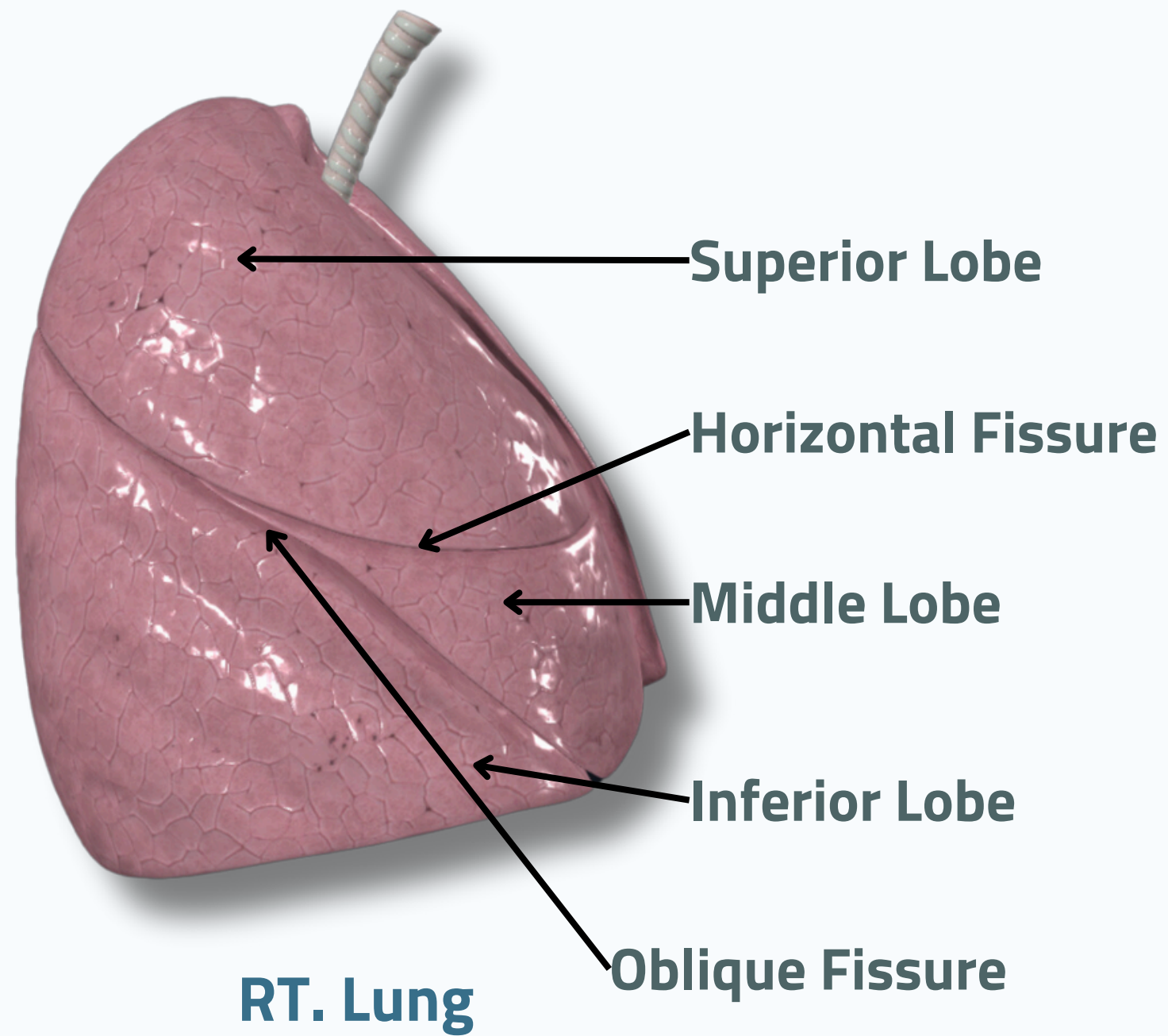

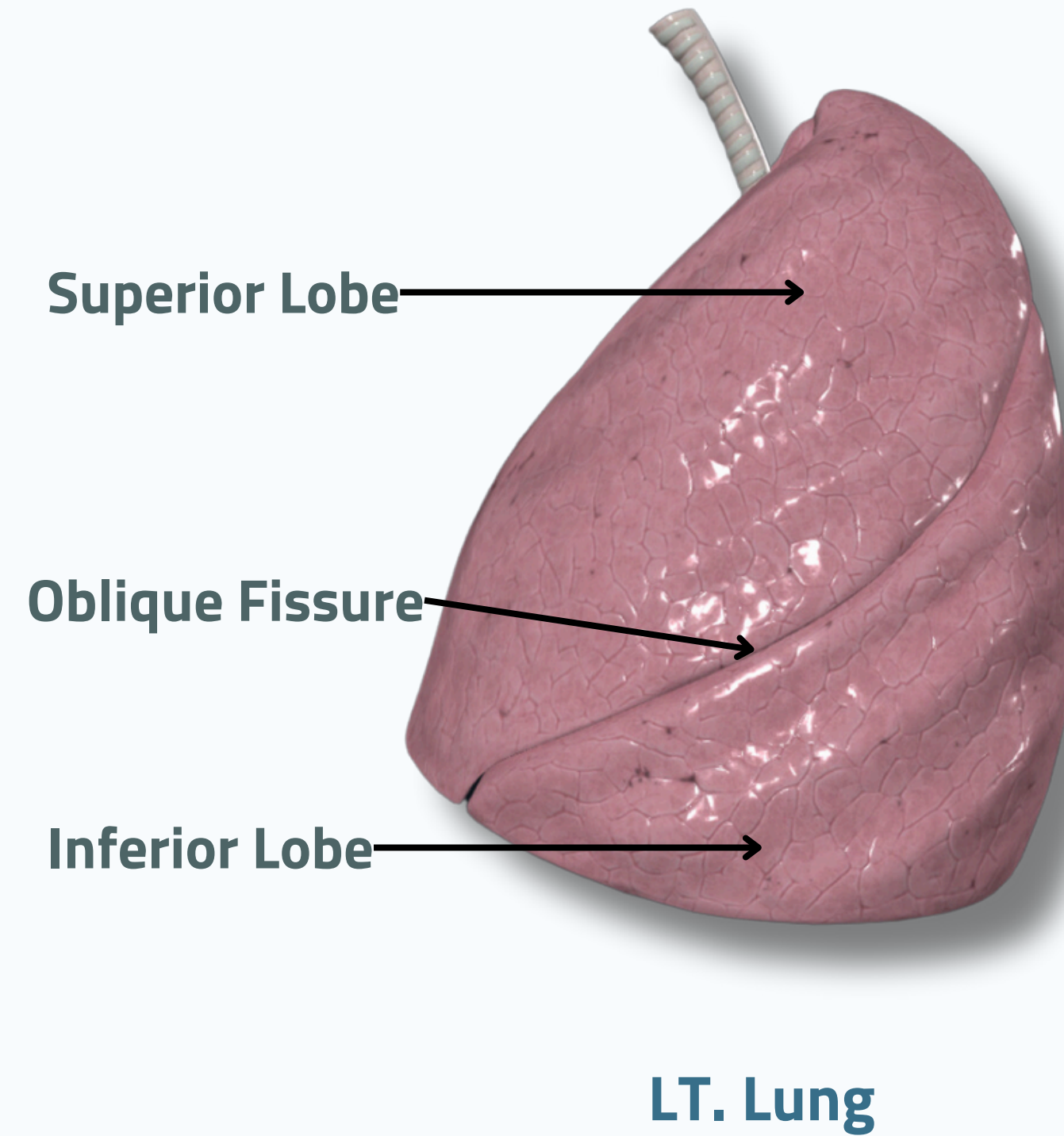

THE LUNG

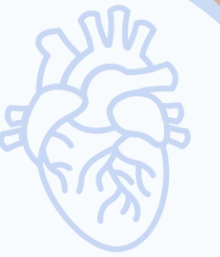

RIGHT LUNG

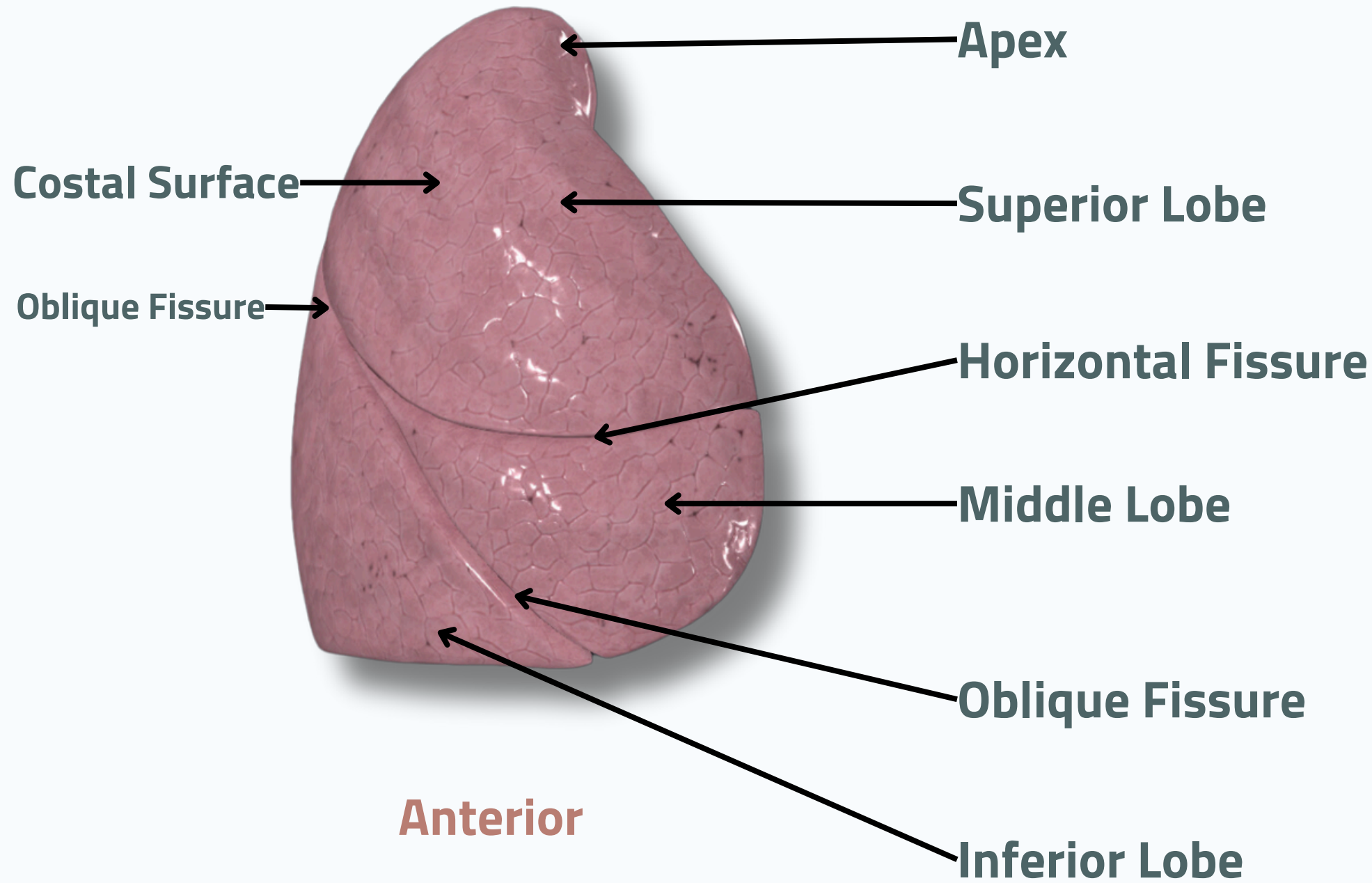

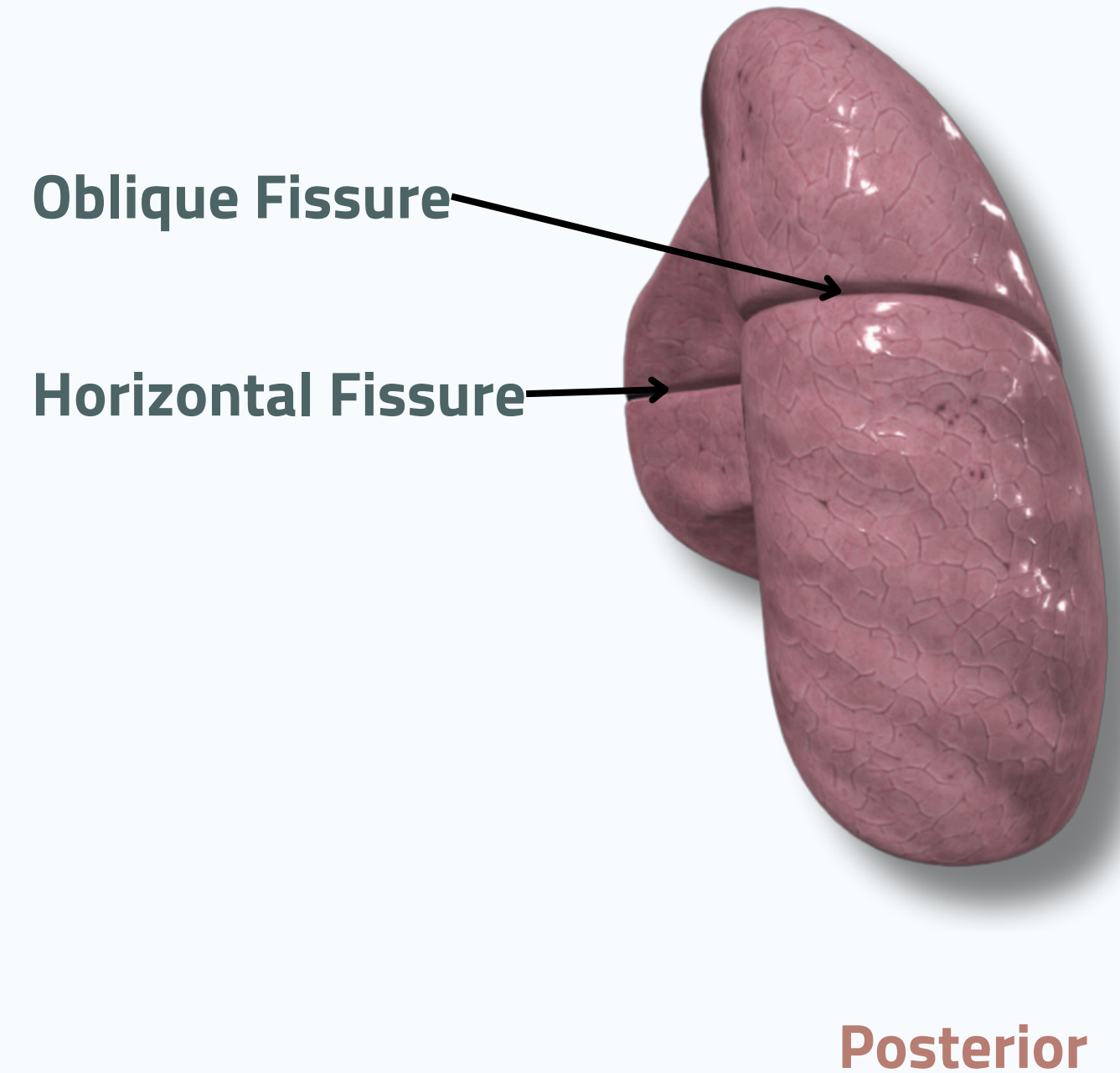

THE LUNG

LEFT LUNG



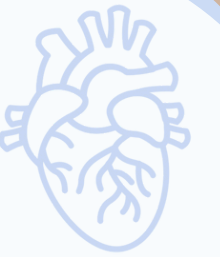

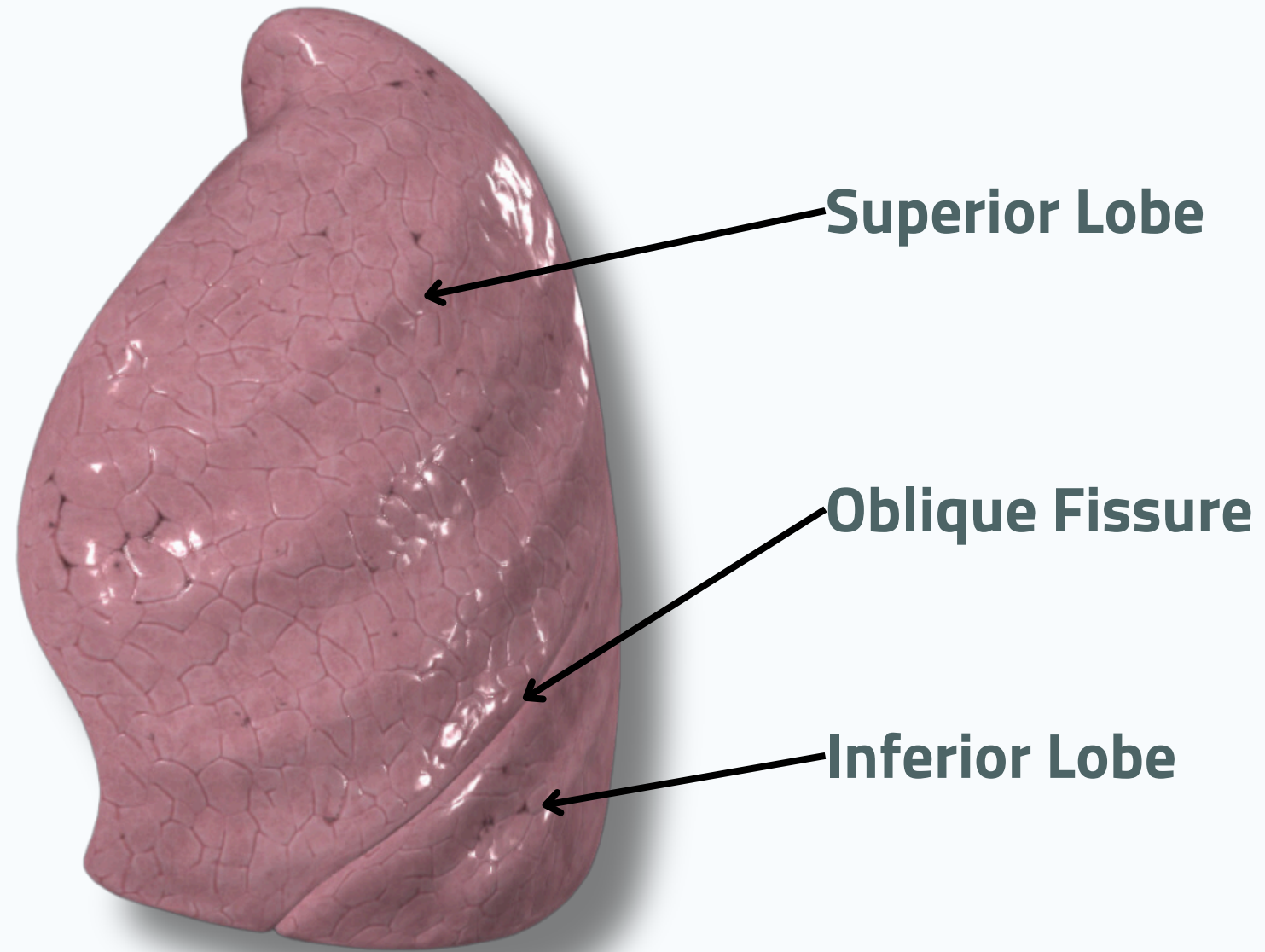

Anterior



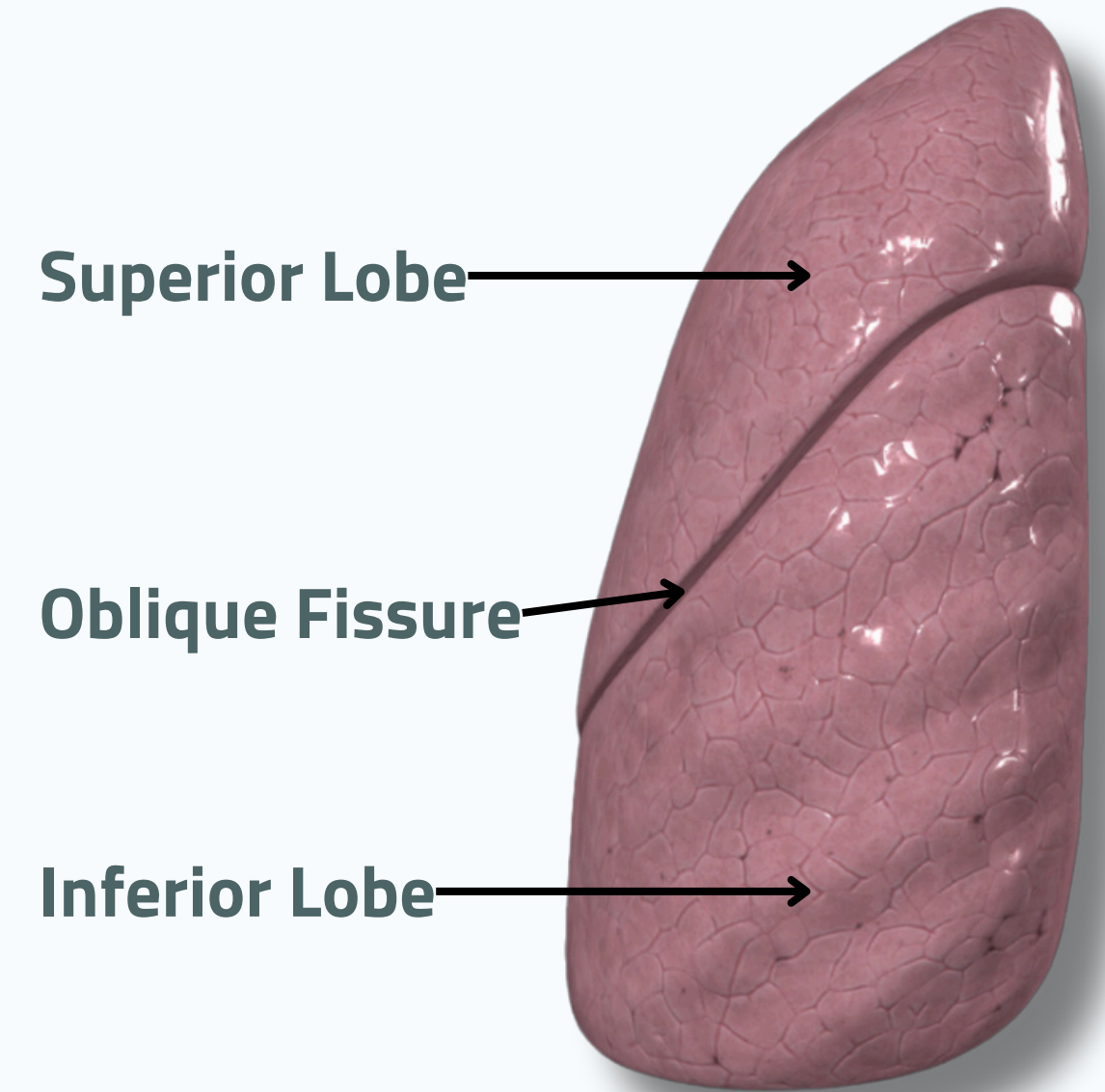

Posterior

THE LUNG

INTRODUCTION



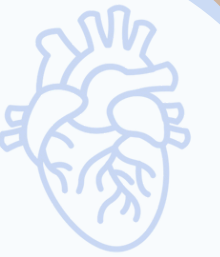

Vertebral Surface



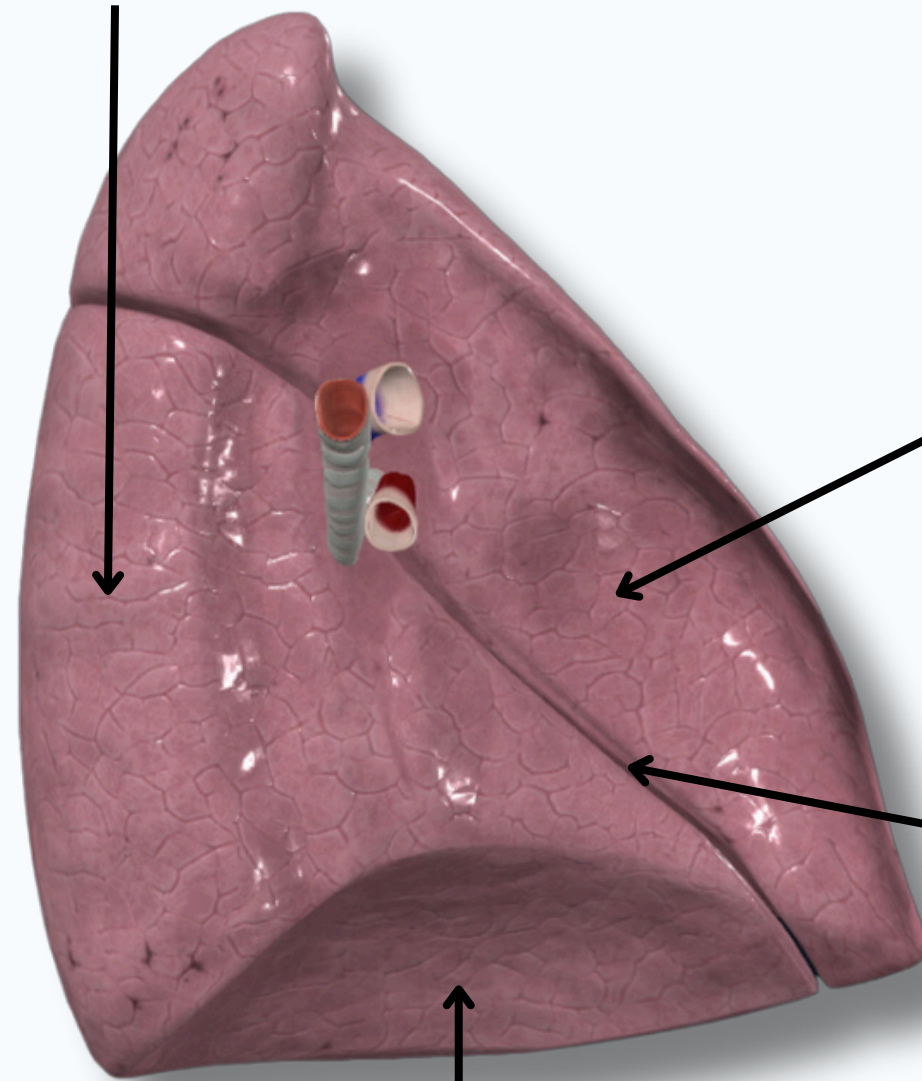

Diaphragmatic Surface

LT.Lung

**Hilum Containing
the Root of The Lung**

Mediastinal Surface

Horizontal Fissure

Oblique Fissure

Vertebral Surface



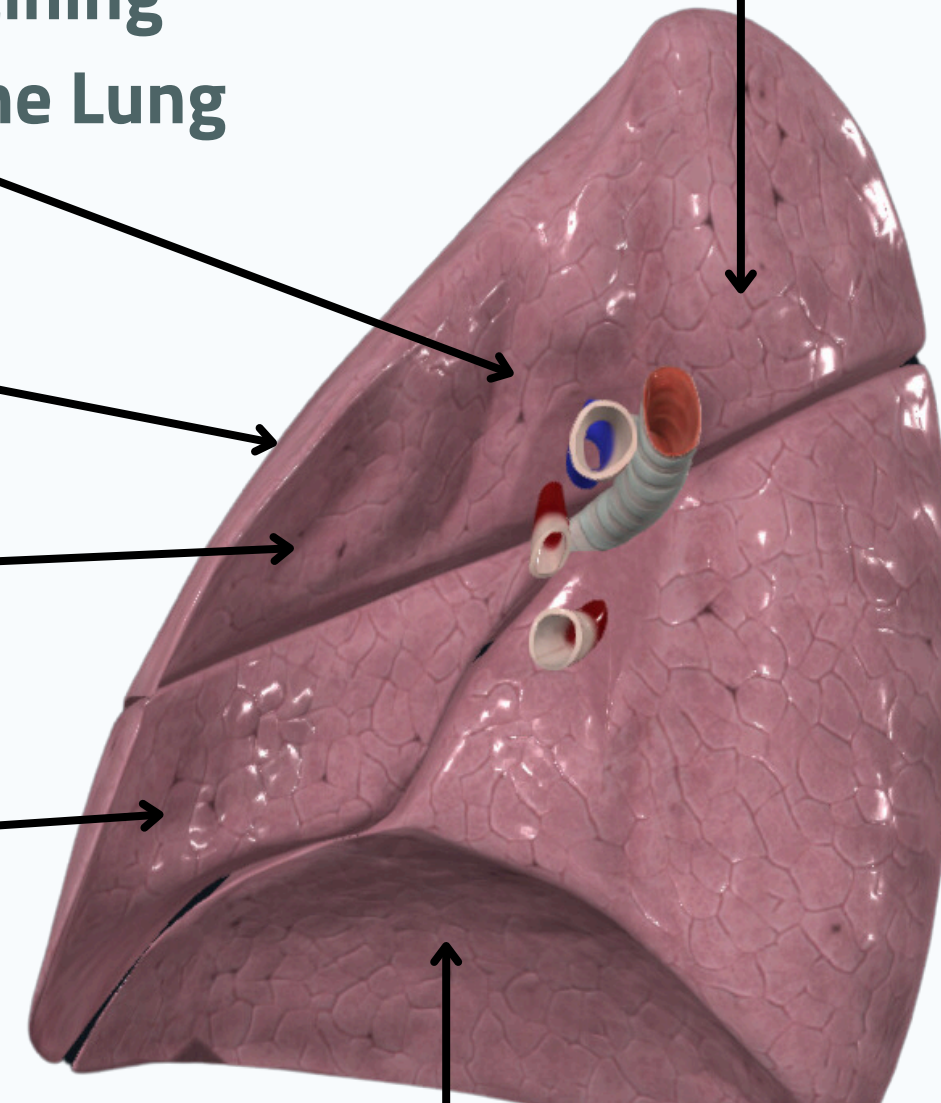

Diaphragmatic Surface

RT.Lung

THANK YOU

EDITED BY



SATURN
MEDIC



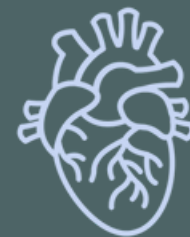

ARECH

© ALL COPYRIGHT ARE RESERVED FOR
SATURN MEDIC AND ARECH

WWW.SATURNMEDIC.COM