

# EMBRYOLOGY PRACTICAL LECTURE - 4 - BI LAMINAR GERM DISK

EDITED BY



SATURN  
MEDIC



ARECH

ALL COPYRIGHT ARE RESERVED FOR  
SATURN MEDIC AND ARECH

[WWW.SATURNMEDIC.COM](http://WWW.SATURNMEDIC.COM)



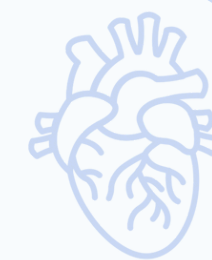

# BI LAMINAR GERM DISK





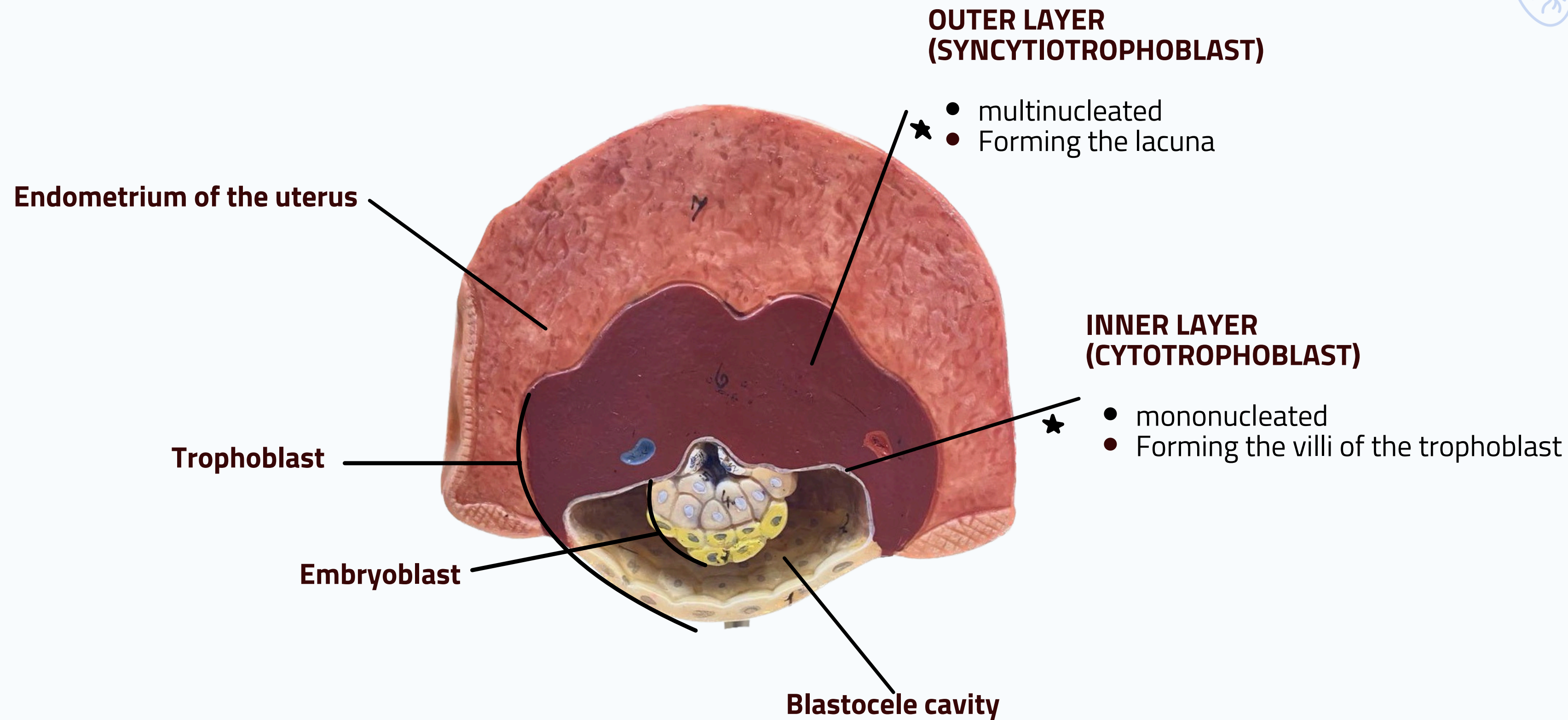

# BI LAMINAR GERM DISK



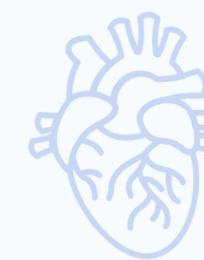

**Which week ? Second week**

**Which stage? Bi laminar germ disk**

**amnioblast or amnion**

**amniotic cavity**

Roof of the cavity: amnioblast

Floor: epiblast



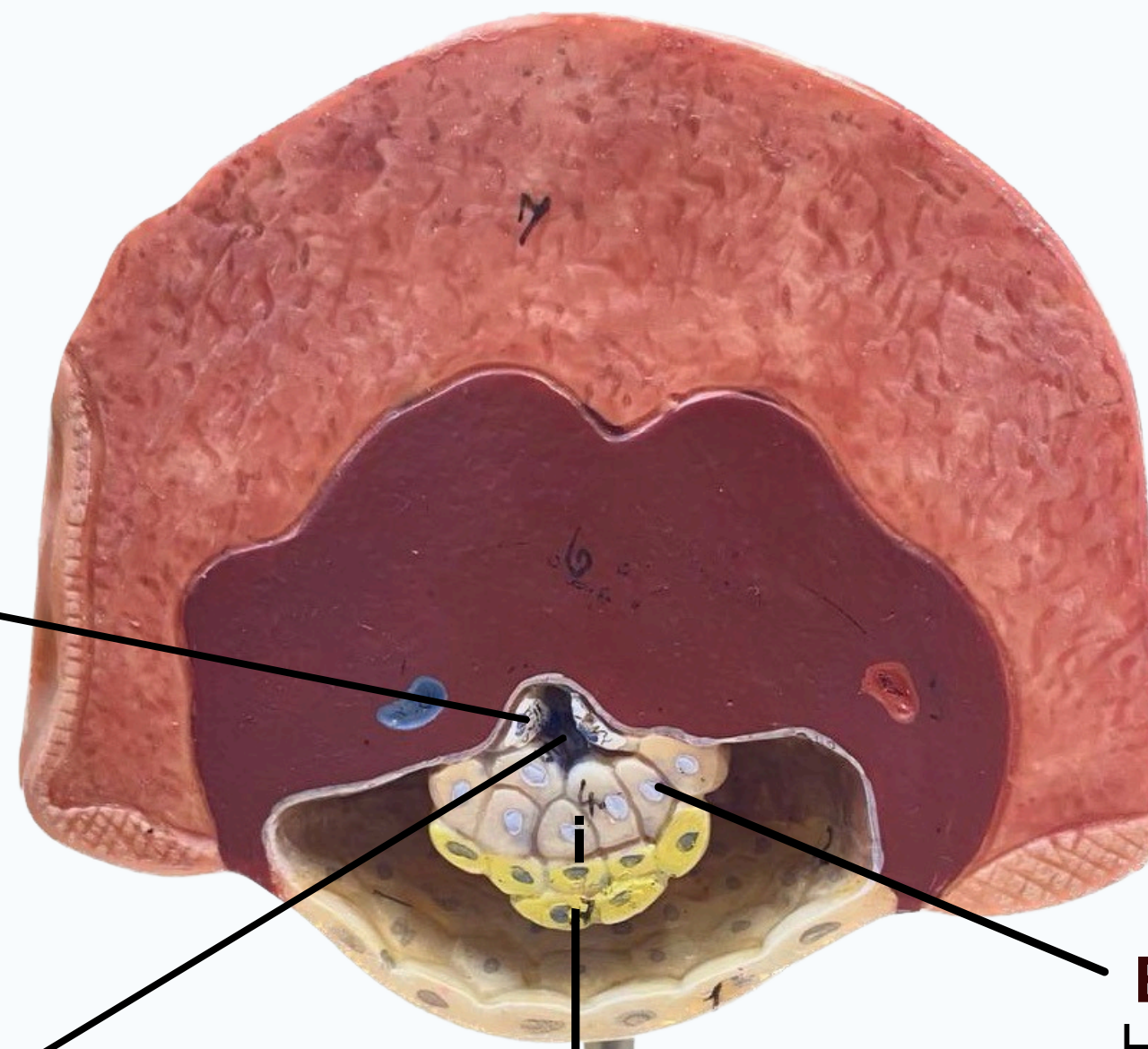

**Epiblast**  
Hight Columnar cells

**Hypoblast**  
Small Cuboidal cells

# BI LAMINAR GERM DISK



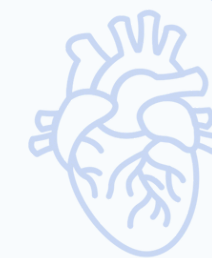

## Bi laminar germ disk







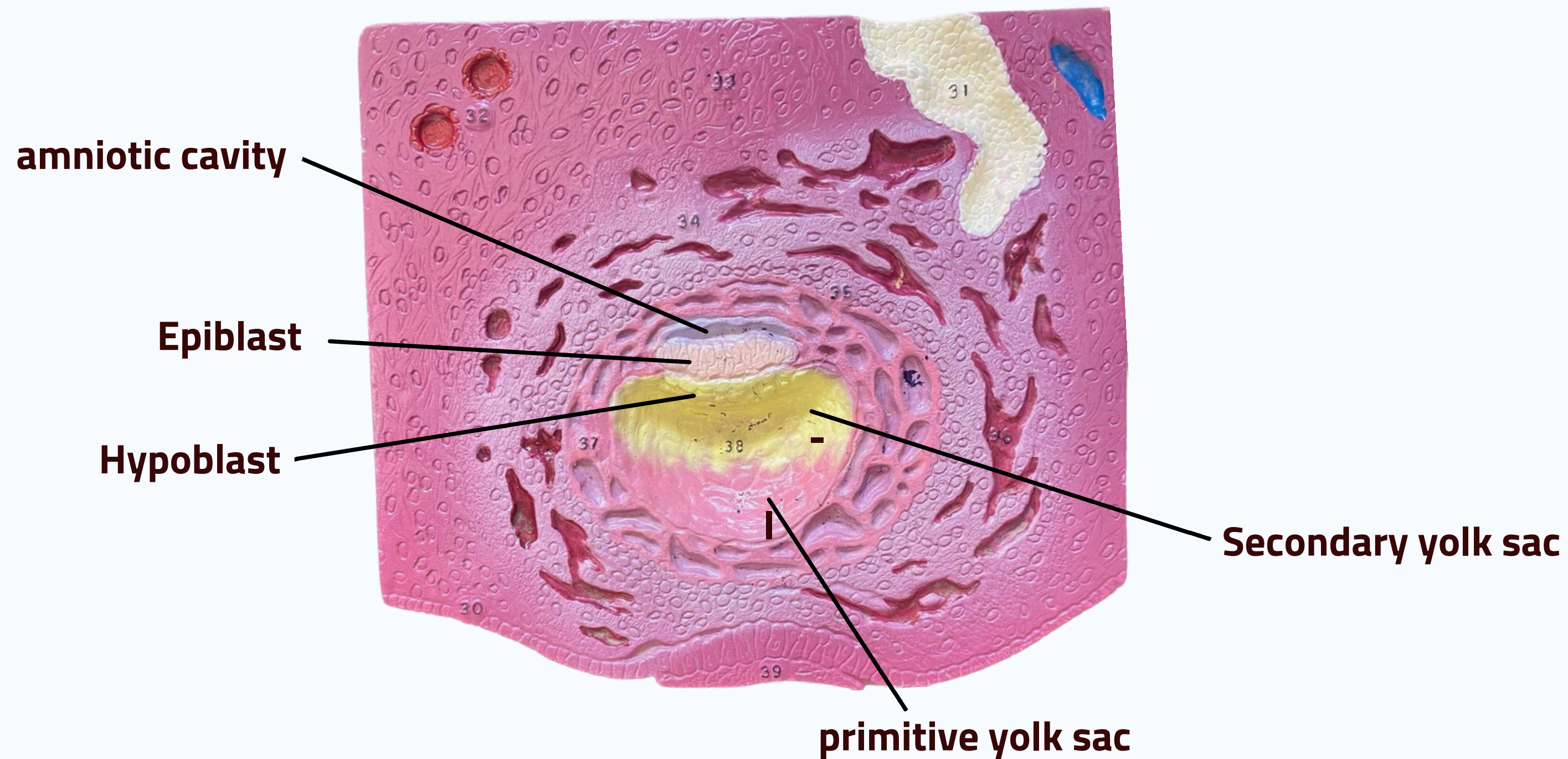



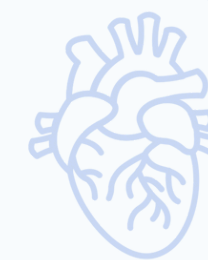

# BI LAMINAR GERM DISK







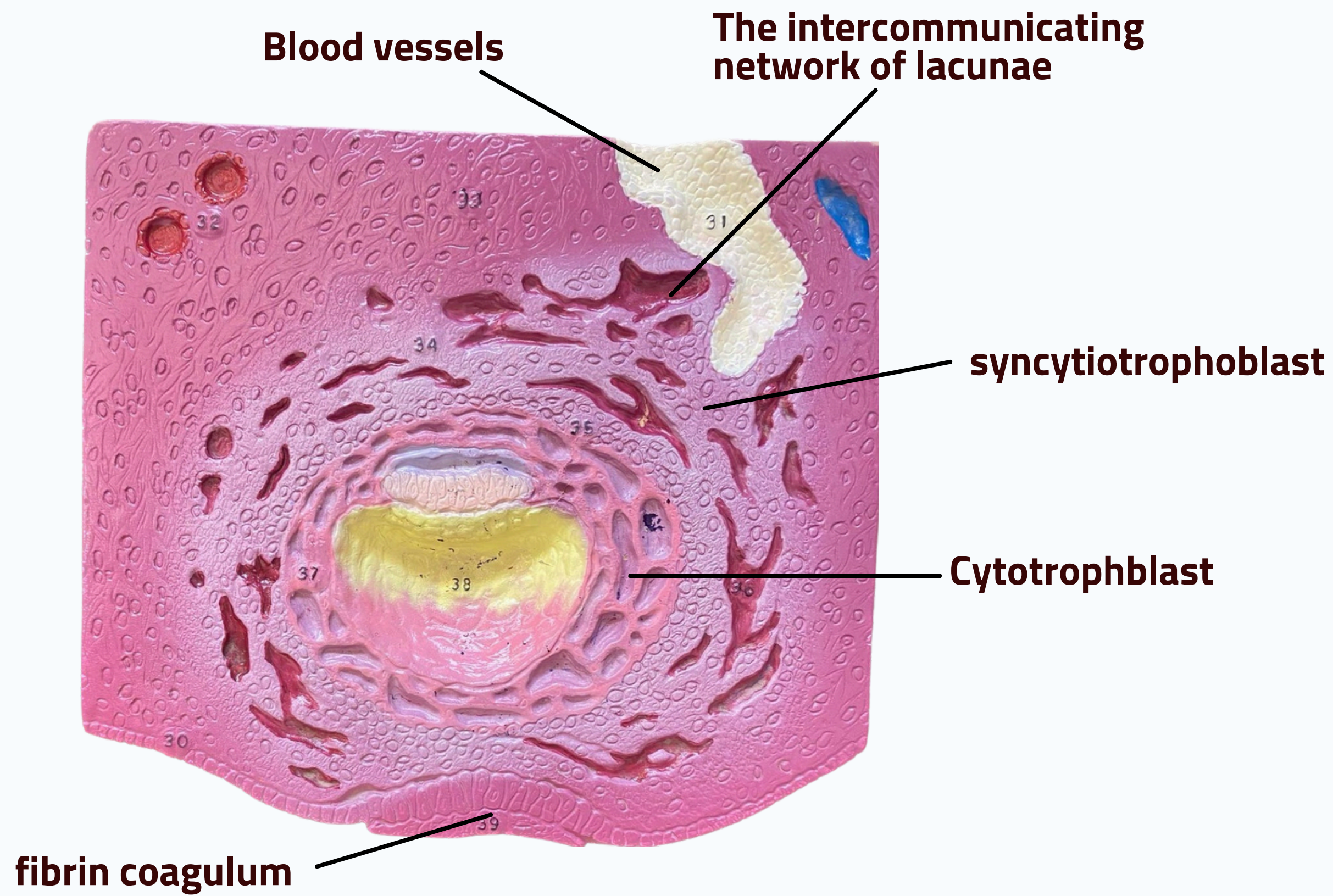

# BI LAMINAR GERM DISK

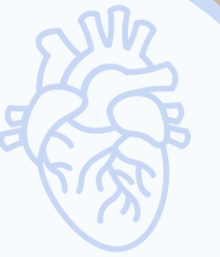

amniotic cavity

Epiblast

Hypoblast

Secondary yolk sac







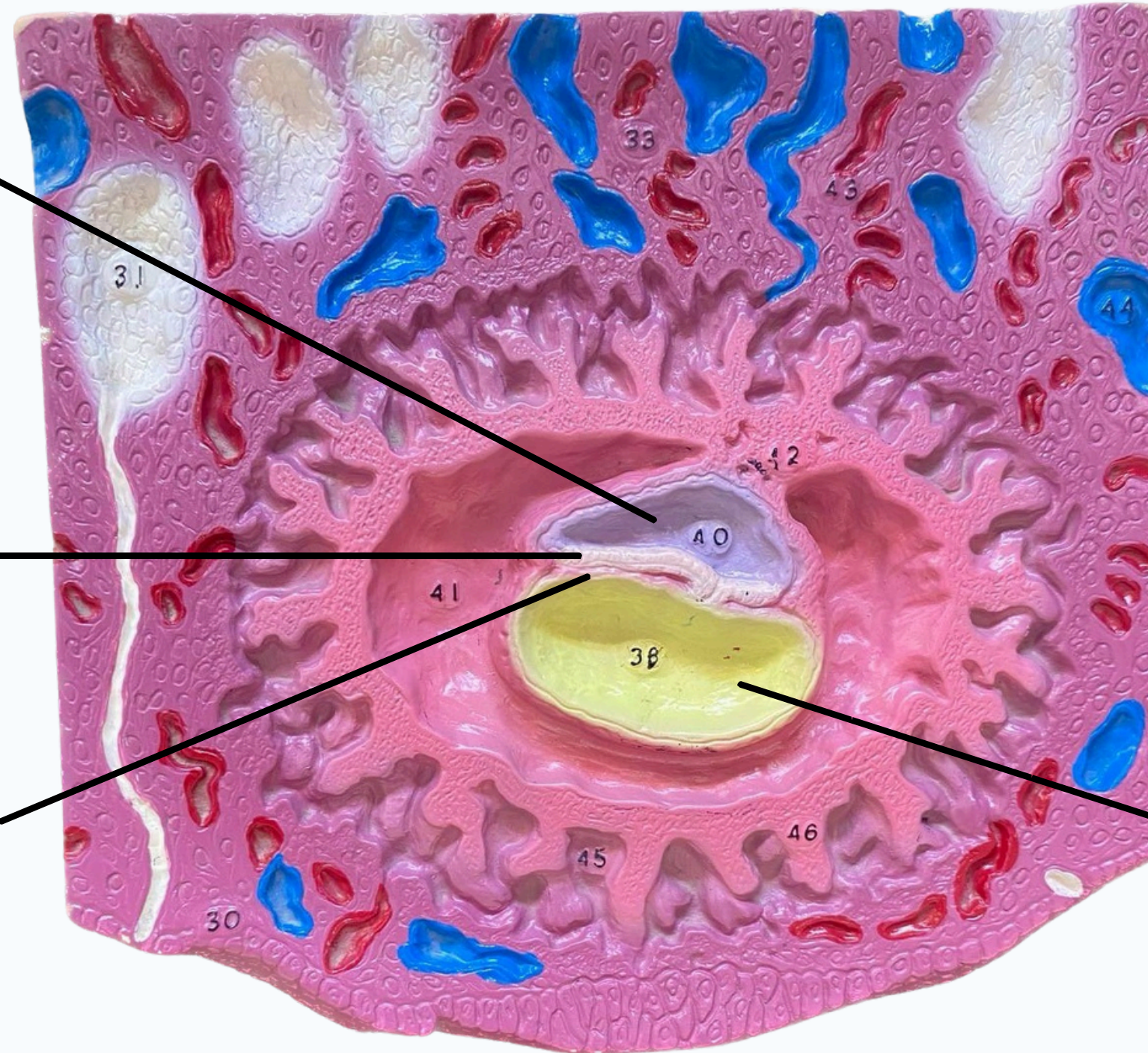

# BI LAMINAR GERM DISK







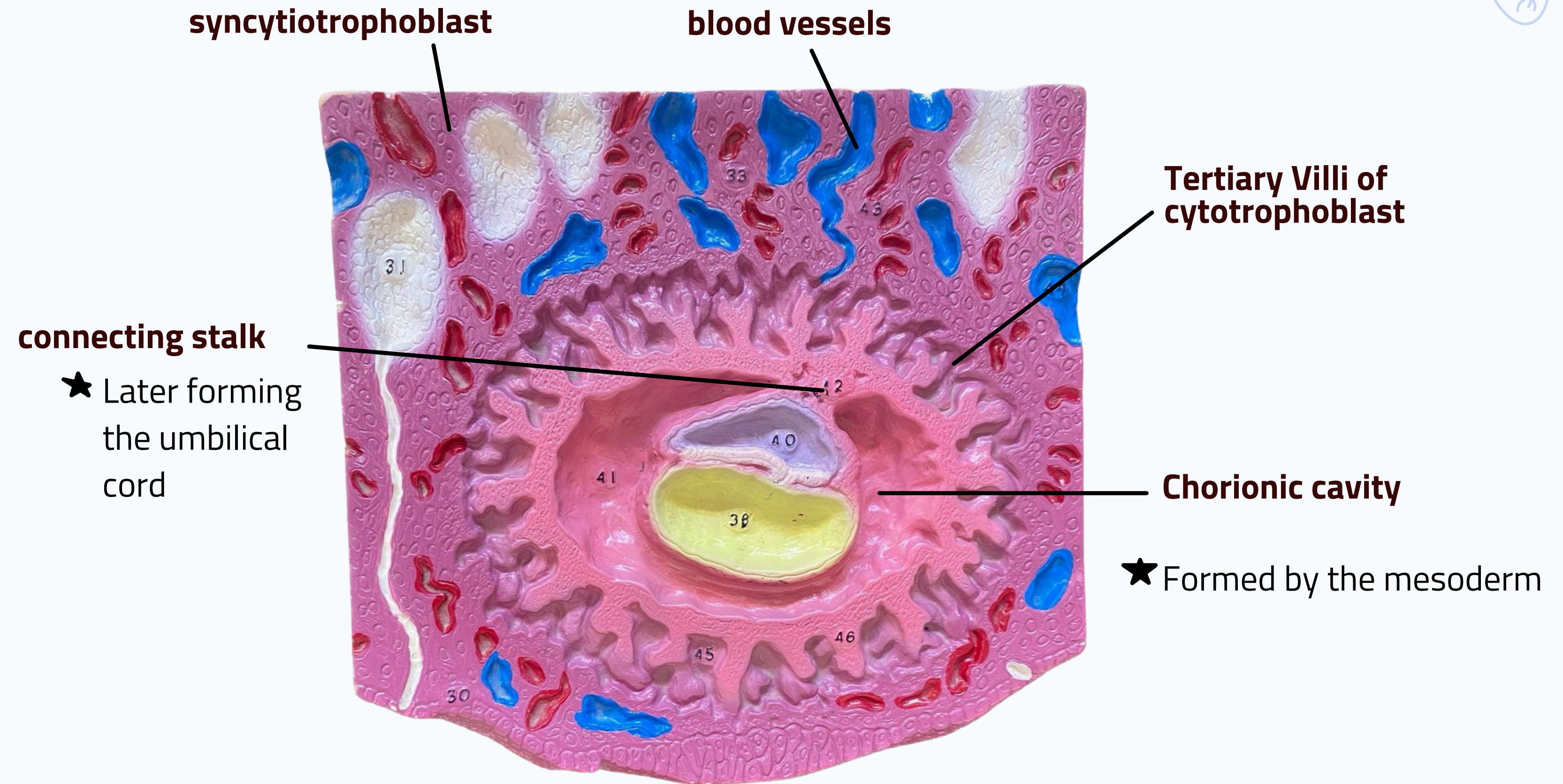



# BI LAMINAR GERM DISK





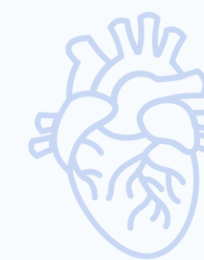

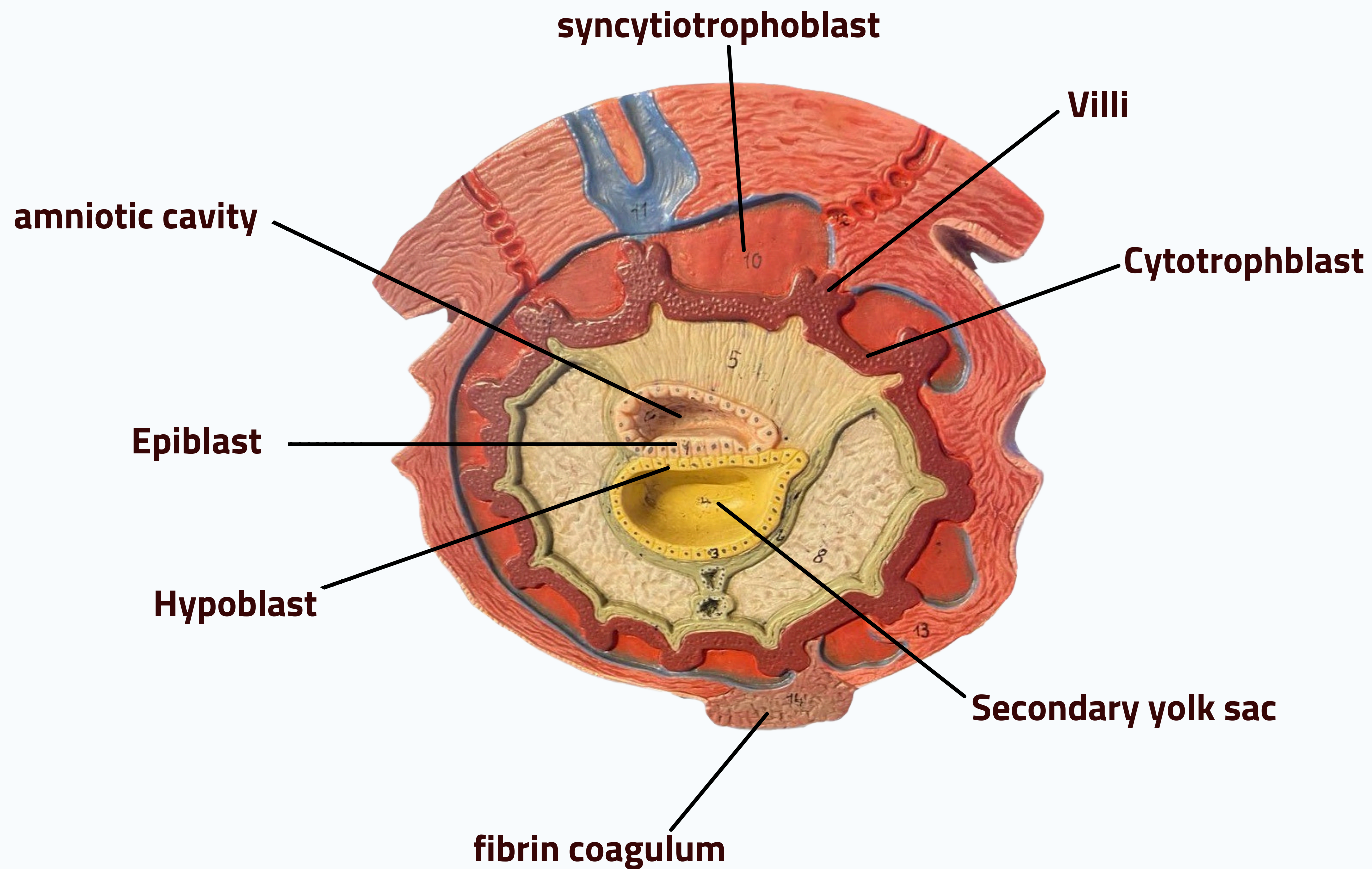

# BI LAMINAR GERM DISK



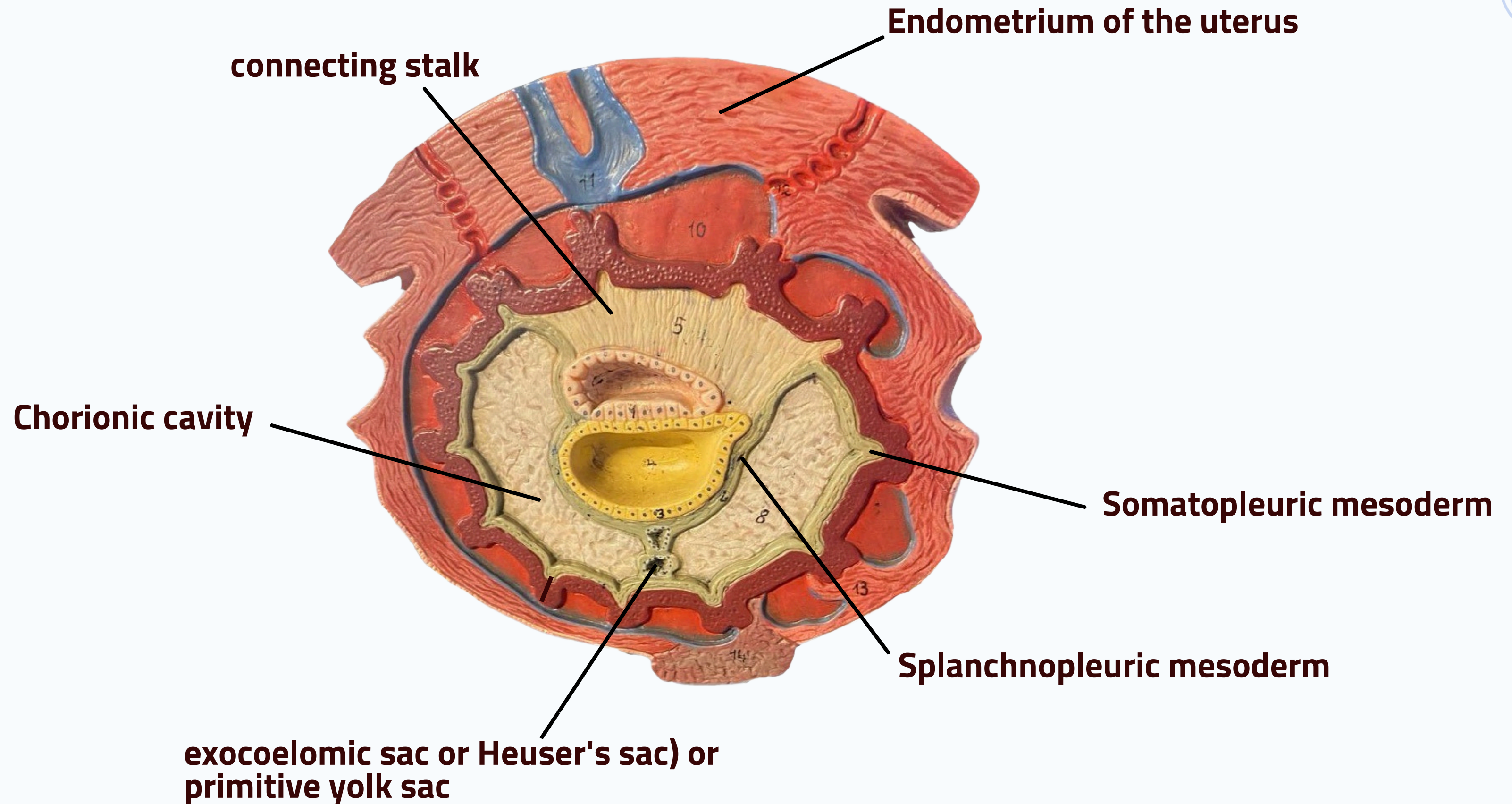



# BI LAMINAR GERM DISK

Bi laminar germ disk





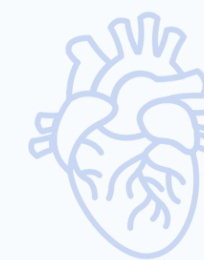

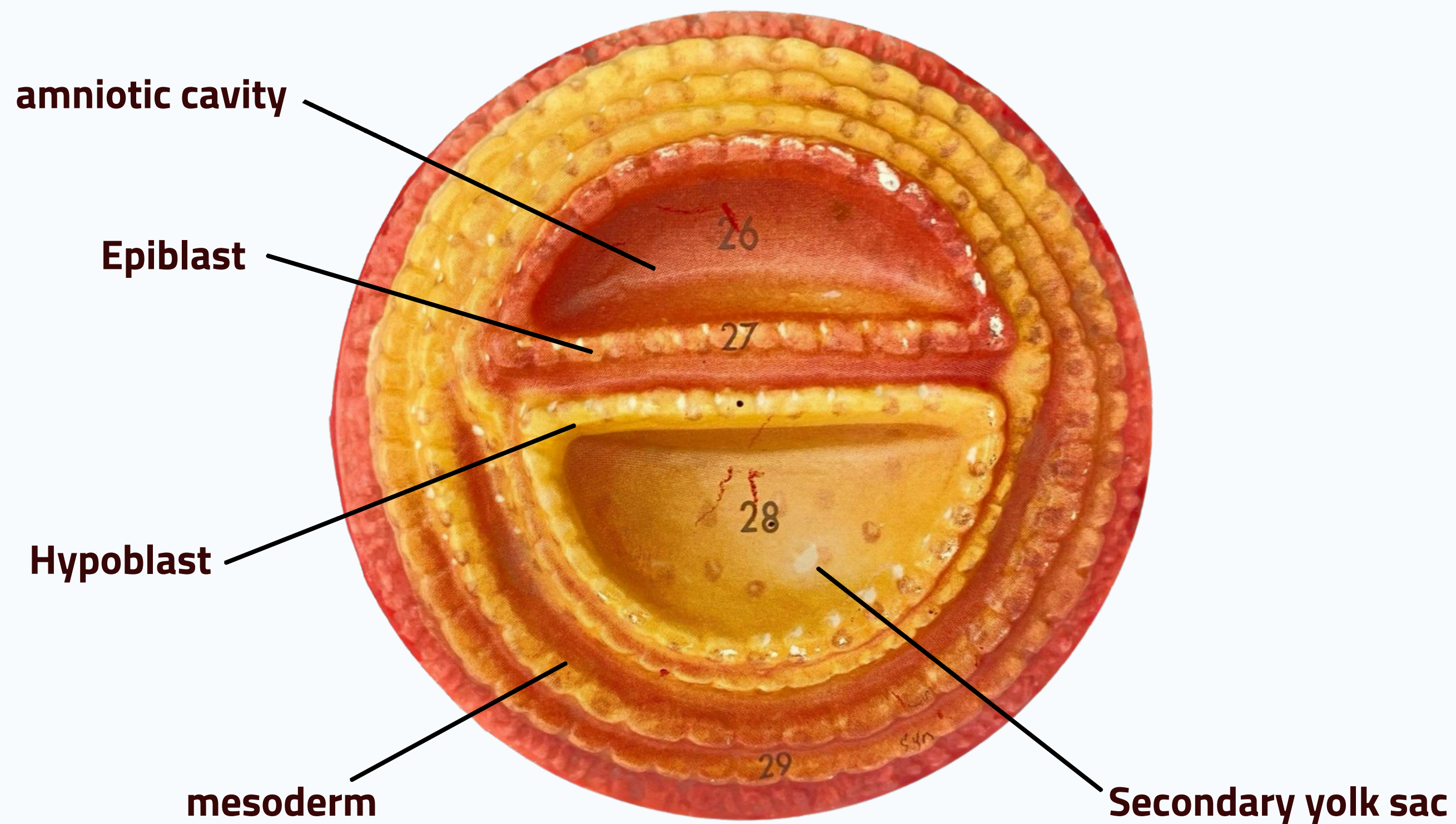

# THANK YOU

EDITED BY



SATURN  
MEDIC



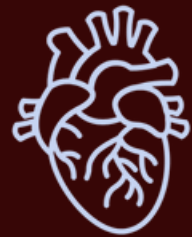

ARECH

© ALL COPYRIGHT ARE RESERVED FOR  
SATURN MEDIC AND ARECH

[WWW.SATURNMEDIC.COM](http://WWW.SATURNMEDIC.COM)